

PRESCRIPTION

Patient	Vikram Singh	Age / Gender	58 Y / Male
Date	25-Sep-2026	Diagnosis	Senile cataract, right eye



- 1. Moxifloxacin eye drops — 1 drop 4 times/day × 2 weeks
- 2. Prednisolone acetate eye drops — tapering × 4 weeks
- 3. Lubricant eye drops — 1 drop 4 times/day × 4 weeks

Advice: plenty of oral fluids, light diet, rest. Follow up after 7 days with reports.



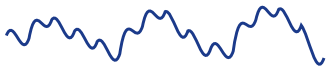

Dr. Ananya Bhatt
MS (Ophthalmology) • Reg. No. MMC-2010/03/2765



DUMMY DOCUMENT
FOR HACKATHON DEMO ONLY