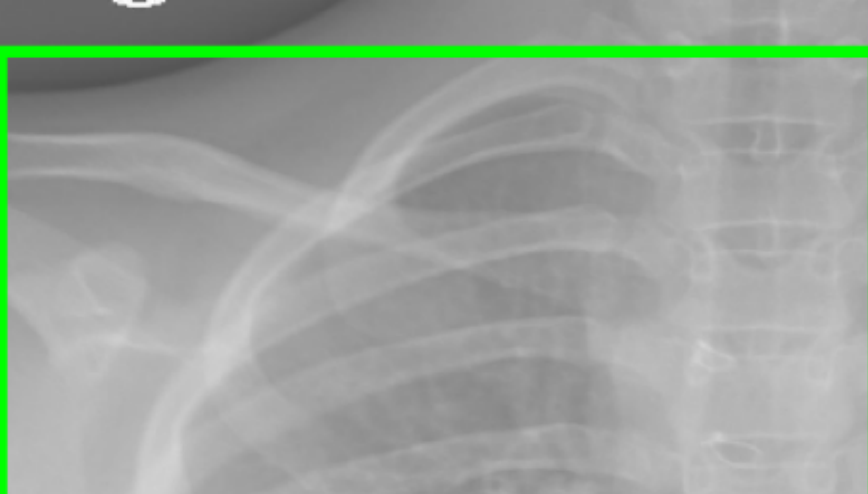
Lymphadenopathy

A frontal chest X-ray showing the thoracic cavity. The lungs are visible, and there is a noticeable enlargement of the lymph nodes, particularly in the mediastinal region, which is highlighted by a green box.



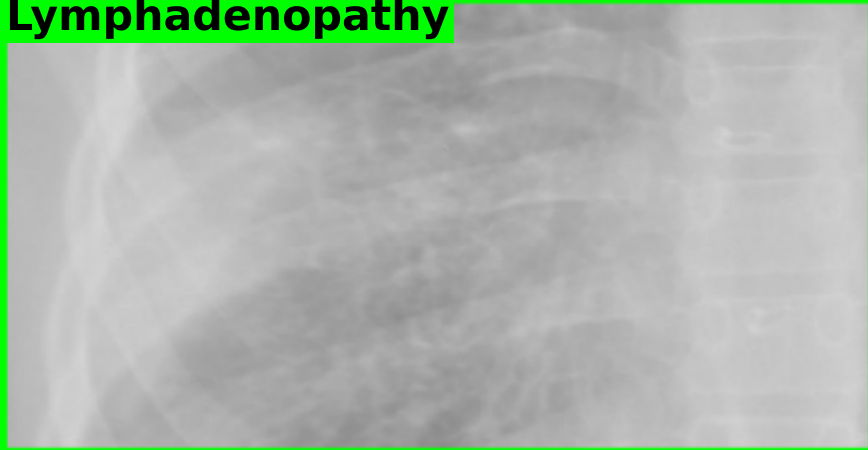

Lymphadenopathy

A frontal chest X-ray showing the thoracic cavity. The lungs are visible, and there is a noticeable enlargement of the lymph nodes, particularly in the mediastinal region, which is highlighted by a green box.



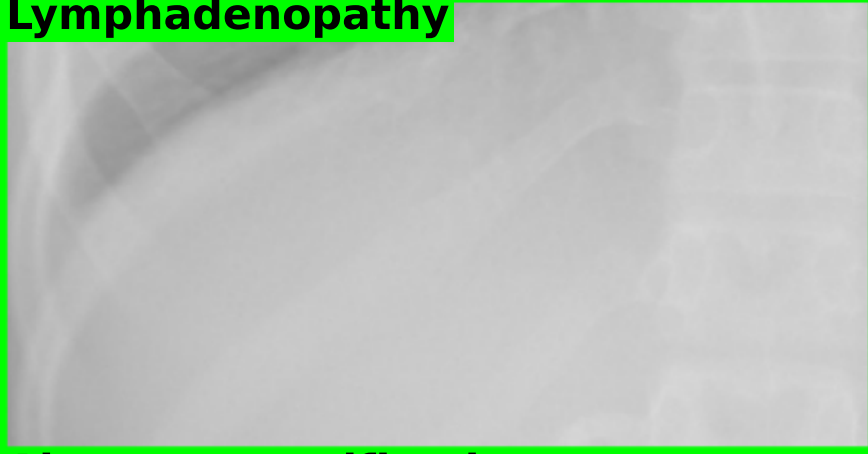

Airspace opacification

A frontal chest X-ray showing the thoracic cavity. The lungs are visible, and there is a noticeable enlargement of the lymph nodes, particularly in the mediastinal region, which is highlighted by a green box.

Interstitial opacification