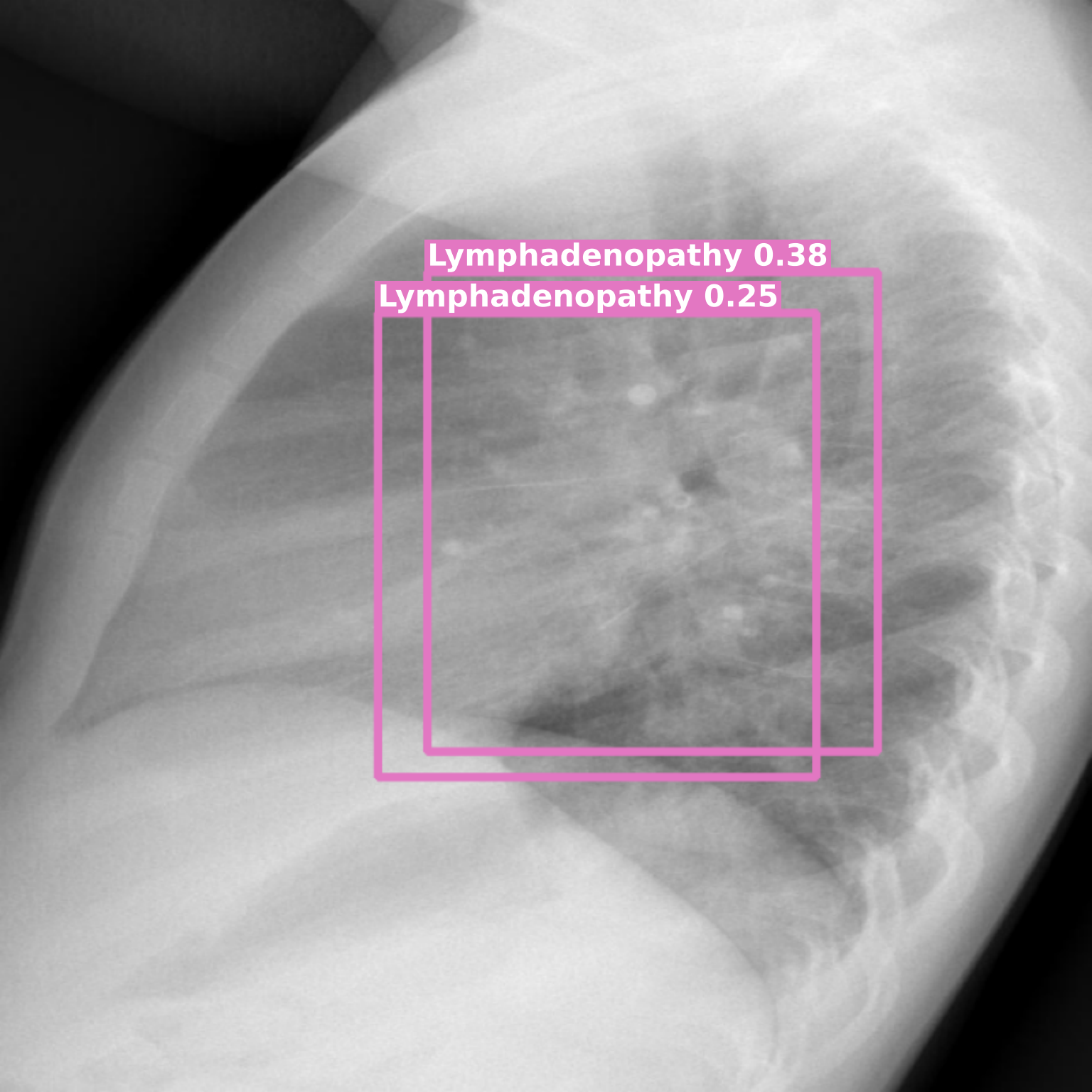




A lateral chest X-ray showing the thoracic cavity. Two overlapping pink rectangular bounding boxes are drawn over the mediastinal region. The text 'Lymphadenopathy 0.38' is positioned above the larger, outer box, and 'Lymphadenopathy 0.25' is positioned above the smaller, inner box. The background shows the ribs, spine, and lung fields.

Lymphadenopathy 0.38

Lymphadenopathy 0.25