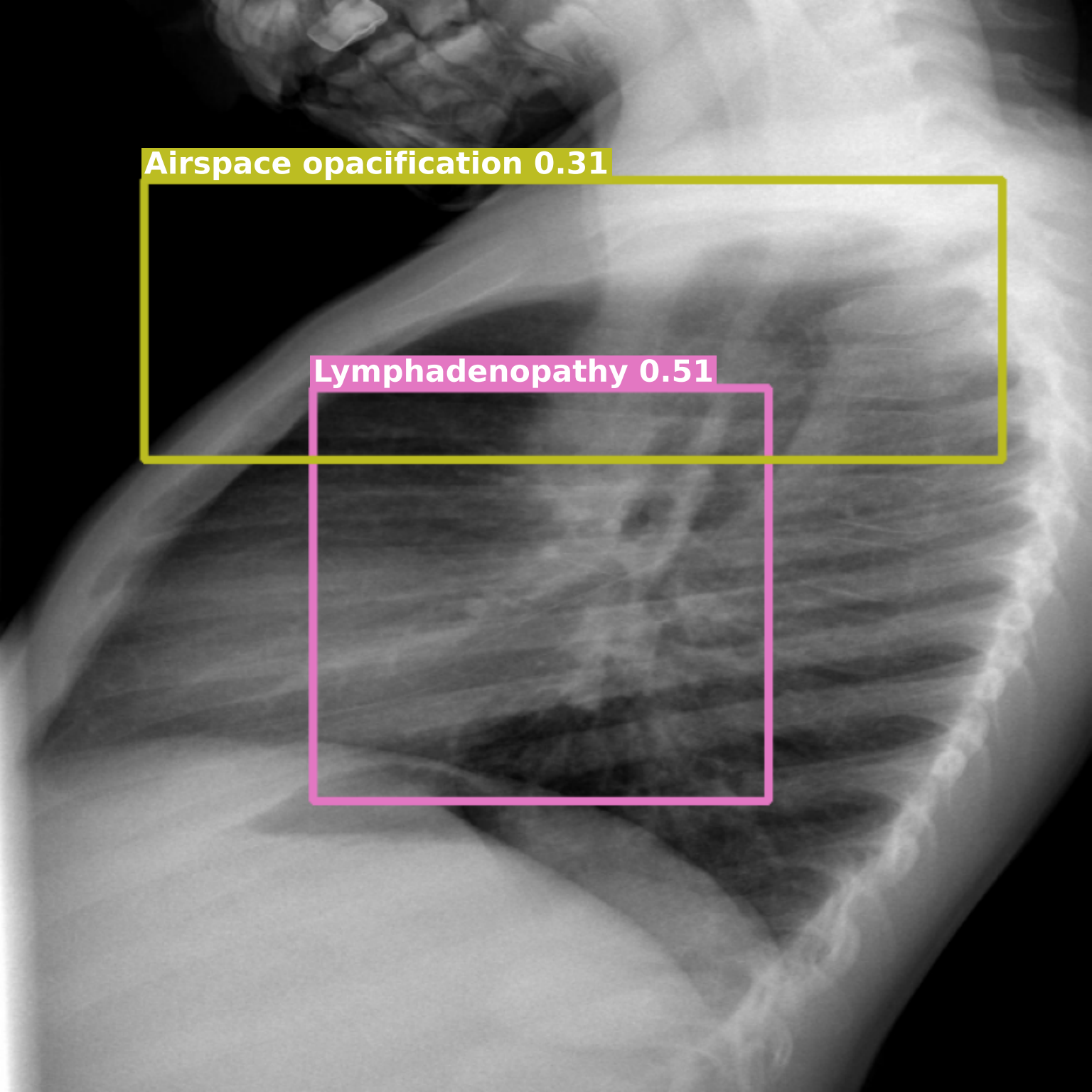




A lateral chest X-ray showing the thoracic cavity. A yellow bounding box highlights the upper lung field, and a pink bounding box highlights the lower lung field. The spine is visible on the right side of the image.

Airspace opacification 0.31

Lymphadenopathy 0.51