Atypical Teratoid Rhabdoid Tumor



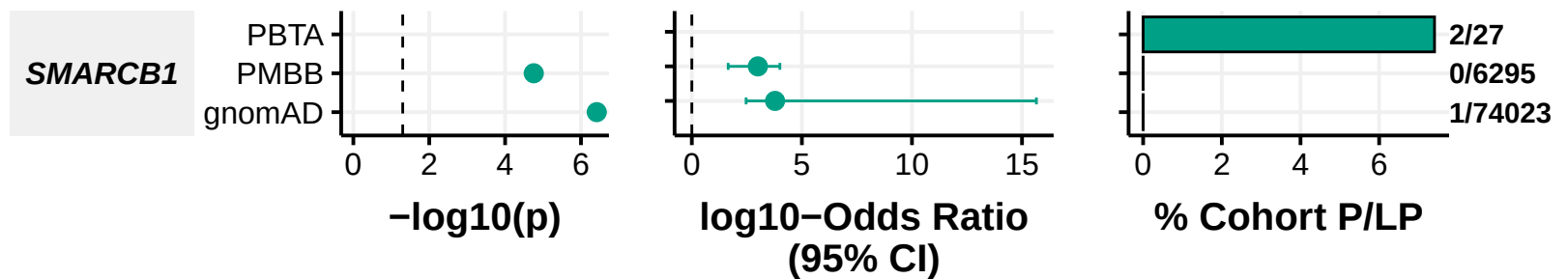

Choroid plexus tumor



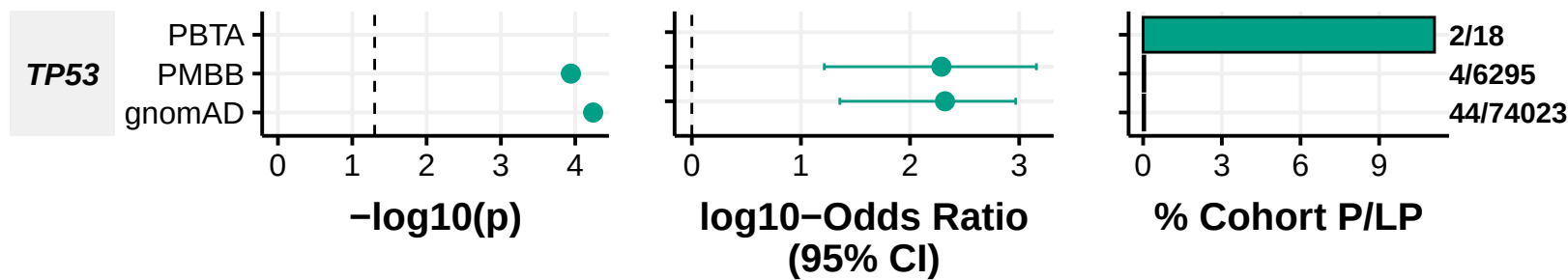

Low-grade glioma



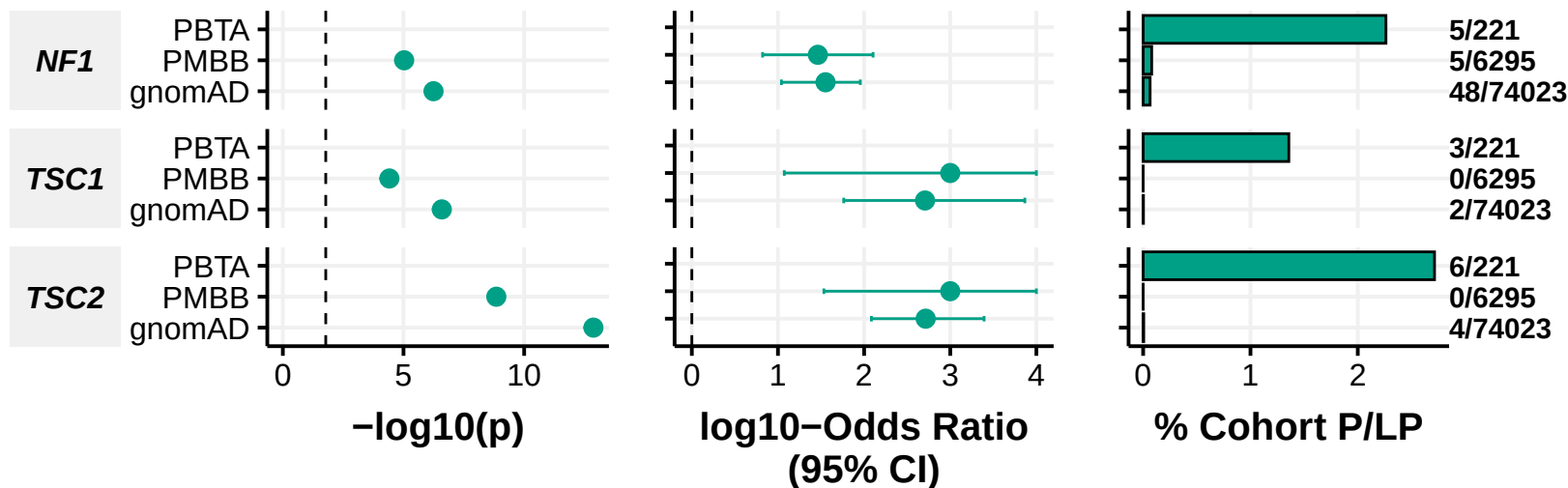

Medulloblastoma



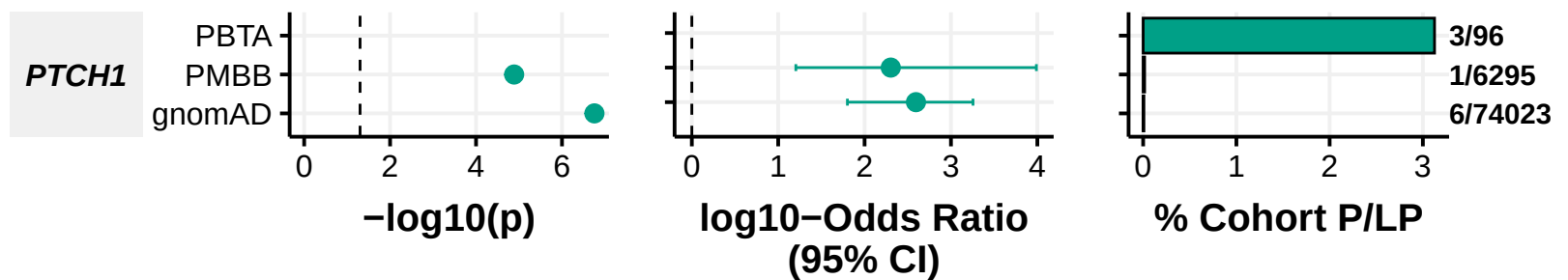

Meningioma



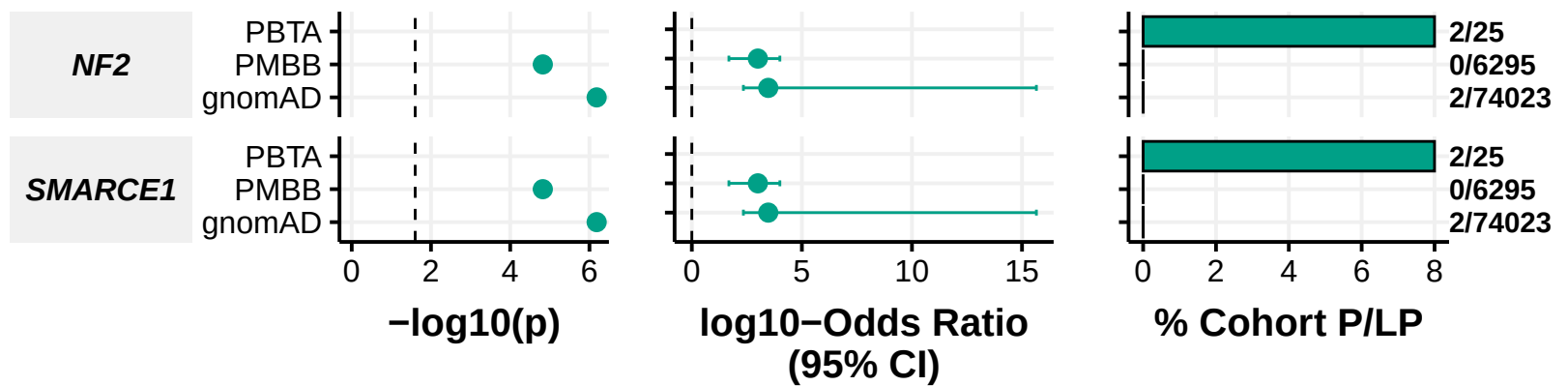

Mixed neuronal-glial tumor



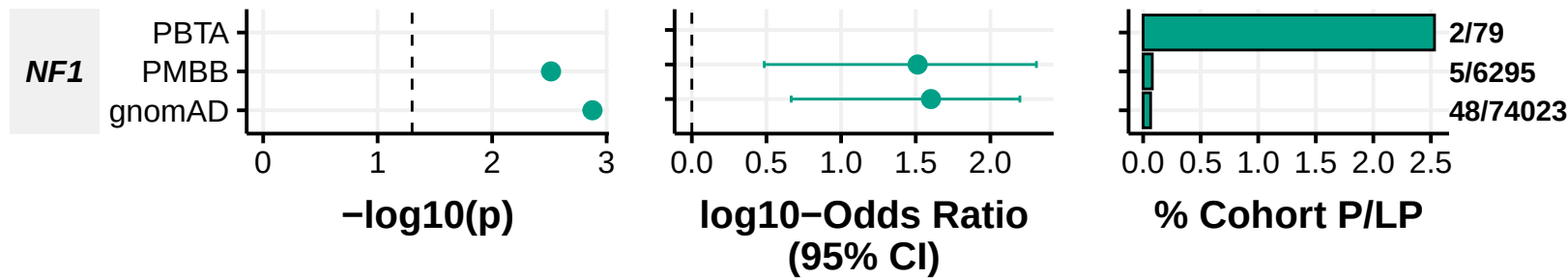

Neurofibroma plexiform



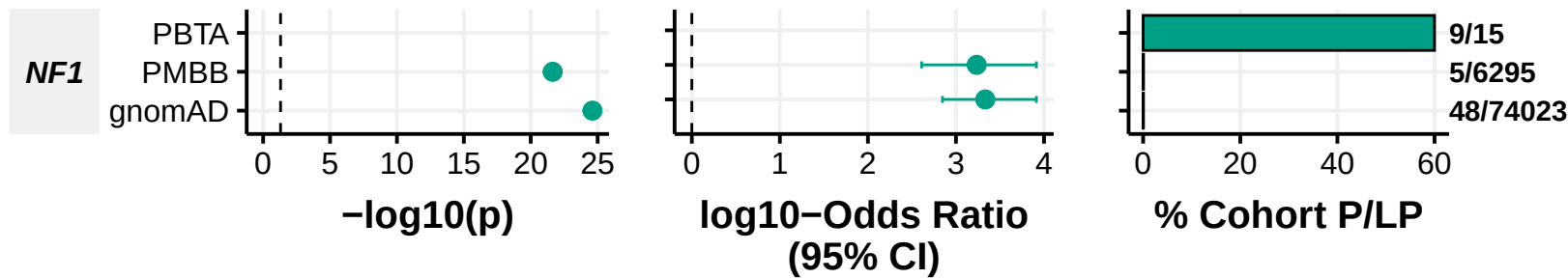

Non-neoplastic tumor



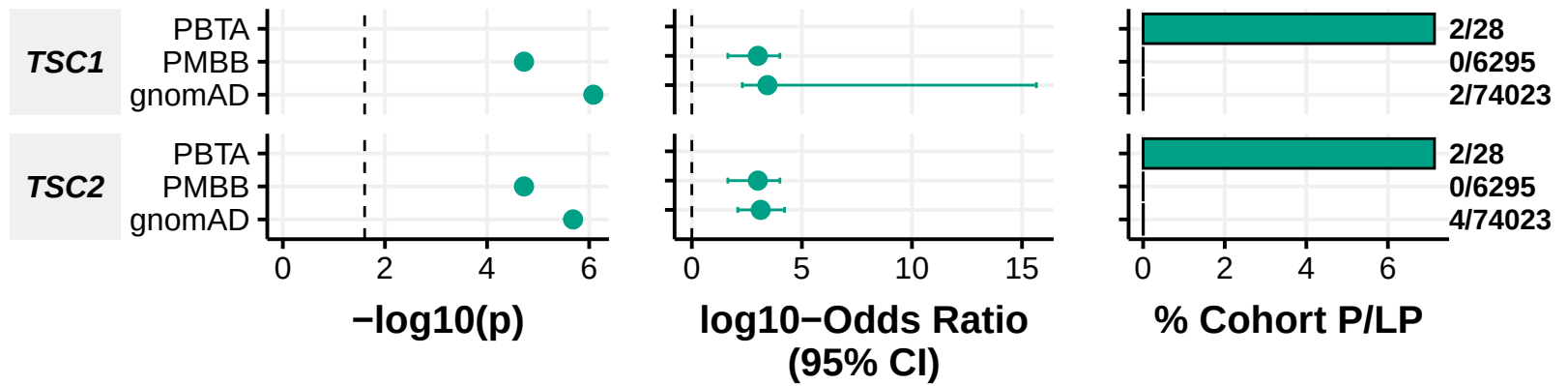

Other high-grade glioma



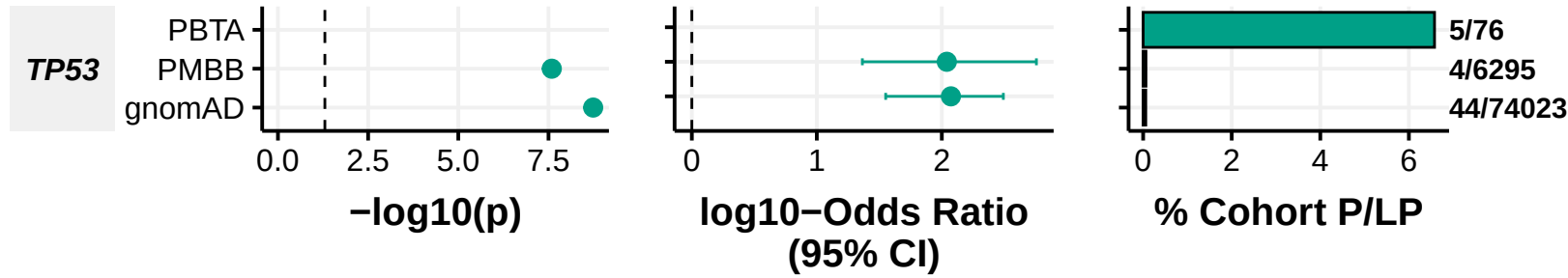

Pineoblastoma

