TPM z-score



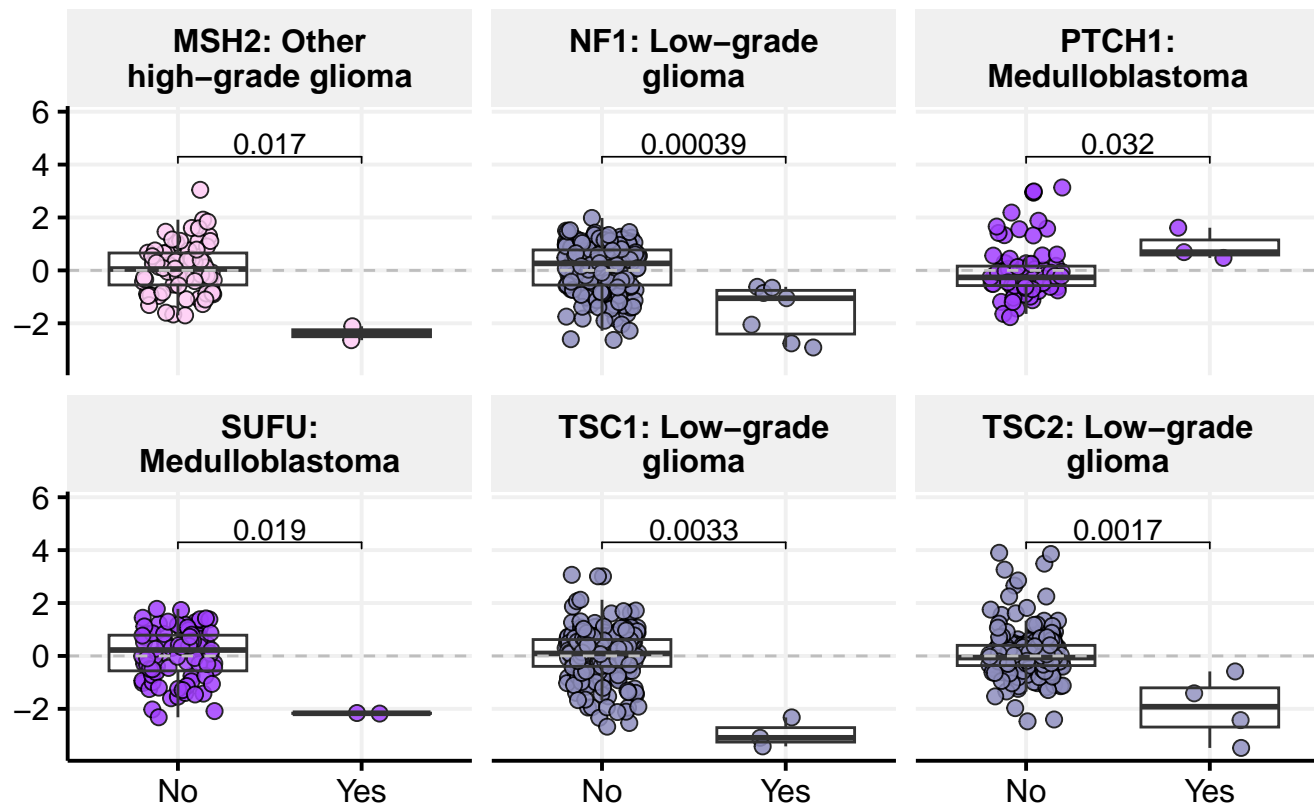

Histology

- Low-grade glioma
- Medulloblastoma
- Other high-grade glioma

Germline P/LP variant