A SMT f_{intra} vs TE (dense WM, VF=0.68)



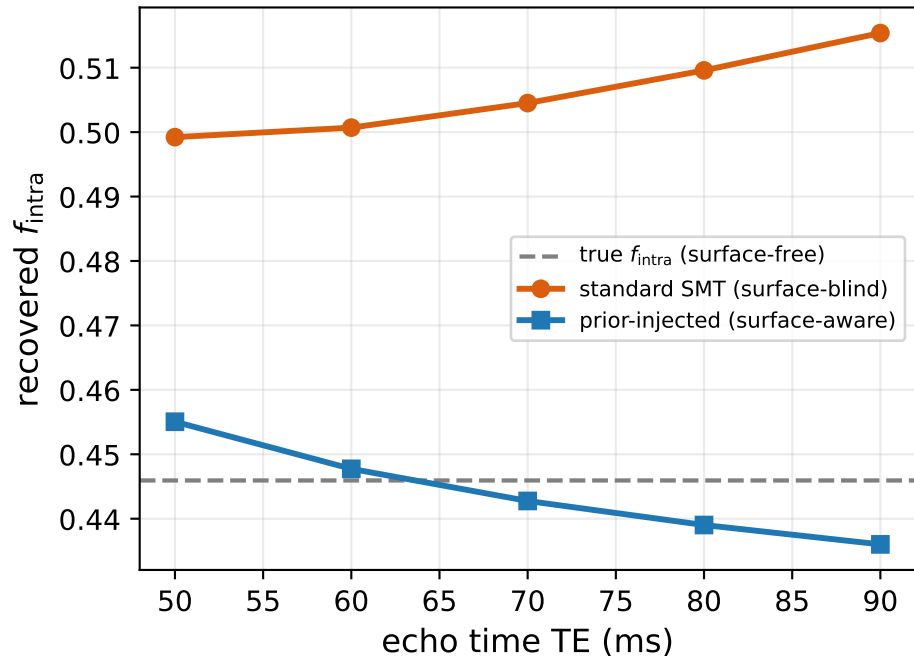

B same tissue, different TE:
spurious spread removed by the prior

