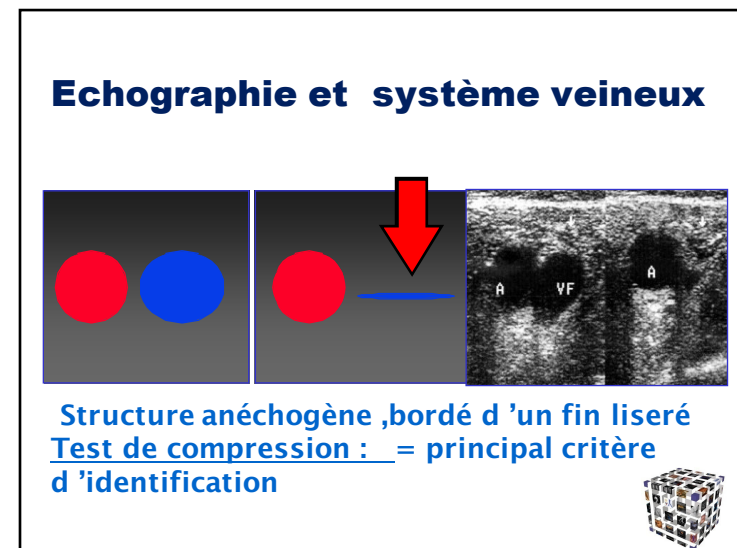
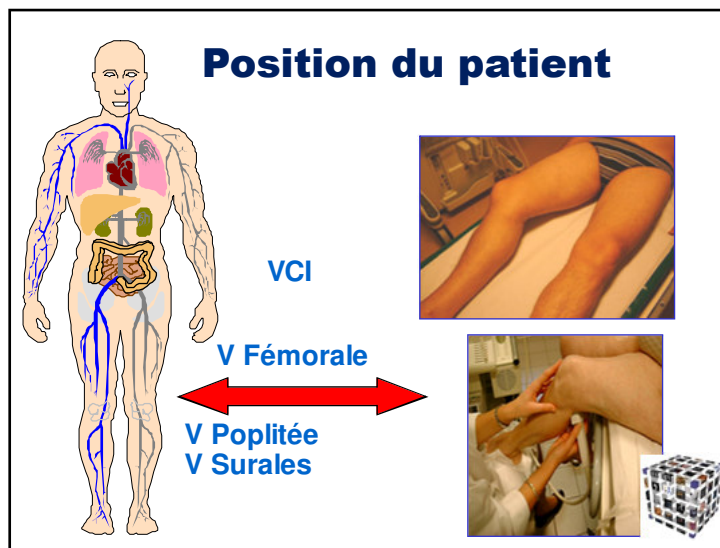
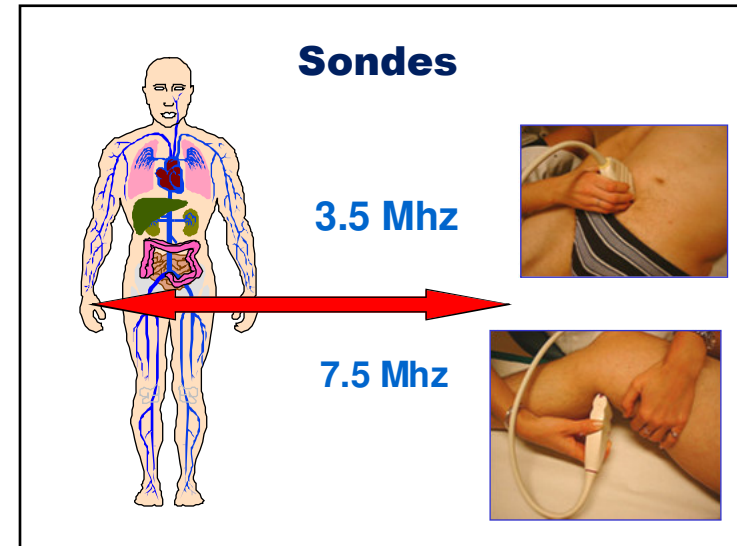
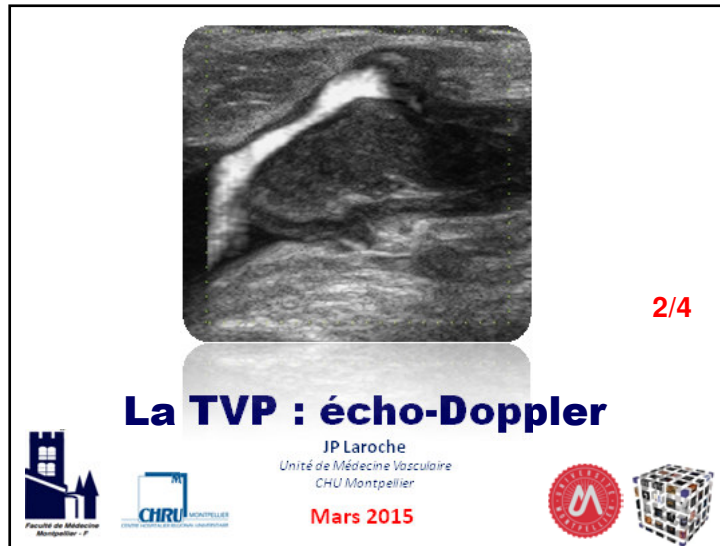
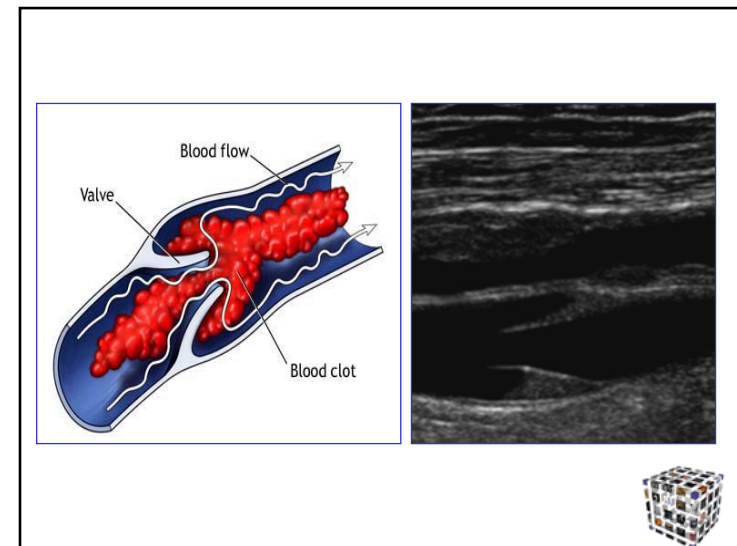
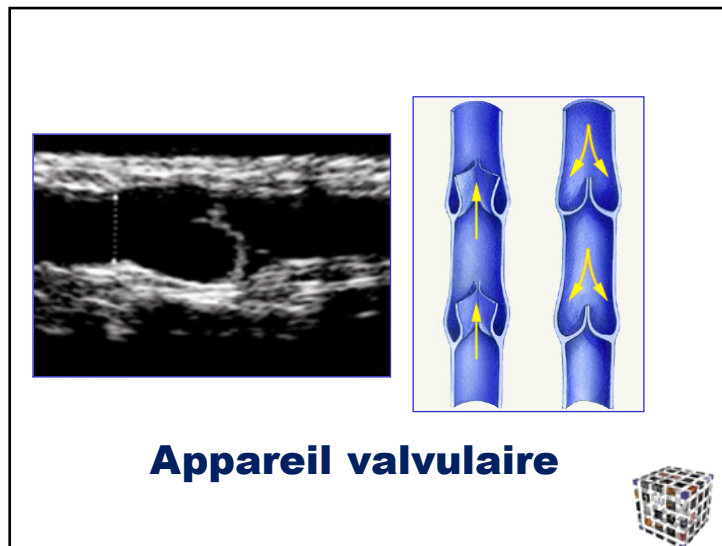
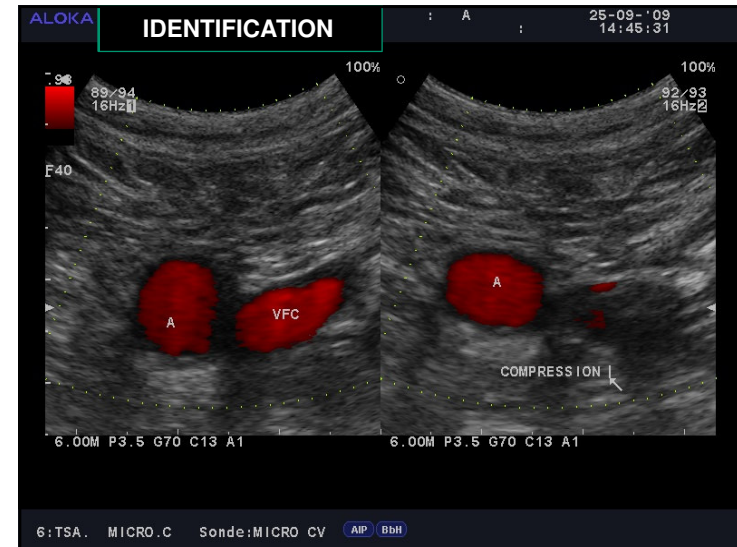
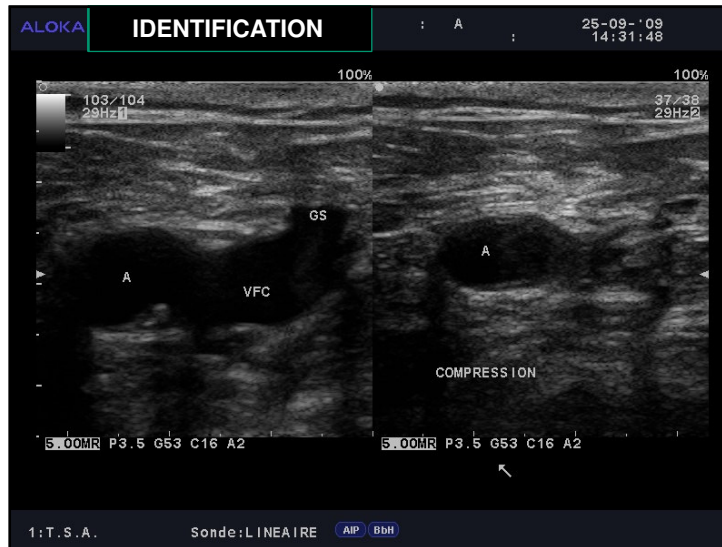


Hyperéchogénicité du sang veineux circulant

- 1. Reflet de la STASE
- 2. Micro agrégats erythrocytaire, ou plaquettaires ?
- 3. Toute situation où il existe un effet de STASE :
 - * Varices
 - * Grossesse : ++++
 - * Confluents veineux
 - * Insuffisance cardiaque et ou respiratoire

Veine compressible
Échos mobiles



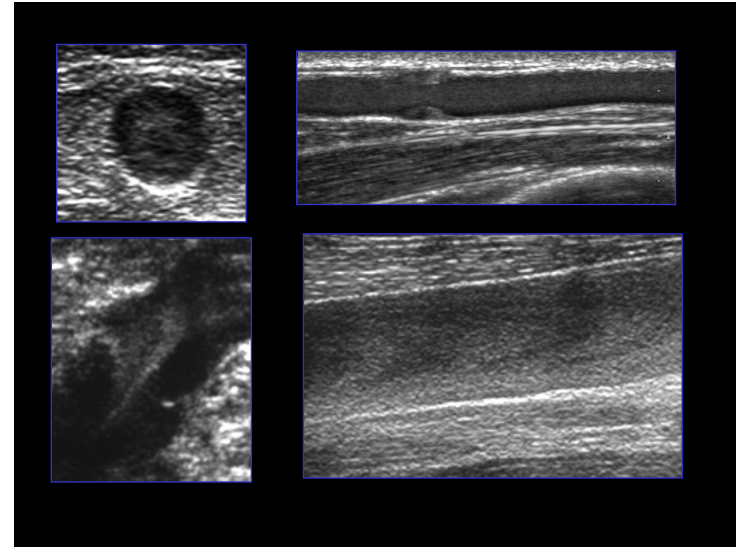

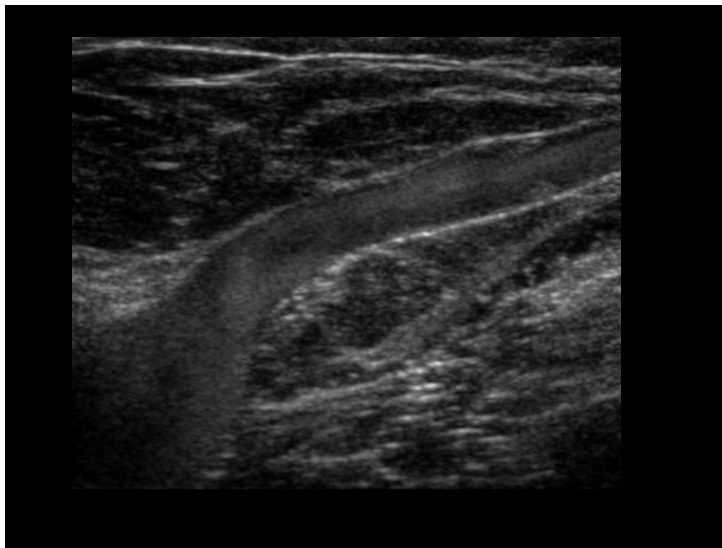

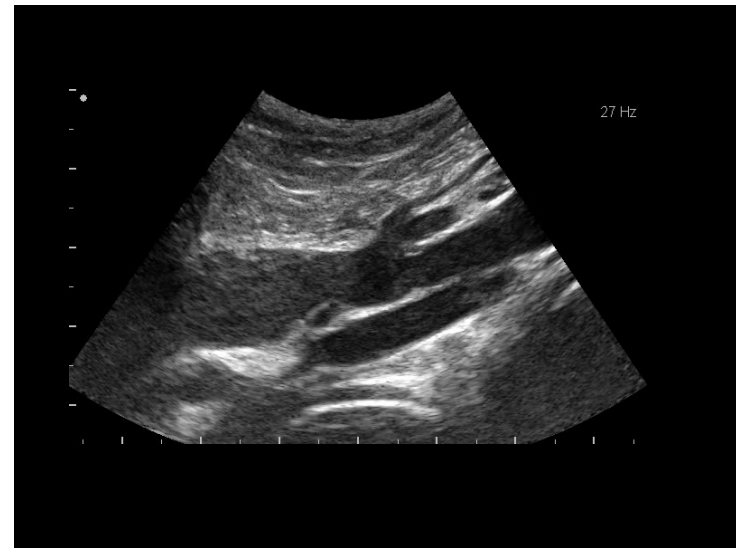

La CONTRE PRESSION



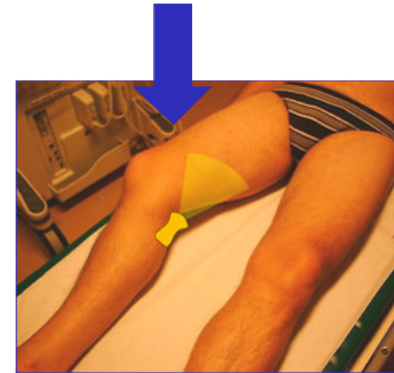

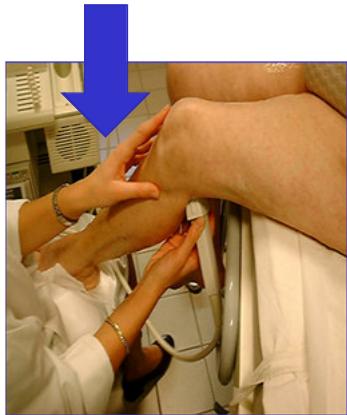

Veine et Doppler Couleur L'aspect hémodynamique - Modulation RESPIRATOIRE -

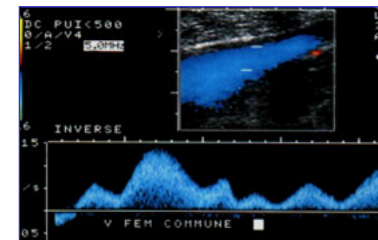

Nécessité d'un réglage correct

Veine et Doppler Pulsé

Flux Spontané : VCI ---- V Fémorale distale
Chasses veineuses : V Fémorale distale
 --- veines surales

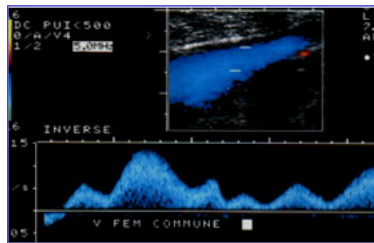

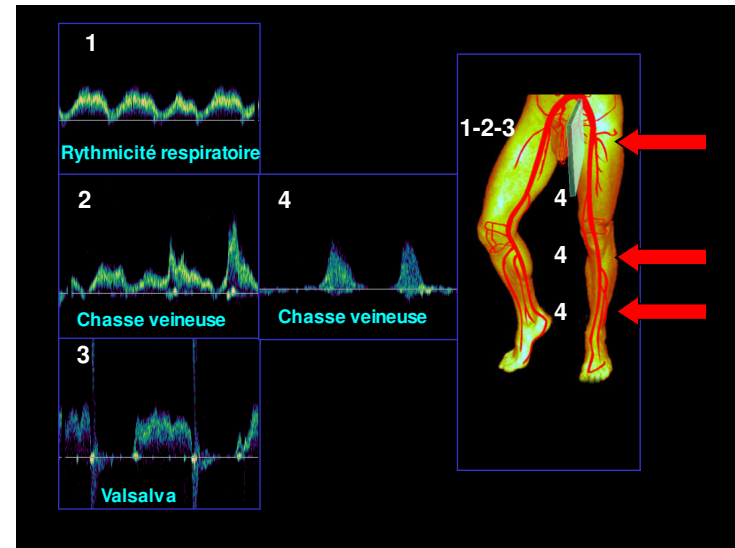

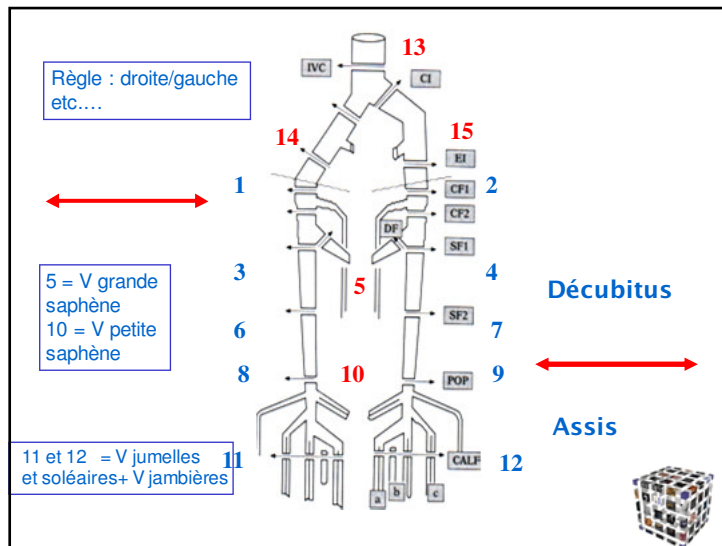

Veine Cave Inférieure









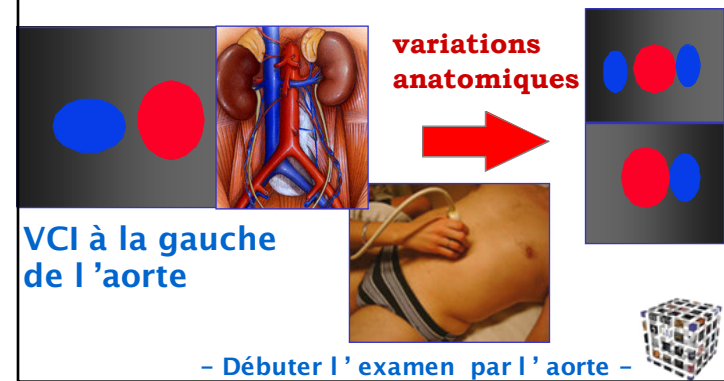

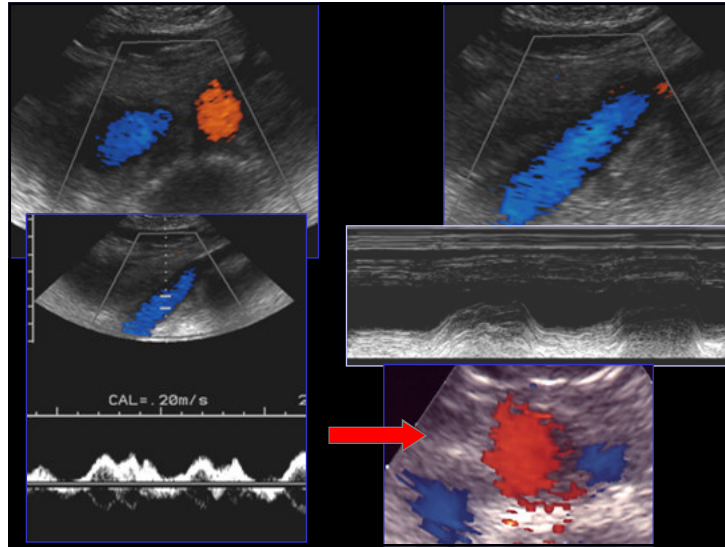

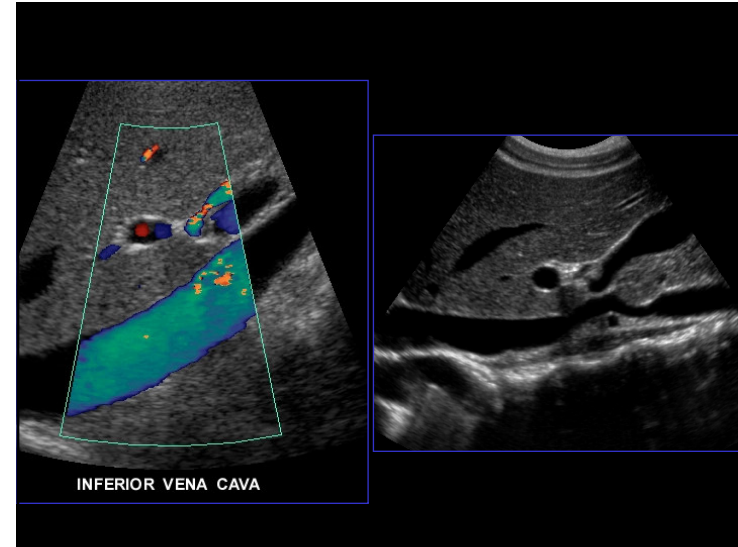

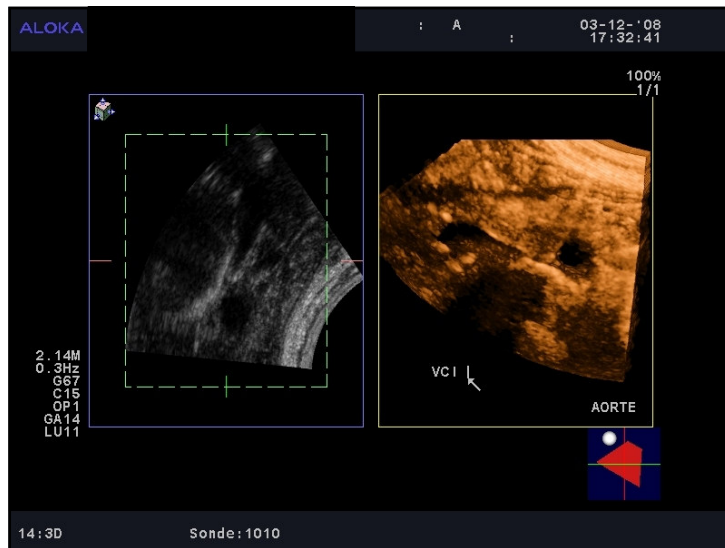

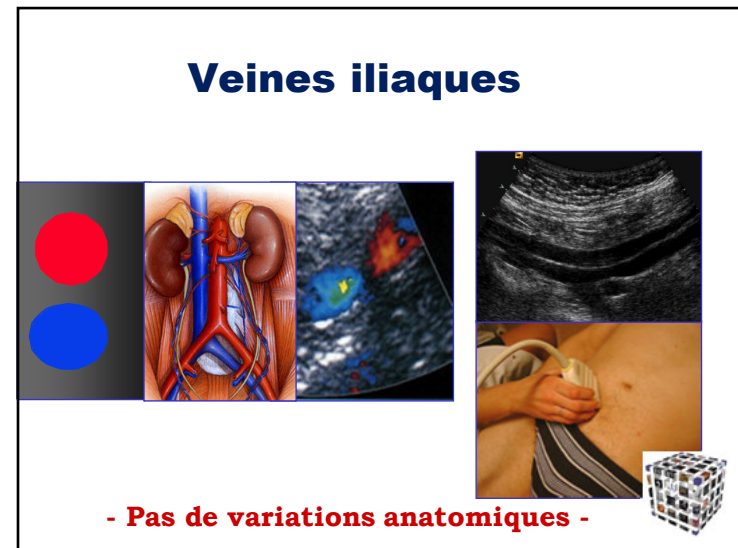

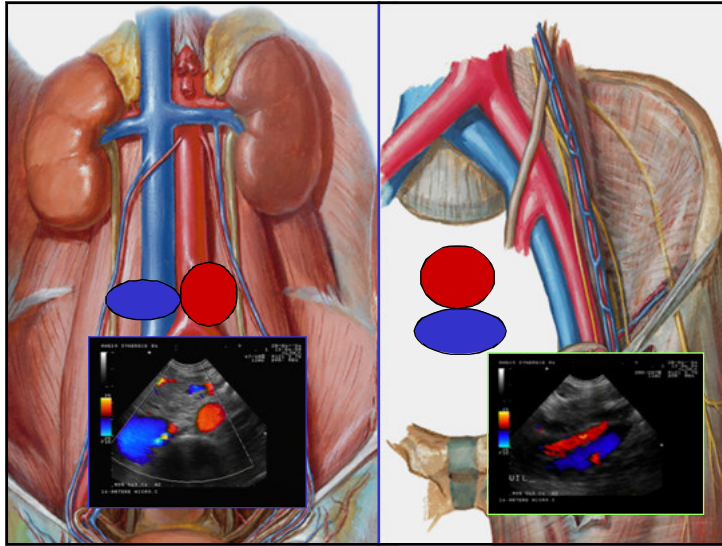

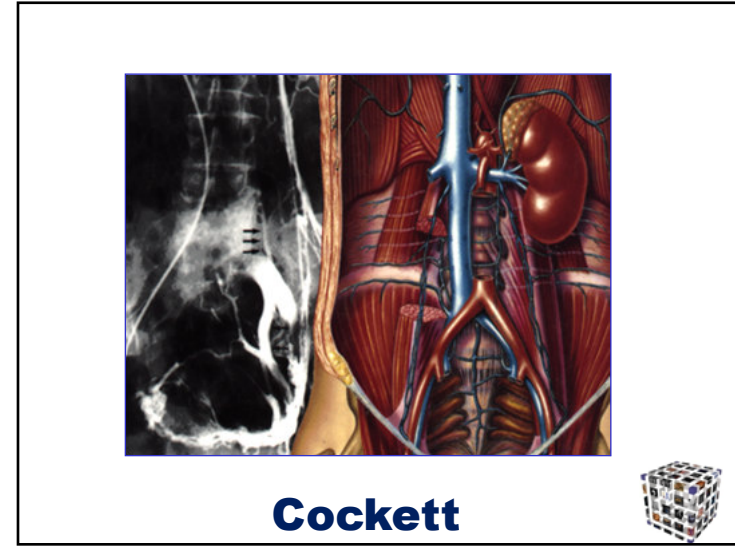

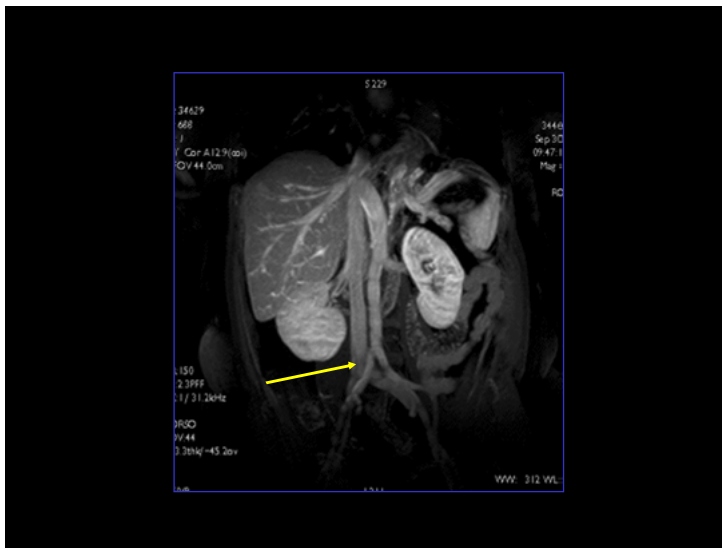

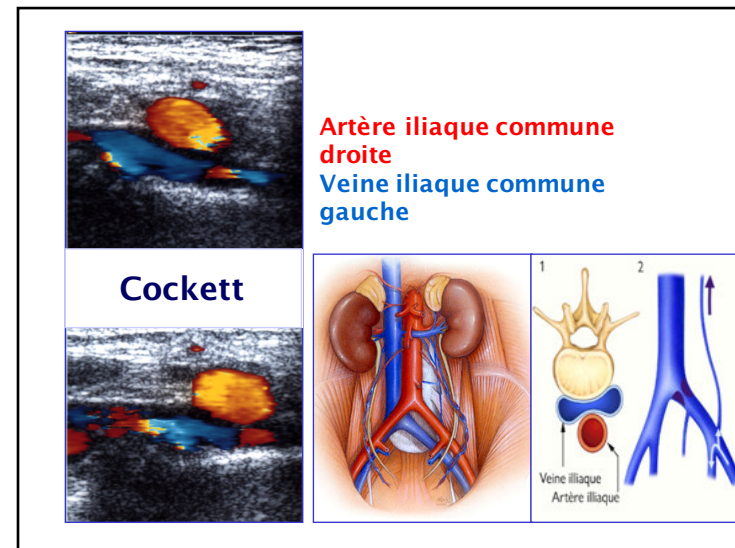

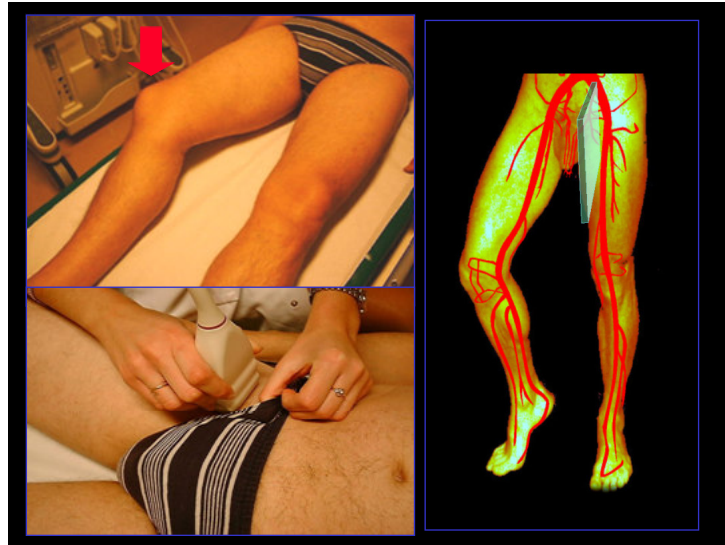

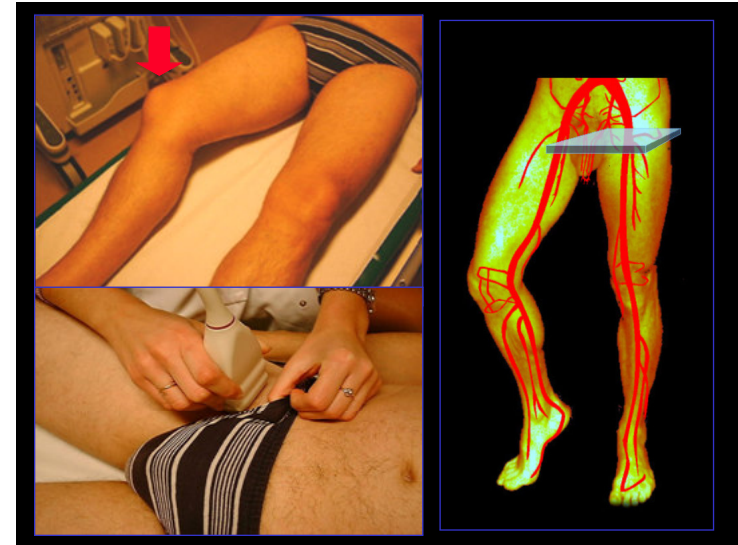

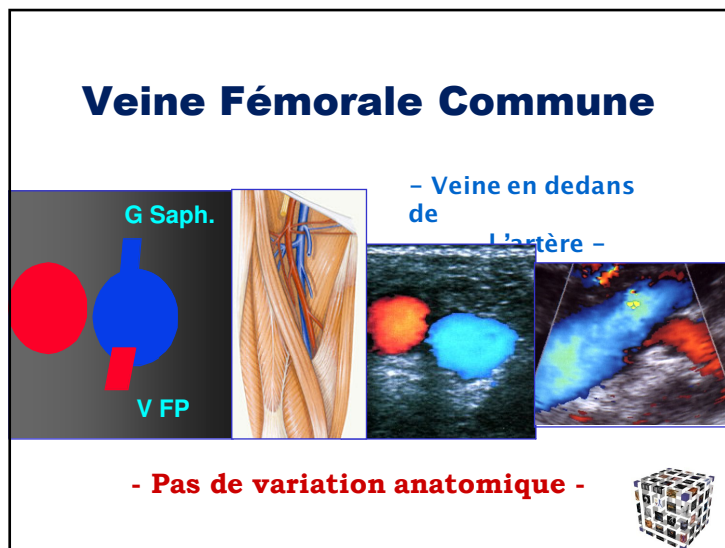

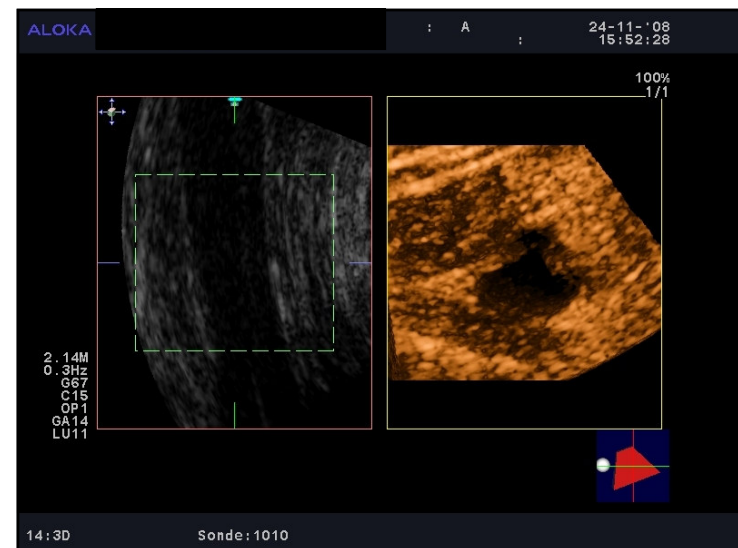

-Veine profonde
par rapport/artère

- variations
anatomiques -
(++++)

