نقشه

شکل شماره ۱







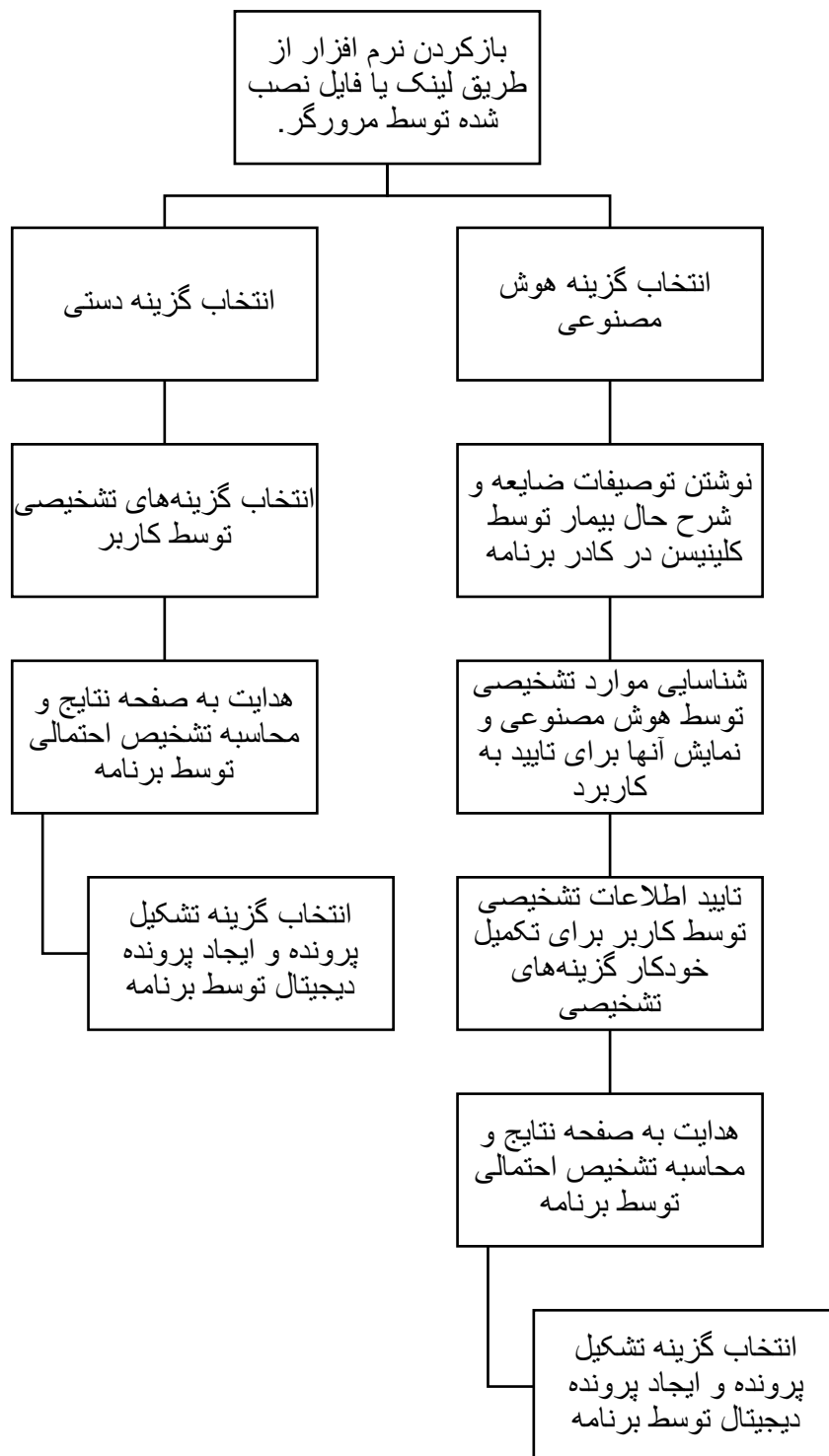

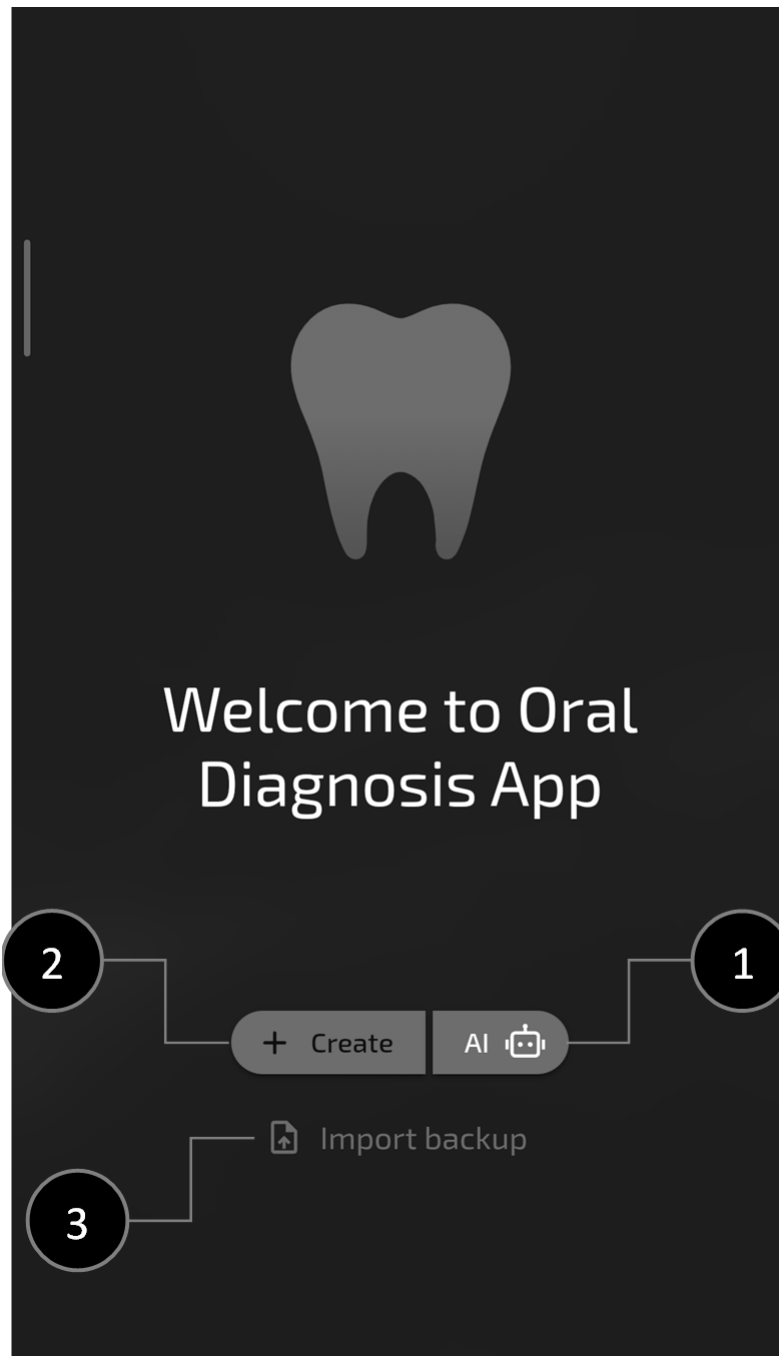

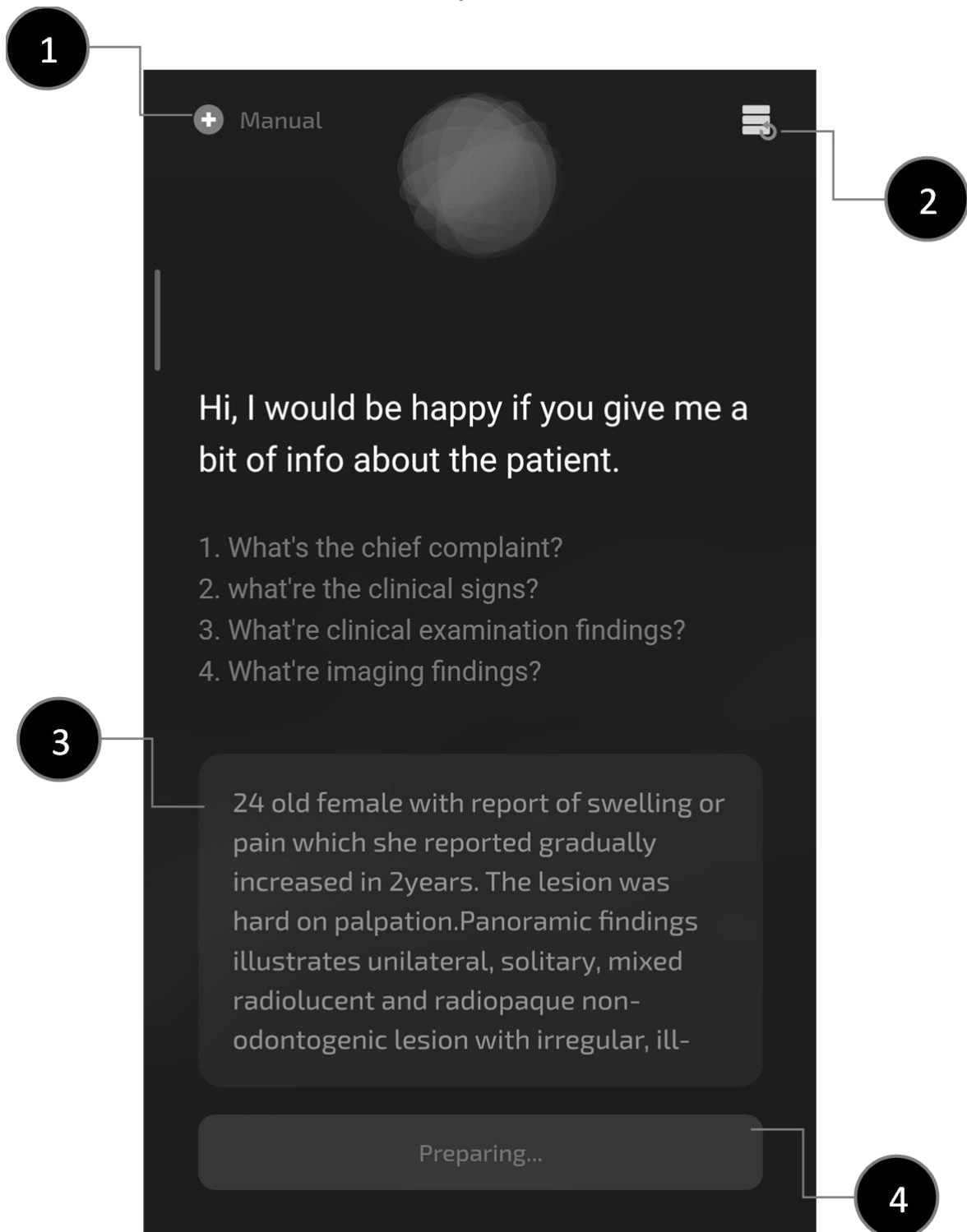

1

Retry

Importing details

By accepting this data will be imported to history.

Age: 32

Female: Yes

Slow (Months to years): Yes

Corticated: Yes

Mandible: from 4 to 5

Pericoronal (Coronal to CEJ): Yes

Radiolucent: Yes

Extension within bone without expansion or destruction: Yes

2

Import

شکل شماره ۵

The image shows a mobile application interface for ORDA. At the top, there is a header bar with a dark background. On the left of the header is a button labeled 'AI' with a robot icon. In the center is a tooth icon and the text 'ORDA'. On the right is a hamburger menu icon. Below the header is a section titled 'Information' with an upward arrow icon. This section contains four form fields, each with a collapse icon (a square with a minus sign) to its left. The first field is 'Full Name *' with a placeholder text 'Please enter the full name' and a text input box containing 'Full Name'. The second field is 'Gender *' with two radio button options: 'Male' and 'Female'. The third field is 'Age *' with a text input box containing 'Age'. The fourth field is 'Panaromic Images *' with a placeholder text 'Please upload your panaromic images. for image compression go to TinyPng.com. (preferred formats are jpeg, webp)'. At the bottom of the form is a pagination bar with five numbered buttons (1, 2, 3, 4, 5) and a right arrow button. The button '1' is highlighted. Three numbered callouts are present: '1' points to the 'AI' button, '2' points to the hamburger menu icon, and '3' points to the 'Panaromic Images' field.

1

AI

ORDA

2

Information

Full Name *

Please enter the full name

Full Name

Gender *

Male

Female

Age *

Age

3

Panaromic Images *

Please upload your panaromic images.
for image compression go to
TinyPng.com.
(preferred formats are jpeg, webp)

1 2 3 4 5 >

AI 

   ORDA



Chief Complaint

☐ Pain

☐ Fever and Illness

☐ Paresthesia and anesthesia

☐ Gingival bleeding

☐ Purulent (pus) drainage

☐ Swelling

☐ Trismus

1

2

3

4

5

>

AI     ORDA 

History & Clinical Findings

  **Onset and course**

☐ Slow (Months to years)

☐ Moderate (weeks to about 2months)

☐ Rapid (Hours to days)

☐ History of surgery, trauma or tooth extraction

☐ History of radiotherapy and chemotherapy

☐ Gingival or periodontal problem

☐ Lymph nodes involvement

☐ Impacted, unerupted or supernumerary tooth

  **Significant blood's values change**

1 2 **3** 4 5 >

AI

  ORDA



Clinical Examination

☐ **Appearance**

☐ Soft tissue lesion

☐ Hemorrhage

☐ **Consistency**

☐ Soft

☐ Rubbery

☐ Firm

☐ Bony-hard

☒ **Tooth examination**

☐ **Aspiration**

☐ Negative

☒ **Positive**

☐ Auscultation

1

2

3

4

5

>

Imaging Finding



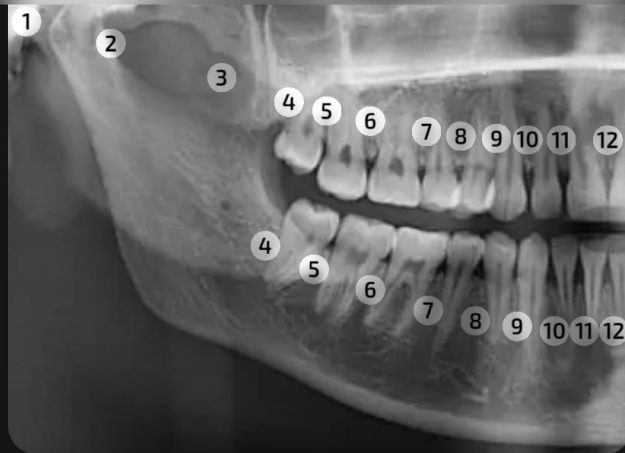

☐ **Anatomic Location**

☐ **Side ***

☐ **Epicenter of lesion ***

☐ **Shape and size**

☐ **Periphery ***

☐ **Type ***

☐ **Internal structure ***

☐ **Effects on surrounding**

1 2 3 4 5 ✓

شکل شماره ۱۰



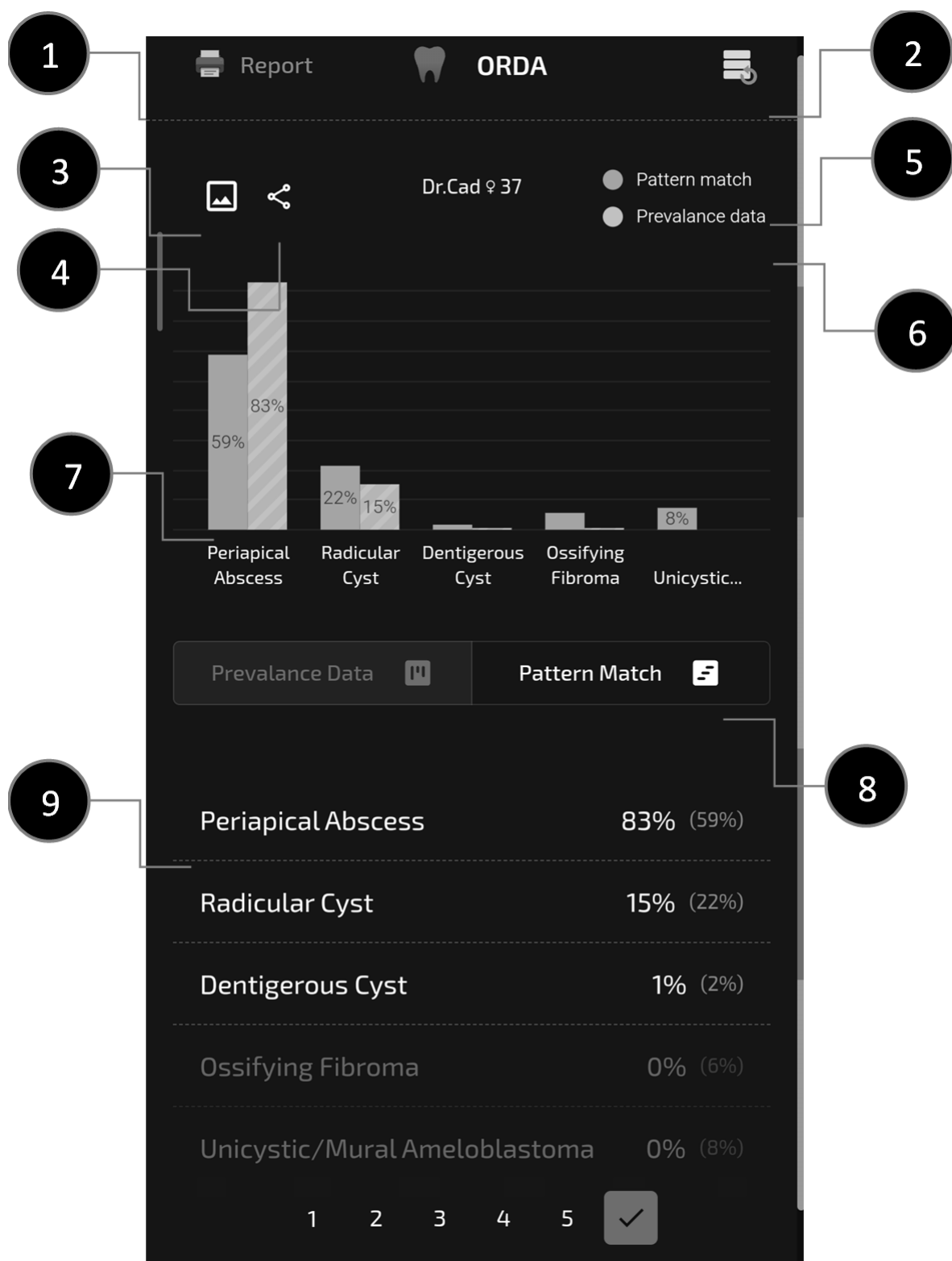

شکل شماره ۱۱



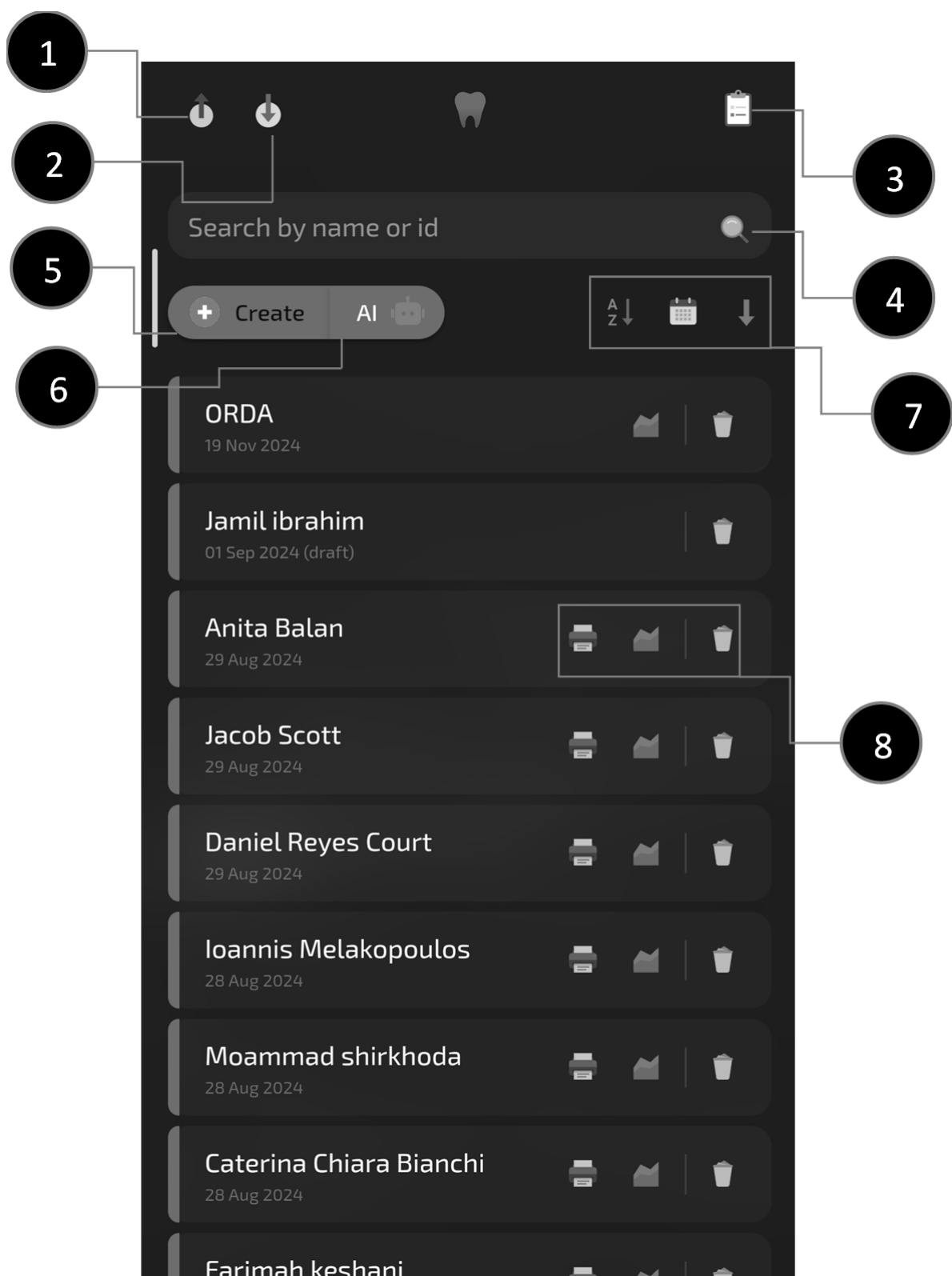

Radiology Report Summary

Serial No: 8b8bcfed Date: 02 Sep 2024

Dr.Cad
FEMALE / 37



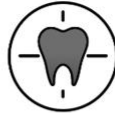

Dr. Cad

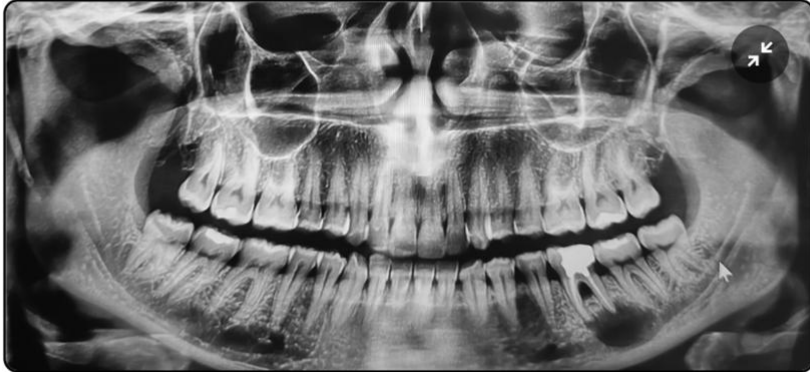

Imaging Findings

Panoramic findings illustrates unilateral, solitary, unilocular radiolucent lesion with round, well-defined , and non-corticated border in Lt side of mandible at molar region.

Differentiated Diagnosis

1. Periapical Abscess
2. Radicular Cyst
3. Dentigerous Cyst



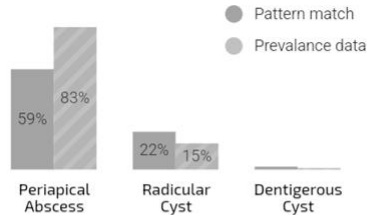

Diagnosis	Pattern match	Prevalance data
Periapical Abscess	59%	83%
Radicular Cyst	22%	15%
Dentigerous Cyst	0%	0%

Advice: _____

Name & Signature

Website: orda.dr-cad.ir
Email: info@dr-cad.ir

1

2

3

  Print
   Save
   Share