ID Paciente: 33_1920Pre

07.07.2019 Masc. 181 cm 75 kg
10:05:45 22años

| | |
|--------------------------|------------|
| Frec. ventricular | 64lpm |
| Intervalo PR | 160ms |
| Duración QRS | 120ms |
| QT/QTc | 410/422ms |
| Ejes P-R-T | 68/-24/50° |
| Duración P | 114ms |
| Intervalo RR/PP | 930/935ms |



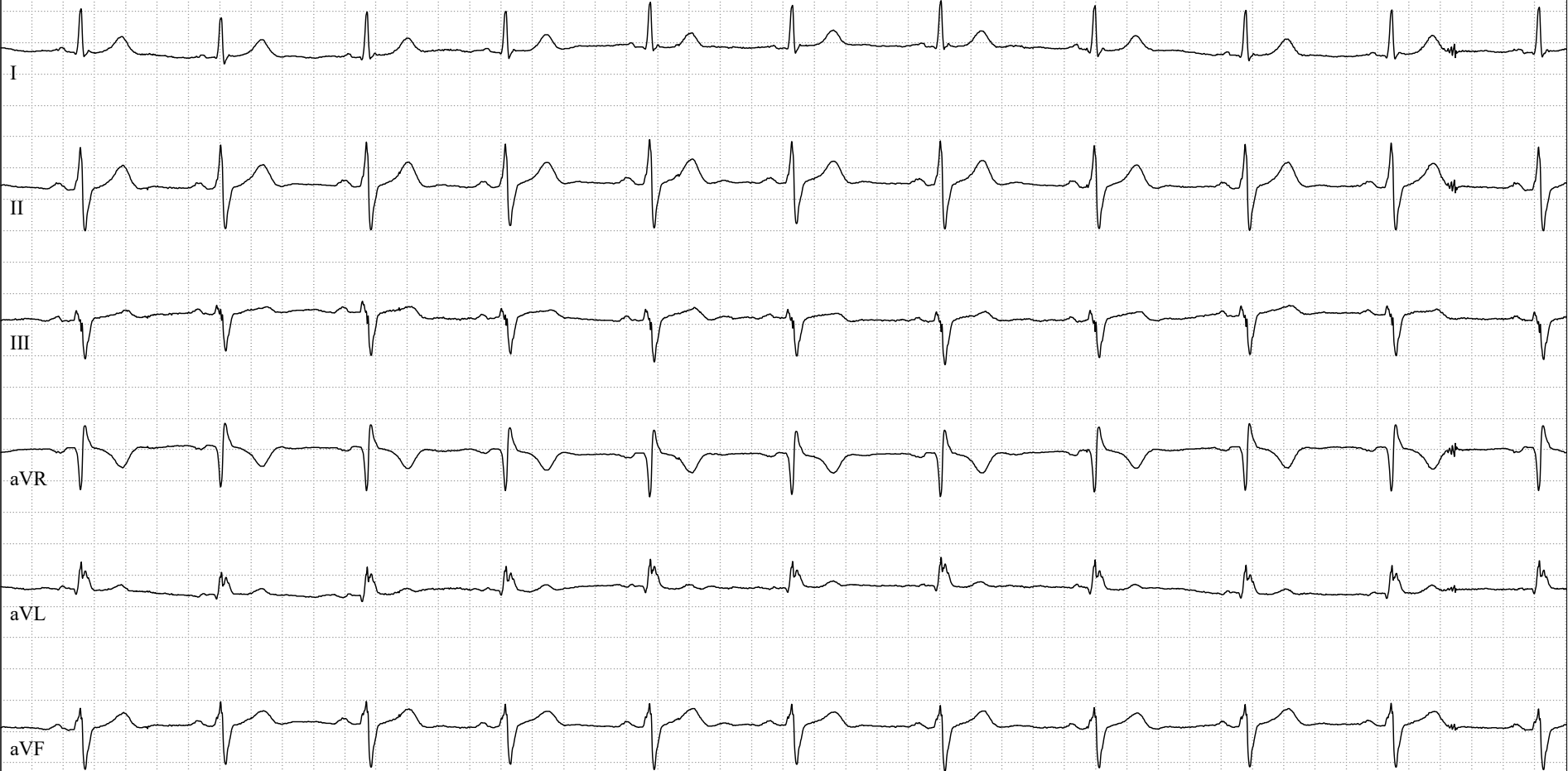

07.07.2019 Masc. 181 cm 75 kg
10:05:45 22años

| | | |
|-------------------|------------|------------------|
| Frec. ventricular | 64lpm | Continuación ... |
| Intervalo PR | 160ms | |
| Duración QRS | 120ms | |
| QT/QTc | 410/422ms | |
| Ejes P-R-T | 68/-24/50° | |
| Duración P | 114ms | |
| Intervalo RR/PP | 930/935ms | |

