ID Paciente: 10_1819Pst

17.05.2019 Masc. 182 cm 74 kg 10:09:37

35años

Frec. ventricular 52 lpm Intervalo PR 166ms **Duración QRS** 92 ms QT/QTC 428/398 ms Ejes P-R-T 70/75/44° Duración P 116ms 1144/1150ms Intervalo RR/PP



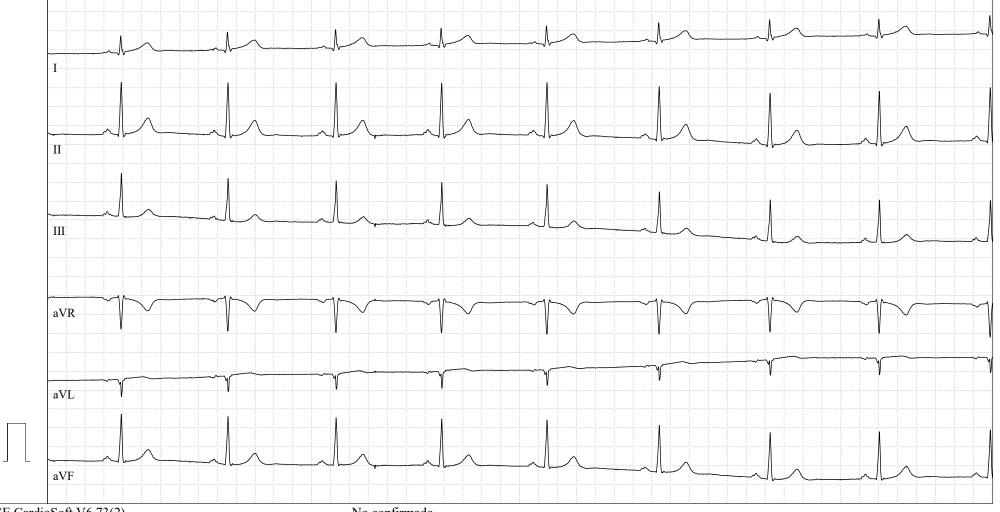

Médico presente: Dr. Adolfo Muñoz



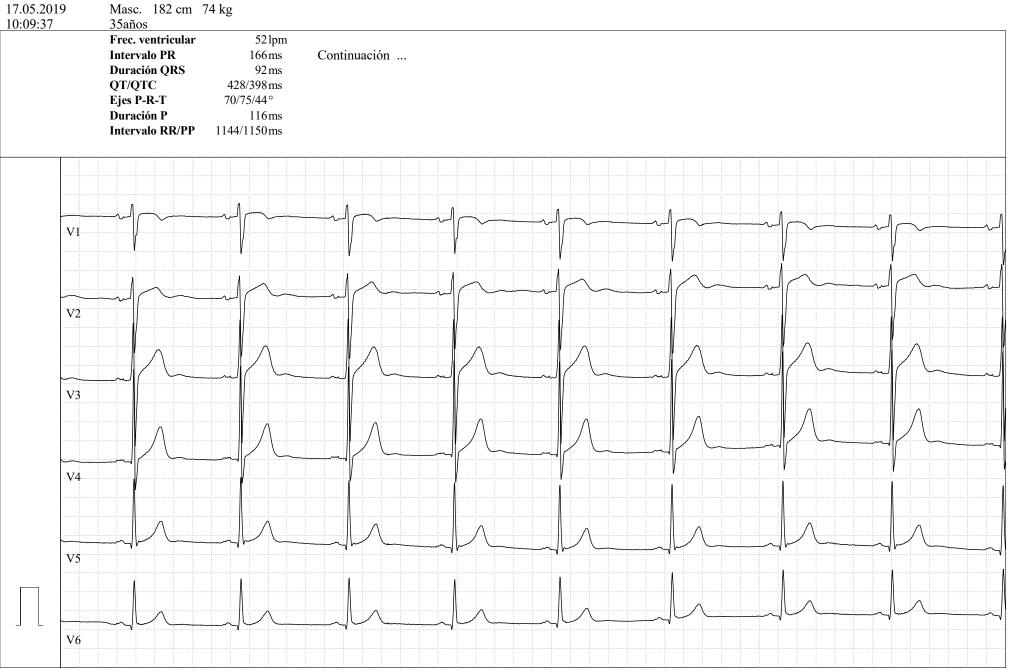

Médico presente: Dr. Adolfo Muñoz