

Diabetic Retinopathy Report

Patient MRN: 17115516

Gender: Male

Age: 48

Patient Name: Pradeep Garg

Doctor: Doctor N/A

Date: 10 Jan 2025

Result DR: **No signs of DR detected. Re-examine after 12 months.**



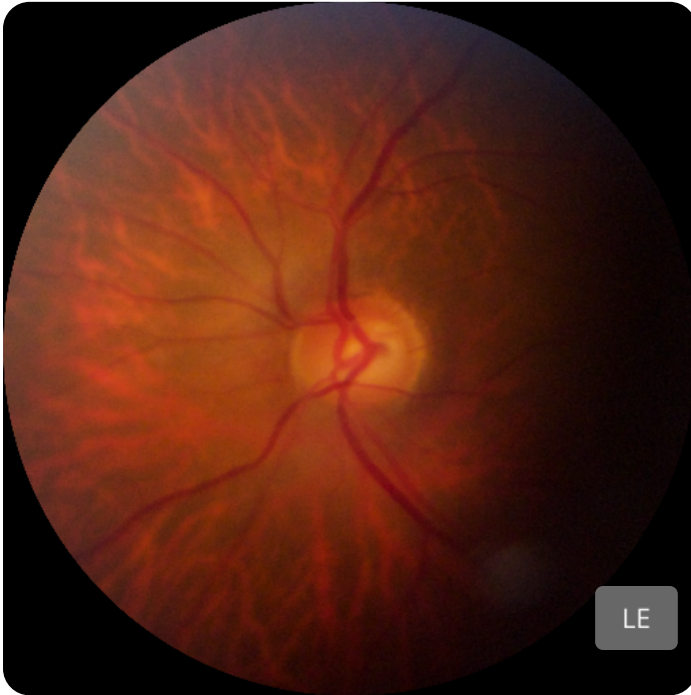

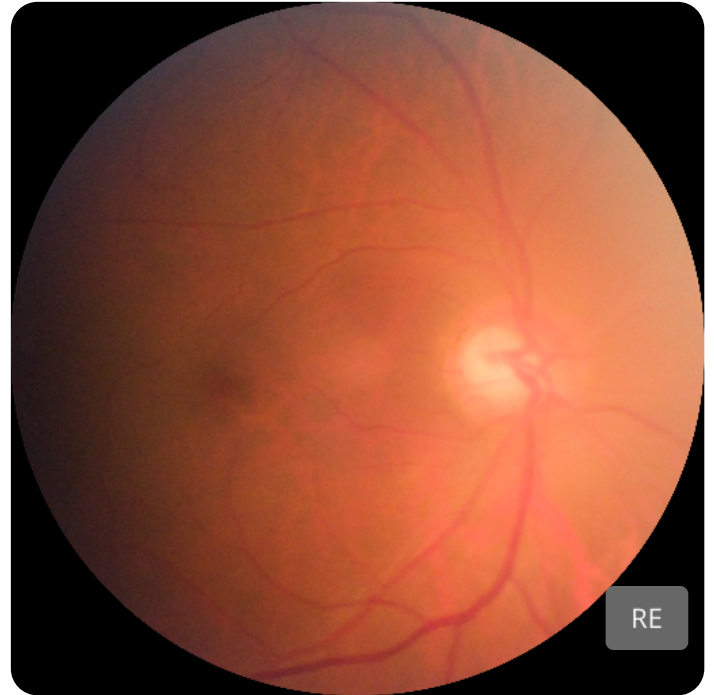

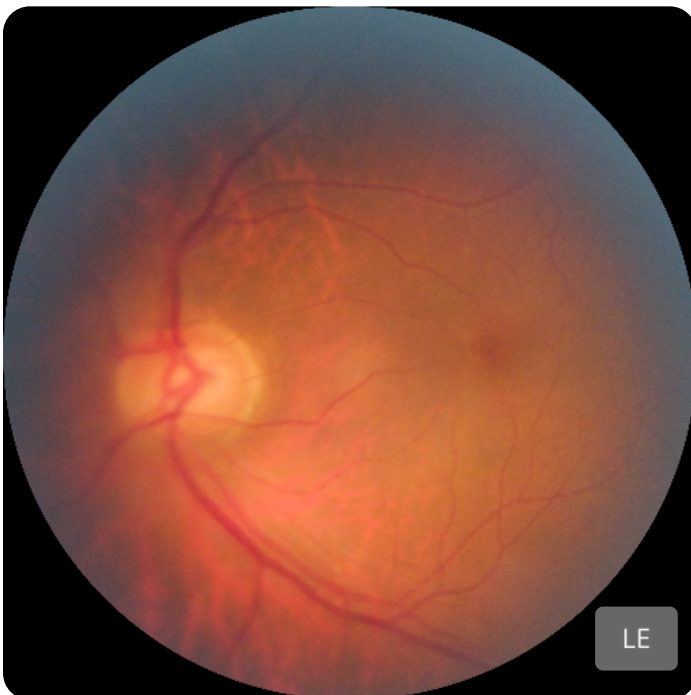

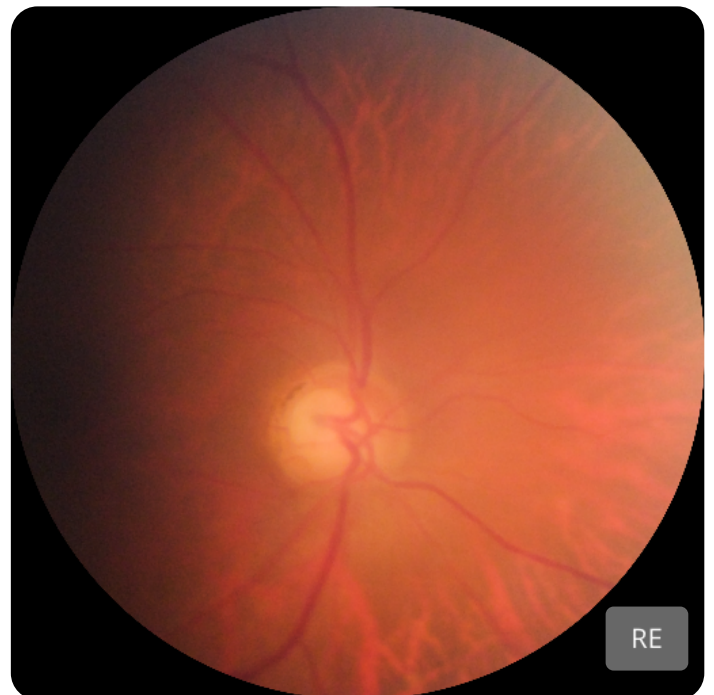

Medios AI is a physician assist software, not a replacement for an ophthalmologist's diagnosis. The results are only indicative of a high probability of Moderate NPDR or more severe disease. This report does not screen for any medical or vision conditions apart from Diabetic Retinopathy. The images on this report are only thumbnails and must not be used for diagnostic purposes. Any heat maps shown are only indicative of some probable areas of abnormality.

Doctor's Signature

Glaucoma Screening Report

PATIENT DETAILS

Name: **Pradeep Garg**

MRN: **17115516**

Age: **48**

Doctor: **Doctor N/A**

Gender: **Male**

Date: **10 Jan 2025**

SCREENING RESULT

Right Eye

VCDR - 0.74 (Borderline High)

Left Eye

VCDR - 0.70 (Borderline High)

Disc Suspect (High vCDR) - Referral suggested for further evaluation

FUNDUS IMAGES

Right Eye

Left Eye



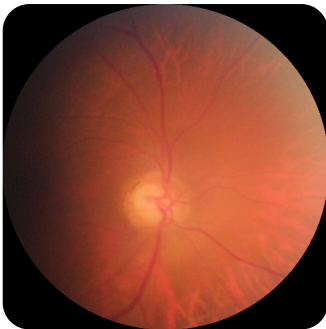

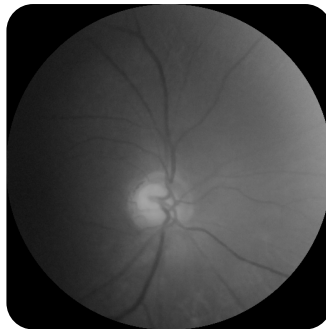

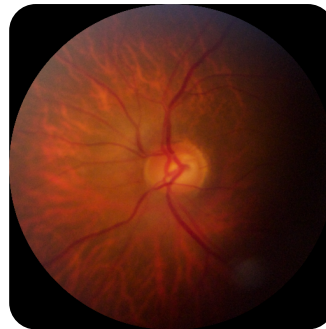

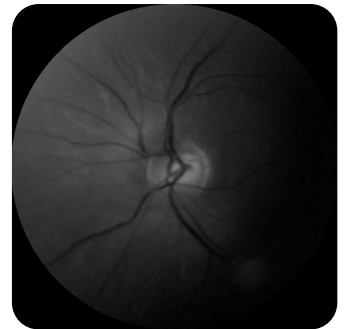

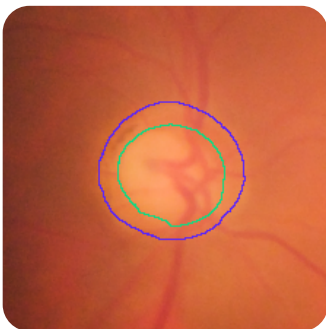

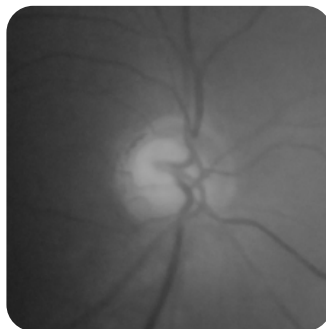

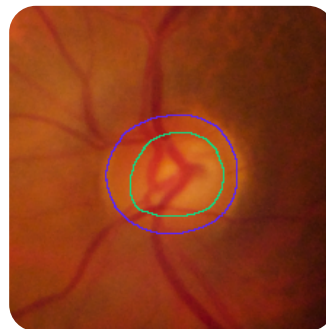

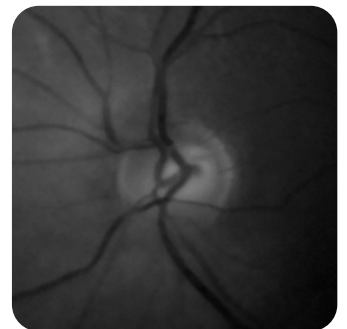

Medios AI is a physician assist software, not a replacement for an ophthalmologist's diagnosis. The results are only indicative of a high probability of Glaucoma/Suspicion of Glaucoma. This report does not screen for any medical or vision conditions apart from glaucoma. The images on this report are only thumbnails and must not be used for diagnostic purposes. Any heat maps shown are only indicative of some probable areas of abnormality. The physician is not responsible for the system-generated contents of this report.

Doctor's Signature