

Diabetic Retinopathy Report

Patient MRN: 17122254

Gender: Female

Age: 48

Patient Name: harinder

Doctor: Doctor N/A

Date: 03 Jun 2025

Result DR: **No signs of DR detected. Re-examine after 12 months.**



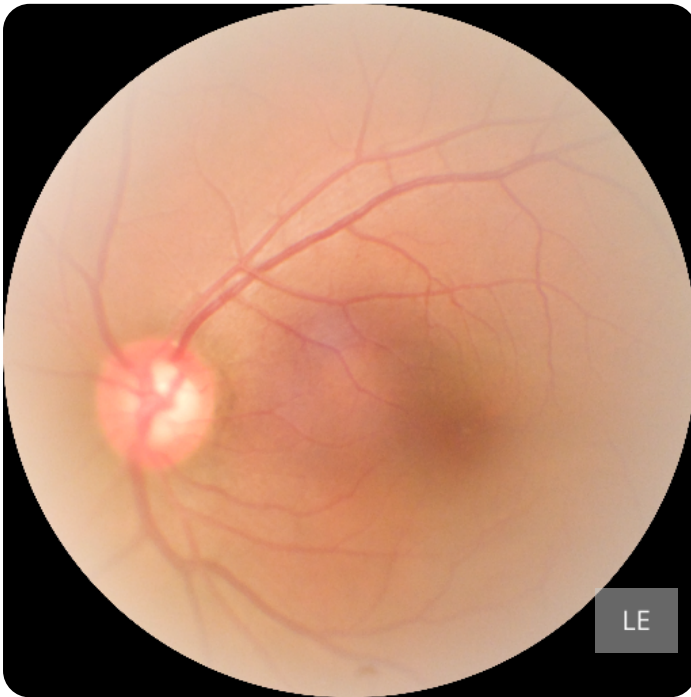

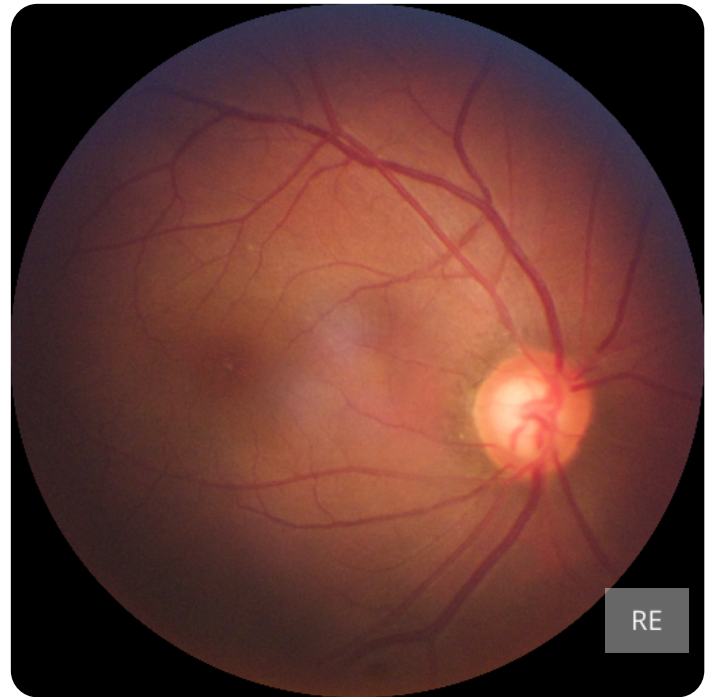

Doctor's Signature

Warning: Images insufficient for accurate DR screening

Medios AI is a physician assist software, not a replacement for an ophthalmologist's diagnosis. The results are only indicative of a high probability of Moderate NPDR or more severe disease. This report does not screen for any medical or vision conditions apart from Diabetic Retinopathy. The images on this report are only thumbnails and must not be used for diagnostic purposes. Any heat maps shown are only indicative of some probable areas of abnormality.

Glaucoma Screening Report

PATIENT DETAILS

Name: **harinder**

MRN: **17122254**

Age: **48**

Doctor: **Doctor N/A**

Gender: **Female**

Date: **03 Jun 2025**

SCREENING RESULT

Right Eye

VCDR - 0.78 (Borderline High)

Left Eye

VCDR - 0.73 (Borderline High)

Referable Glaucoma - Refer immediately for further glaucoma evaluation

FUNDUS IMAGES

Right Eye

Left Eye



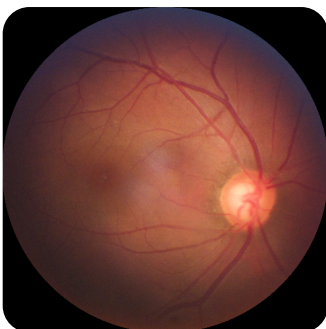

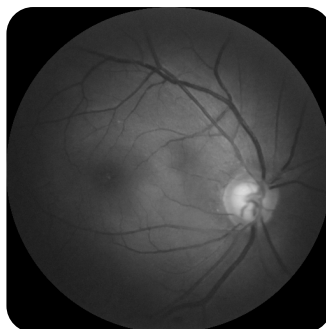

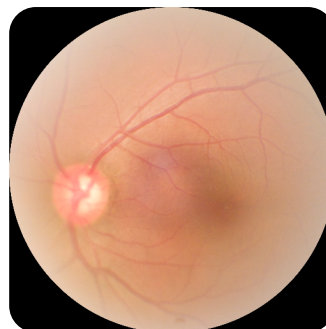

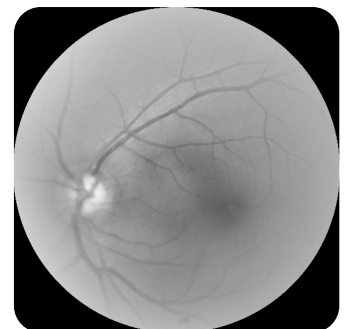

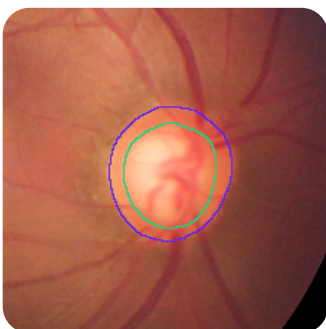

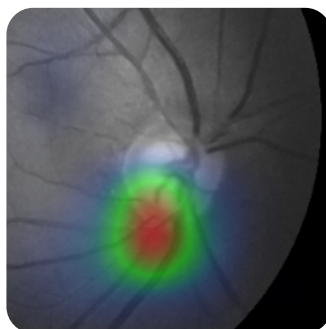

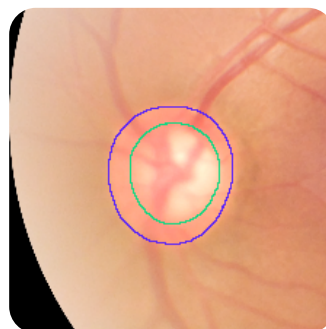

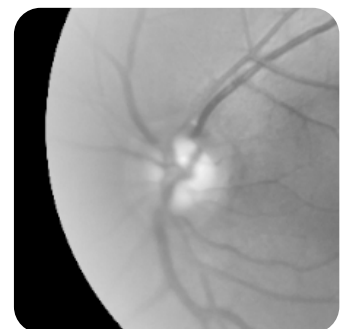

Medios AI is a physician assist software, not a replacement for an ophthalmologist's diagnosis. The results are only indicative of a high probability of Glaucoma/Suspicion of Glaucoma. This report does not screen for any medical or vision conditions apart from glaucoma. The images on this report are only thumbnails and must not be used for diagnostic purposes. Any heat maps shown are only indicative of some probable areas of abnormality. The physician is not responsible for the system-generated contents of this report.

Doctor's Signature