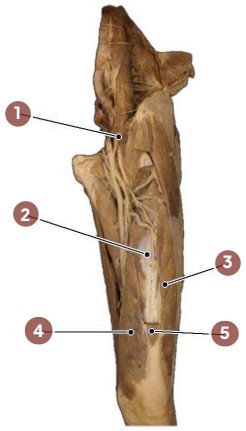
Lower Limb: Muscles, Nerves and Vessels

Competency 127 and the lab muscle list: thigh, gluteal region and leg on the cadaver, with the nerves and vessels that run with them. Name _____

A. Anterior thigh and the femoral triangle (cadaver) COMPETENCY 127, LAB



Cadaver, anterior thigh, deep



Cadaver, femoral triangle

1 _____
2 _____
3 _____
4 _____
5 _____

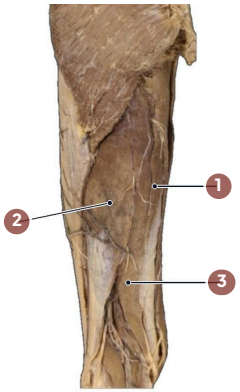
1 _____
2 _____
3 _____

FILL IN

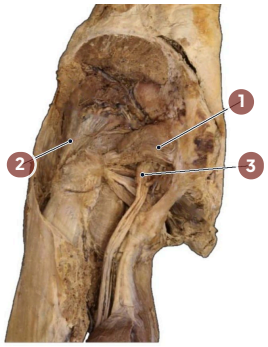
Quadriceps femoris = _____
Quadriceps action: _____
Iliopsoas action: _____
Triangle borders: _____
Lateral to medial: _____
Femoral artery was the _____

Extra notes and drawings

B. Gluteal region and posterior thigh (cadaver) COMPETENCY 127, LAB



Cadaver, posterior thigh: the hamstrings



Cadaver, deep gluteal region: sciatic nerve

1 _____
2 _____
3 _____

1 _____
2 _____
3 _____

FILL IN

Hamstrings = _____
Hamstring actions: _____
Gluteus maximus: _____
Gluteus medius: _____
Sciatic nerve leaves the pelvis through the _____
Runs deep to _____
Splits above the knee into _____

Extra notes and drawings

Lower Limb: Muscles, Nerves and Vessels STRUCTURE NOTES

A. Anterior thigh and the femoral triangle (cadaver) · Competency 127, lab · one card per numbered structure, same lines as the slide · page 1 of 2. Write the name, fill each line as we go; muscles show the bones with origin (rust) and insertion (blue) shaded.

Name _____

1 _____

Def _____

Origin _____

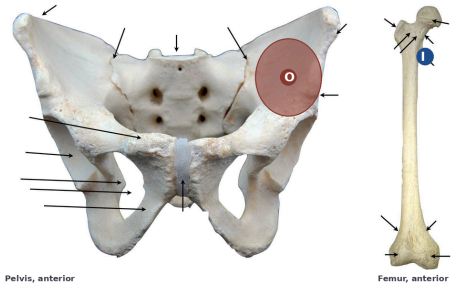
Insertion _____

Action _____

Nerve (info only) _____

Blood supply (info only) _____

Clinical _____



O origin · I insertion · name the shaded spots above

2 _____

Def _____

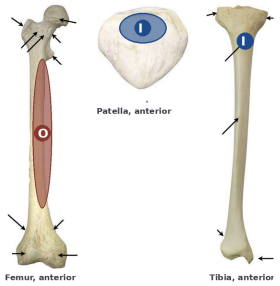
Origin _____

Insertion _____

Action _____

Nerve (info only) _____

Blood supply (info only) _____



O origin · I insertion · name the shaded spots above

3 _____

Def _____

Origin _____

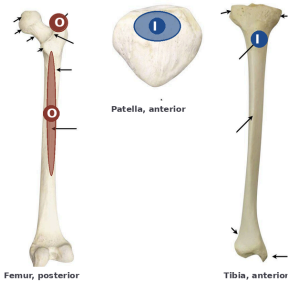
Insertion _____

Action _____

Nerve (info only) _____

Blood supply (info only) _____

Clinical _____



O origin · I insertion · name the shaded spots above

4 _____

Def _____

Origin _____

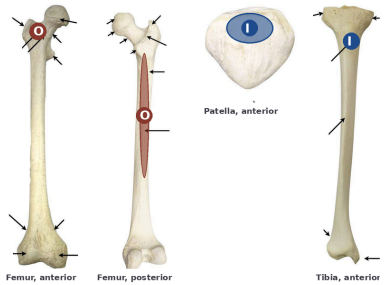
Insertion _____

Action _____

Nerve (info only) _____

Blood supply (info only) _____

Clinical _____



O origin · I insertion · name the shaded spots above

5 _____

Def _____

Origin _____

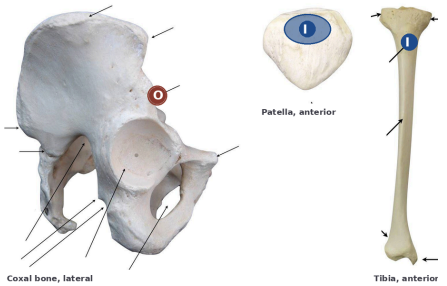
Insertion _____

Action _____

Nerve (info only) _____

Blood supply (info only) _____

Clinical _____



O origin · I insertion · name the shaded spots above

1 _____

Def _____

Origin _____

Location _____

Supplies _____

Clinical _____

2 _____

Def _____

Location _____

Receives _____

Course _____

Clinical _____

Lower Limb: Muscles, Nerves and Vessels STRUCTURE NOTES

A. Anterior thigh and the femoral triangle (cadaver) · Competency 127, lab · one card per numbered structure, same lines as the slide · page 2 of 2. Write the name, fill each line as we go; muscles show the bones with origin (rust) and insertion (blue) shaded.

Name _____

3 _____

Def _____

Origin _____

Course _____

Supplies _____

Borders _____

Clinical _____

Lower Limb: Muscles, Nerves and Vessels STRUCTURE NOTES

B. Gluteal region and posterior thigh (cadaver) · Competency 127, lab · one card per numbered structure, same lines as the slide · page 1 of 2. Name _____

Write the name, fill each line as we go; muscles show the bones with origin (rust) and insertion (blue) shaded.

1 _____

Def _____

Origin _____

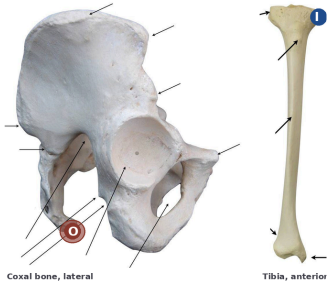
Insertion _____

Action _____

Nerve (info only) .....

Blood supply (info only) .....

Borders _____



O origin · I insertion · name the shaded spots above

2 _____

Def _____

Origin _____

Insertion _____

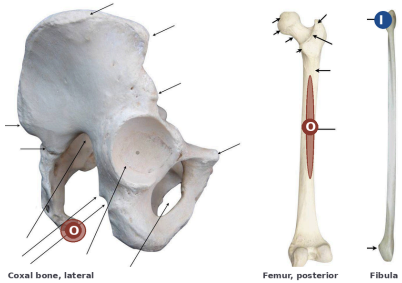
Action _____

Nerve (info only) .....

Blood supply (info only) .....

Borders _____

Clinical _____



O origin · I insertion · name the shaded spots above

3 _____

Def _____

Origin _____

Insertion _____

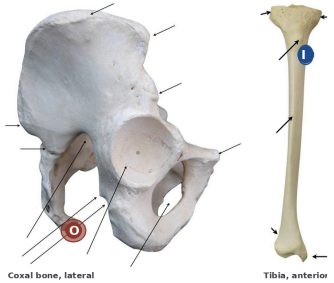
Action _____

Nerve (info only) .....

Blood supply (info only) .....

Borders _____

Clinical _____



O origin · I insertion · name the shaded spots above

Lower Limb: Muscles, Nerves and Vessels STRUCTURE NOTES

B. Gluteal region and posterior thigh (cadaver) · Competency 127, lab · one card per numbered structure, same lines as the slide · page 2 of 2. Write the name, fill each line as we go; muscles show the bones with origin (rust) and insertion (blue) shaded.

Name _____

1 _____

Def _____

Origin _____

Insertion _____

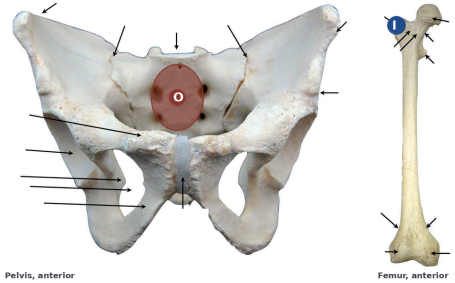
Action _____

Nerve (info only) .....

Blood supply (info only) .....

Borders _____

Clinical _____



O origin · I insertion · name the shaded spots above

2 _____

Def _____

Origin _____

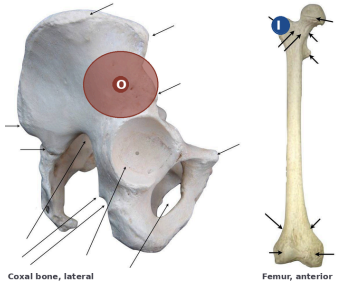
Insertion _____

Action _____

Nerve (info only) .....

Blood supply (info only) .....

Clinical _____



O origin · I insertion · name the shaded spots above

3 _____

Def _____

Origin _____

Course _____

Branches _____

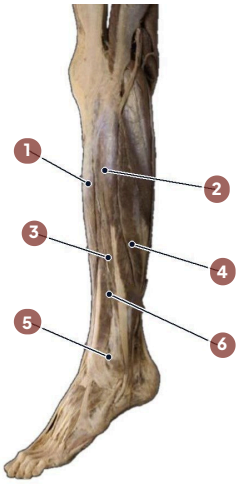
Supplies _____

Clinical _____

Lower Limb: Muscles, Nerves and Vessels

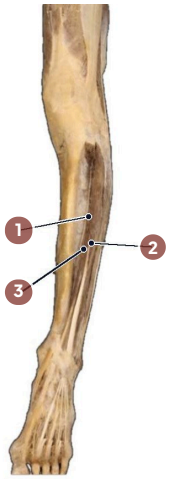
Competency 127 and the lab muscle list: thigh, gluteal region and leg on the cadaver, with the nerves and vessels that run with them. Name _____

C. Anterior and lateral leg (cadaver) COMPETENCY 127, LAB



Cadaver, lateral leg

1 _____
2 _____
3 _____
4 _____
5 _____
6 _____



Cadaver, anterior leg, deeper

1 _____
2 _____
3 _____

FILL IN

Anterior leg muscles _____

Fibularis longus and brevis _____

Common fibular nerve wraps the _____

Deep branch runs the _____

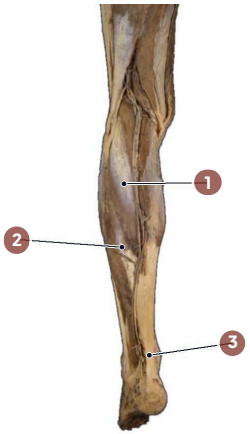
Superficial branch runs the _____

Injury at the fibular neck: _____

Anterior tibial artery becomes _____

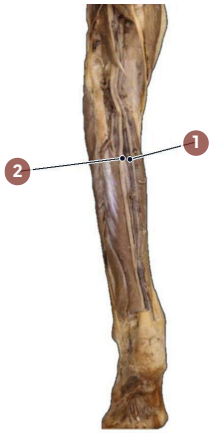
Extra notes and drawings

D. Posterior leg, and the veins (cadaver) COMPETENCY 127, LAB



Cadaver, posterior leg

1 _____
2 _____
3 _____



Cadaver, deep posterior leg

1 _____
2 _____

FILL IN

Gastrocnemius and soleus _____

They share the _____

Behind the medial malleolus: _____

Deep veins run with the _____

Great saphenous vein: _____

Small saphenous vein: _____

Artery renamed at: _____

Extra notes and drawings

Lower Limb: Muscles, Nerves and Vessels STRUCTURE NOTES

C. Anterior and lateral leg (cadaver) · Competency 127, lab · one card per numbered structure, same lines as the slide · page 1 of 2. Write the name, fill each line as we go; muscles show the bones with origin (rust) and insertion (blue) shaded.

Name _____

1 _____

Def _____

Origin _____

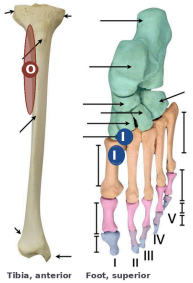
Insertion _____

Action _____

Nerve (info only) .....

Blood supply (info only) .....

Clinical _____



O origin · I insertion · name the shaded spots above

2 _____

Def _____

Origin _____

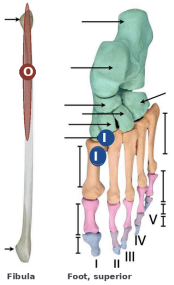
Insertion _____

Action _____

Nerve (info only) .....

Blood supply (info only) .....

Clinical _____



O origin · I insertion · name the shaded spots above

3 _____

Def _____

Course _____

Supplies _____

Clinical _____

4 _____

Def _____

Origin _____

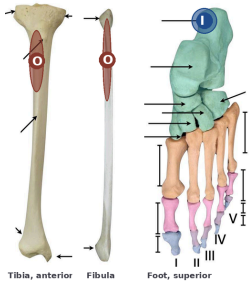
Insertion _____

Action _____

Nerve (info only) .....

Blood supply (info only) .....

Clinical _____



O origin · I insertion · name the shaded spots above

5 _____

Def _____

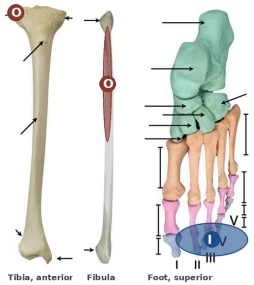
Origin _____

Insertion _____

Action _____

Nerve (info only) .....

Blood supply (info only) .....



O origin · I insertion · name the shaded spots above

6 _____

Def _____

Origin _____

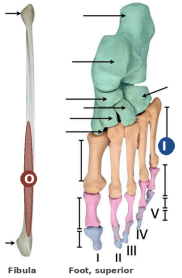
Insertion _____

Action _____

Nerve (info only) .....

Blood supply (info only) .....

Clinical _____



O origin · I insertion · name the shaded spots above

Lower Limb: Muscles, Nerves and Vessels STRUCTURE NOTES

C. Anterior and lateral leg (cadaver) · Competency 127, lab · one card per numbered structure, same lines as the slide · page 2 of 2. Write the name, fill each line as we go; muscles show the bones with origin (rust) and insertion (blue) shaded.

Name _____

1 _____

Def _____

Course _____

Supplies _____

Clinical _____

2 _____

Def _____

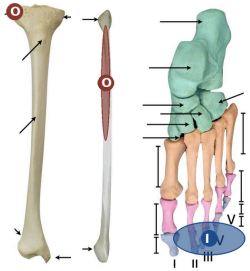
Origin _____

Insertion _____

Action _____

Nerve (info only) .....

Blood supply (info only) .....



Lower Limb: Muscles, Nerves and Vessels STRUCTURE NOTES

D. Posterior leg, and the veins (cadaver) · Competency 127, lab · one card per numbered structure, same lines as the slide. Write the name, fill each line as we go; muscles show the bones with origin (rust) and insertion (blue) shaded.

Name _____

1 _____

Def _____

Origin _____

Insertion _____

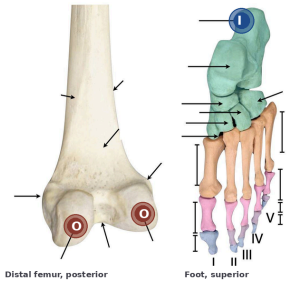
Action _____

Nerve (info only) _____

Blood supply (info only) _____

Borders _____

Clinical _____



O origin · I insertion · name the shaded spots above

2 _____

Def _____

Origin _____

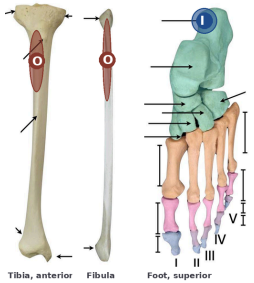
Insertion _____

Action _____

Nerve (info only) _____

Blood supply (info only) _____

Clinical _____



O origin · I insertion · name the shaded spots above

3 _____

Def _____

Contributing structures _____

Insertion _____

Function _____

Clinical _____

1 _____

Def _____

Course _____

Supplies _____

Clinical _____

2 _____

Def _____

Course _____

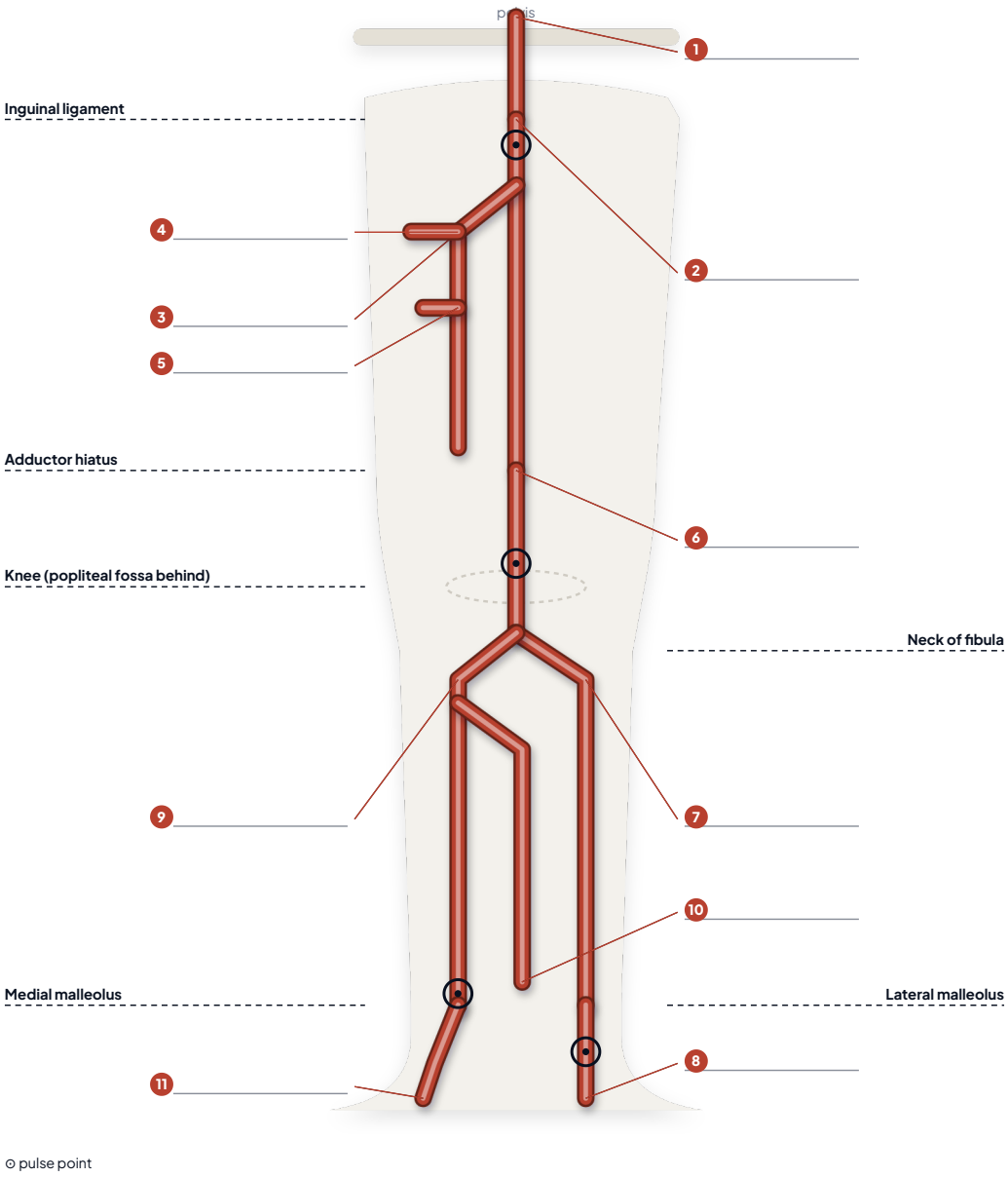
Supplies _____

Clinical _____

Lower Limb: Arteries map MAP

One trunk, renamed at each landmark. Pulse points marked with a ring. Dashed lines are landmarks: use them to tell where you are. Number each segment on the list.

Name _____



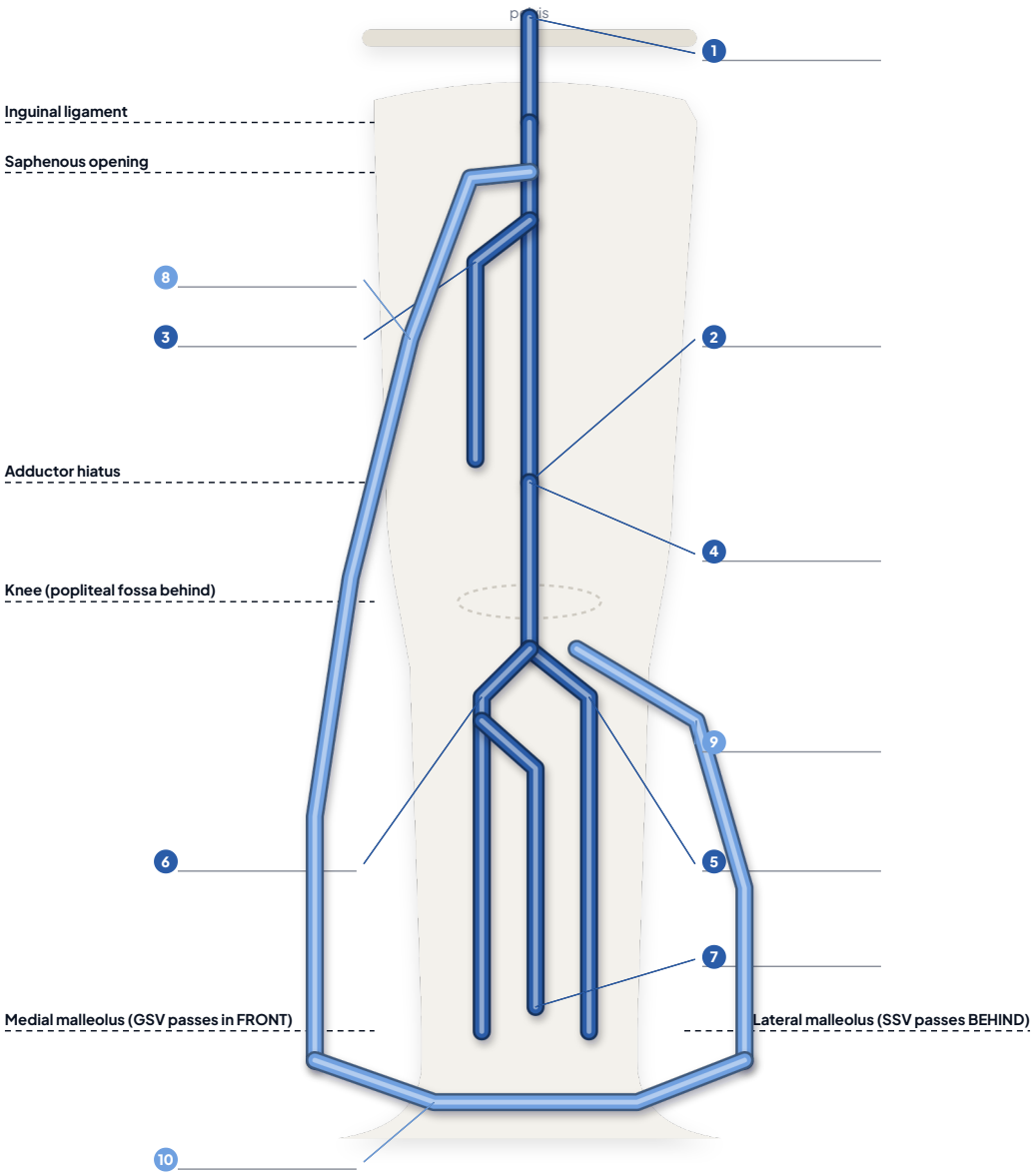
⊙ pulse point

1. _____
2. _____
3. _____
4. _____
5. _____
6. _____
7. _____
8. _____
9. _____
10. _____
11. _____

Lower Limb: Veins map MAP

Deep veins run with the arteries and share their names (dark blue). Superficial veins (light blue) run in the skin and drain into them. Dashed lines are landmarks: use them to tell where you are. Number each segment on the list.

Name _____

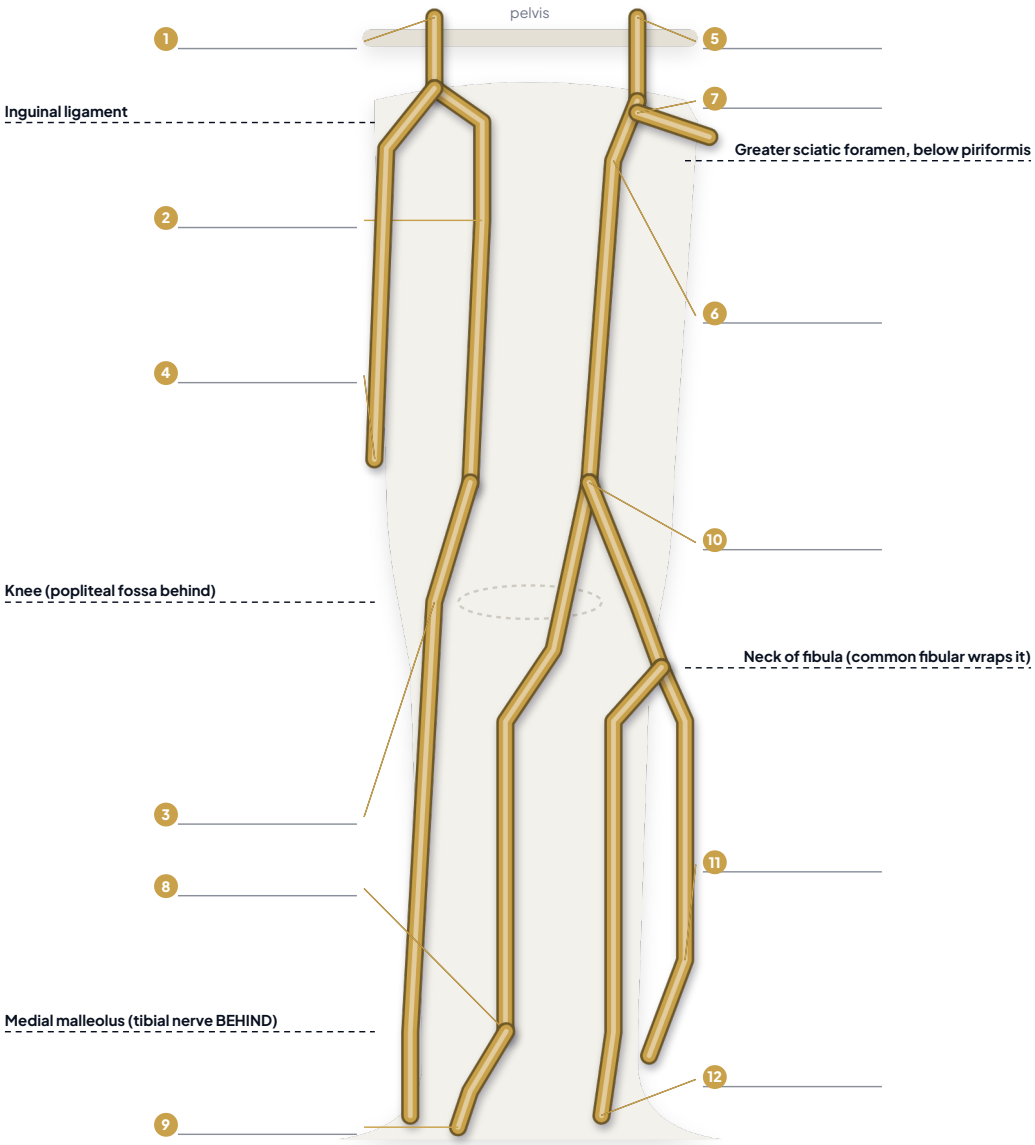


1. _____
2. _____
3. _____
4. _____
5. _____
6. _____
7. _____
8. _____
9. _____
10. _____

Lower Limb: Nerves map MAP

Two plexuses, two routes down: femoral in front, sciatic behind. Every renaming happens at a landmark. Dashed lines are landmarks: use them to tell where you are. Number each segment on the list.

Name _____



1. _____
2. _____
3. _____
4. _____
5. _____
6. _____
7. _____
8. _____
9. _____
10. _____
11. _____
12. _____

Lymphatic System

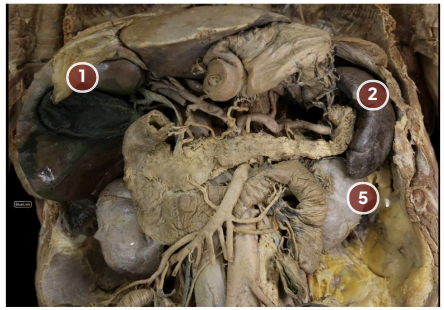
Competencies 105 to 108: the route lymph takes, vessel and node structure, primary and secondary organs, disorders.

Name _____

A. The route lymph takes (draw it) and the spleen (cadaver) COMPETENCY 105, 107

ONE-WAY ROUTE, IN ORDER

1. _____
2. _____
3. _____
4. _____
5. _____
6. _____



Cadaver, upper abdomen: find the spleen

FILL IN

Lymph is _____

Right lymphatic duct drains _____

Thoracic duct drains _____

Lymph moves with no pump by _____

1 _____

2 _____

5 _____

SPLEEN

Sits _____

White pulp: _____

Red pulp: _____

Extra notes and drawings

B. Lymphatic capillary, collecting vessel, lymph node (draw it) COMPETENCY 106

LYMPH NODE, OUTSIDE IN

Capsule: _____

Cortex: _____

Medulla: _____

Afferent vessels enter _____

Efferent vessels leave _____

Hilum: _____

CAPILLARY AND VESSEL

Lymphatic capillary wall: _____

Collecting vessels have _____

Lacteals are lymphatic capillaries in _____

DRAW: ONE LYMPH NODE WITH CAPSULE, CORTEX, MEDULLA, AFFERENT VESSELS ENTERING AND EFFERENT VESSELS LEAVING THE HILUM

Extra notes and drawings

Lymphatic System STRUCTURE NOTES

A. The route lymph takes (draw it) and the spleen (cadaver) · Competency 105, 107 · one card per numbered structure, same lines as the slide. Write the name, fill each line as we go; muscles show the bones with origin (rust) and insertion (blue) shaded.

Name _____

1 _____

Def _____

Location _____

Blood supply (info only) .....

Note _____

2 _____

Def _____

Location _____

Borders _____

Parts _____

Blood supply (info only) .....

Function _____

Clinical _____

5 _____

Def _____

Location _____

Borders _____

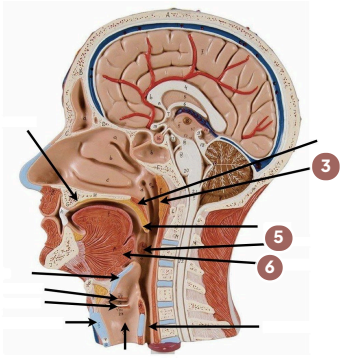
Blood supply (info only) .....

Lymphatic System

Competencies 105 to 108: the route lymph takes, vessel and node structure, primary and secondary organs, disorders.

Name _____

C. Primary and secondary organs COMPETENCY 107

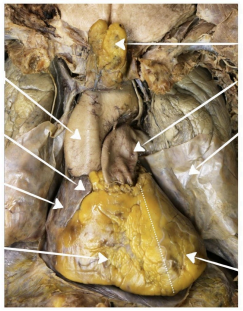


Model, midsagittal head: find the three tonsils

3 _____

5 _____

6 _____



Cadaver, chest opened: find the thymus

1 _____

FILL IN

Primary organs: _____

Secondary organs: _____

Thymus: _____

Pharyngeal tonsil: _____

Palatine tonsils: _____

Lingual tonsil: _____

MALT: _____

Extra notes and drawings

D. Disorders: which structure does each one affect?

COMPETENCY 108

DISORDER: STRUCTURE, WHAT CHANGES

Edema: _____

Lymphedema: _____

Lymphadenopathy: _____

Lymphoma: _____

Splenomegaly: _____

Tonsillitis: _____

DRAW: THE BODY IN OUTLINE, THE THORACIC DUCT AND RIGHT LYMPHATIC DUCT, AND SHADE THE QUARTER THE RIGHT DUCT DRAINS

Extra notes and drawings

Lymphatic System STRUCTURE NOTES

C. Primary and secondary organs · Competency 107 · one card per numbered structure, same lines as the slide. Write the name, fill each line as we go; muscles show the bones with origin (rust) and insertion (blue) shaded.

Name _____

3 _____

Def _____

Location _____

Function _____

Clinical _____

5 _____

Def _____

Location _____

Blood supply (info only) .....

Function _____

Clinical _____

6 _____

Def _____

Location _____

1 _____

Def _____

Location _____

Borders _____

Blood supply (info only) .....

Function _____

Clinical _____