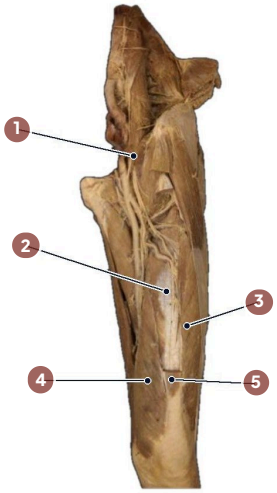
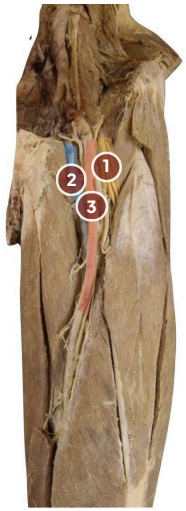
Lower Limb: Muscles, Nerves and Vessels

Competency 127 and the lab muscle list: thigh, gluteal region and leg on the cadaver, with the nerves and vessels that run with them. Name _____

A. Anterior thigh and the femoral triangle (cadaver) COMPETENCY 127, LAB



Cadaver, anterior thigh, deep



Cadaver, femoral triangle

L IN

adriceps femoris = _____

adriceps action: _____

psoas action: _____

ıngle borders: _____

eral to medial: _____

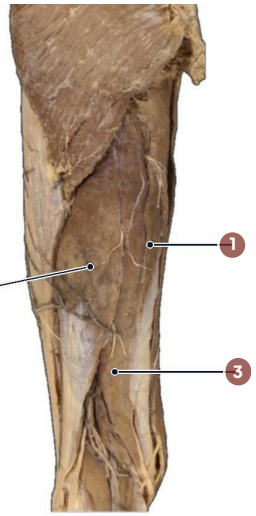
noral artery was the _____

1 _____
2 _____
3 _____
4 _____
5 _____

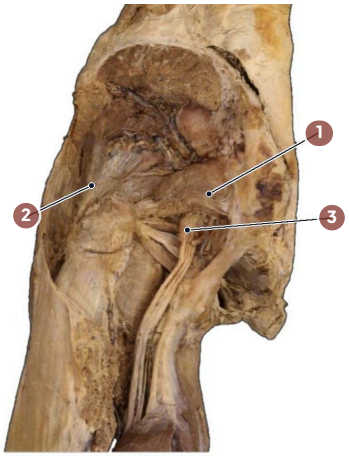
1 _____
2 _____
3 _____

Extra notes and drawings

B. Gluteal region and posterior thigh (cadaver) COMPETENCY 127, LAB



Cadaver, posterior thigh: the hamstrings



Cadaver, deep gluteal region: sciatic nerve

_____

tions: _____

nus: _____

us: _____

eaves the pelvis _____

_____

he knee into _____

1 _____
2 _____
3 _____

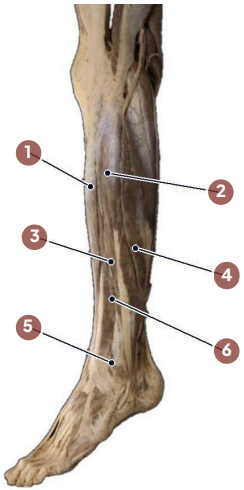
1 _____
2 _____
3 _____

Extra notes and drawings

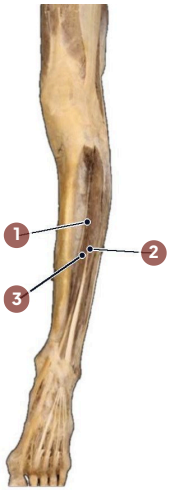
Lower Limb: Muscles, Nerves and Vessels

Competency 127 and the lab muscle list: thigh, gluteal region and leg on the cadaver, with the nerves and vessels that run with them. Name _____

C. Anterior and lateral leg (cadaver) COMPETENCY 127, LAB



Cadaver, lateral leg



Cadaver, anterior leg, deeper

1 _____
2 _____
3 _____
4 _____
5 _____
6 _____

1 _____
2 _____
3 _____

FILL IN

Anterior leg muscles _____

Fibularis longus and brevis _____

Common fibular nerve wraps the _____

Deep branch runs the _____

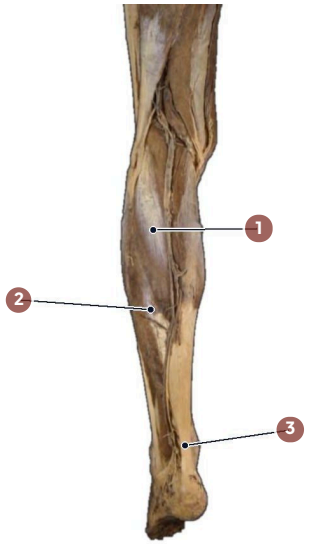
Superficial branch runs the _____

Injury at the fibular neck: _____

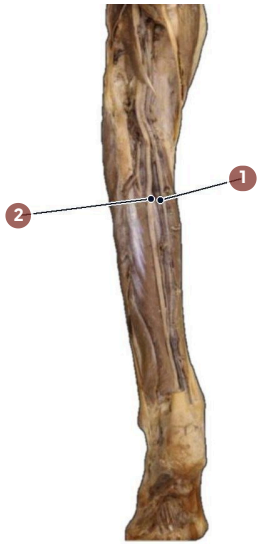
Anterior tibial artery becomes _____

Extra notes and drawings

D. Posterior leg, and the veins (cadaver) COMPETENCY 127, LAB



Cadaver, posterior leg



Cadaver, deep posterior leg

1 _____
2 _____
3 _____

1 _____
2 _____

FILL IN

_____emius and soleus _____

_____re the _____

_____e medial malleolus: _____

_____ns run with the _____

_____phenous vein: _____

_____phenous vein: _____

_____named at: _____

Extra notes and drawings

Lymphatic System

Competencies 105 to 108: the route lymph takes, vessel and node structure, primary and secondary organs, disorders.

Name _____

A. The route lymph takes (draw it) and the spleen (cadaver) COMPETENCY 105, 107

ONE-WAY ROUTE, IN ORDER

1. _____
2. _____
3. _____
4. _____
5. _____
6. _____

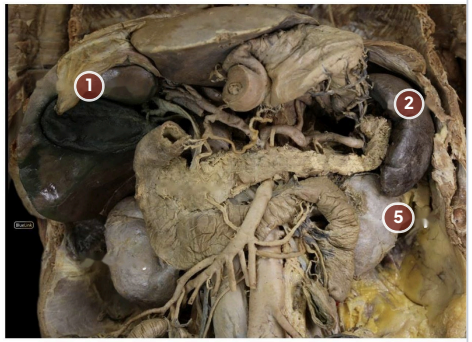
FILL IN

Lymph is _____

Right lymphatic duct drains _____

Thoracic duct drains _____

Lymph moves with no pump by _____



Cadaver, upper abdomen: find the spleen

1. _____
2. _____
5. _____

SPLEEN

Sits _____

White pulp: _____

Red pulp: _____

Extra notes and drawings

B. Lymphatic capillary, collecting vessel, lymph node (draw it) COMPETENCY 106

LYMPH NODE, OUTSIDE IN

Capsule: _____

Cortex: _____

Medulla: _____

Afferent vessels enter _____

Efferent vessels leave _____

Hilum: _____

CAPILLARY AND VESSEL

Lymphatic capillary wall: _____

Collecting vessels have _____

Lacteals are lymphatic capillaries in _____

DRAW: ONE LYMPH NODE WITH CAPSULE, CORTEX, MEDULLA, AFFERENT VESSELS ENTERING AND EFFERENT VESSELS LEAVING THE HILUM

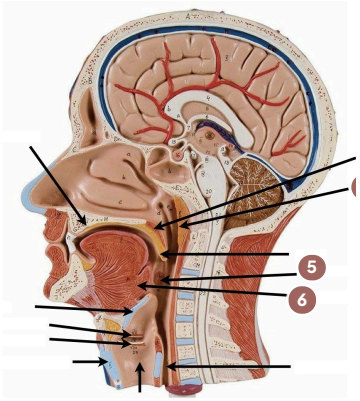
Extra notes and drawings

Lymphatic System

Competencies 105 to 108: the route lymph takes, vessel and node structure, primary and secondary organs, disorders.

Name _____

C. Primary and secondary organs COMPETENCY 107

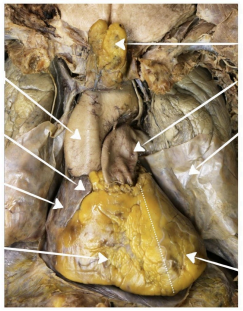


Model, midsagittal head: find the three tonsils

3 _____

5 _____

6 _____



adaver, chest opened: find the thymus

_____

FILL IN

Primary organs: _____

Secondary organs: _____

Thymus: _____

Pharyngeal tonsil: _____

Palatine tonsils: _____

Lingual tonsil: _____

MALT: _____

D. Disorders: which structure does each one affect?

COMPETENCY 108

DISORDER: STRUCTURE, WHAT CHANGES

Edema: _____

Lymphedema: _____

Lymphadenopathy: _____

Lymphoma: _____

Splenomegaly: _____

Tonsillitis: _____

DRAW: THE BODY IN OUTLINE, THE THORACIC DUCT AND RIGHT LYMPHATIC DUCT, AND SHADE THE QUARTER THE RIGHT DUCT DRAINS

Extra notes and drawings

Extra notes and drawings