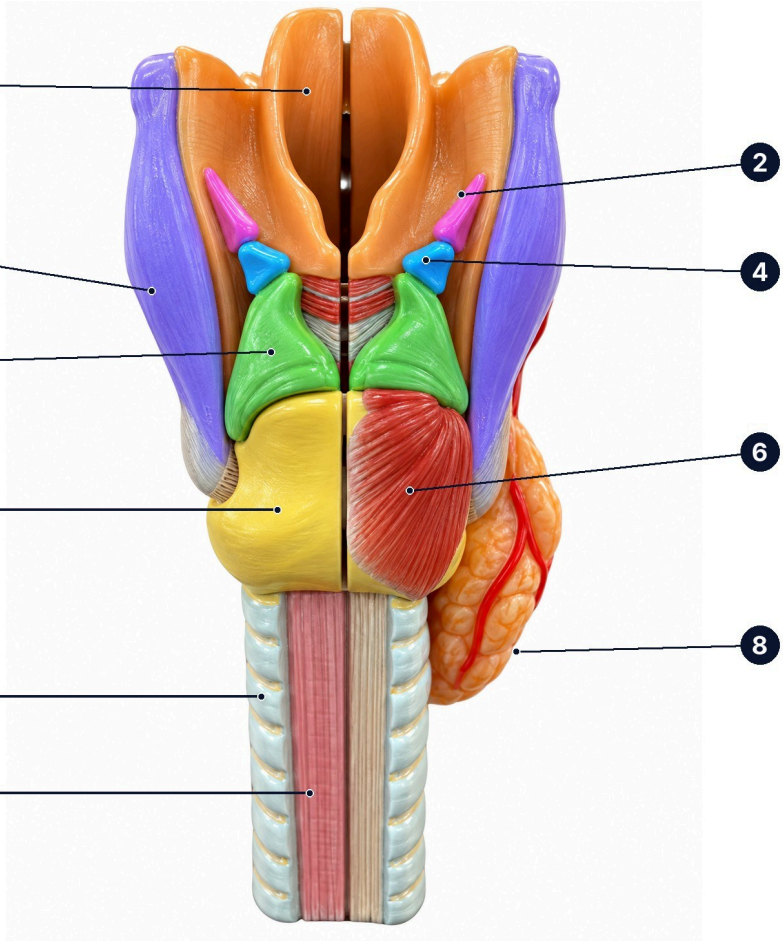
PRACTICE

Larynx, posterior view



1. Name this flap at the top.

2. Name this small cartilage.

3. Name this cartilage.

4. Name this small cartilage.

5. Name this cartilage.

6. Name this muscle.

7. Name this cartilage.

8. Name this gland.

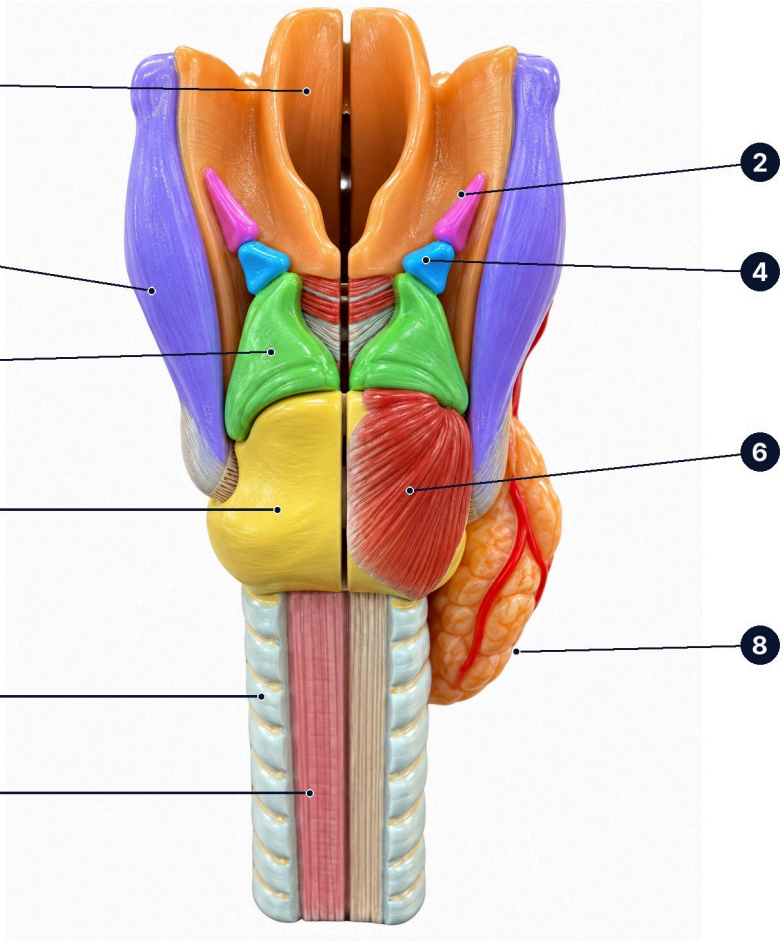
9. Name these rings.

10. Name this muscle.

Write each answer on its line with a dry-erase marker, then flip the card to check.

ANSWER KEY

Larynx, posterior view



1. Name this flap at the top.
   Epiglottis
2. Name this small cartilage.
   Cuneiform cartilage
3. Name this cartilage.
   Thyroid cartilage
4. Name this small cartilage.
   Corniculate cartilage
5. Name this cartilage.
   Arytenoid cartilage
6. Name this muscle.
   Posterior cricoarytenoid muscle
7. Name this cartilage.
   Cricoid cartilage
8. Name this gland.
   Thyroid gland
9. Name these rings.
   Tracheal cartilage (C-ring)
10. Name this muscle.
    Trachealis muscle

Check your answers, then wipe the front clean for the next round.