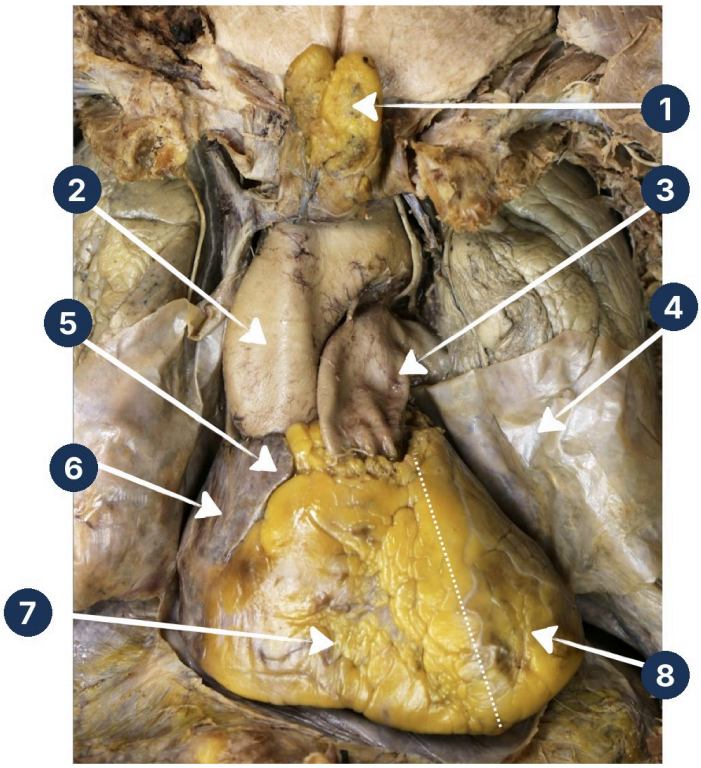
MEDMASTERS ANATOMY ATLAS · HEART · CARD 1 · CADAVER HEART

PRACTICE

# Heart in the chest, front view




1 _____

2 _____

3 _____

4 _____

5 _____

6 _____

7 _____

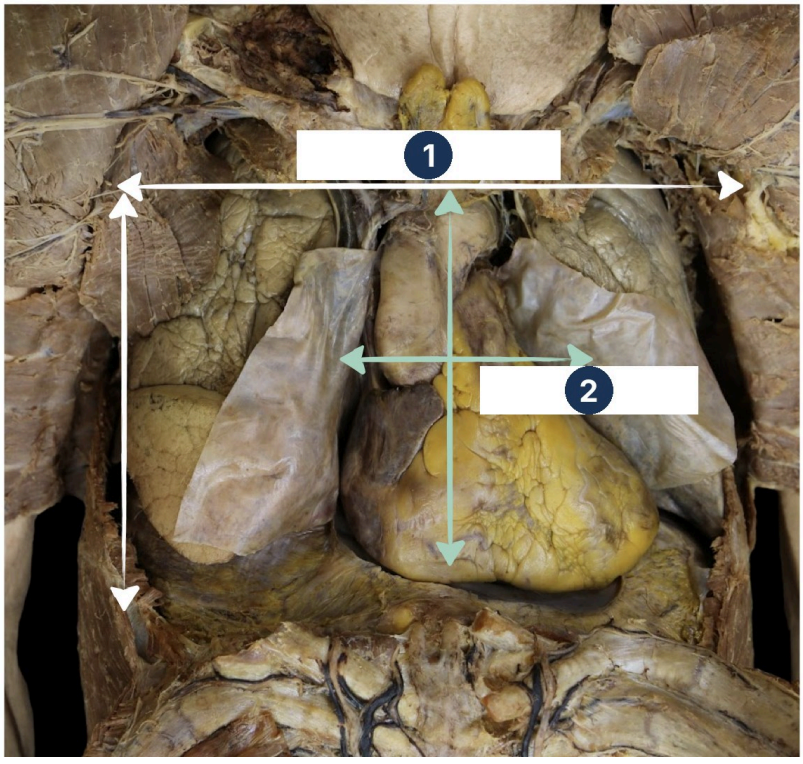
8 _____

Write each answer on its line with a dry-erase marker, then flip the card to check.

MEDMASTERS ANATOMY ATLAS · HEART · CARD 2 · CADAVER HEART

PRACTICE

# Regions of the chest




1 _____

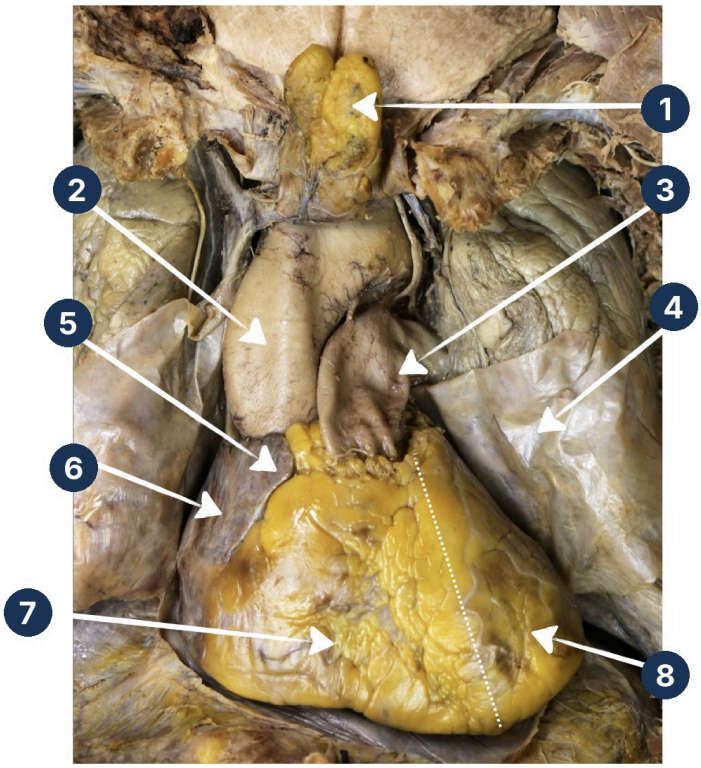
2 _____

Write each answer on its line with a dry-erase marker, then flip the card to check.

MEDMASTERS ANATOMY ATLAS · HEART · CARD 1 · CADAVER HEART

# Heart in the chest, front view

ANSWER KEY



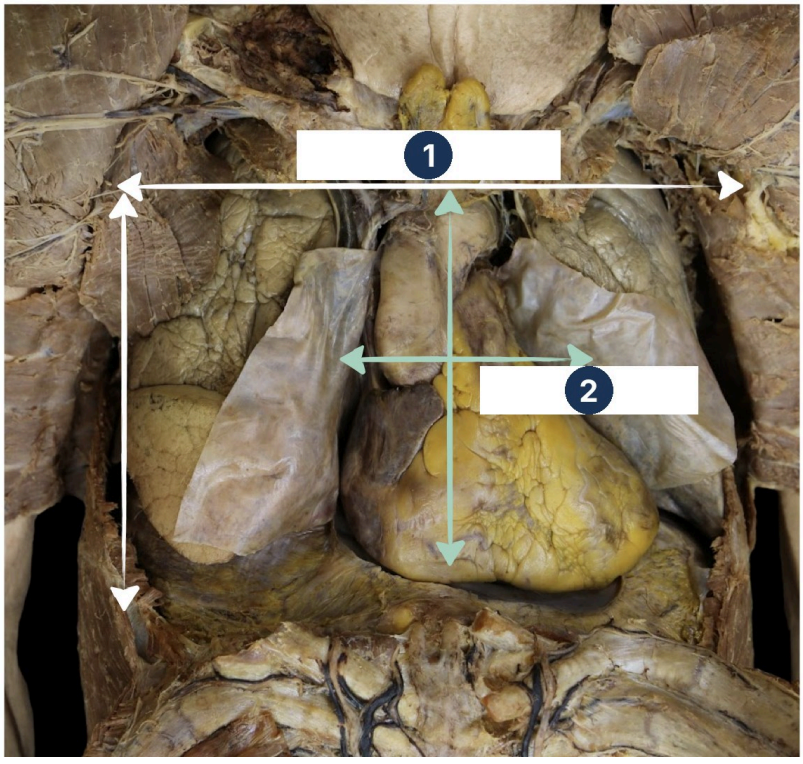

1. Thymus
2. Ascending aorta
3. Pulmonary trunk
4. Fibrous (parietal) pericardium
5. Right auricle
6. Right atrium (beneath the auricle)
7. Right ventricle
8. Left ventricle

Check your answers, then wipe the front clean for the next round.

MEDMASTERS ANATOMY ATLAS · HEART · CARD 2 · CADAVER HEART

# Regions of the chest

ANSWER KEY



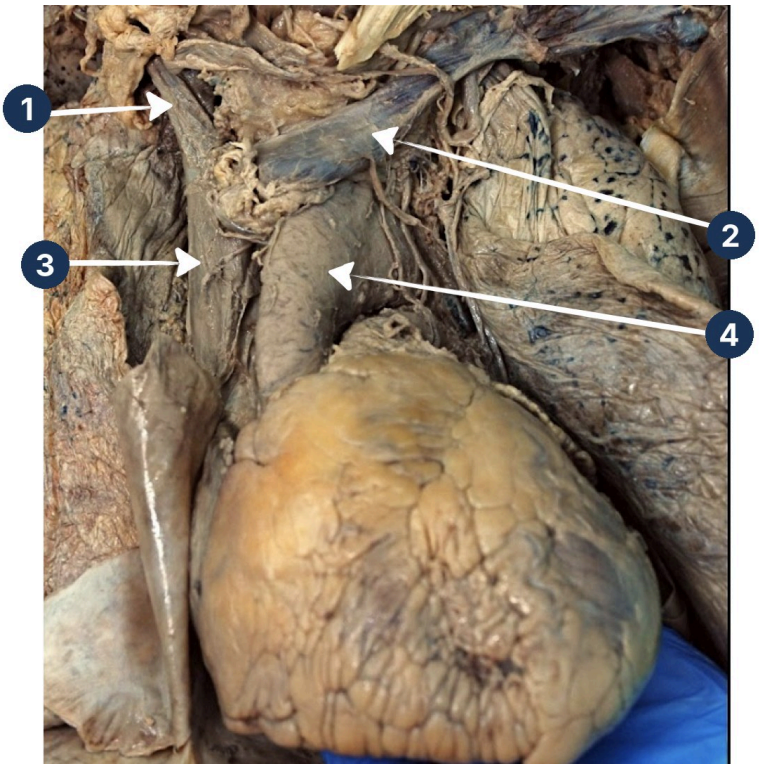

1. Thoracic cavity
2. Mediastinum

Check your answers, then wipe the front clean for the next round.

MEDMASTERS ANATOMY ATLAS · HEART · CARD 3 · CADAVER HEART

PRACTICE

# Great veins above the heart




1 _____

2 _____

3 _____

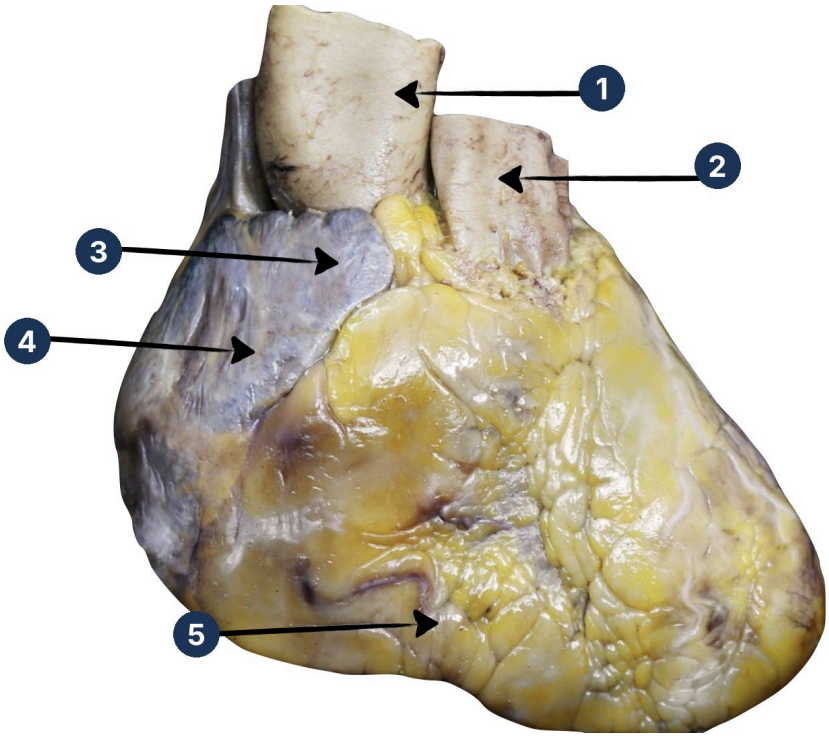
4 _____

Write each answer on its line with a dry-erase marker, then flip the card to check.

MEDMASTERS ANATOMY ATLAS · HEART · CARD 4 · CADAVER HEART

PRACTICE

# Heart, front view




1 _____

2 _____

3 _____

4 _____

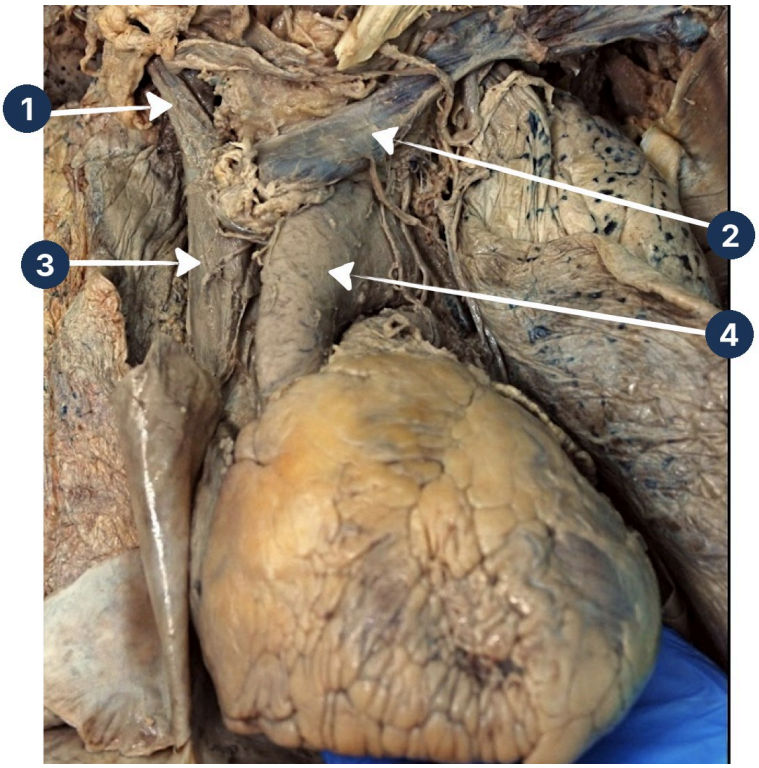
5 _____

Write each answer on its line with a dry-erase marker, then flip the card to check.

MEDMASTERS ANATOMY ATLAS · HEART · CARD 3 · CADAVER HEART

# Great veins above the heart

ANSWER KEY



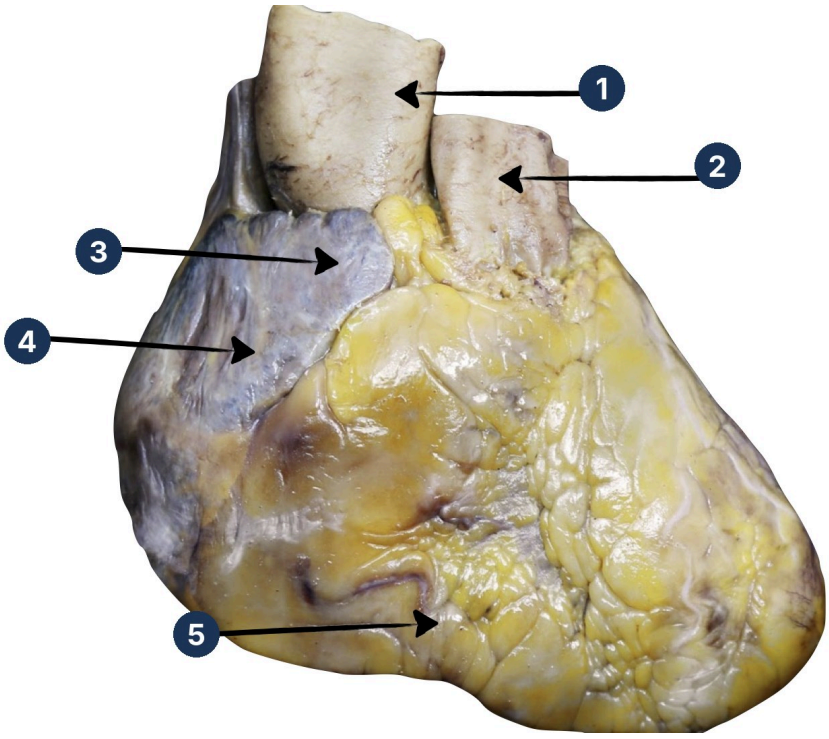

1. Right brachiocephalic vein
2. Left brachiocephalic vein
3. Superior vena cava
4. Aorta / aortic arch

Check your answers, then wipe the front clean for the next round.

MEDMASTERS ANATOMY ATLAS · HEART · CARD 4 · CADAVER HEART

# Heart, front view

ANSWER KEY



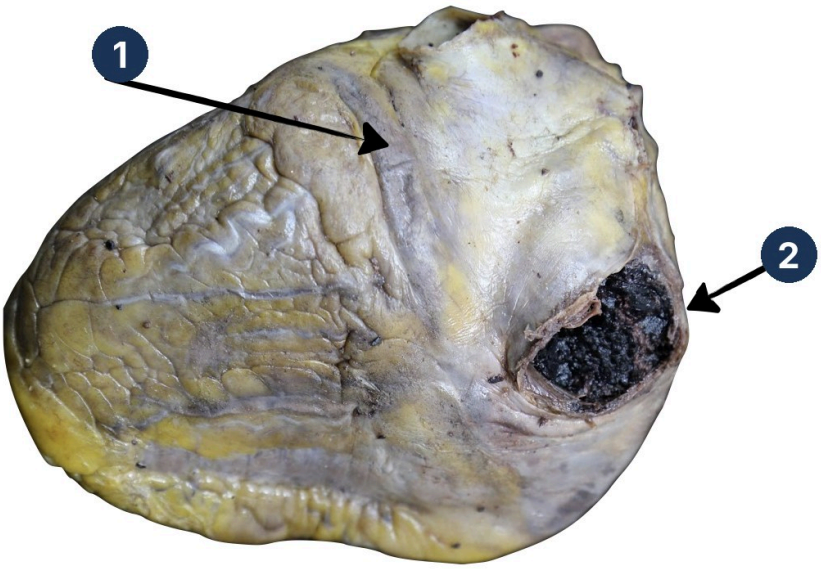

1. Aorta
2. Pulmonary trunk
3. Right auricle
4. Right atrium (underneath the auricle)
5. Right ventricle

Check your answers, then wipe the front clean for the next round.

MEDMASTERS ANATOMY ATLAS · HEART · CARD 5 · CADAVER HEART

# Heart, back view

PRACTICE




1 _____

2 _____

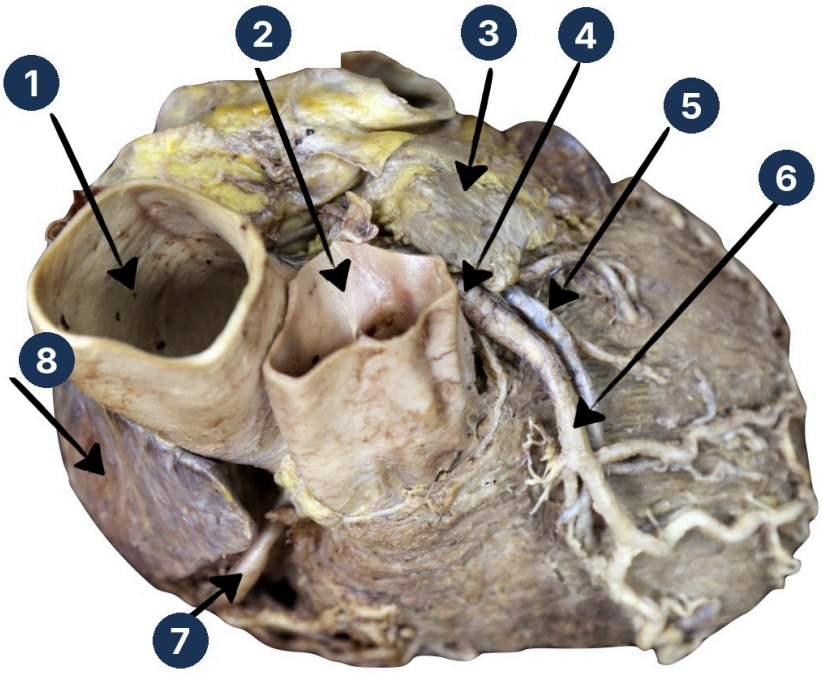
Write each answer on its line with a dry-erase marker, then flip the card to check.

---

MEDMASTERS ANATOMY ATLAS · HEART · CARD 6 · CADAVER HEART

# Coronary vessels, top view

PRACTICE




1 _____

2 _____

3 _____

4 _____

5 _____

6 _____

7 _____

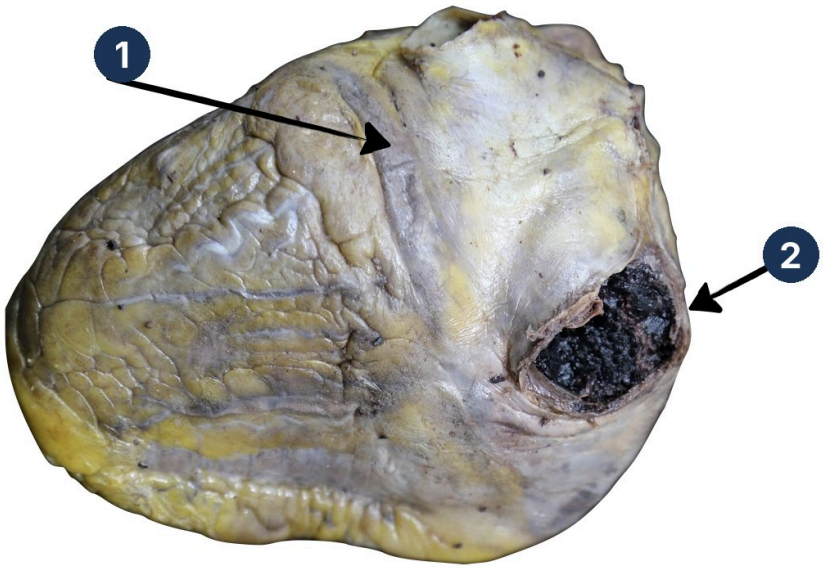
8 _____

Write each answer on its line with a dry-erase marker, then flip the card to check.

MEDMASTERS ANATOMY ATLAS · HEART · CARD 5 · CADAVER HEART

# Heart, back view

ANSWER KEY




1. Coronary sulcus / coronary sinus
2. Inferior vena cava (opening)

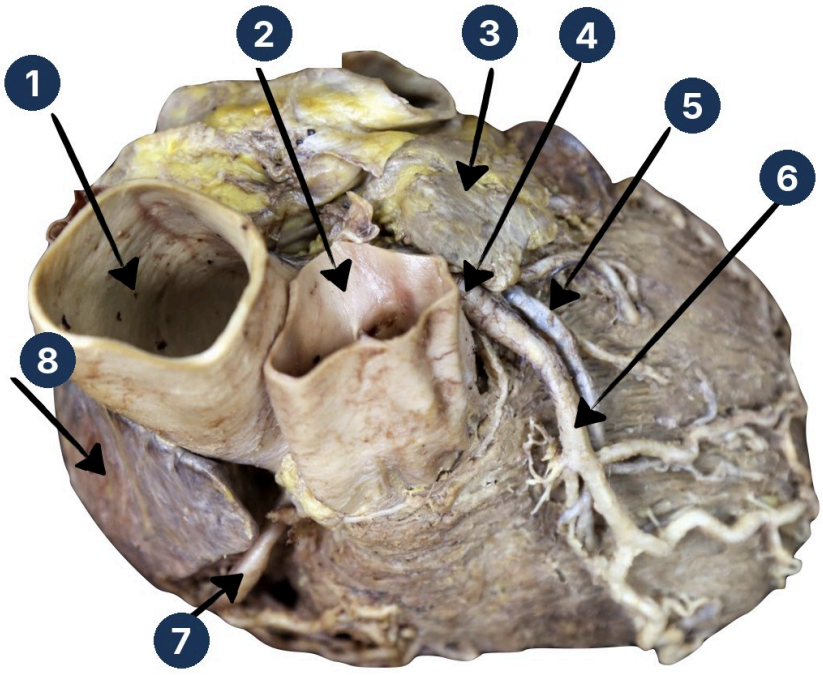
Check your answers, then wipe the front clean for the next round.

---

MEDMASTERS ANATOMY ATLAS · HEART · CARD 6 · CADAVER HEART

# Coronary vessels, top view

ANSWER KEY



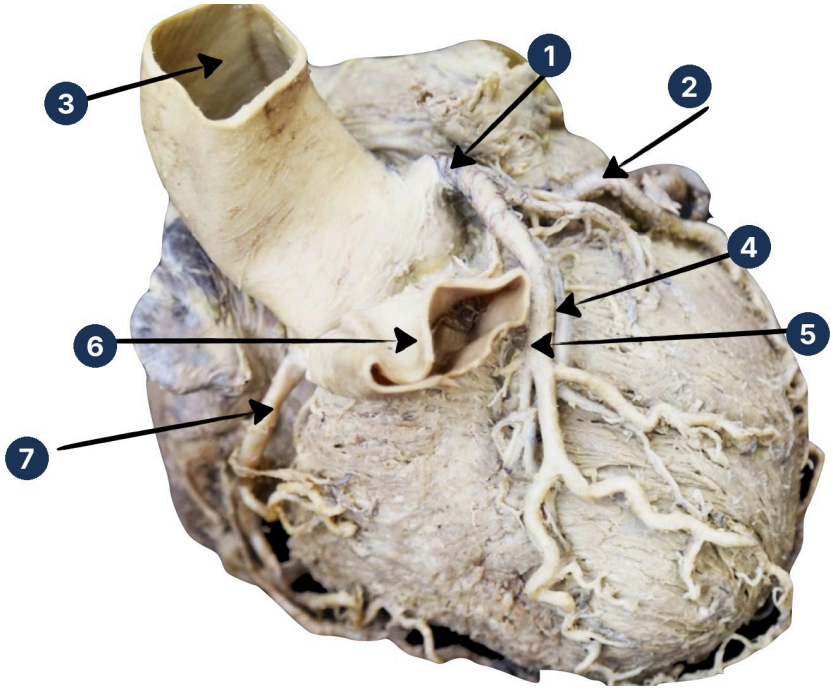

1. Aorta
2. Pulmonary trunk
3. Left auricle
4. Left coronary artery
5. Great cardiac vein
6. Anterior interventricular artery (LAD)
7. Right coronary artery
8. Right auricle

Check your answers, then wipe the front clean for the next round.

MEDMASTERS ANATOMY ATLAS · HEART · CARD 7 · CADAVER HEART

# Coronary vessels, front view

PRACTICE




1 _____

2 _____

3 _____

4 _____

5 _____

6 _____

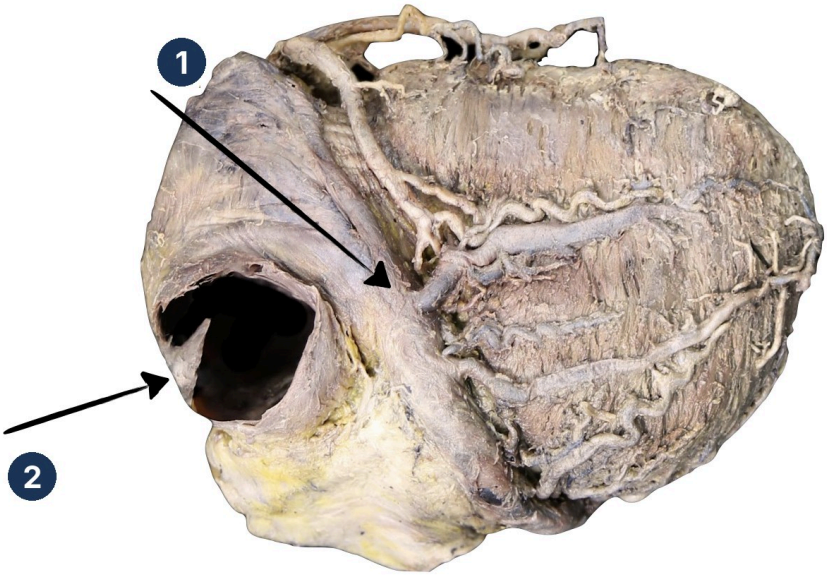
7 _____

Write each answer on its line with a dry-erase marker, then flip the card to check.

MEDMASTERS ANATOMY ATLAS · HEART · CARD 8 · CADAVER HEART

# Heart, back view

PRACTICE




1 _____

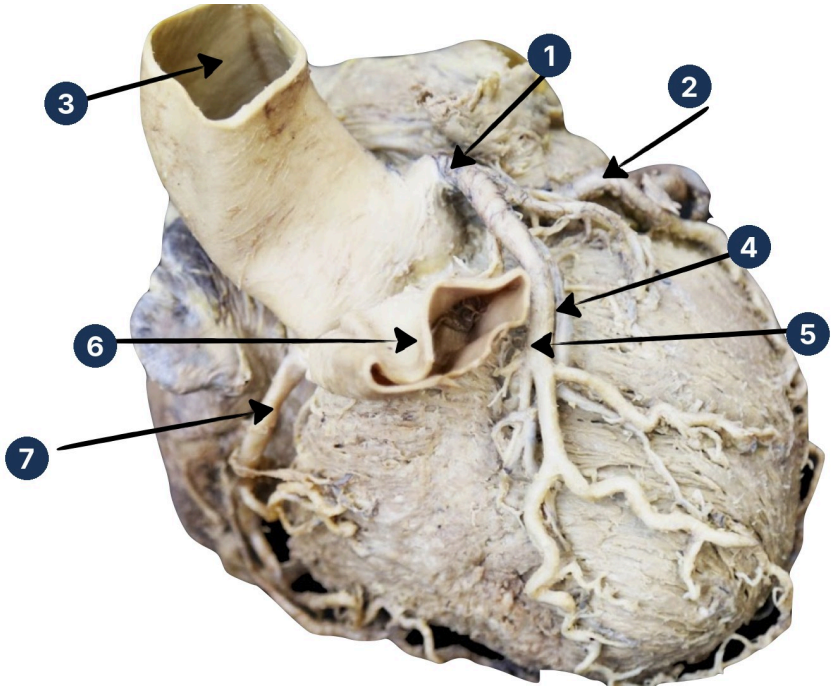
2 _____

Write each answer on its line with a dry-erase marker, then flip the card to check.

MEDMASTERS ANATOMY ATLAS · HEART · CARD 7 · CADAVER HEART

# Coronary vessels, front view

ANSWER KEY



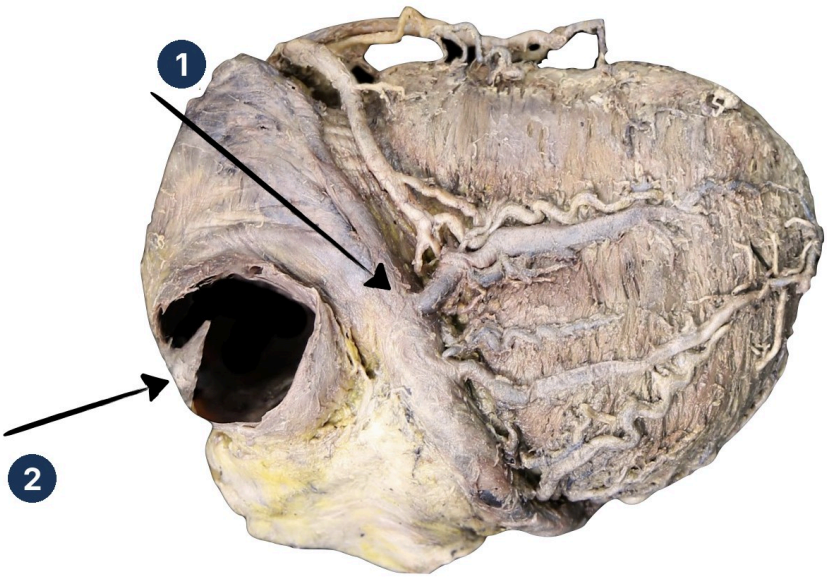

1. Left coronary artery
2. Circumflex artery
3. Aorta
4. Great cardiac vein
5. Anterior interventricular artery (LAD)
6. Pulmonary trunk
7. Right coronary artery

Check your answers, then wipe the front clean for the next round.

MEDMASTERS ANATOMY ATLAS · HEART · CARD 8 · CADAVER HEART

# Heart, back view

ANSWER KEY



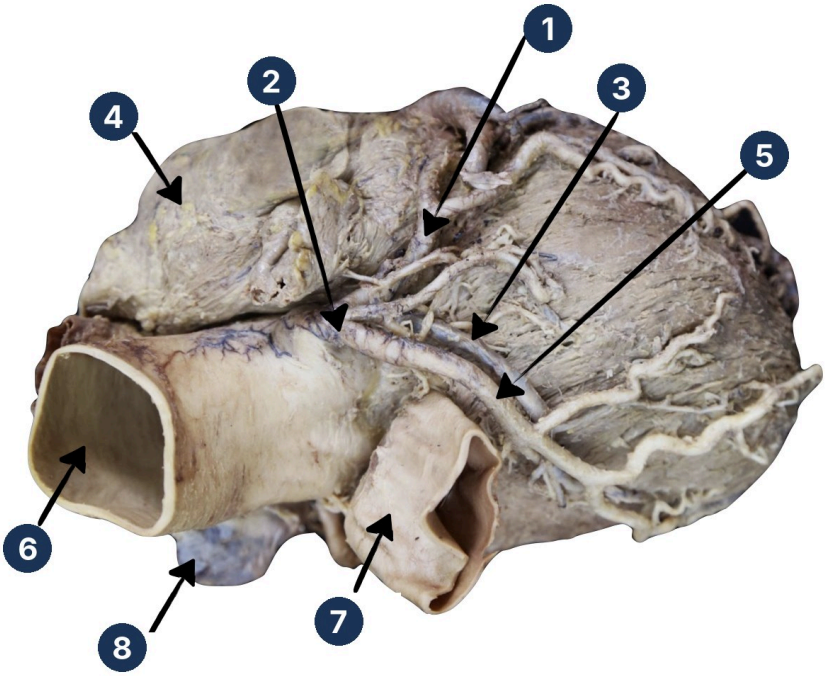

1. Coronary sulcus / coronary sinus
2. Inferior vena cava (opening)

Check your answers, then wipe the front clean for the next round.

MEDMASTERS ANATOMY ATLAS · HEART · CARD 9 · CADAVER HEART

# Coronary vessels, side view

PRACTICE




1 _____

2 _____

3 _____

4 _____

5 _____

6 _____

7 _____

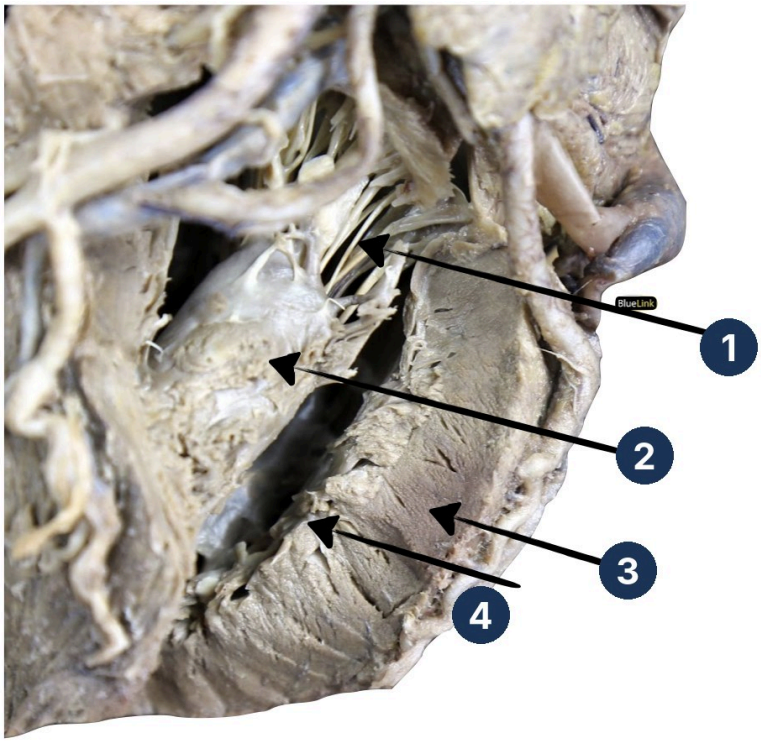
8 _____

Write each answer on its line with a dry-erase marker, then flip the card to check.

MEDMASTERS ANATOMY ATLAS · HEART · CARD 10 · CADAVER HEART

# Inside the ventricle wall

PRACTICE




1 _____

2 _____

3 _____

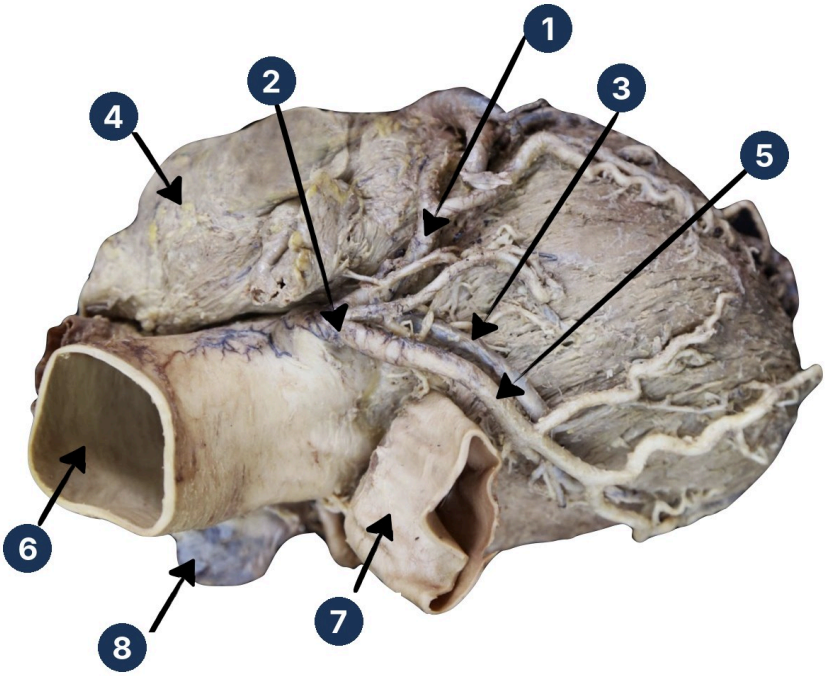
4 _____

Write each answer on its line with a dry-erase marker, then flip the card to check.

MEDMASTERS ANATOMY ATLAS · HEART · CARD 9 · CADAVER HEART

# Coronary vessels, side view

ANSWER KEY




1. Circumflex artery
2. Left coronary artery
3. Great cardiac vein
4. Left auricle
5. Anterior interventricular artery (LAD)
6. Aorta
7. Pulmonary trunk
8. Right auricle

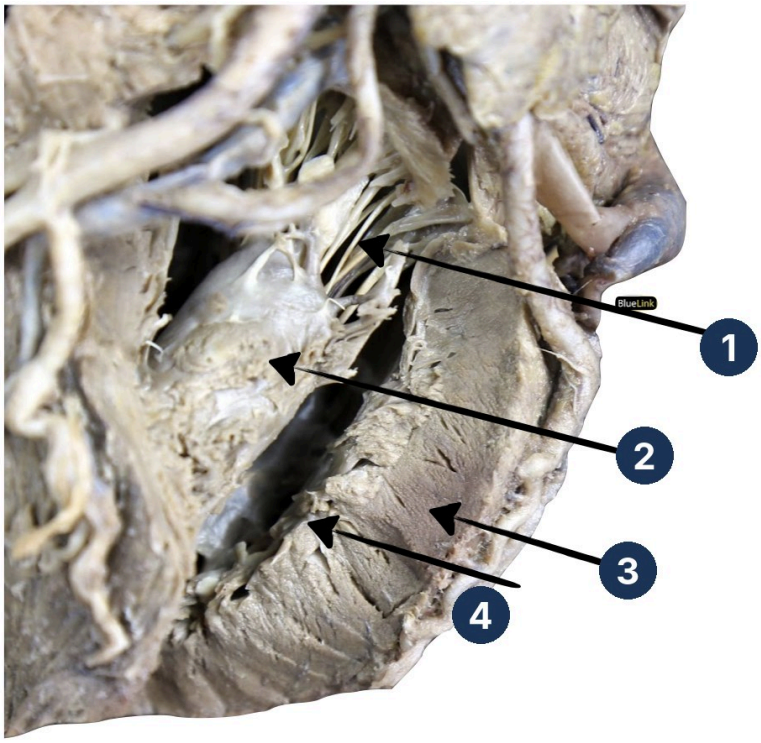
Check your answers, then wipe the front clean for the next round.

---

MEDMASTERS ANATOMY ATLAS · HEART · CARD 10 · CADAVER HEART

# Inside the ventricle wall

ANSWER KEY



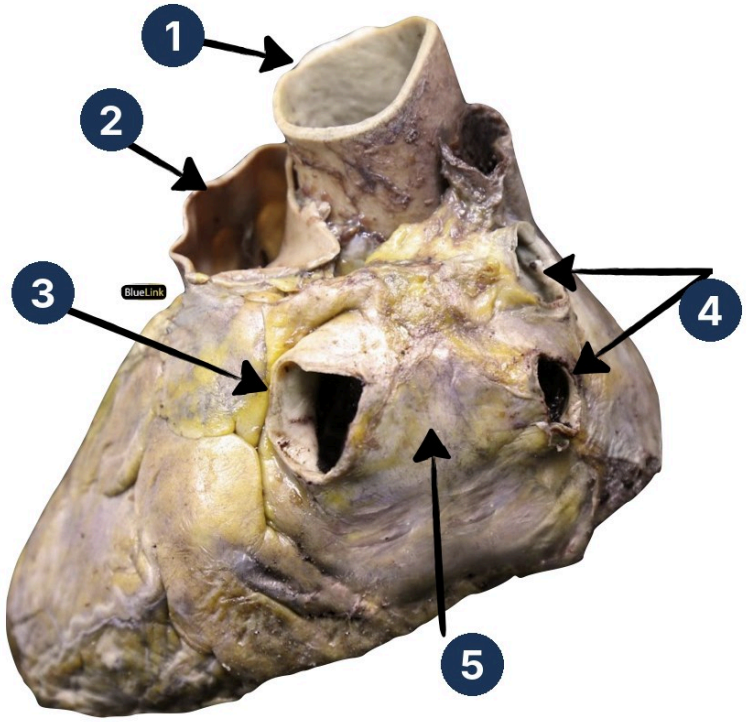

1. Chordae tendineae
2. Papillary muscle
3. Myocardium
4. Endocardium

Check your answers, then wipe the front clean for the next round.

MEDMASTERS ANATOMY ATLAS · HEART · CARD 11 · CADAVER HEART

# Heart, back view

PRACTICE




1 _____

2 _____

3 _____

4 _____

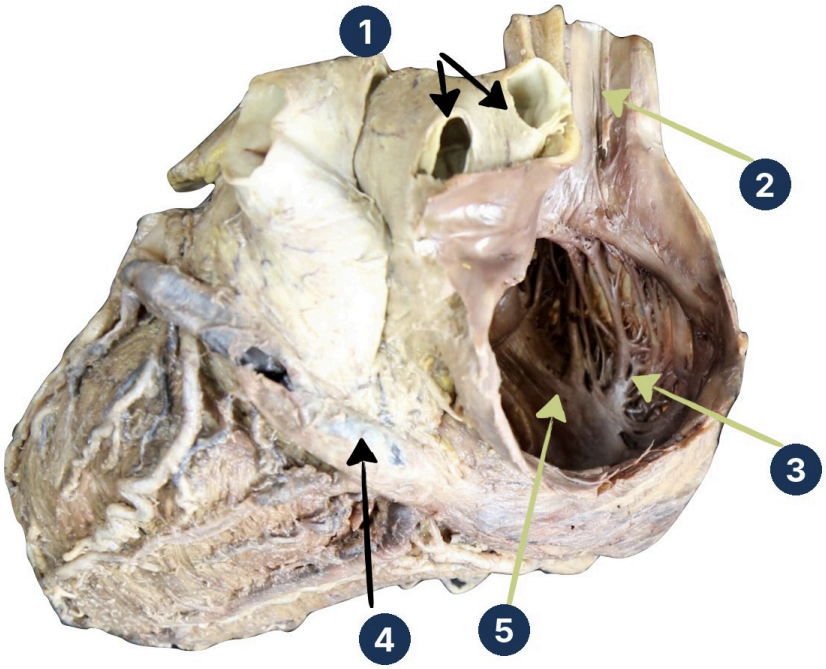
5 _____

Write each answer on its line with a dry-erase marker, then flip the card to check.

MEDMASTERS ANATOMY ATLAS · HEART · CARD 12 · CADAVER HEART

# Right atrium opened

PRACTICE




1 _____

2 _____

3 _____

4 _____

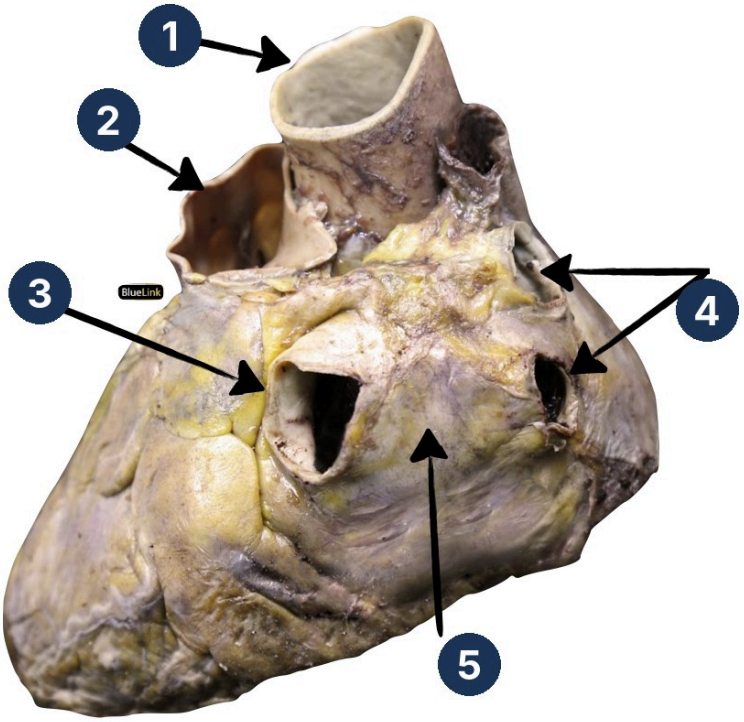
5 _____

Write each answer on its line with a dry-erase marker, then flip the card to check.

MEDMASTERS ANATOMY ATLAS · HEART · CARD 11 · CADAVER HEART

# Heart, back view

ANSWER KEY



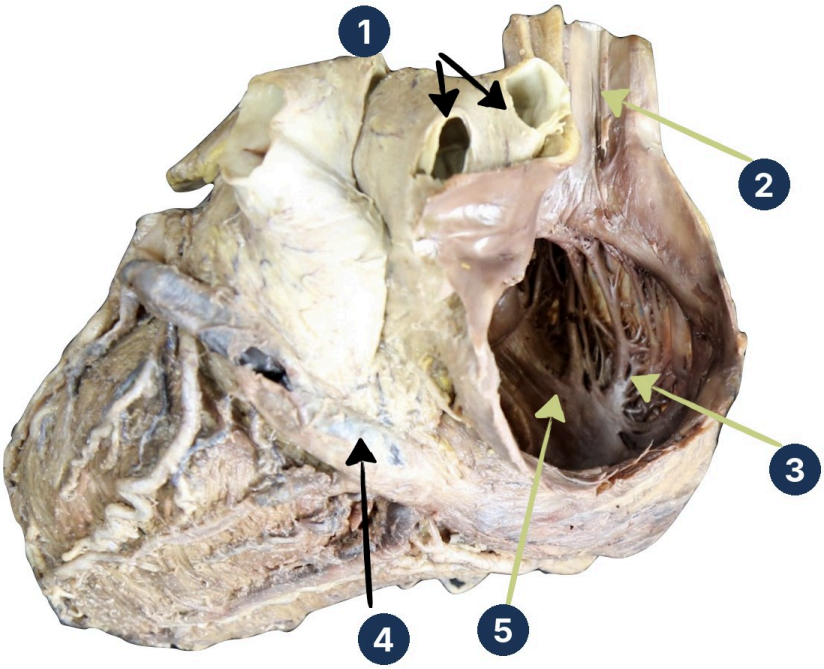

1. Aorta
2. Pulmonary trunk
3. Left pulmonary veins
4. Right pulmonary veins
5. Left atrium

Check your answers, then wipe the front clean for the next round.

MEDMASTERS ANATOMY ATLAS · HEART · CARD 12 · CADAVER HEART

# Right atrium opened

ANSWER KEY



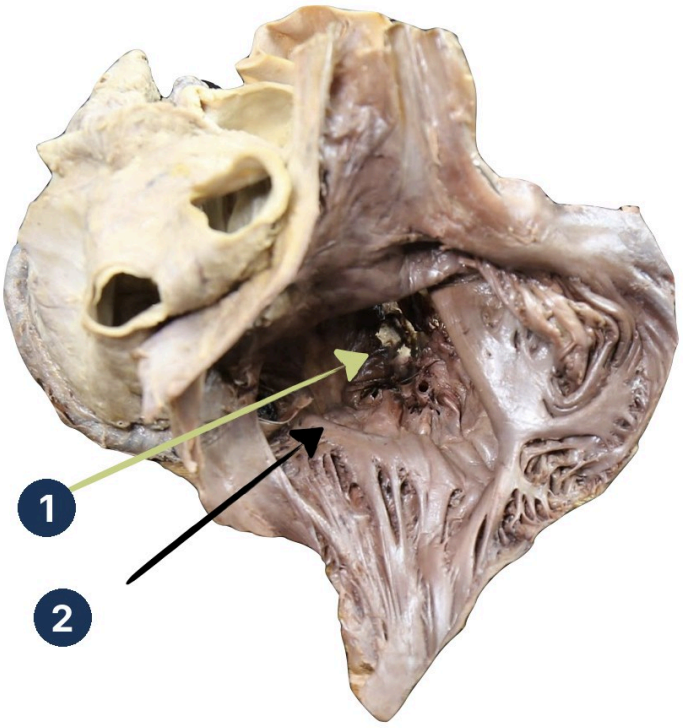

1. Pulmonary veins
2. Superior vena cava
3. Pectinate muscles
4. Coronary sinus
5. Right atrium

Check your answers, then wipe the front clean for the next round.

MEDMASTERS ANATOMY ATLAS · HEART · CARD 13 · CADAVER HEART

PRACTICE

# Right atrium opened




1 _____

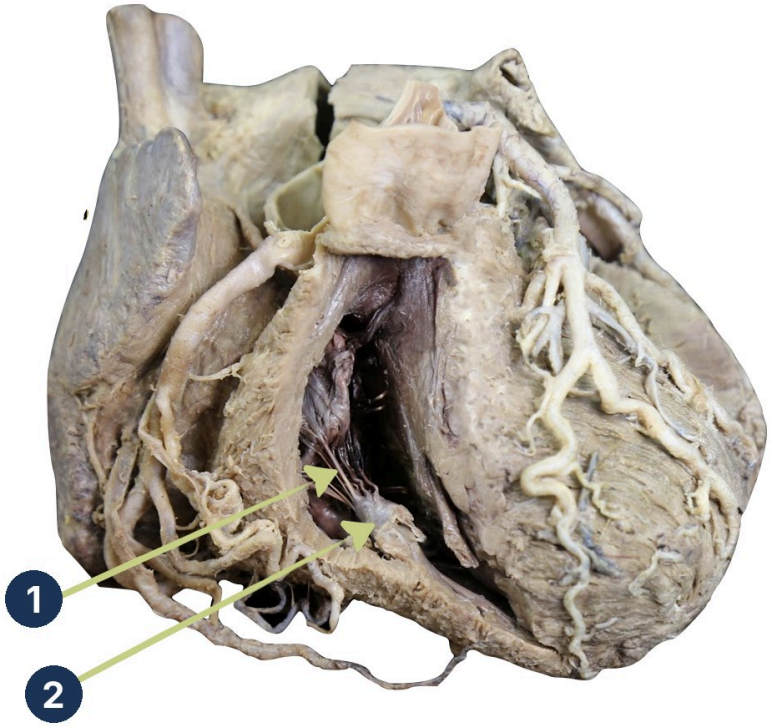
2 _____

Write each answer on its line with a dry-erase marker, then flip the card to check.

MEDMASTERS ANATOMY ATLAS · HEART · CARD 14 · CADAVER HEART

PRACTICE

# Right ventricle opened




1 _____

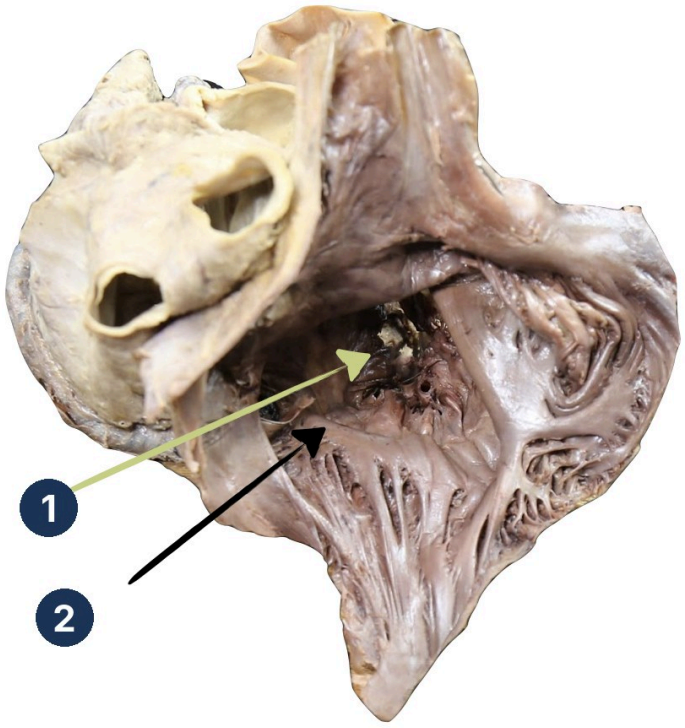
2 _____

Write each answer on its line with a dry-erase marker, then flip the card to check.

MEDMASTERS ANATOMY ATLAS · HEART · CARD 13 · CADAVER HEART

# Right atrium opened

ANSWER KEY




1. Tricuspid valve
2. Right atrium

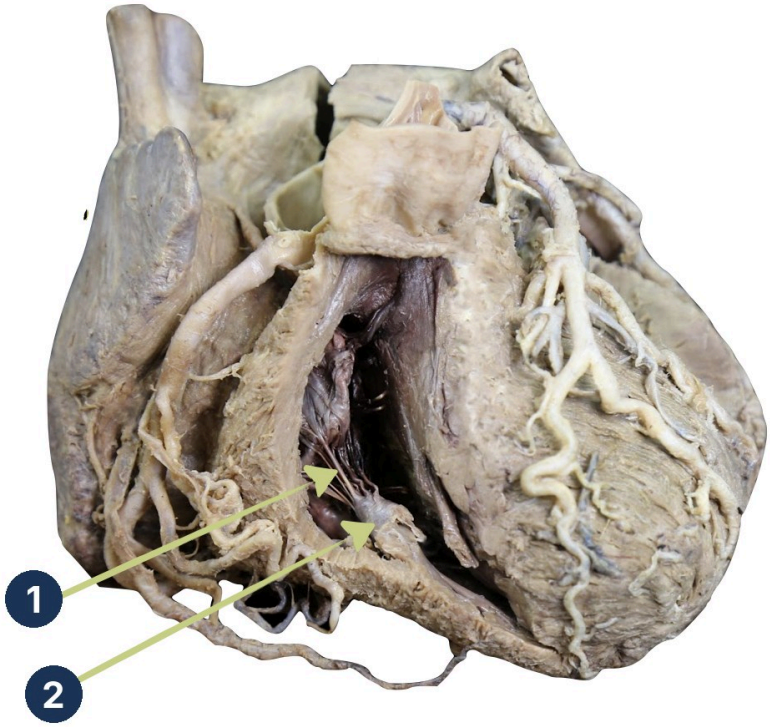
Check your answers, then wipe the front clean for the next round.

---

MEDMASTERS ANATOMY ATLAS · HEART · CARD 14 · CADAVER HEART

# Right ventricle opened

ANSWER KEY



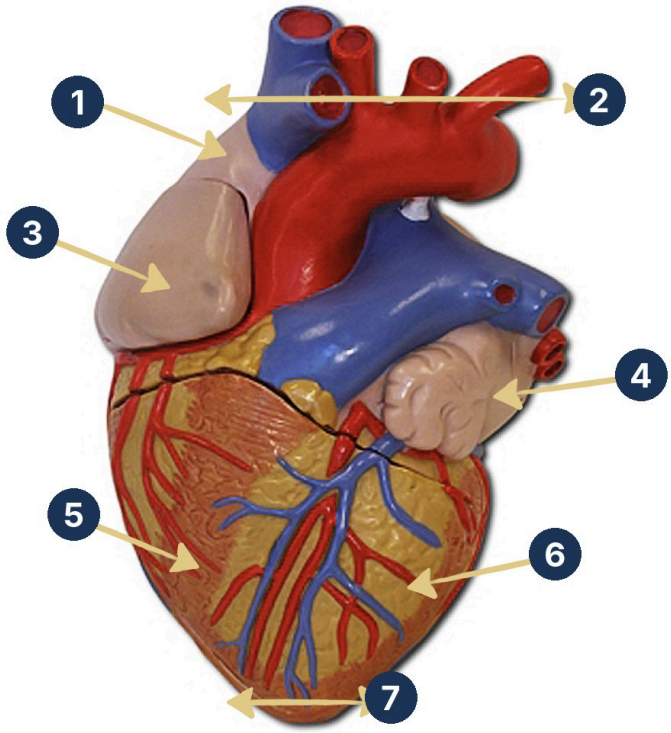

1. Chordae tendineae
2. Papillary muscle

Check your answers, then wipe the front clean for the next round.

MEDMASTERS ANATOMY ATLAS · HEART · CARD 15 · CLASSROOM HEART MODEL

PRACTICE

# Heart model, front view




1 _____

2 _____

3 _____

4 _____

5 _____

6 _____

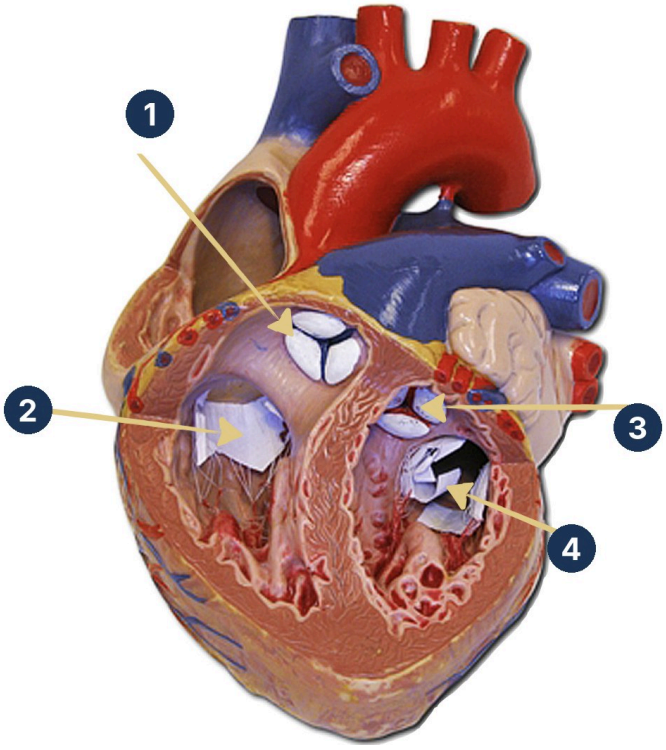
7 _____

Write each answer on its line with a dry-erase marker, then flip the card to check.

MEDMASTERS ANATOMY ATLAS · HEART · CARD 18 · CLASSROOM HEART MODEL

PRACTICE

# Heart valves




1 _____

2 _____

3 _____

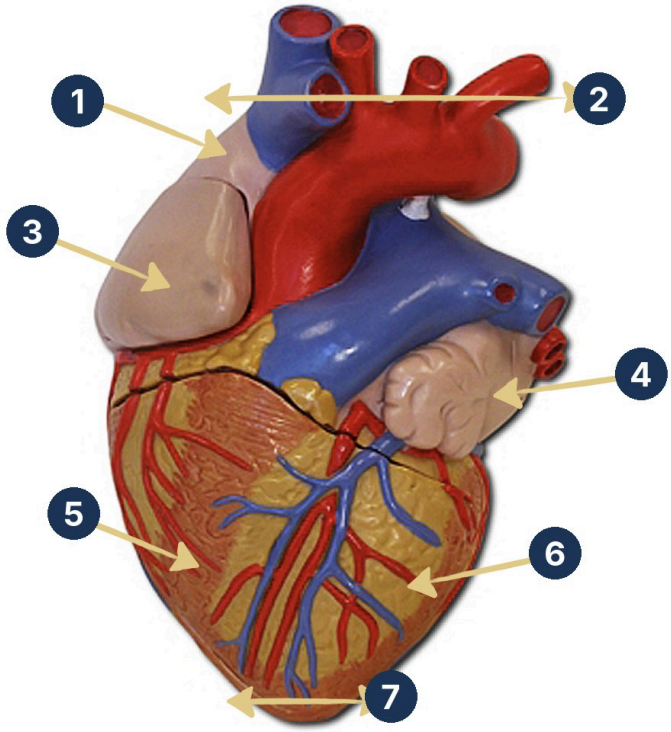
4 _____

Write each answer on its line with a dry-erase marker, then flip the card to check.

MEDMASTERS ANATOMY ATLAS · HEART · CARD 15 · CLASSROOM HEART MODEL

ANSWER KEY

# Heart model, front view




1. Right atrium
2. Base of the heart
3. Right auricle
4. Left auricle
5. Right ventricle
6. Left ventricle
7. Apex of the heart

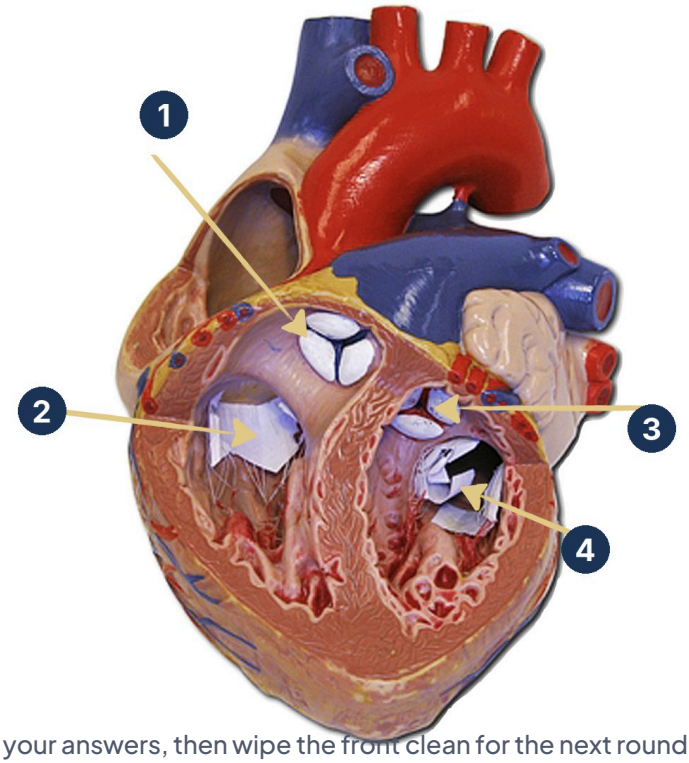
Check your answers, then wipe the front clean for the next round.

---

MEDMASTERS ANATOMY ATLAS · HEART · CARD 18 · CLASSROOM HEART MODEL

ANSWER KEY

# Heart valves

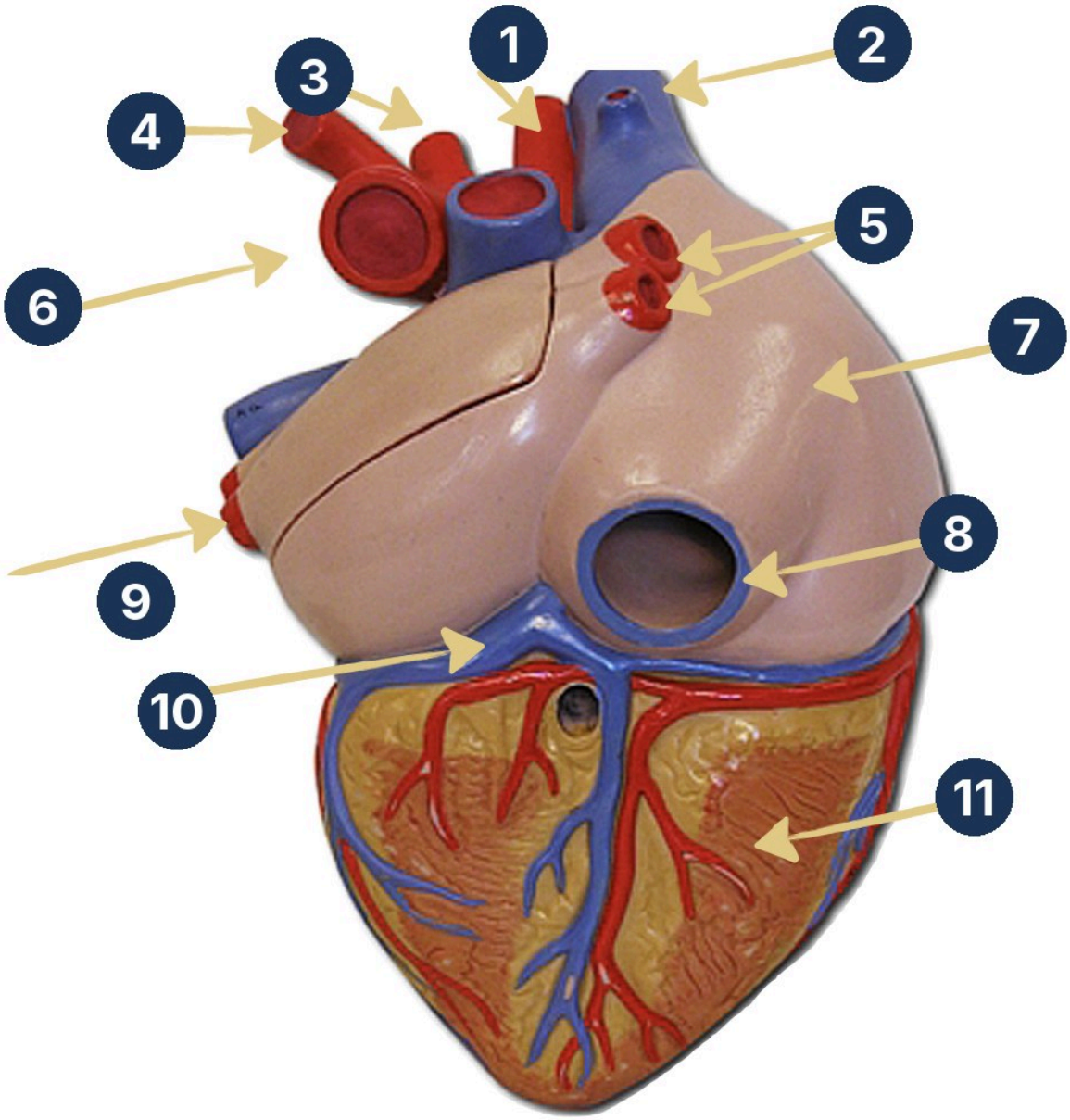



1. Pulmonary semilunar valve (pulmonic valve)
2. Tricuspid valve
3. Aortic semilunar valve (aortic valve)
4. Bicuspid valve (mitral valve)

Check your answers, then wipe the front clean for the next round.

PRACTICE

# Heart model, back view




1 _____

2 _____

3 _____

4 _____

5 _____

6 _____

7 _____

8 _____

9 _____

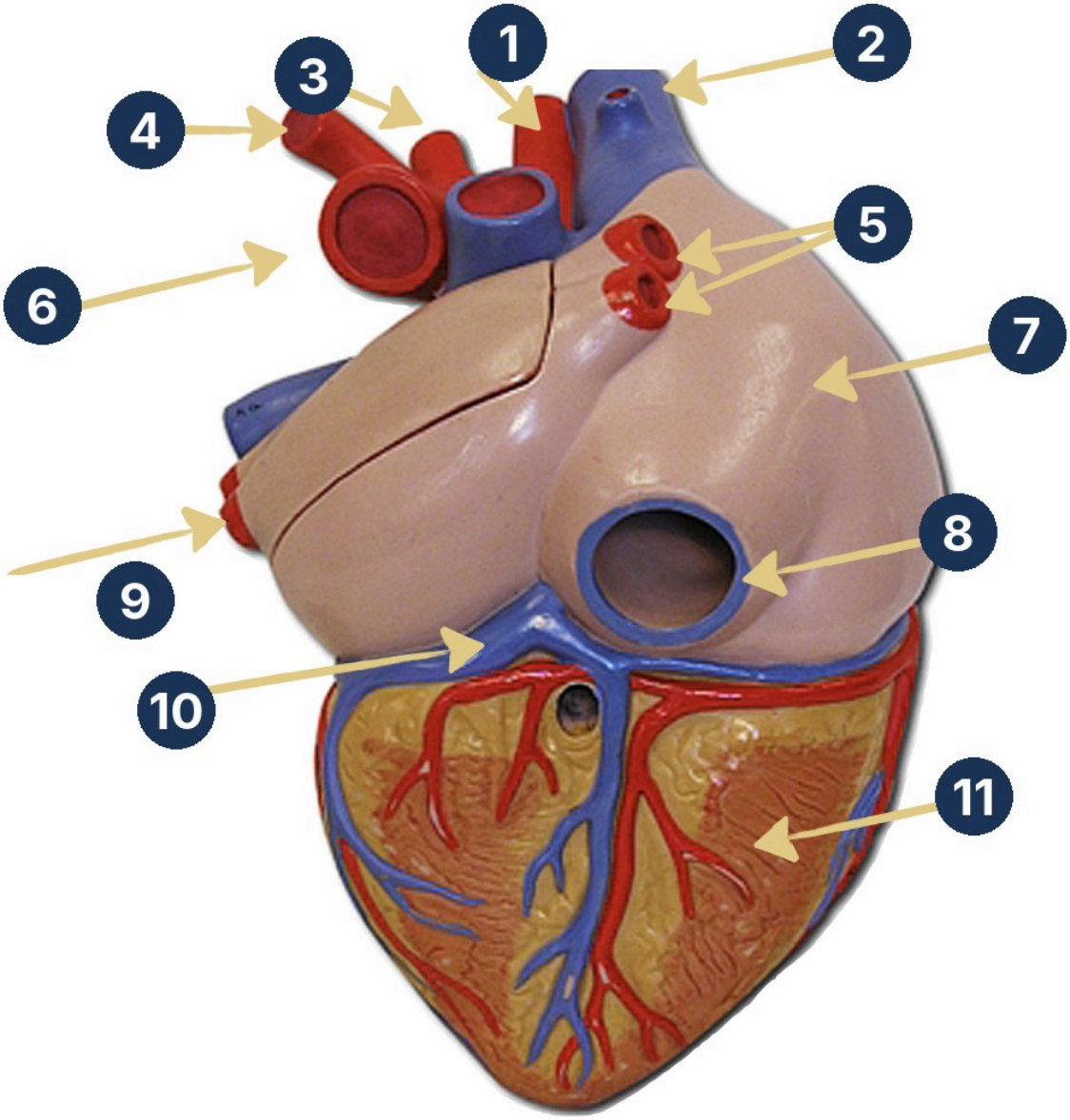
10 _____

11 _____

Write each answer on its line with a dry-erase marker, then flip the card to check.

ANSWER KEY

# Heart model, back view

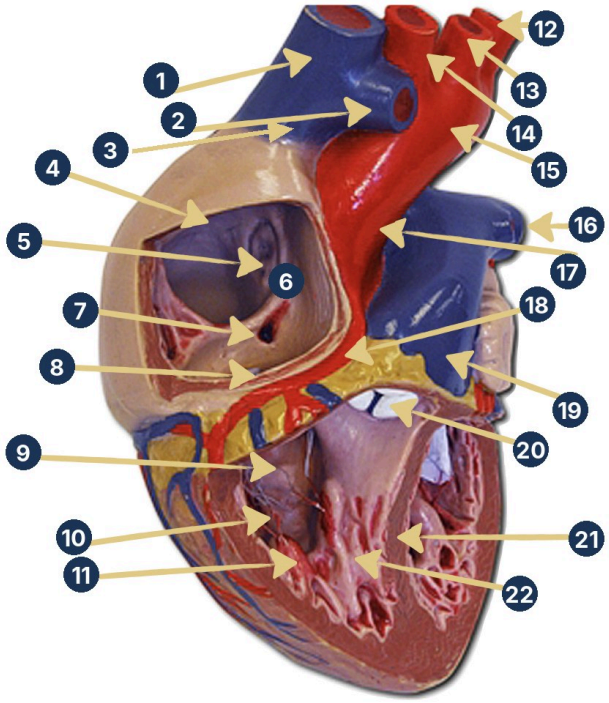



1. Brachiocephalic trunk
2. Superior vena cava
3. Left common carotid artery
4. Left subclavian artery
5. Right pulmonary veins
6. Aorta
7. Right atrium
8. Inferior vena cava
9. Left pulmonary veins
10. Coronary sinus
11. Right ventricle

Check your answers, then wipe the front clean for the next round.

PRACTICE

# Heart model opened, front view




1 _____

2 _____

3 _____

4 _____

5 Name this oval depression.

_____

6 Name this wall between the atria.

_____

7 _____

8 _____

9 _____

10 _____

11 _____

12 _____

13 _____

14 _____

15 _____

16 _____

17 _____

18 _____

19 _____

20 _____

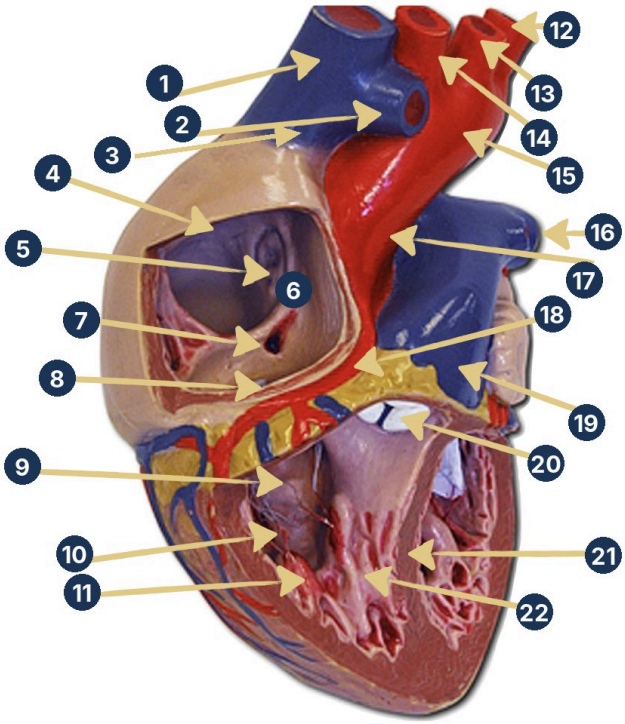
21 _____

22 _____

Write each answer on its line with a dry-erase marker, then flip the card to check.

ANSWER KEY

# Heart model opened, front view



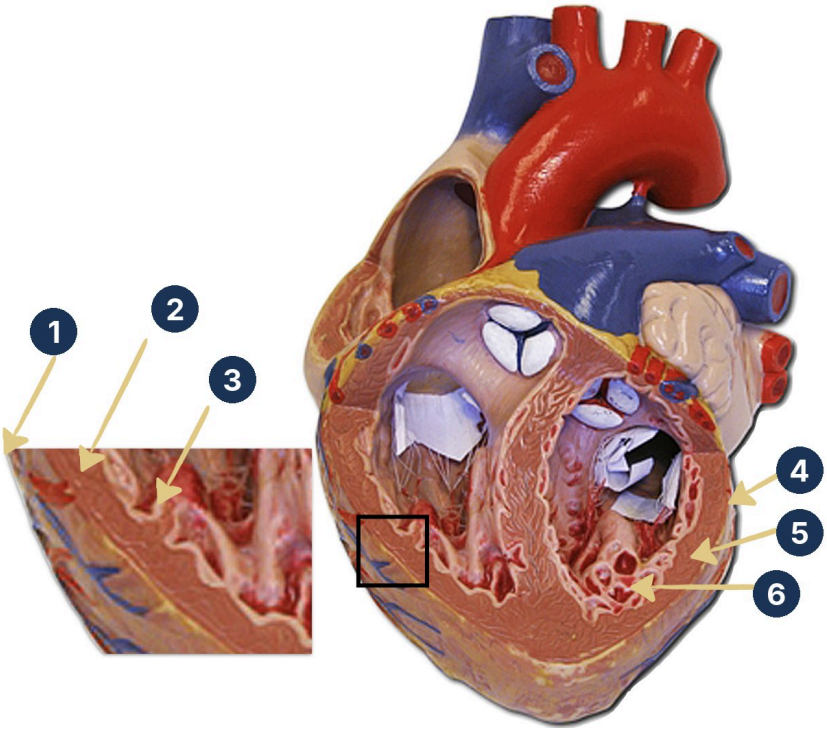

1. Right brachiocephalic vein
2. Left brachiocephalic vein
3. Superior vena cava
4. Right atrium
5. Name this oval depression.
   **Fossa ovalis**
6. Name this wall between the atria.
   **Interatrial septum**
7. Opening for the coronary sinus
8. Tricuspid valve
9. Right ventricle (space)
10. Chordae tendineae
11. Papillary muscles
12. Left subclavian artery
13. Left common carotid artery
14. Brachiocephalic trunk
15. Aortic arch
16. Left pulmonary artery
17. Ascending aorta
18. Right coronary artery
19. Pulmonary trunk
20. Pulmonary semilunar valve
21. Interventricular septum
22. Trabeculae carneae

Check your answers, then wipe the front clean for the next round.

MEDMASTERS ANATOMY ATLAS · HEART · CARD 19 · CLASSROOM HEART MODEL

PRACTICE

# Layers of the heart wall




1 _____

2 _____

3 _____

4 _____

5 _____

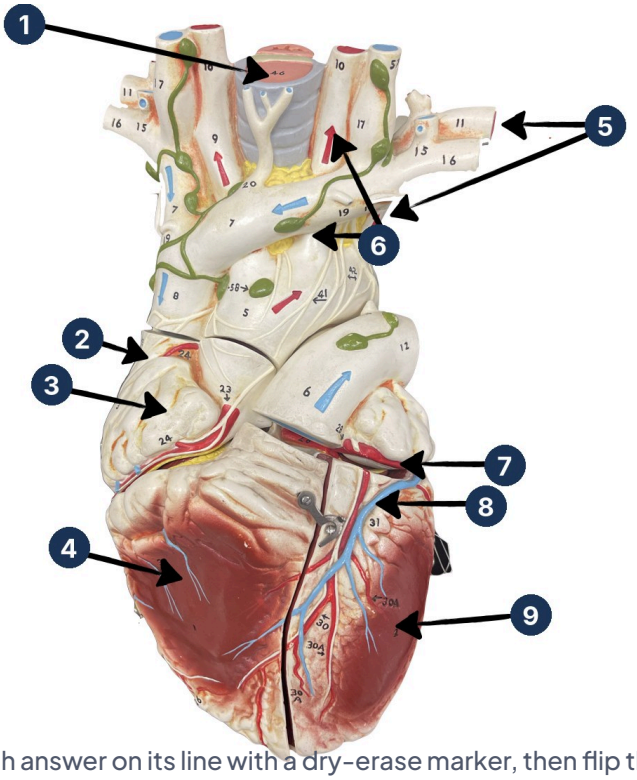
6 _____

Write each answer on its line with a dry-erase marker, then flip the card to check.

MEDMASTERS ANATOMY ATLAS · HEART · CARD 22 · HEART AND GREAT VESSELS MODEL

PRACTICE

# Chambers and vessels, front view




1 _____

2 _____

3 _____

4 _____

5 _____

6 _____

7 _____

8 _____

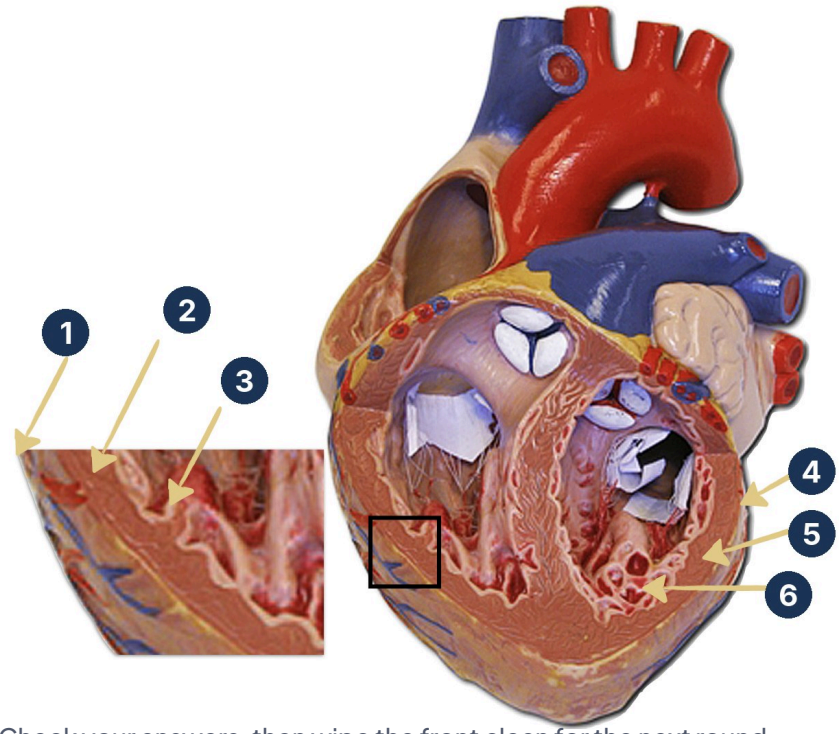
9 _____

Write each answer on its line with a dry-erase marker, then flip the card to check.

MEDMASTERS ANATOMY ATLAS · HEART · CARD 19 · CLASSROOM HEART MODEL

ANSWER KEY

# Layers of the heart wall



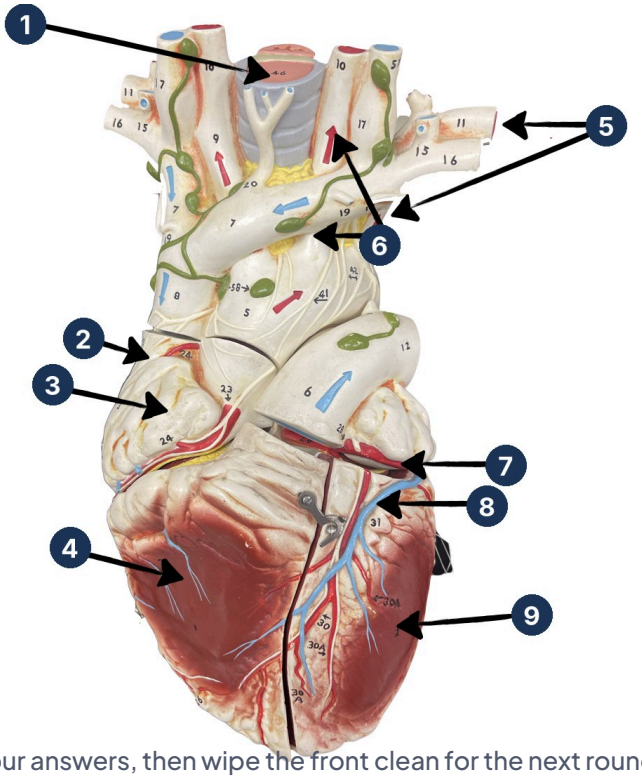

1. Epicardium ("upon")
2. Myocardium ("muscle")
3. Endocardium ("within")
4. Epicardium ("upon")
5. Myocardium ("muscle")
6. Endocardium ("within")

Check your answers, then wipe the front clean for the next round.

MEDMASTERS ANATOMY ATLAS · HEART · CARD 22 · HEART AND GREAT VESSELS MODEL

ANSWER KEY

# Chambers and vessels, front view

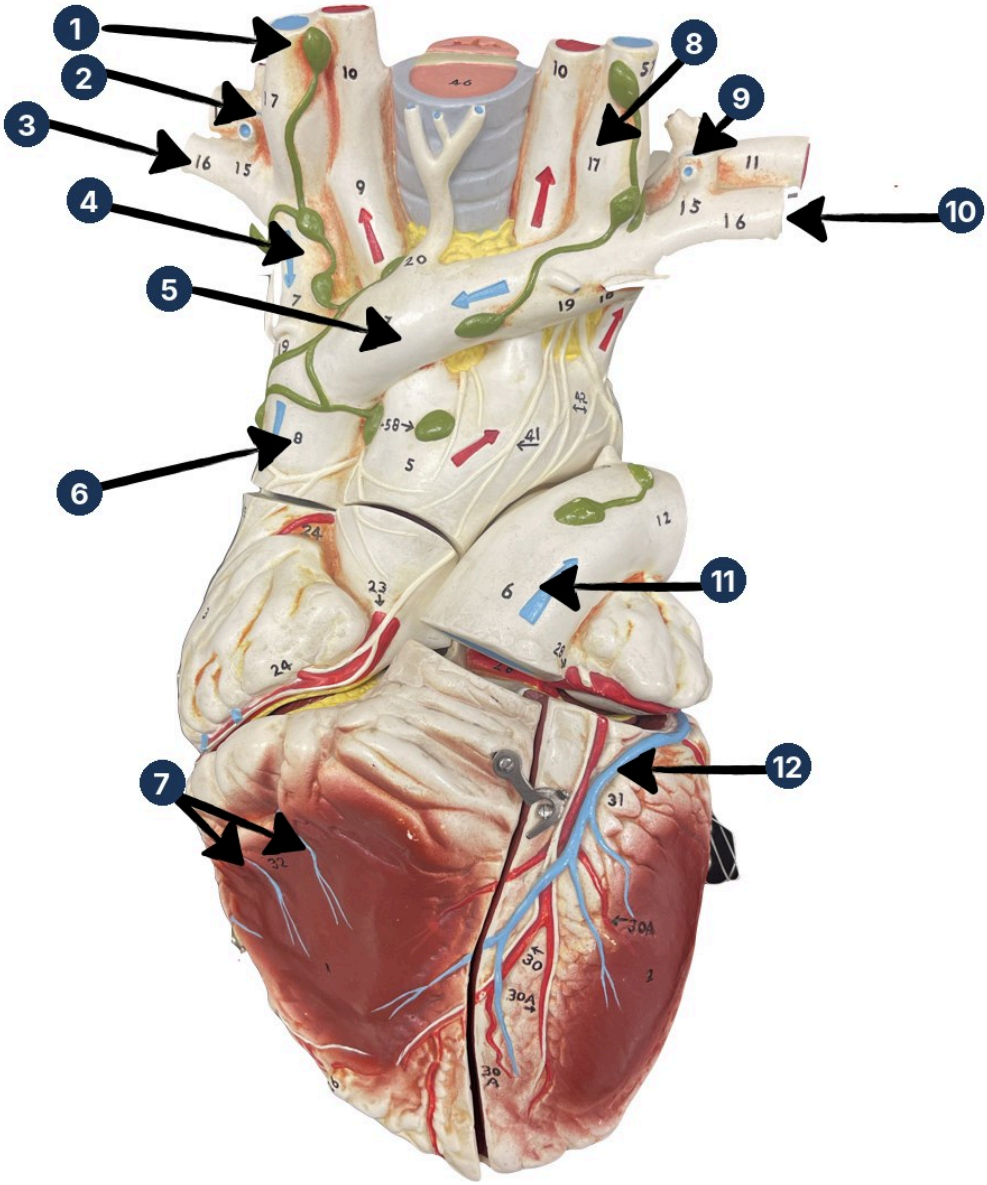



1. Trachea
2. Right atrium
3. Right auricle
4. Right ventricle
5. Left subclavian artery
6. Left common carotid artery
7. Circumflex artery
8. Anterior interventricular artery (left anterior descending, LAD)
9. Left ventricle

Check your answers, then wipe the front clean for the next round.

PRACTICE

# Great veins, front view




1 _____

2 _____

3 _____

4 _____

5 _____

6 _____

7 _____

8 _____

9 _____

10 _____

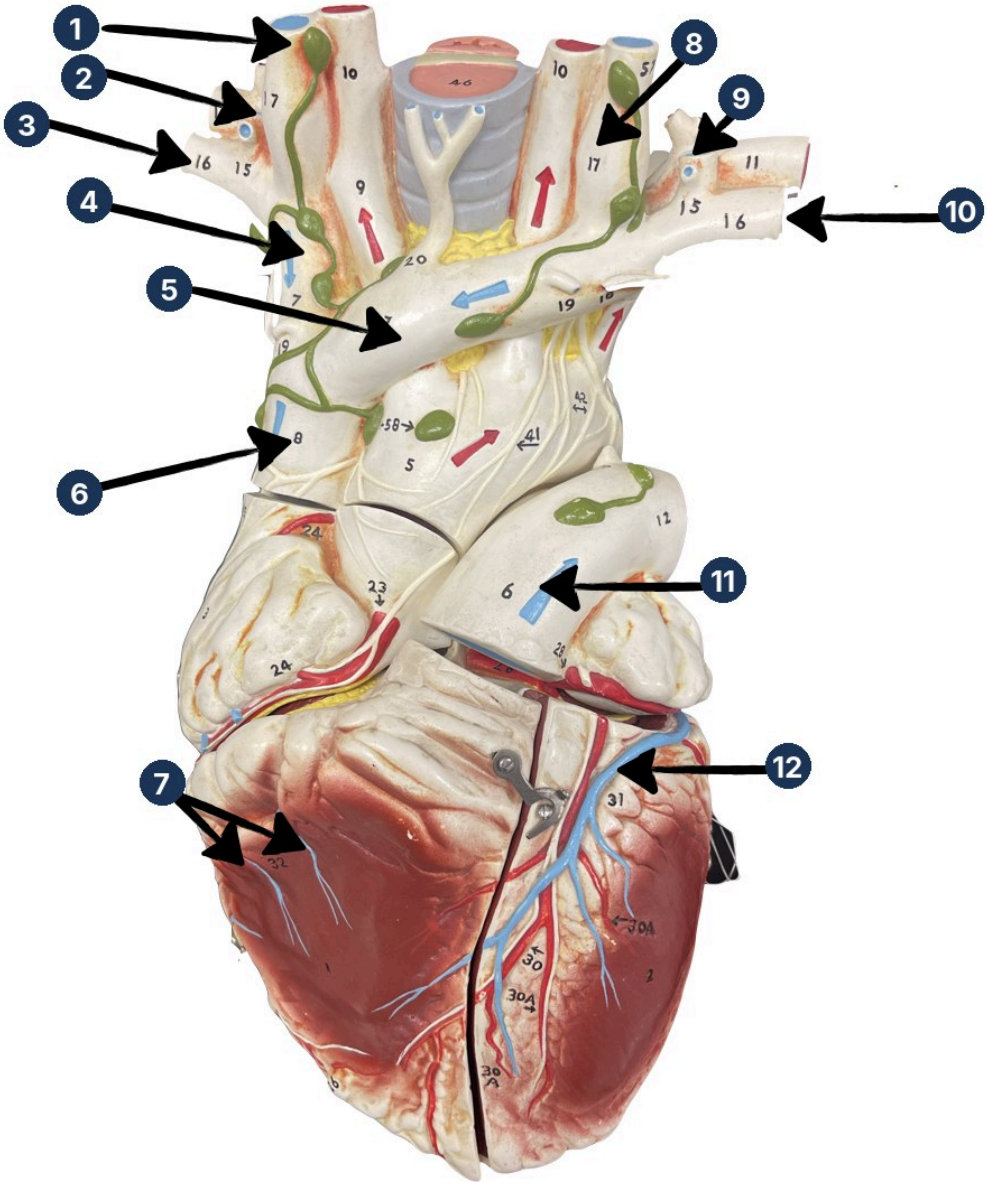
11 _____

12 _____

Write each answer on its line with a dry-erase marker, then flip the card to check.

ANSWER KEY

# Great veins, front view

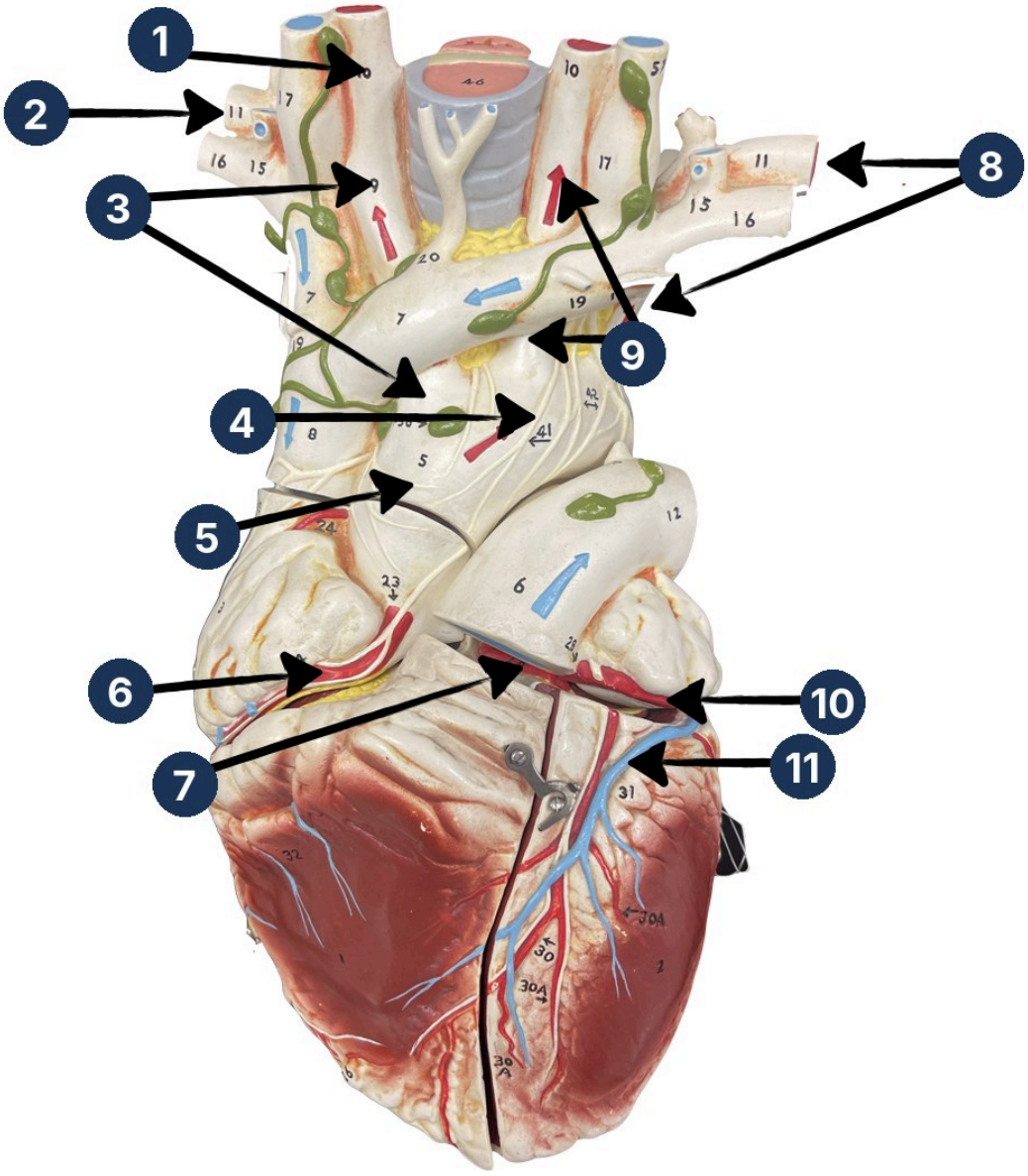



1. Right internal jugular vein
2. Right external jugular vein
3. Right subclavian vein
4. Right brachiocephalic vein
5. Left brachiocephalic vein
6. Superior vena cava
7. Anterior cardiac veins
8. Left internal jugular vein
9. Left external jugular vein
10. Left subclavian vein
11. Pulmonary trunk
12. Great cardiac vein

Check your answers, then wipe the front clean for the next round.

PRACTICE

# Arteries, front view




1 _____

2 _____

3 _____

4 _____

5 _____

6 _____

7 _____

8 _____

9 _____

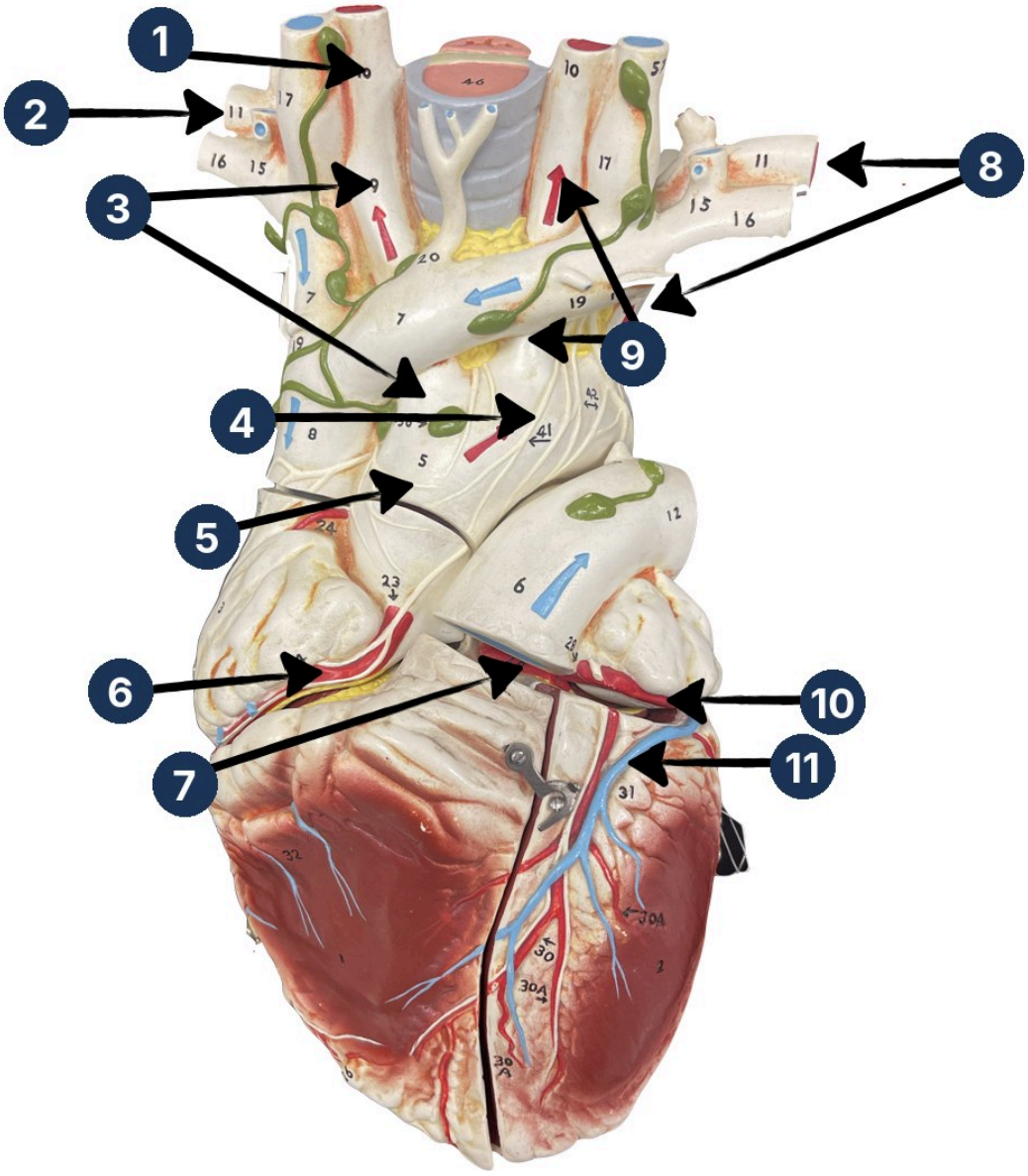
10 _____

11 _____

Write each answer on its line with a dry-erase marker, then flip the card to check.

ANSWER KEY

# Arteries, front view



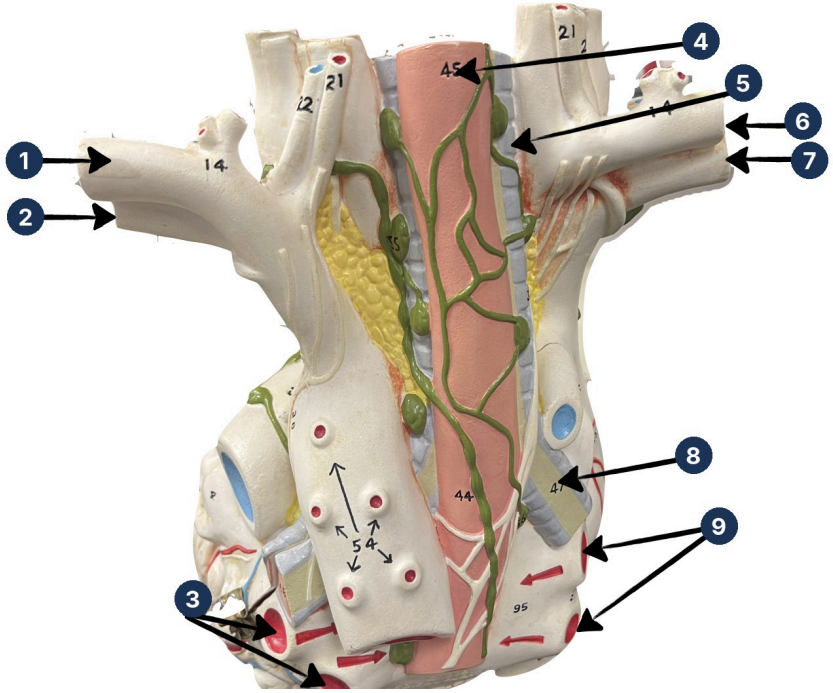

1. Right common carotid artery
2. Right subclavian artery
3. Brachiocephalic trunk
4. Aortic arch
5. Ascending aorta
6. Right coronary artery
7. Left coronary artery
8. Left subclavian artery
9. Left common carotid artery
10. Circumflex artery
11. Anterior interventricular artery (left anterior descending, LAD)

Check your answers, then wipe the front clean for the next round.

MEDMASTERS ANATOMY ATLAS · HEART · CARD 23 · HEART AND GREAT VESSELS MODEL

PRACTICE

# Great vessels, back view




1 _____

2 _____

3 _____

4 _____

5 _____

6 _____

7 _____

8 _____

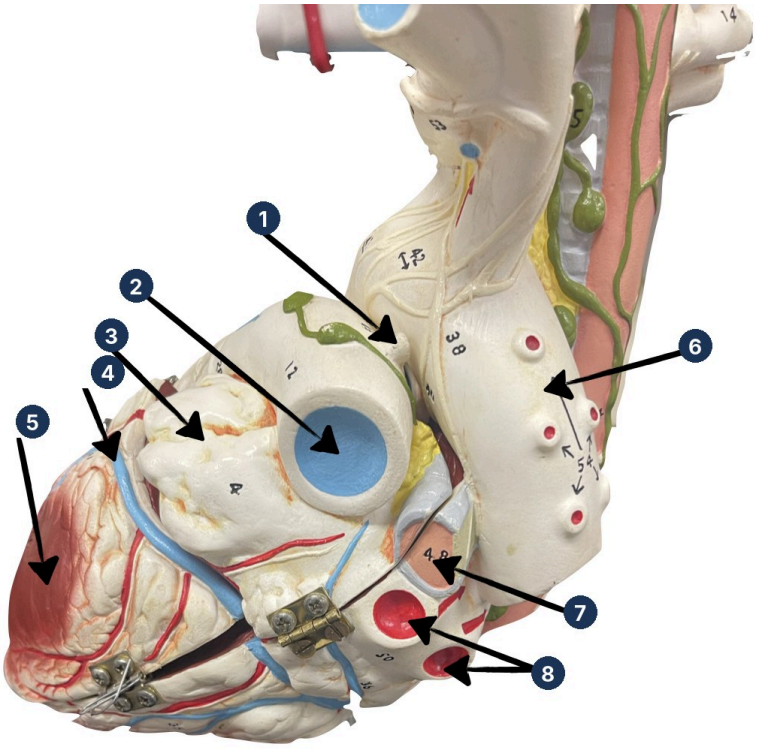
9 _____

Write each answer on its line with a dry-erase marker, then flip the card to check.

MEDMASTERS ANATOMY ATLAS · HEART · CARD 24 · HEART AND GREAT VESSELS MODEL

PRACTICE

# Left side view




1 _____

2 _____

3 _____

4 _____

5 _____

6 _____

7 _____

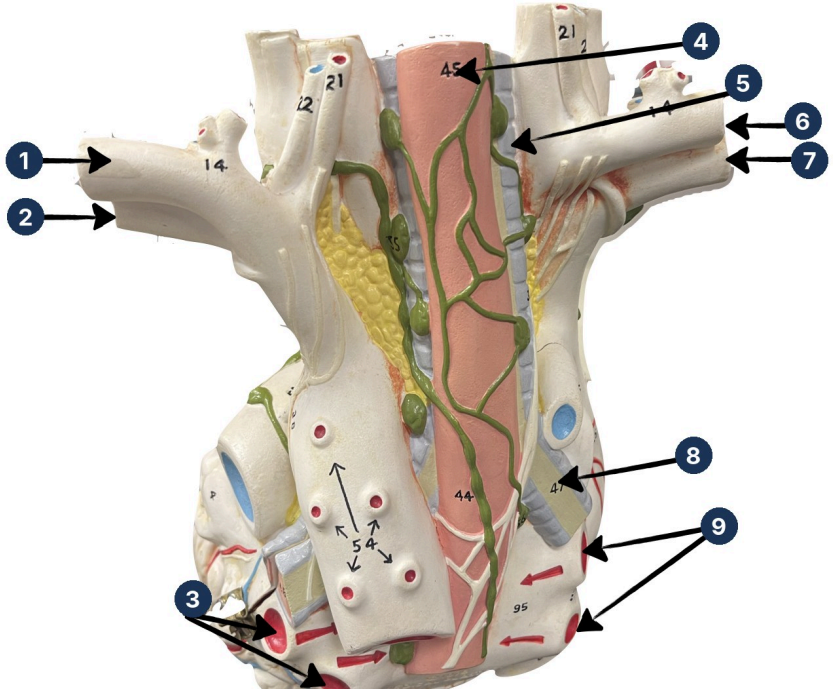
8 _____

Write each answer on its line with a dry-erase marker, then flip the card to check.

MEDMASTERS ANATOMY ATLAS · HEART · CARD 23 · HEART AND GREAT VESSELS MODEL

ANSWER KEY

# Great vessels, back view




1. Left subclavian artery
2. Left subclavian vein
3. Left pulmonary veins
4. Esophagus
5. Trachea
6. Right subclavian artery
7. Right subclavian vein
8. Right main stem bronchus
9. Right pulmonary veins

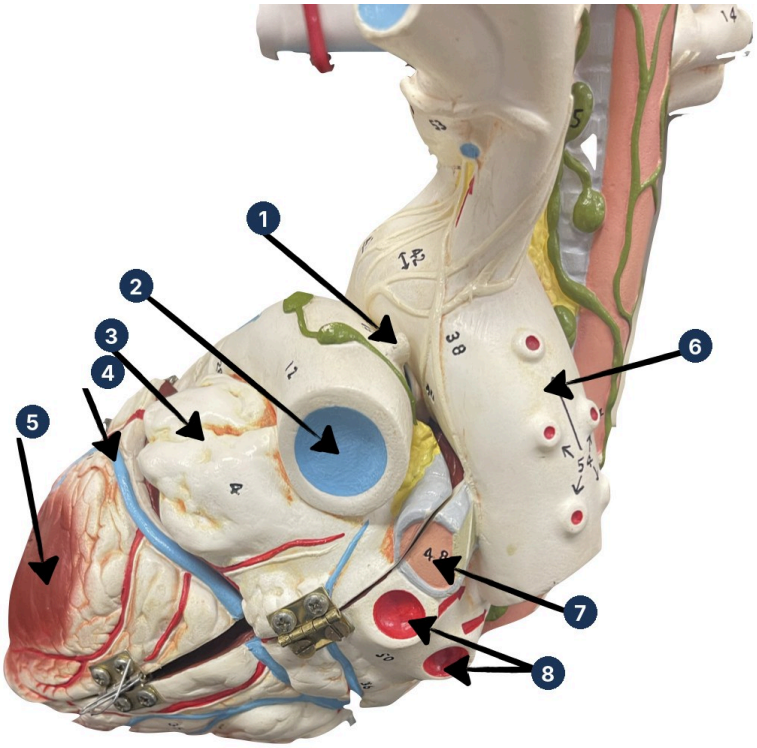
Check your answers, then wipe the front clean for the next round.

---

MEDMASTERS ANATOMY ATLAS · HEART · CARD 24 · HEART AND GREAT VESSELS MODEL

ANSWER KEY

# Left side view



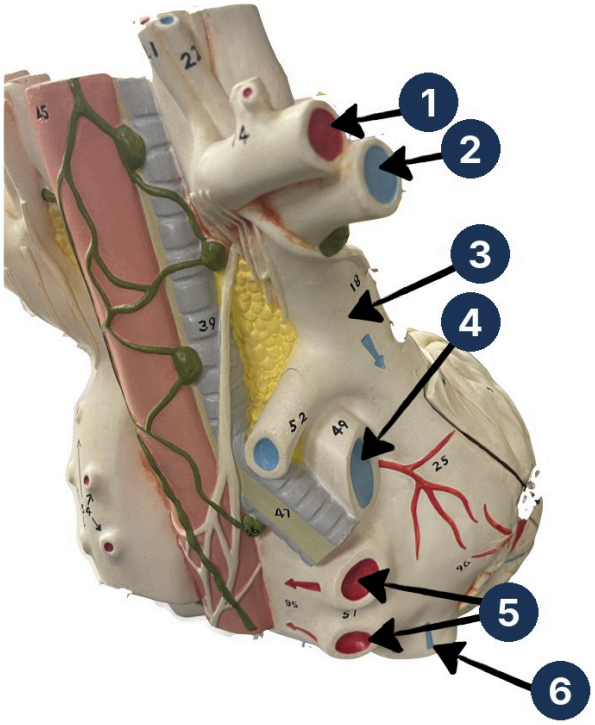

1. Ligamentum arteriosum (fetal structure: ductus arteriosus)
2. Left pulmonary artery
3. Left auricle / left atrium
4. Great cardiac vein
5. Left ventricle
6. Aorta
7. Left main stem bronchus
8. Left pulmonary veins

Check your answers, then wipe the front clean for the next round.

MEDMASTERS ANATOMY ATLAS · HEART · CARD 25 · HEART AND GREAT VESSELS MODEL

PRACTICE

# Right side view




1 _____

2 _____

3 _____

4 _____

5 _____

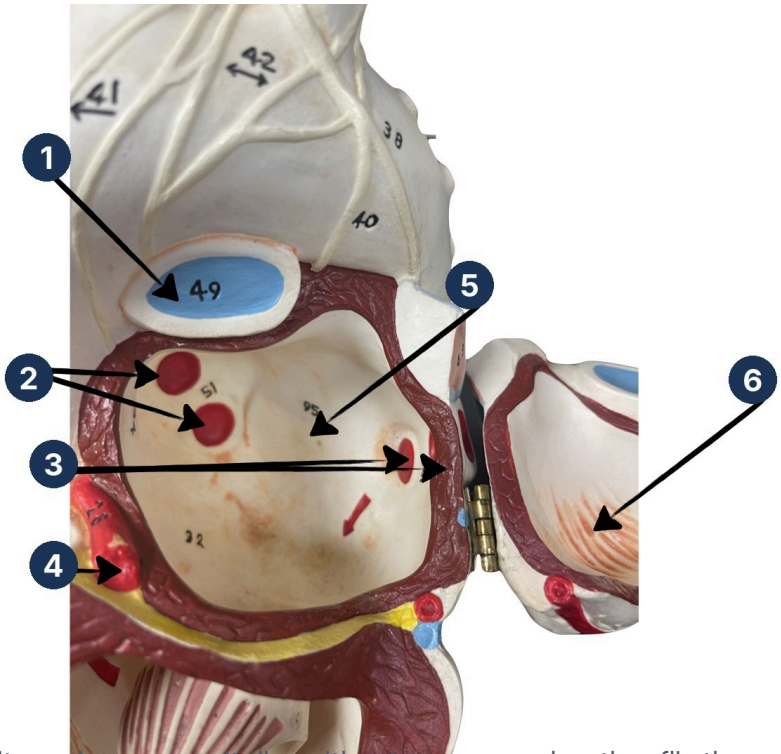
6 _____

Write each answer on its line with a dry-erase marker, then flip the card to check.

MEDMASTERS ANATOMY ATLAS · HEART · CARD 26 · HEART AND GREAT VESSELS MODEL

PRACTICE

# Left atrium opened




1 _____

2 _____

3 _____

4 _____

5 _____

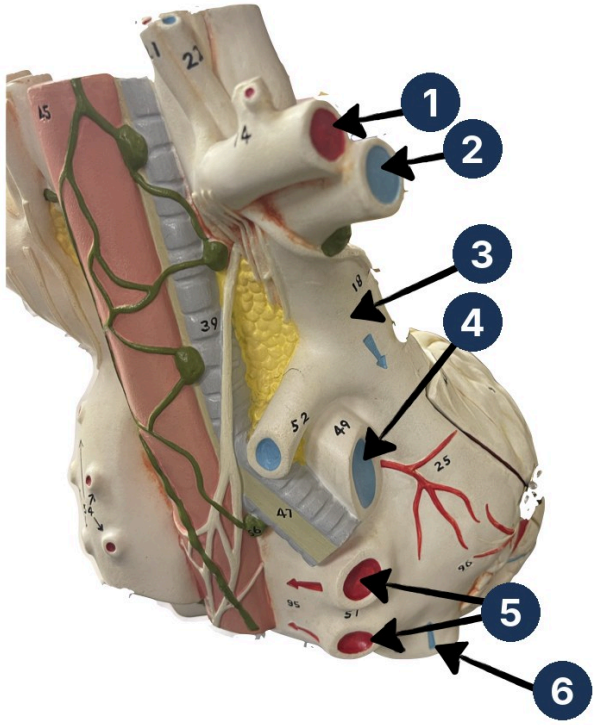
6 _____

Write each answer on its line with a dry-erase marker, then flip the card to check.

MEDMASTERS ANATOMY ATLAS · HEART · CARD 25 · HEART AND GREAT VESSELS MODEL

ANSWER KEY

# Right side view




1. Right subclavian artery
2. Right subclavian vein
3. Superior vena cava
4. Right pulmonary artery
5. Right pulmonary veins
6. Inferior vena cava

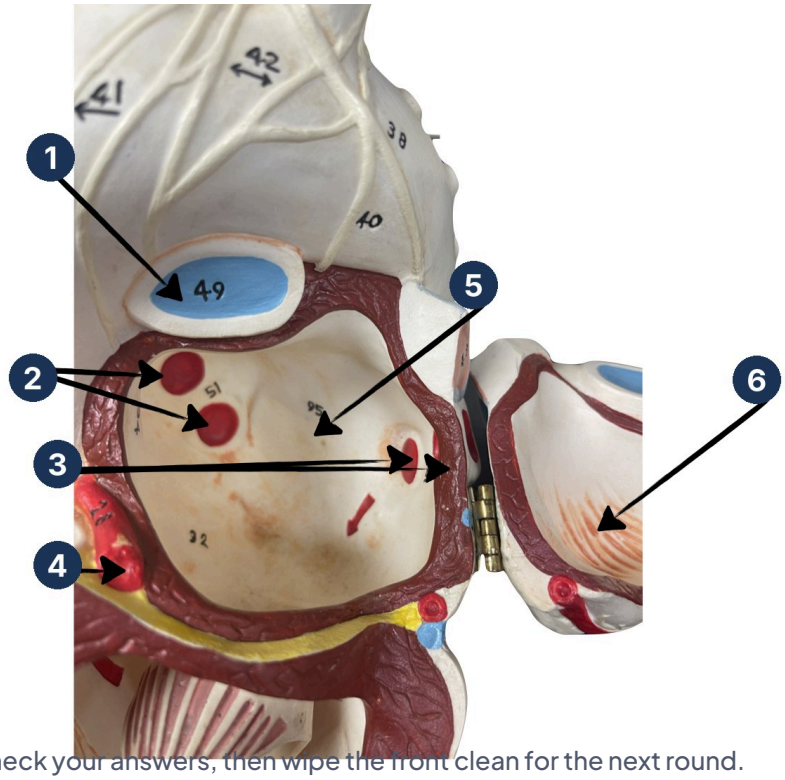
Check your answers, then wipe the front clean for the next round.

---

MEDMASTERS ANATOMY ATLAS · HEART · CARD 26 · HEART AND GREAT VESSELS MODEL

ANSWER KEY

# Left atrium opened



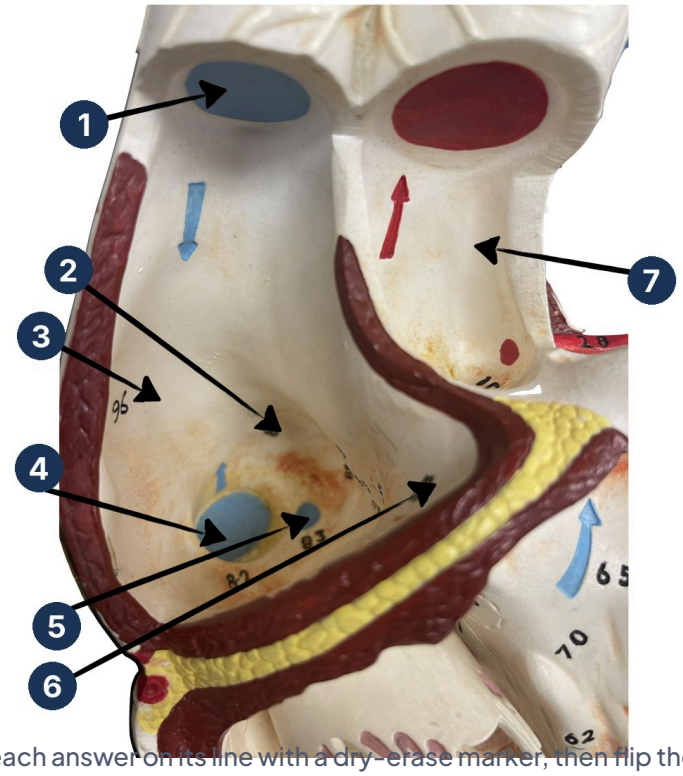

1. Right pulmonary artery
2. Openings for the pulmonary veins
3. Openings for the pulmonary veins
4. Left coronary artery
5. Left atrium
6. Pectinate muscles

Check your answers, then wipe the front clean for the next round.

MEDMASTERS ANATOMY ATLAS · HEART · CARD 27 · HEART AND GREAT VESSELS MODEL

PRACTICE

# Right atrium opened




1 _____

2 _____

3 _____

4 _____

5 _____

6 _____

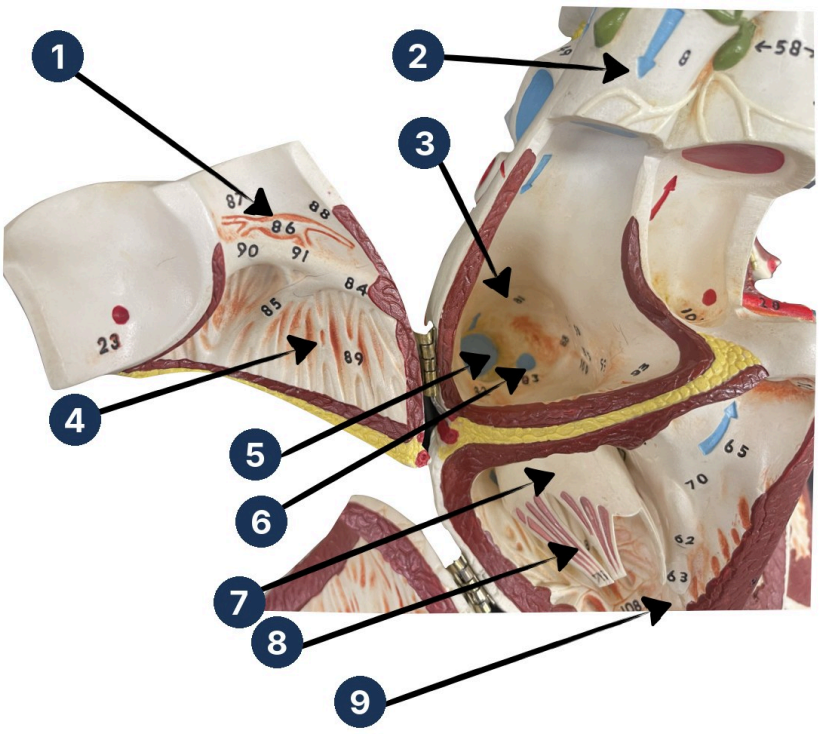
7 _____

Write each answer on its line with a dry-erase marker, then flip the card to check.

MEDMASTERS ANATOMY ATLAS · HEART · CARD 28 · HEART AND GREAT VESSELS MODEL

PRACTICE

# Right atrium and ventricle opened




1 _____

2 _____

3 _____

4 _____

5 _____

6 _____

7 _____

8 _____

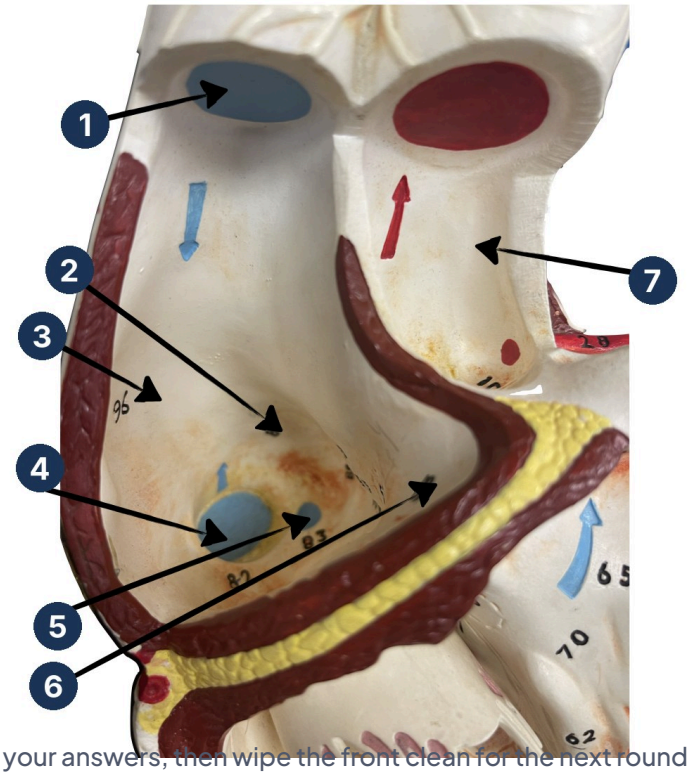
9 _____

Write each answer on its line with a dry-erase marker, then flip the card to check.

MEDMASTERS ANATOMY ATLAS · HEART · CARD 27 · HEART AND GREAT VESSELS MODEL

ANSWER KEY

# Right atrium opened



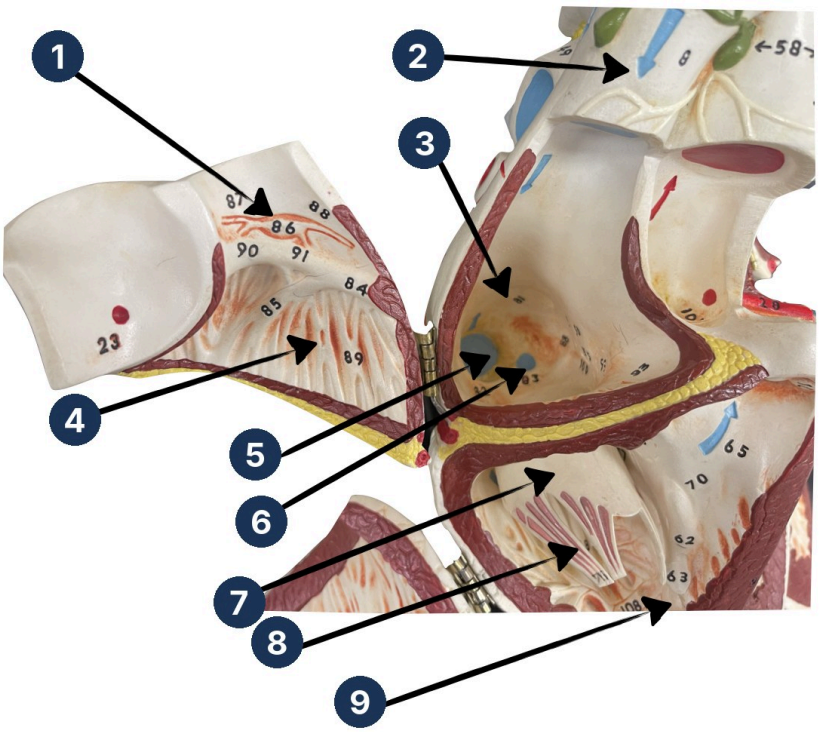

1. Superior vena cava
2. Fossa ovalis
3. Right atrium
4. Opening of the inferior vena cava
5. Opening of the coronary sinus
6. Tricuspid valve
7. Ascending aorta

Check your answers, then wipe the front clean for the next round.

MEDMASTERS ANATOMY ATLAS · HEART · CARD 28 · HEART AND GREAT VESSELS MODEL

ANSWER KEY

# Right atrium and ventricle opened

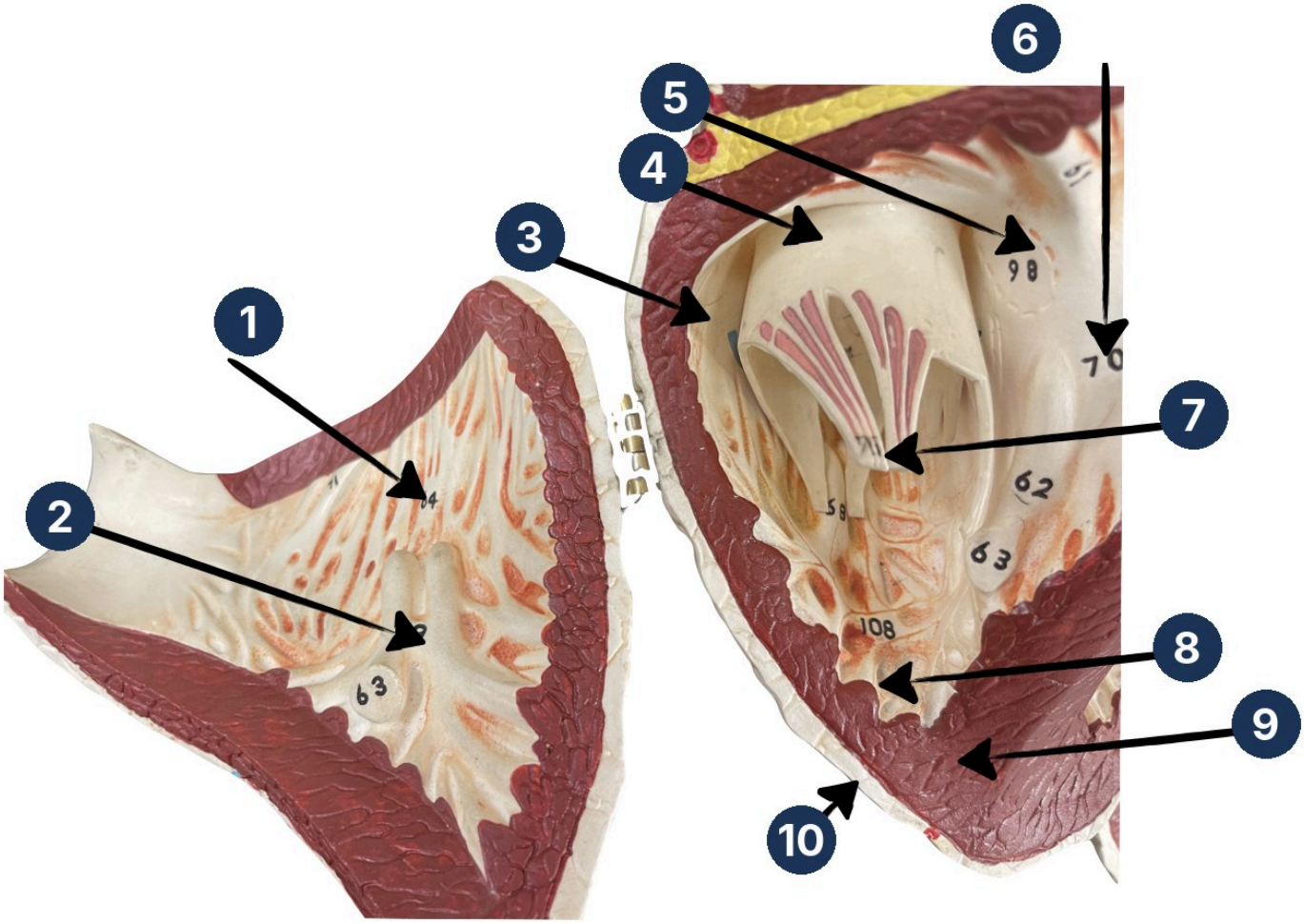



1. Sinoatrial node (SA node)
2. Superior vena cava
3. Right atrium
4. Pectinate muscles
5. Opening of the inferior vena cava
6. Opening of the coronary sinus
7. Tricuspid valve
8. Chordae tendineae
9. Right ventricle

Check your answers, then wipe the front clean for the next round.

PRACTICE

# Right ventricle opened




1 _____

2 _____

3 _____

4 _____

5 _____

6 _____

7 _____

8 _____

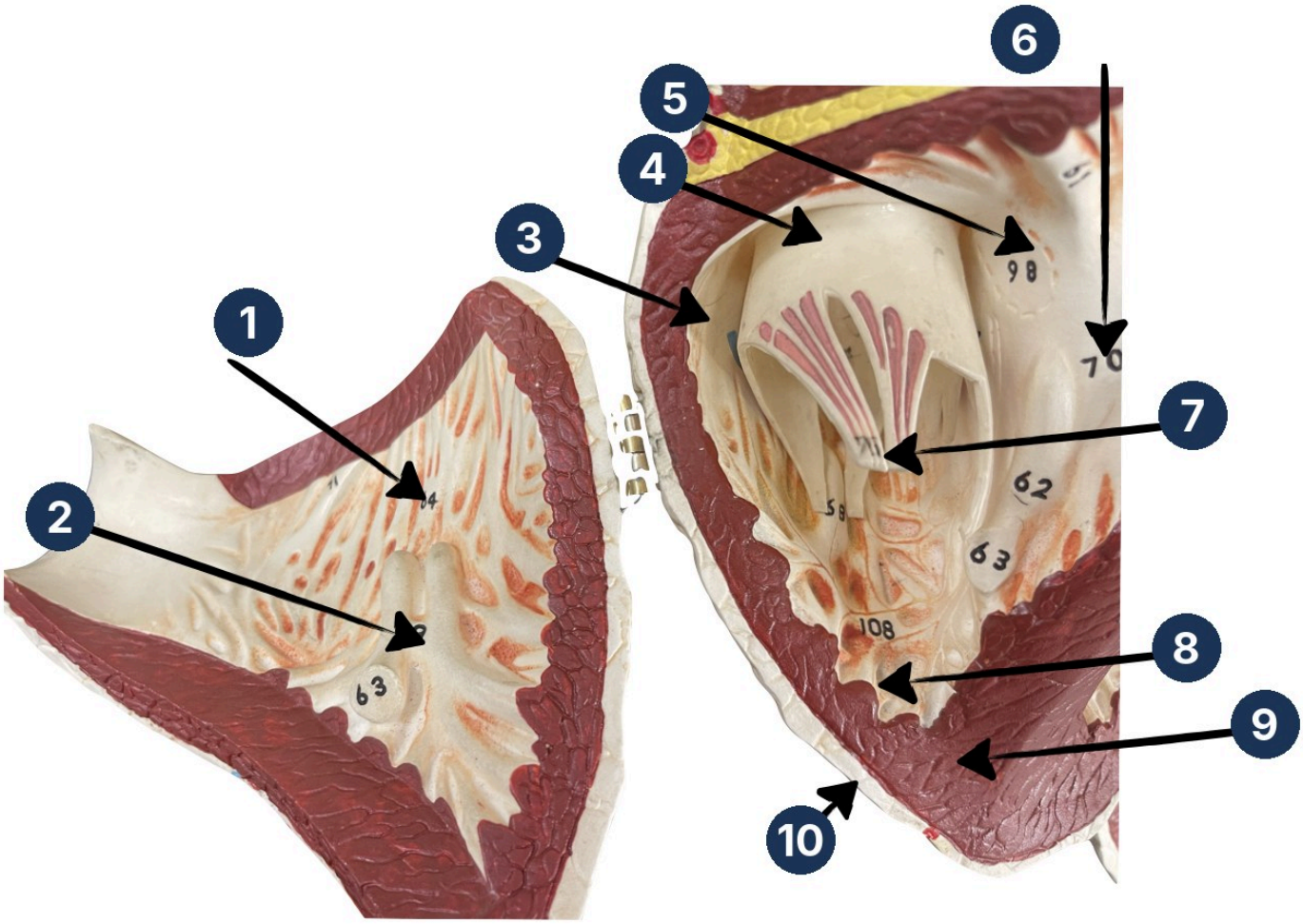
9 _____

10 _____

Write each answer on its line with a dry-erase marker, then flip the card to check.

ANSWER KEY

# Right ventricle opened

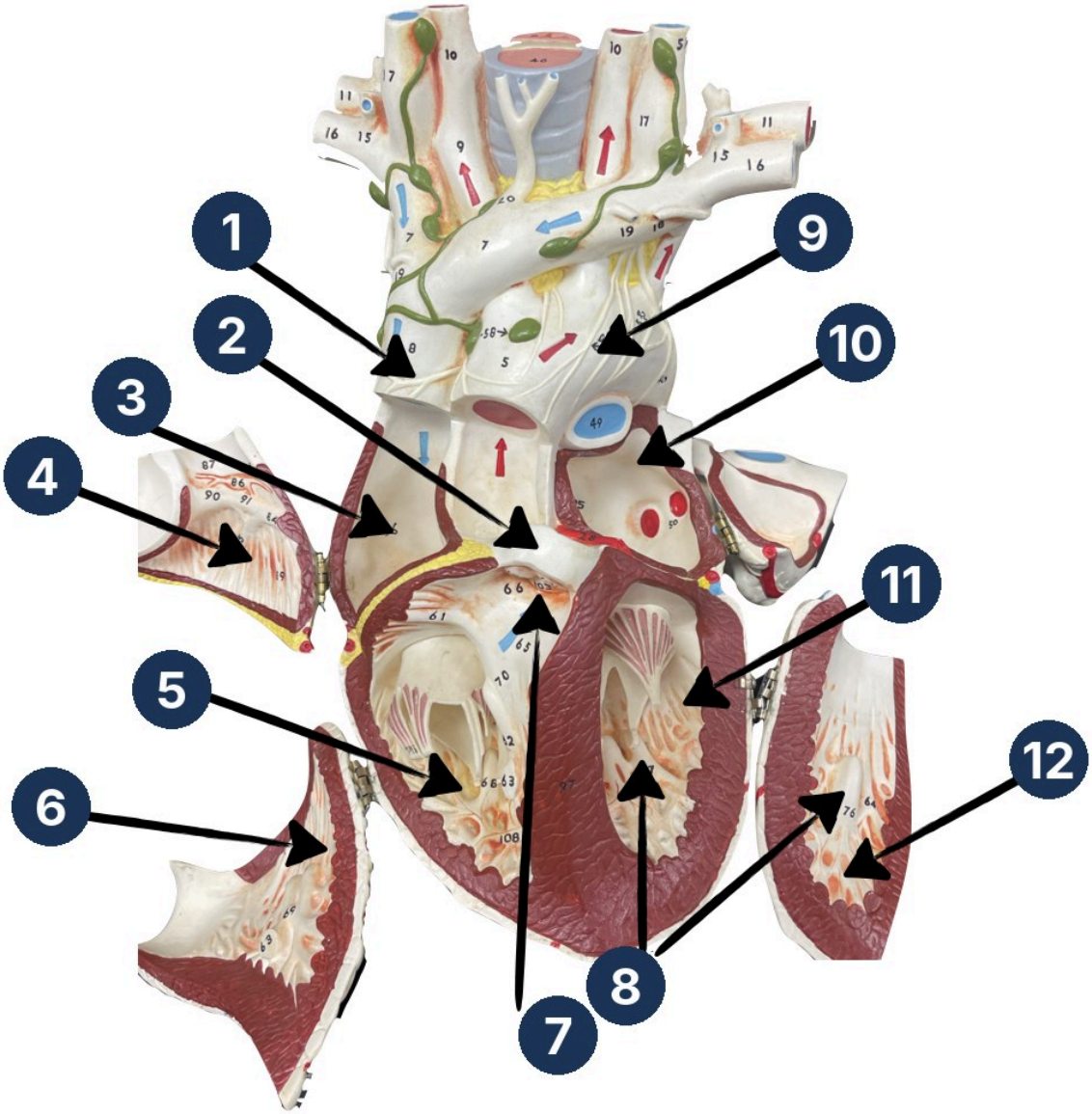



1. Trabeculae carneae
2. Anterior papillary muscle
3. Right ventricle (space)
4. Tricuspid valve
5. Interventricular septum
6. Papillary muscle
7. Chordae tendineae
8. Endocardium (innermost layer)
9. Myocardium (middle muscle layer)
10. Epicardium (outermost layer, also called the visceral pericardium)

Check your answers, then wipe the front clean for the next round.

PRACTICE

# All four chambers opened




1 _____

2 _____

3 _____

4 _____

5 _____

6 _____

7 _____

8 _____

9 _____

10 _____

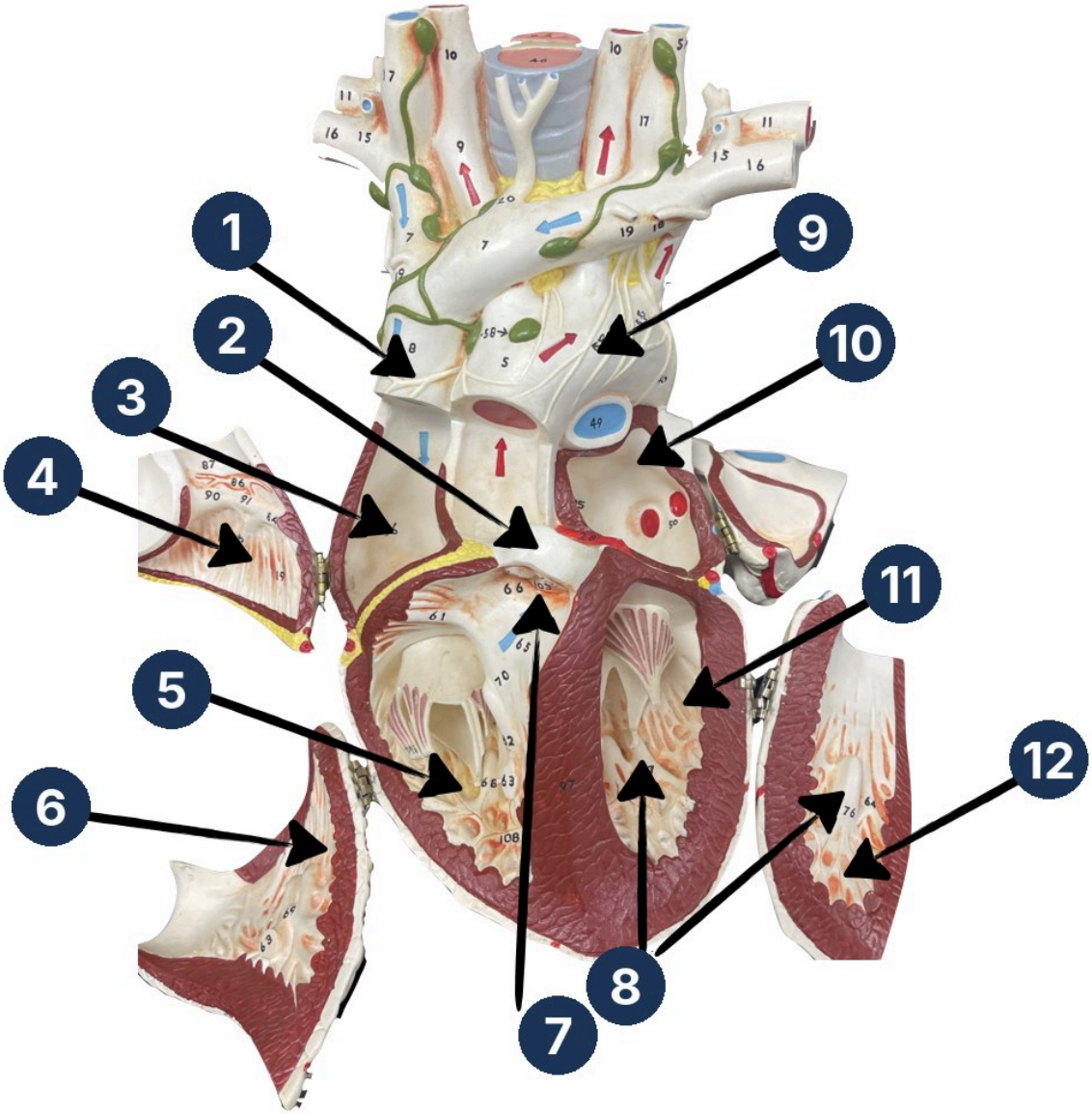
11 _____

12 _____

Write each answer on its line with a dry-erase marker, then flip the card to check.

ANSWER KEY

# All four chambers opened

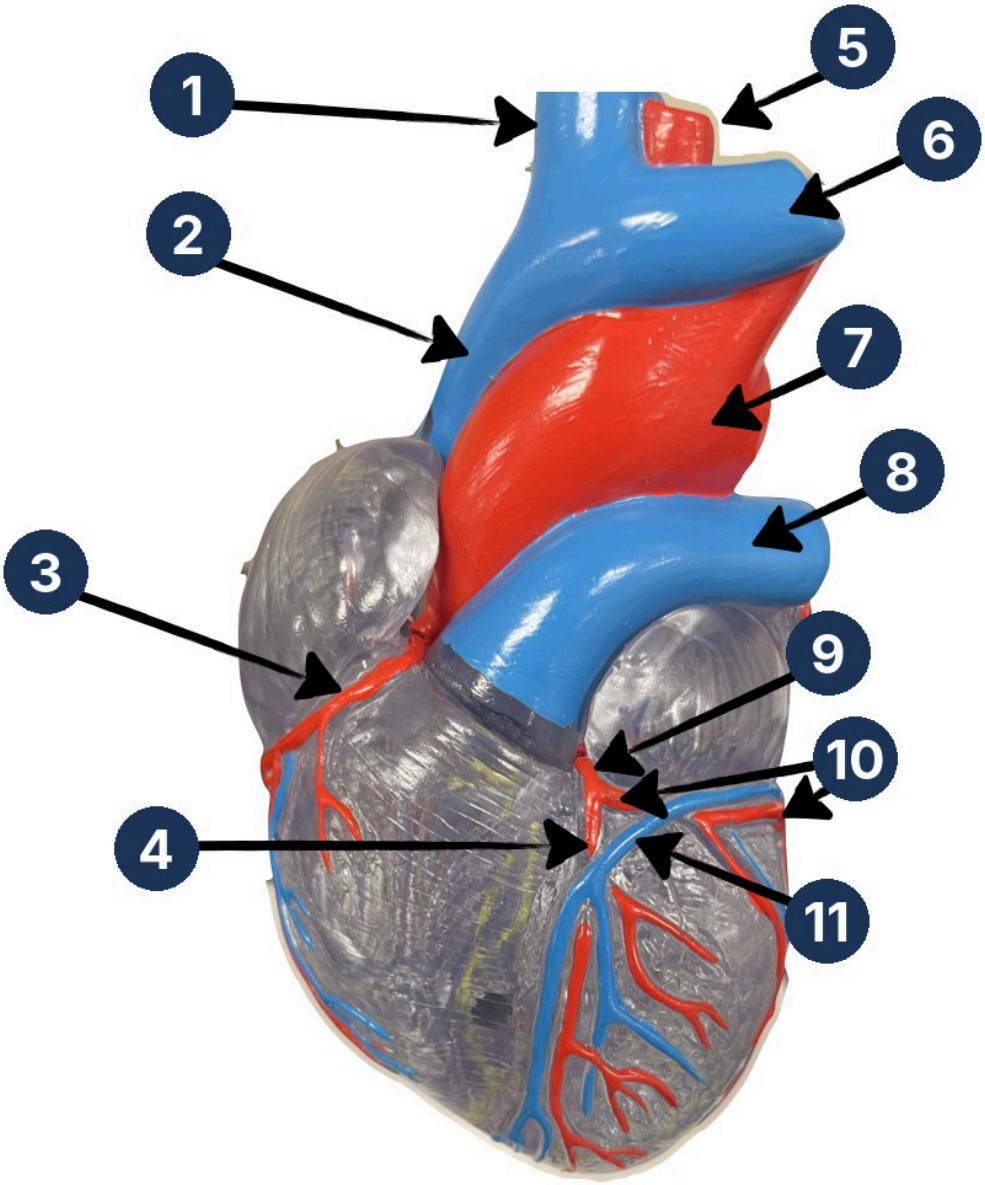



1. Superior vena cava
2. Pulmonary trunk
3. Right atrium
4. Pectinate muscles
5. Right ventricle
6. Trabeculae carneae
7. Pulmonic valve
8. Papillary muscle
9. Aorta
10. Left atrium
11. Left ventricle
12. Trabeculae carneae

Check your answers, then wipe the front clean for the next round.

PRACTICE

# Coronary vessels




1 _____

2 _____

3 _____

4 _____

5 _____

6 _____

7 _____

8 _____

9 _____

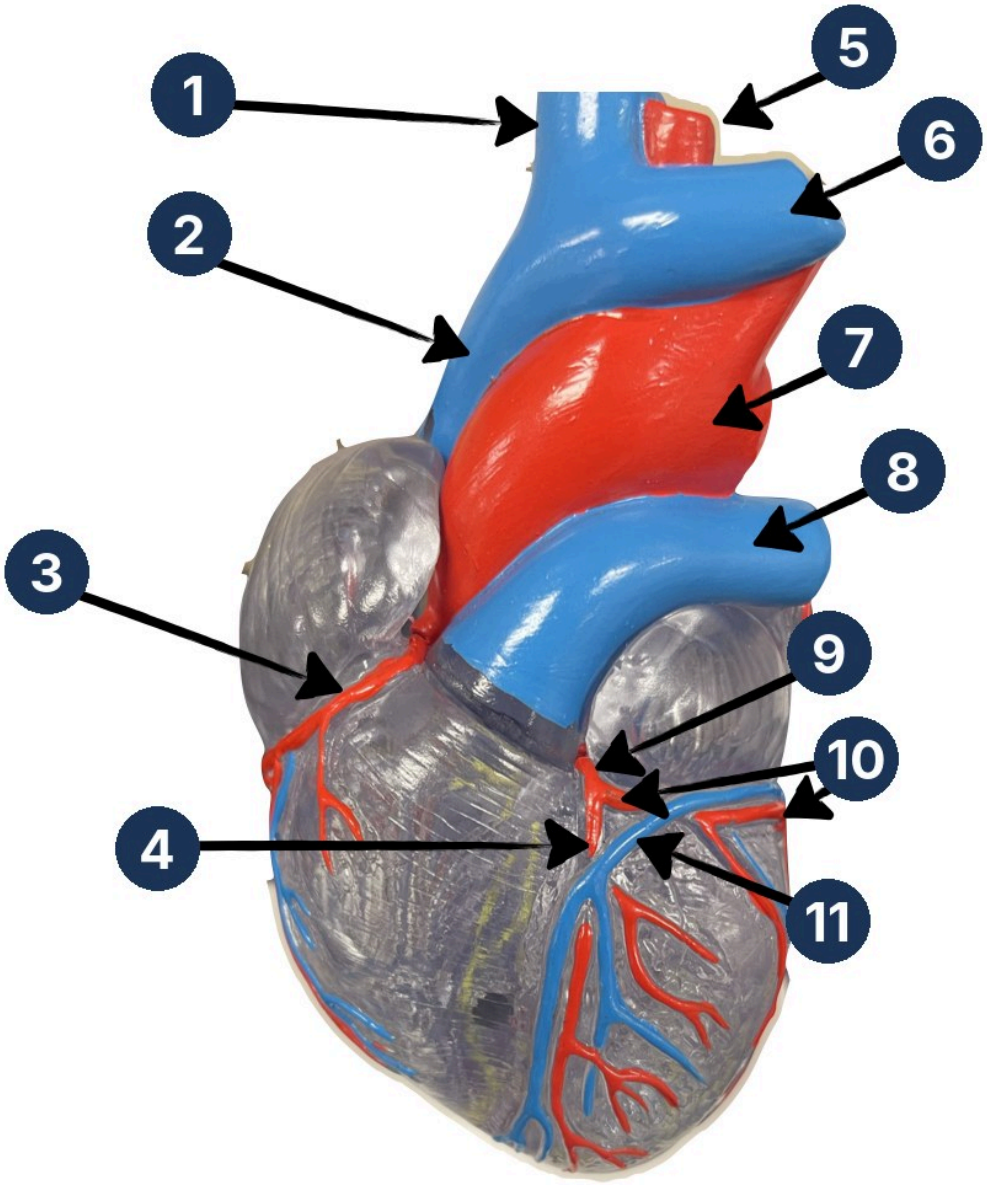
10 _____

11 _____

Write each answer on its line with a dry-erase marker, then flip the card to check.

ANSWER KEY

# Coronary vessels

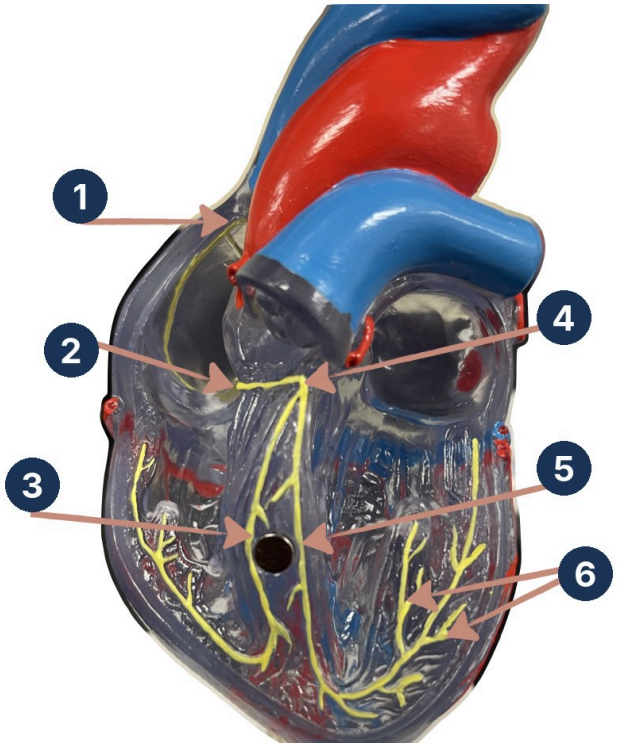



1. Right brachiocephalic vein
2. Superior vena cava
3. Right coronary artery
4. Anterior interventricular artery (left anterior descending)
5. Brachiocephalic trunk
6. Left brachiocephalic vein
7. Aorta
8. Pulmonary trunk
9. Left coronary artery
10. Circumflex artery
11. Great cardiac vein

Check your answers, then wipe the front clean for the next round.

# Conduction system

PRACTICE




1 _____

2 _____

3 _____

4 _____

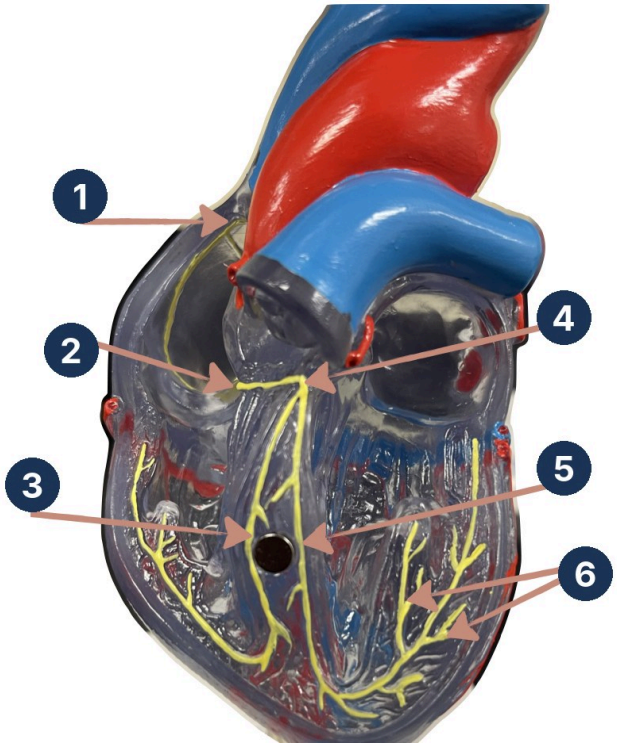
5 _____

6 _____

Write each answer on its line with a dry-erase marker, then flip the card to check.

# Conduction system

ANSWER KEY




1. Sinoatrial (SA) node: intrinsic rate 60 to 100 bpm
2. Atrioventricular (AV) node: intrinsic rate 40 to 60 bpm
3. Right bundle branch: no intrinsic rate (carries the impulse only)
4. Bundle of His: intrinsic rate 40 to 60 bpm
5. Left bundle branch: no intrinsic rate (carries the impulse only)
6. Purkinje fibers: 20 to 40 bpm

Check your answers, then wipe the front clean for the next round.