DENTAL PORTFOLIO



Dr Joy Basem

Graduated 2025 — Faculty of Dentistry, Assiut University

PHONE / WHATSAPP
01274015831

EMAIL
joybasem22@gmail.com

INSTAGRAM
@dr.joybasem

DR JOY BASEM

Profile

EDUCATION

Bachelor of Dental Surgery (BDS) 2025

Faculty of Dentistry, Assiut University

Ranked 19th in Class · Top 9%

CLINICAL EXPERIENCE

- Esthetic & Restorative Dentistry 21
- Removable Prosthodontics 2
- Periodontics 4
- Pediatric Dentistry 4
- Fixed Prosthodontics 15
- Endodontics 2
- Oral Surgery 7

55 Documented clinical cases
across 7 dental specialties

CONTENTS

My Cases

01 **Esthetic & Restorative Dentistry** 04
21 cases

02 **Fixed Prosthodontics** 26
15 cases

03 **Removable Prosthodontics** 42
2 cases

04 **Endodontics** 45
2 cases

05 **Periodontics** 48
4 cases

06 **Oral Surgery** 53
7 cases

07 **Pediatric Dentistry** 61
4 cases

01

Esthetic & Restorative Dentistry

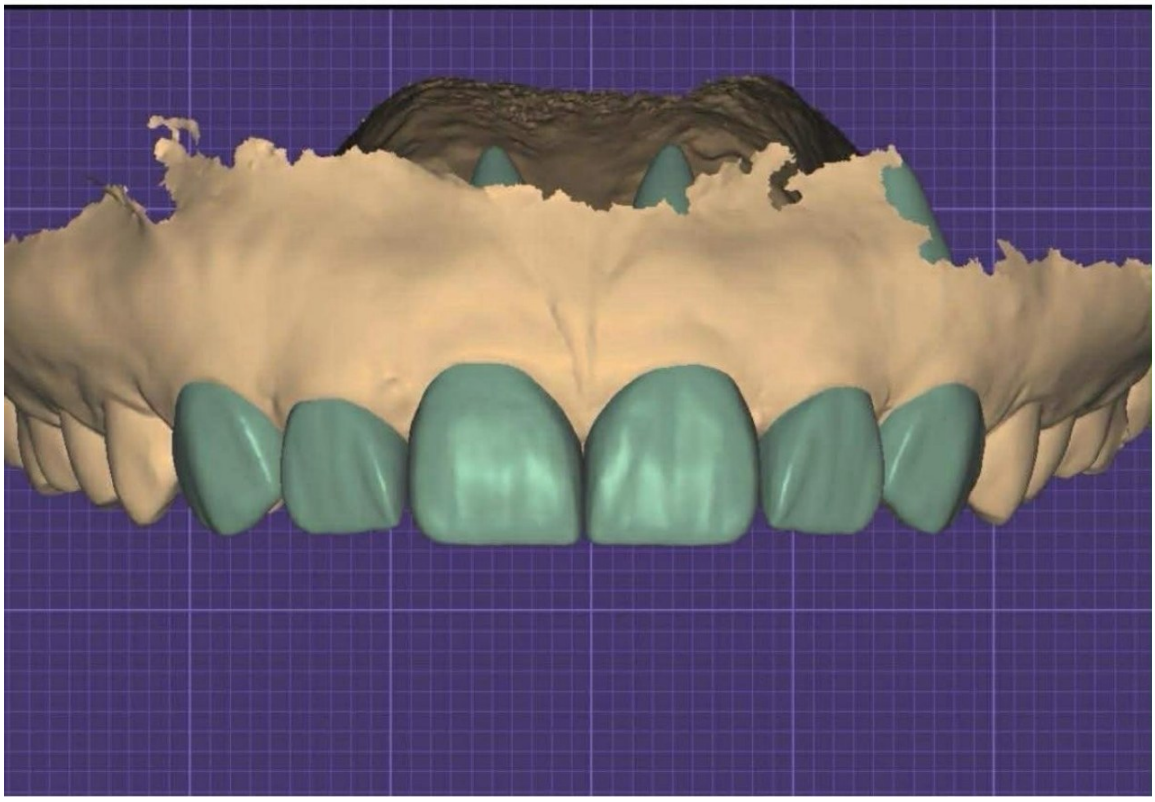
21 CLINICAL CASES


Reshaping of Peg shape lateral incisor ✨


BEFORE
AFTER

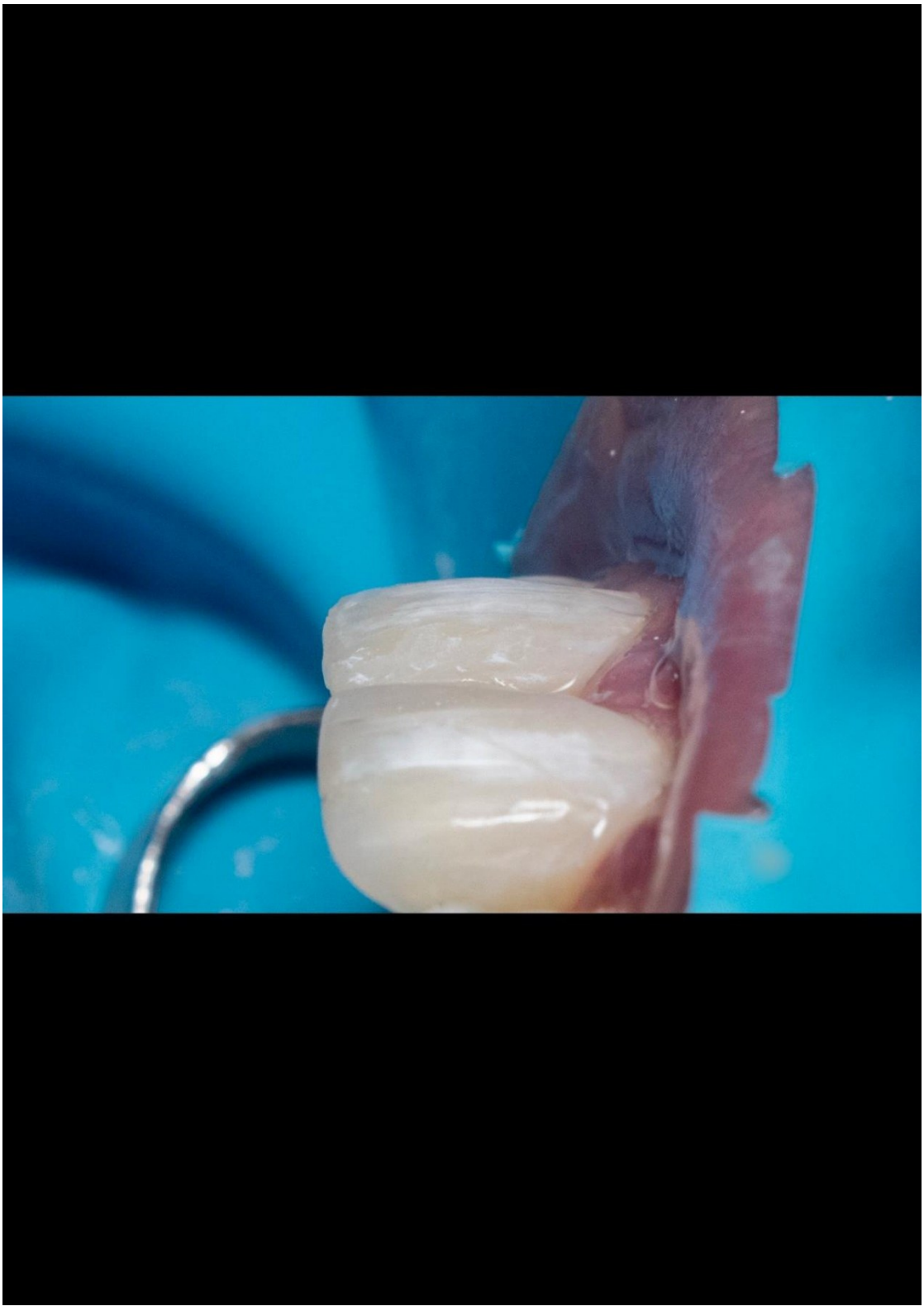

Before
Cavity
After

Mockup for Multiple Diastema Closure

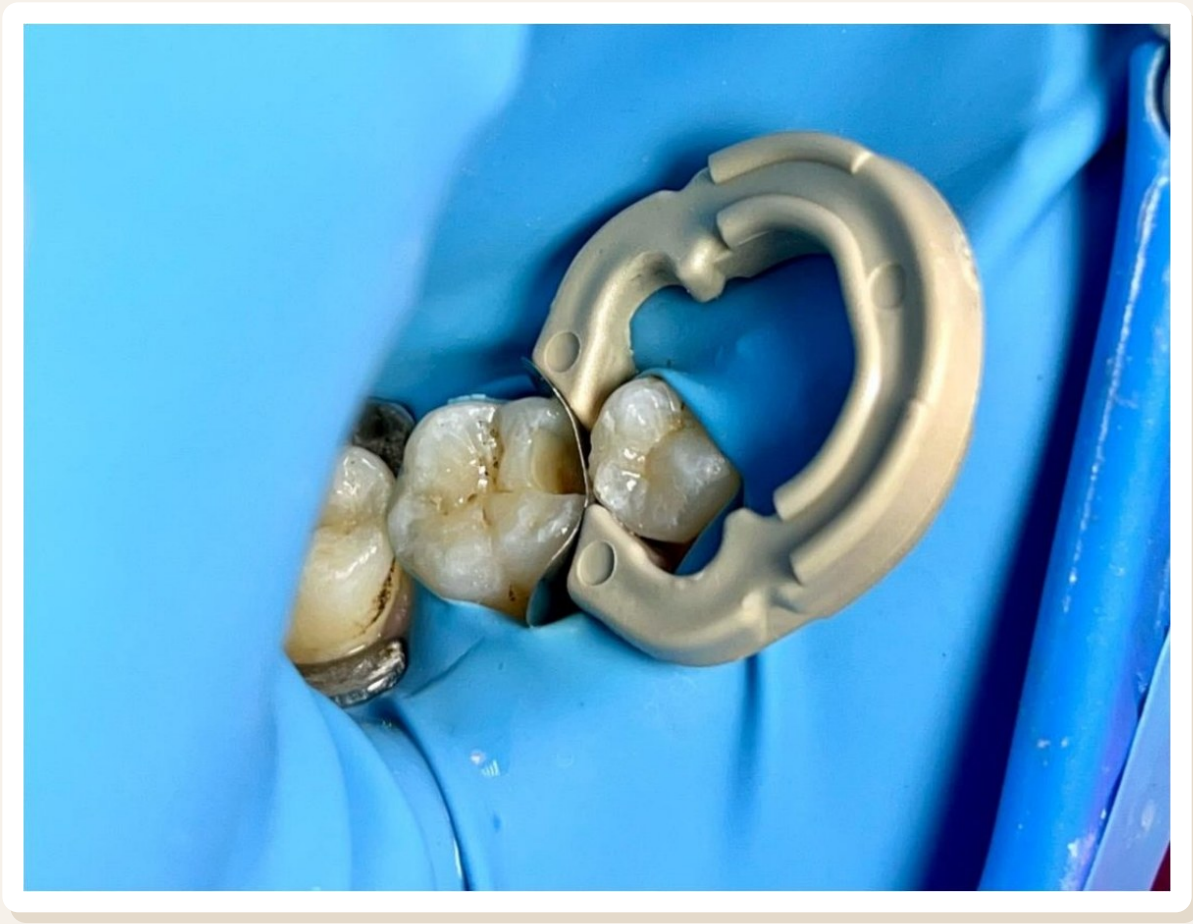



Multiple diastema
closure from canine to
canine






BEFORE
AFTER




simple class 2 caries


DENTAL CASE STUDY
BEFORE
AFTER
DR. JOY BASEM
DENTIST
DENTAL CARE · ESTHETICS · ORAL HEALTH


DIASTEMA CLOSURE
BETWEEN LOWER 1 AND 2
DR. JOY BASEM
DENTIST


DR. JOY BASEM
DENTIST


DR. JOY BASEM
DENTIST


TRAUMATIC FRACTURE TO UPPER CENTRAL INCISORS
DR. JOY BASEM
DENTIST
DENTAL CARE • ESTHETICS • ORAL HEALTH

CLASS III AND IV COMPOSITE RESTORATION




DR. JOY BASEM
DENTIST
DENTAL CARE • CSTHETICS • ORAL HEALTH


Class III composite
restorations


ASW


DR. JOY BASEM
DENTIST
DENTAL CARE • ESTHETICS • ORAL HEALTH


Class I composite restoration
with palatal extension

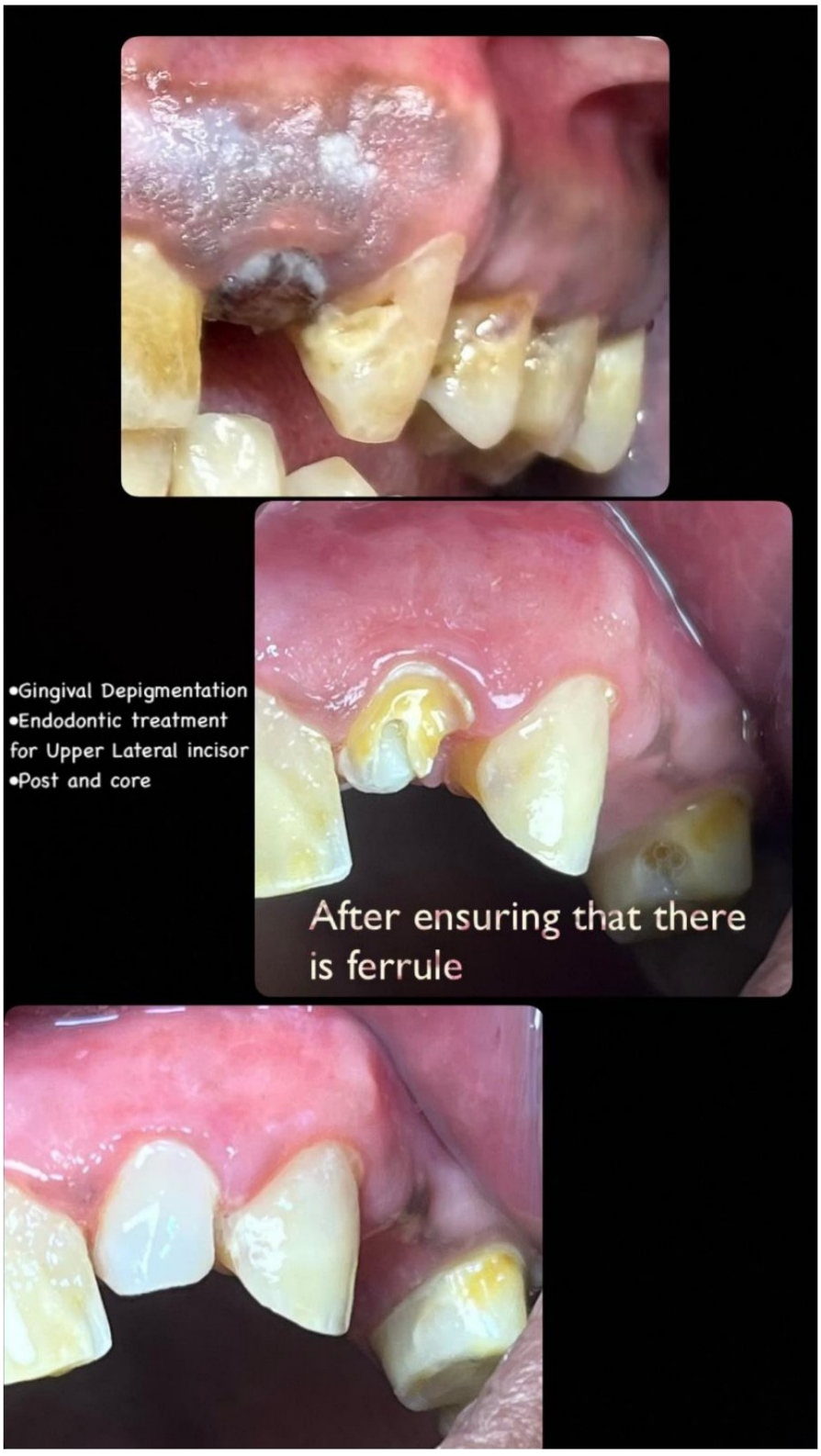
02

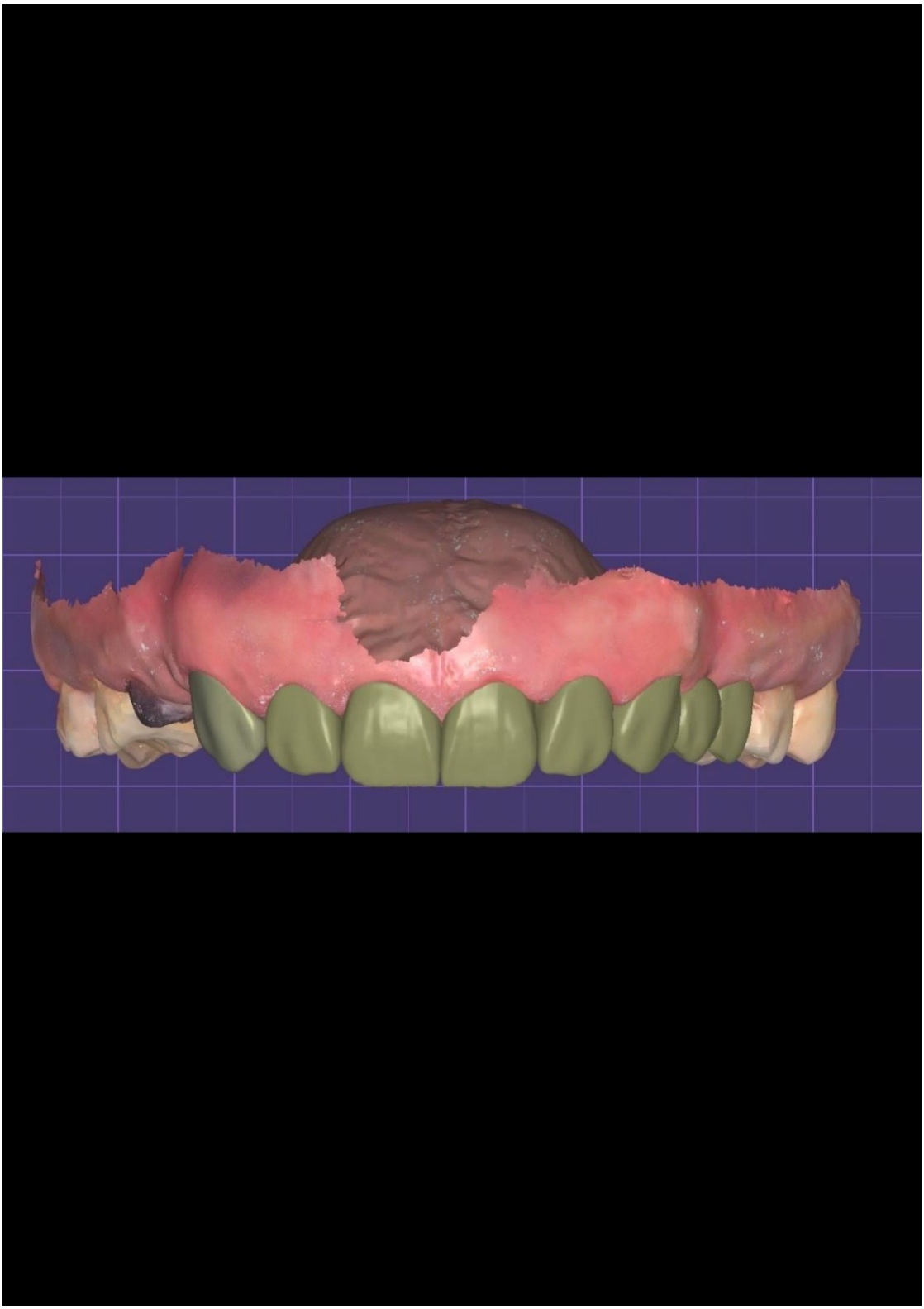
Fixed Prosthodontics

15 CLINICAL CASES

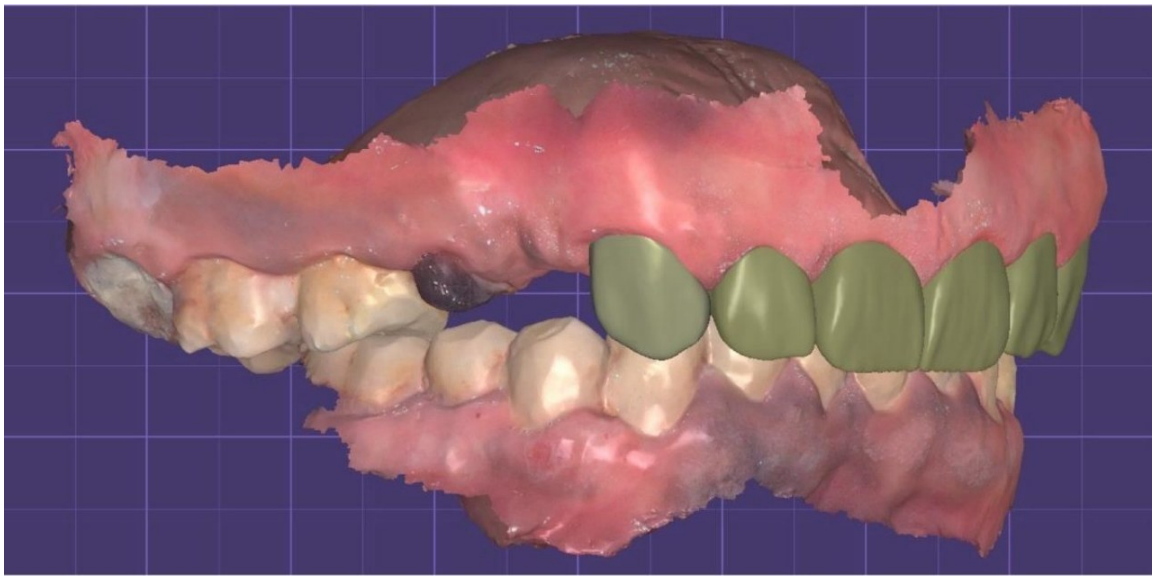

DR. JOY BASEM
DENTIST
FULL ARCH REHABILITATION
AFTER DEPIGMENTATION


DR. JOY BASEM
DENTIST
DENTAL CARE • ESTHETICS • ORAL HEALTH


•Gingival Depigmentation
•Endodontic treatment for Upper Lateral incisor
•Post and core
After ensuring that there is ferrule

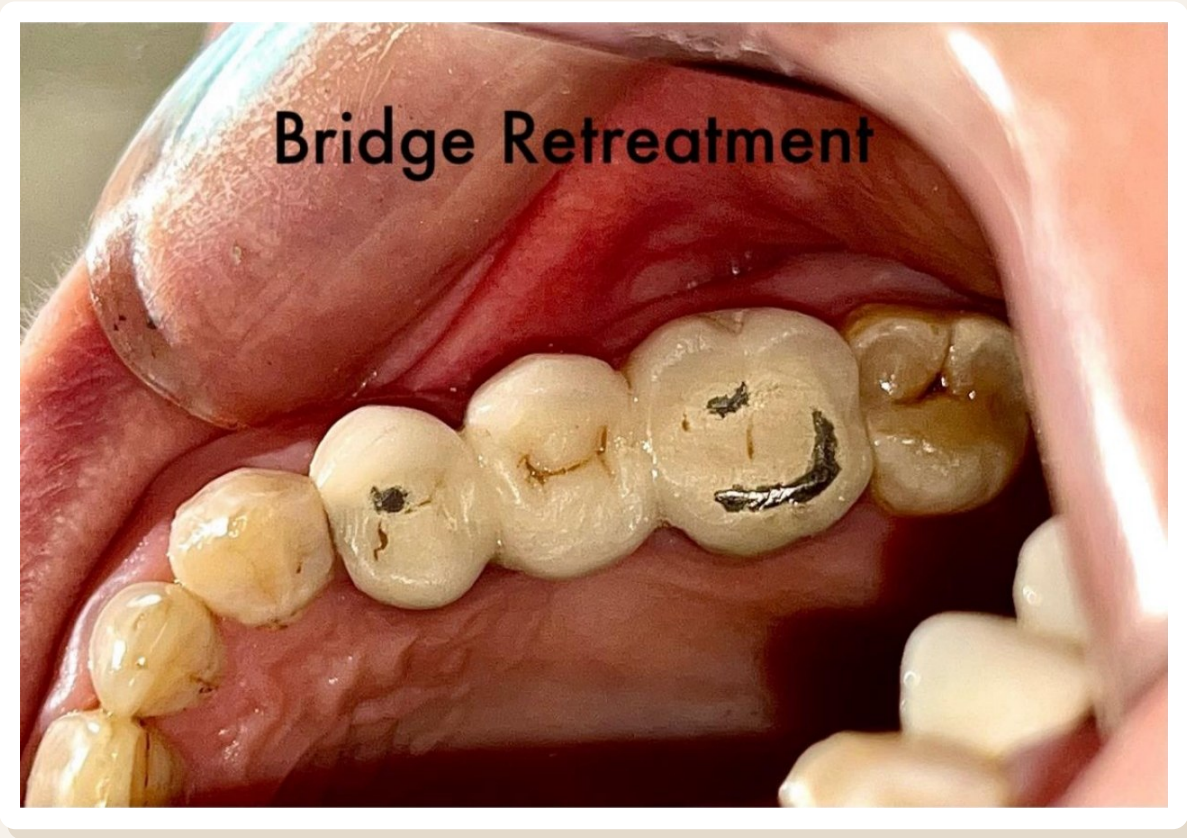



DR. JOY BASEM
DENTIST




DR. JOY BASEM
DENTIST


SNAP ON SMILE
DR. JOY BASEM
DENTIST
DENTAL CARE • ESTHETICS • ORAL HEALTH


Bridge Retreatment

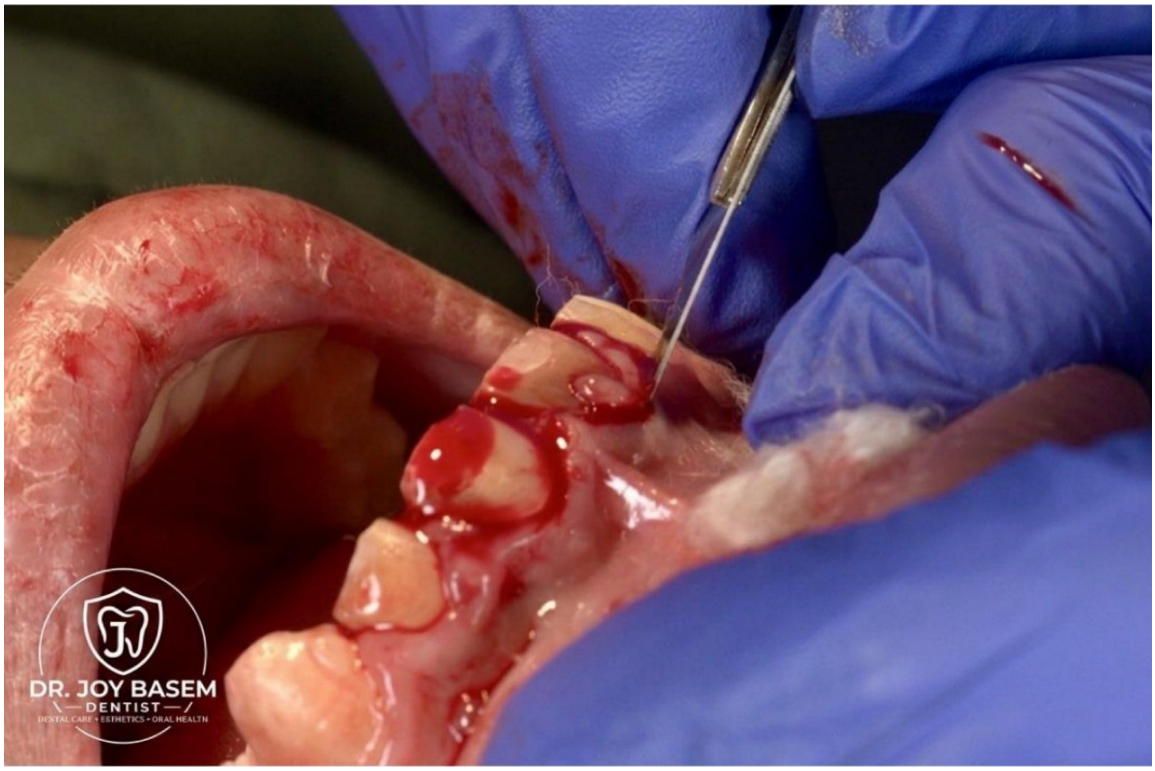


Full arch rehabilitation




full arch rehabilitation case


DR. JOY BASEM
DENTIST
DENTAL CARE • ESTHETICS • ORAL HEALTH


DR. JOY BASEM
DENTIST
DENTAL CARE • ESTHETICS • ORAL HEALTH



4 ZIRCONIA CROWNS AFTER GINGIVECTOMY

03

Removable Prosthodontics

2 CLINICAL CASES


Removable
partial denture

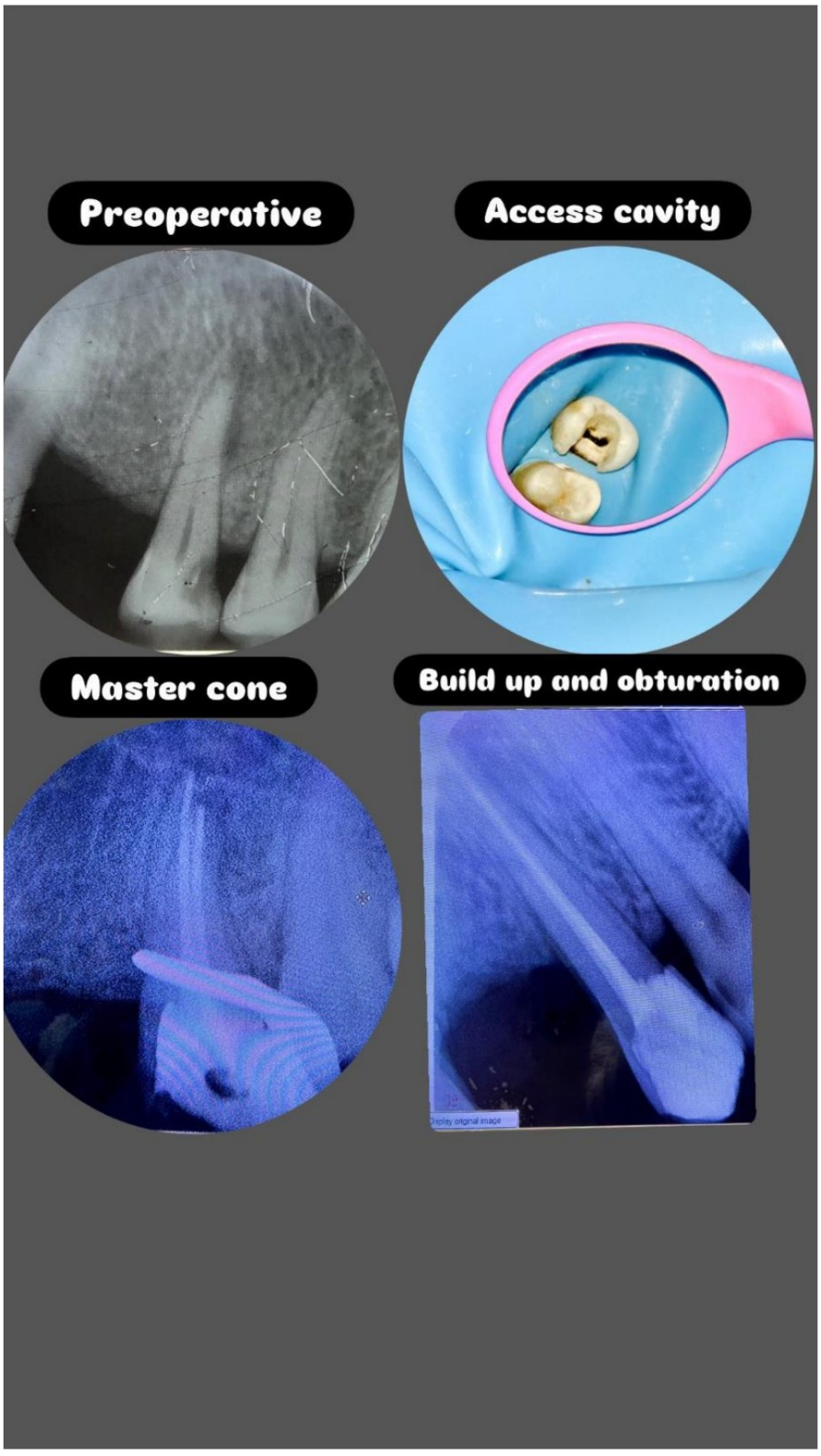

COMPLETE DENTURE
UPPER AND LOWER

04

Endodontics

2 CLINICAL CASES


endodontic treatment of
curved canals of Lower 6


Preoperative
Access cavity
Master cone
Build up and obturation

05

Periodontics

4 CLINICAL CASES


DR. JOY BASEM
DENTIST
DENTAL CARE • ESTHETICS • ORAL HEALTH


BEFORE
AFTER

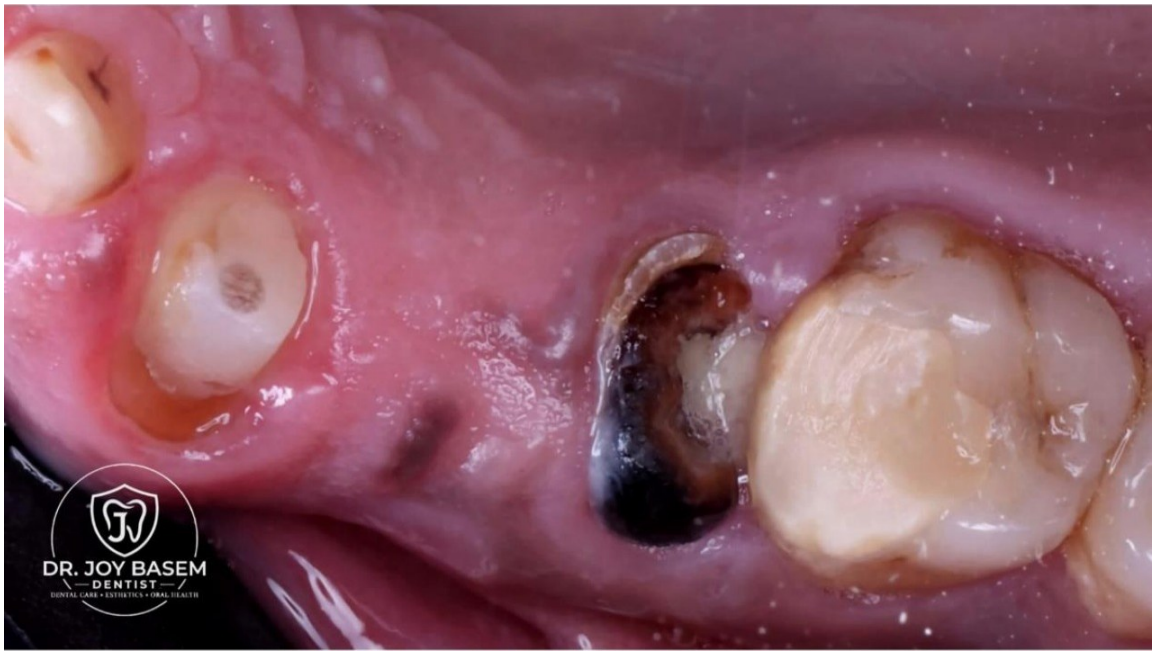

DR. JOY BASEM
DENTIST
DENTAL CARE • ESTHETICS • ORAL HEALTH

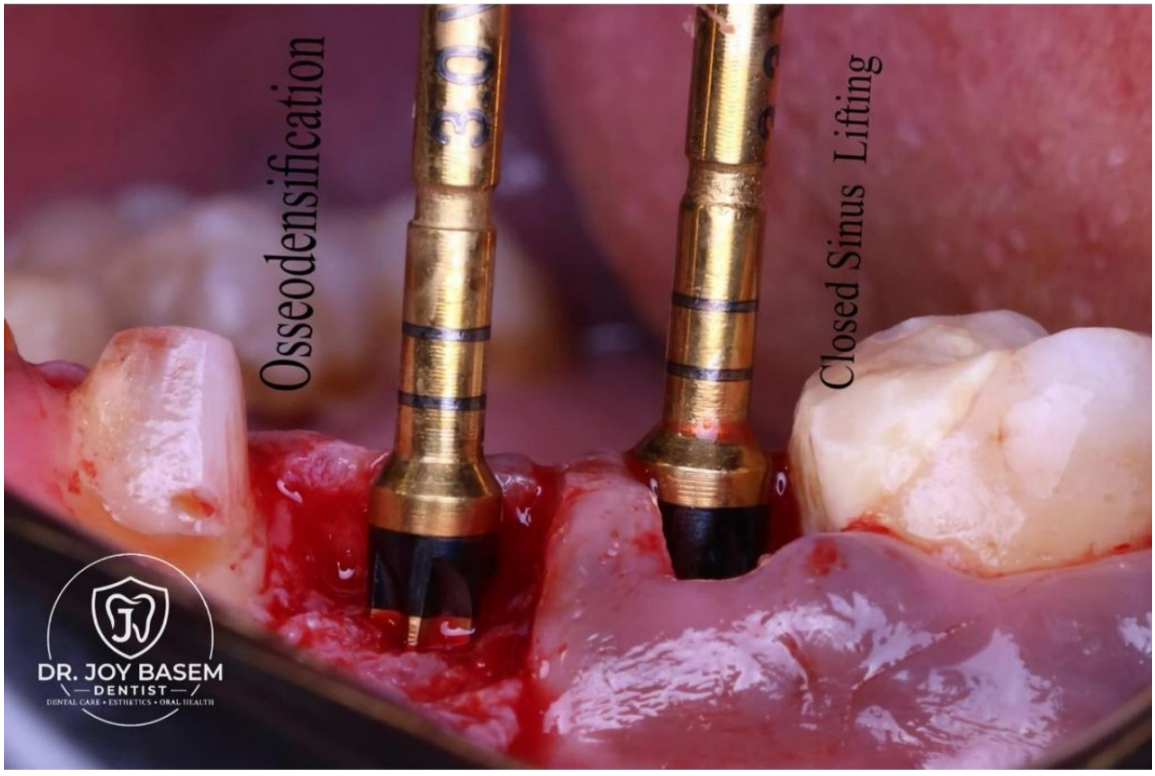

DR. JOY BASEM
DENTIST
DENTAL CARE · ESTHETICS · ORAL HEALTH

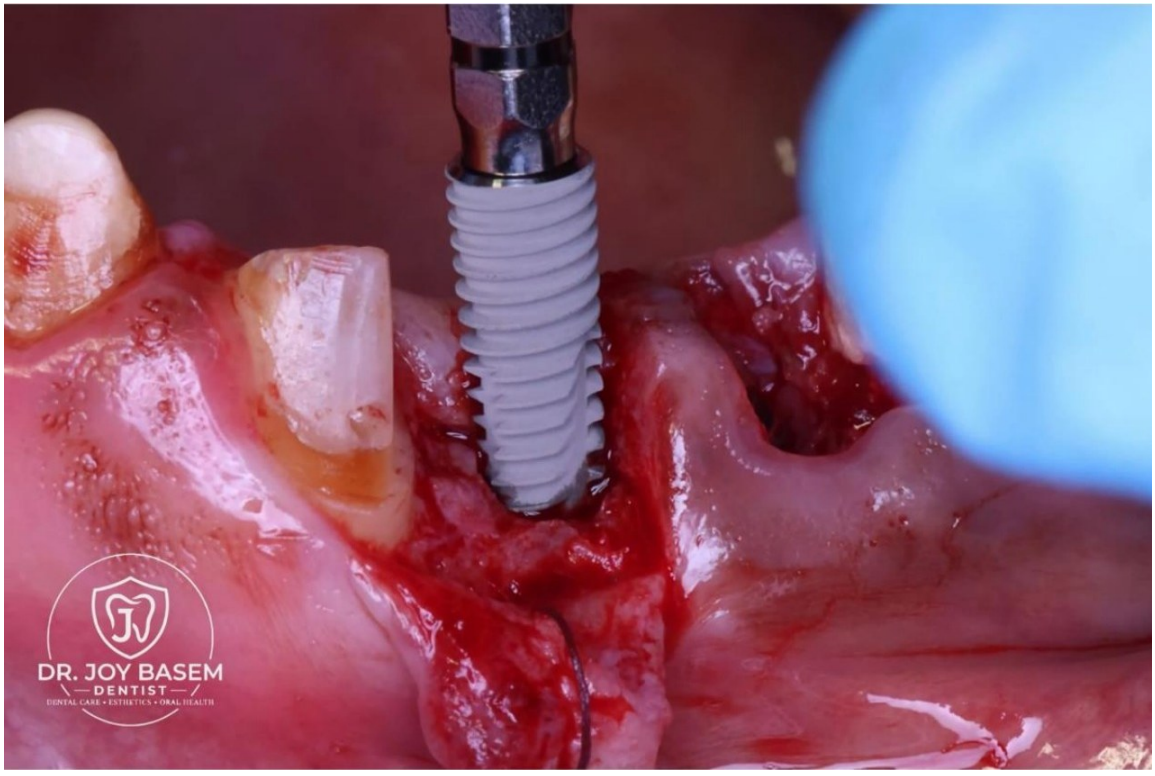
06

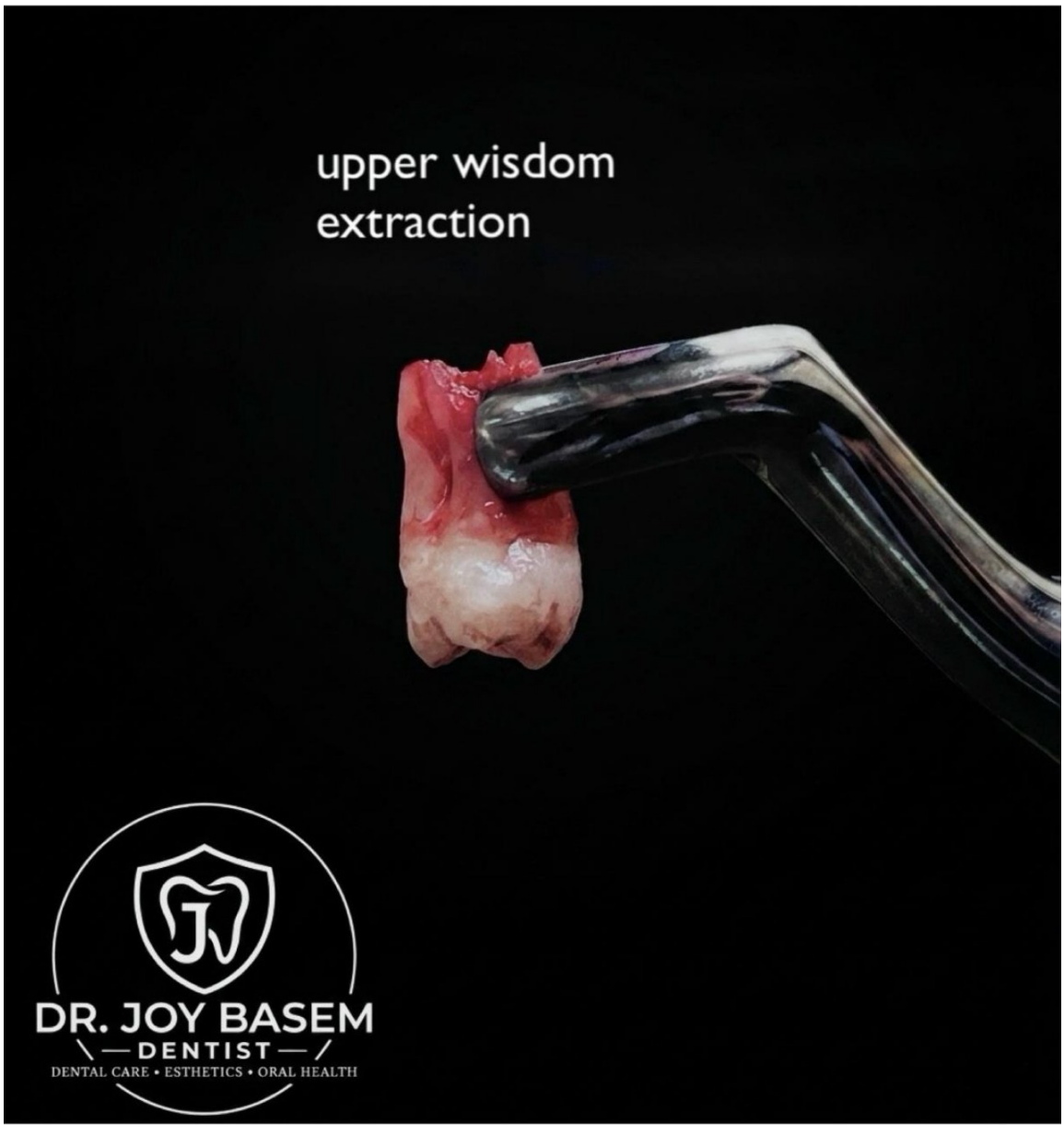
Oral Surgery

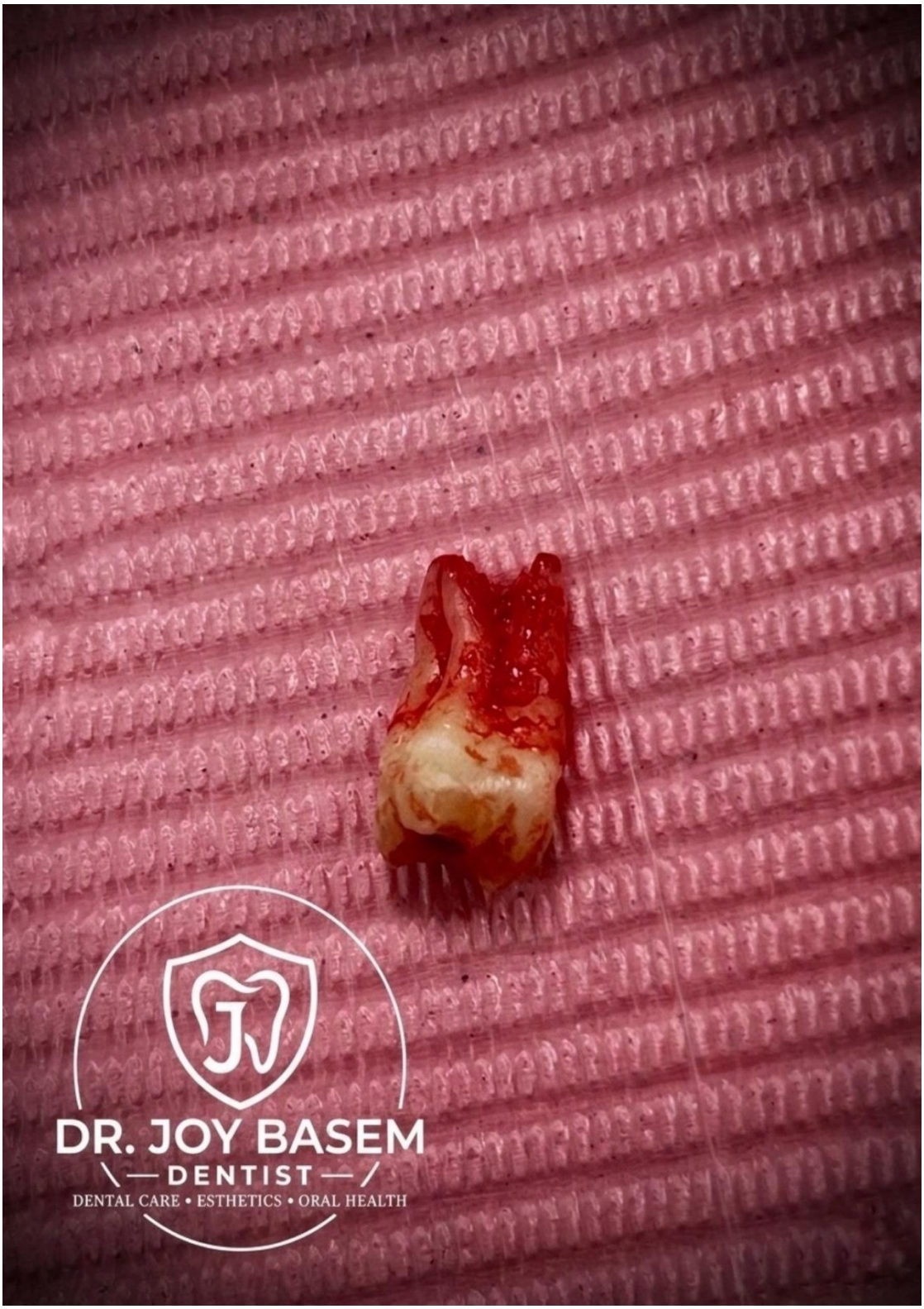
7 CLINICAL CASES


DR. JOY BASEM
DENTIST

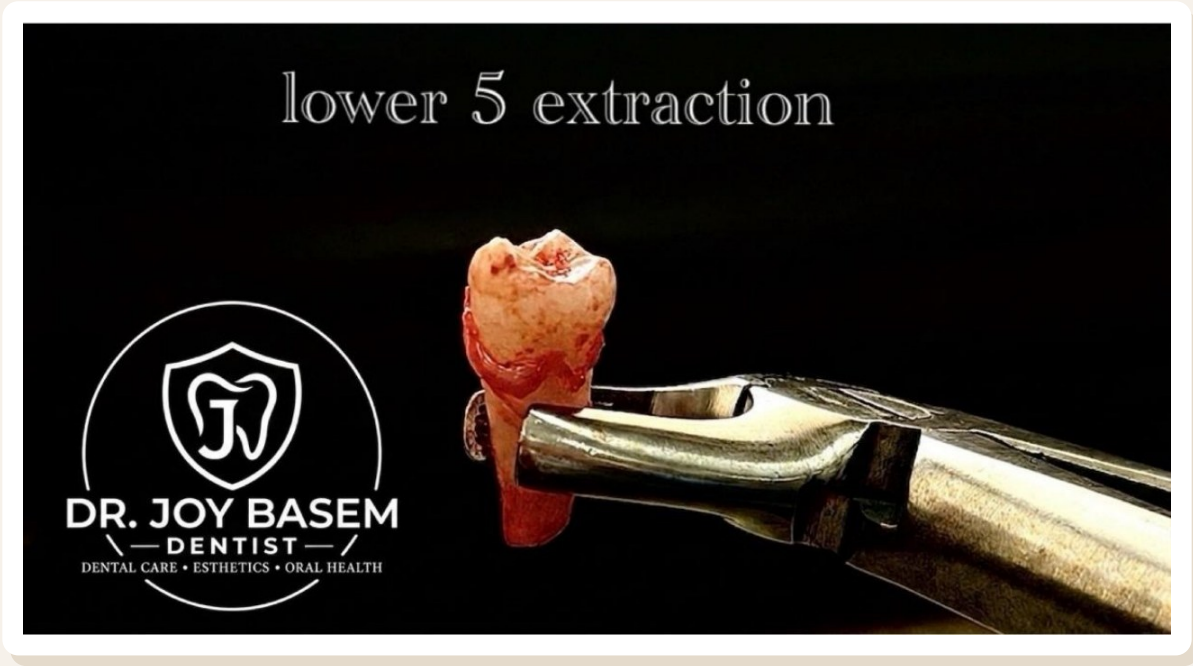

Osseodensification
Closed Sinus Lifting
DR. JOY BASEM
DENTIST
DENTAL CARE • ESTHETICS • ORAL HEALTH


DR. JOY BASEM
DENTIST
DENTAL CARE • ESTHETICS • ORAL HEALTH


upper wisdom
extraction
DR. JOY BASEM
DENTIST
DENTAL CARE • ESTHETICS • ORAL HEALTH


DR. JOY BASEM
DENTIST
DENTAL CARE • ESTHETICS • ORAL HEALTH

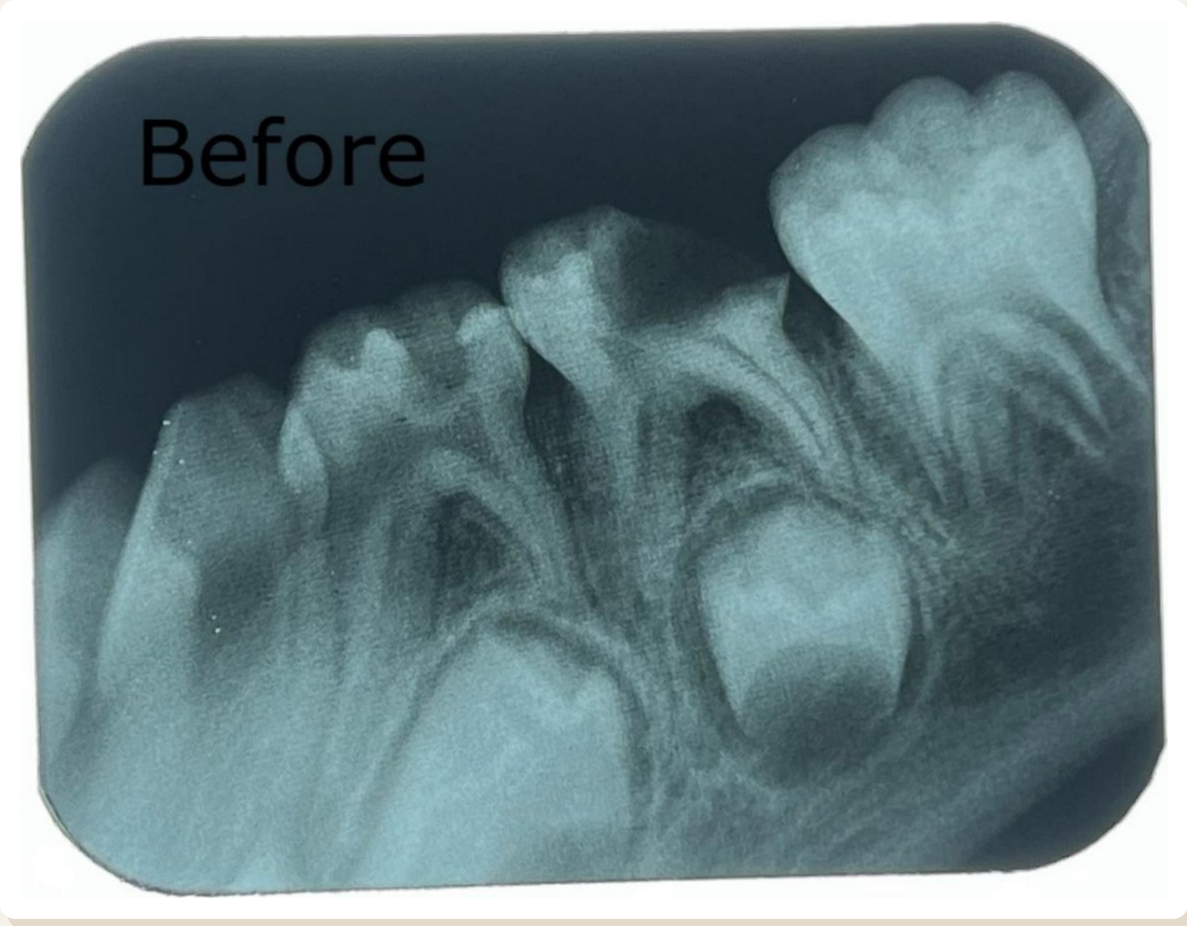

upper 4 extraction
DR. JOY BASEM
DENTIST
DENTAL CARE • ESTHETICS • ORAL HEALTH

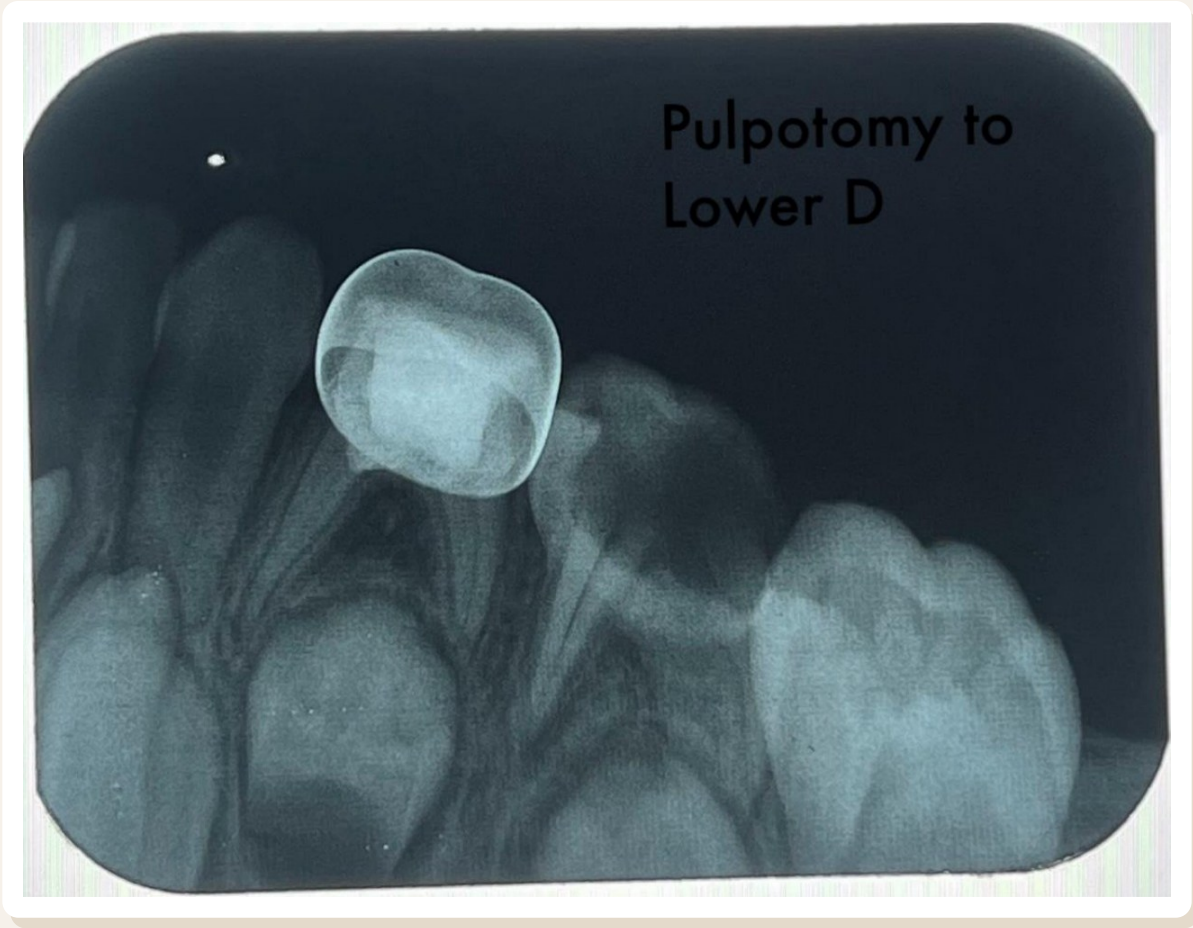

lower 5 extraction
DR. JOY BASEM
DENTIST
DENTAL CARE • ESTHETICS • ORAL HEALTH

07

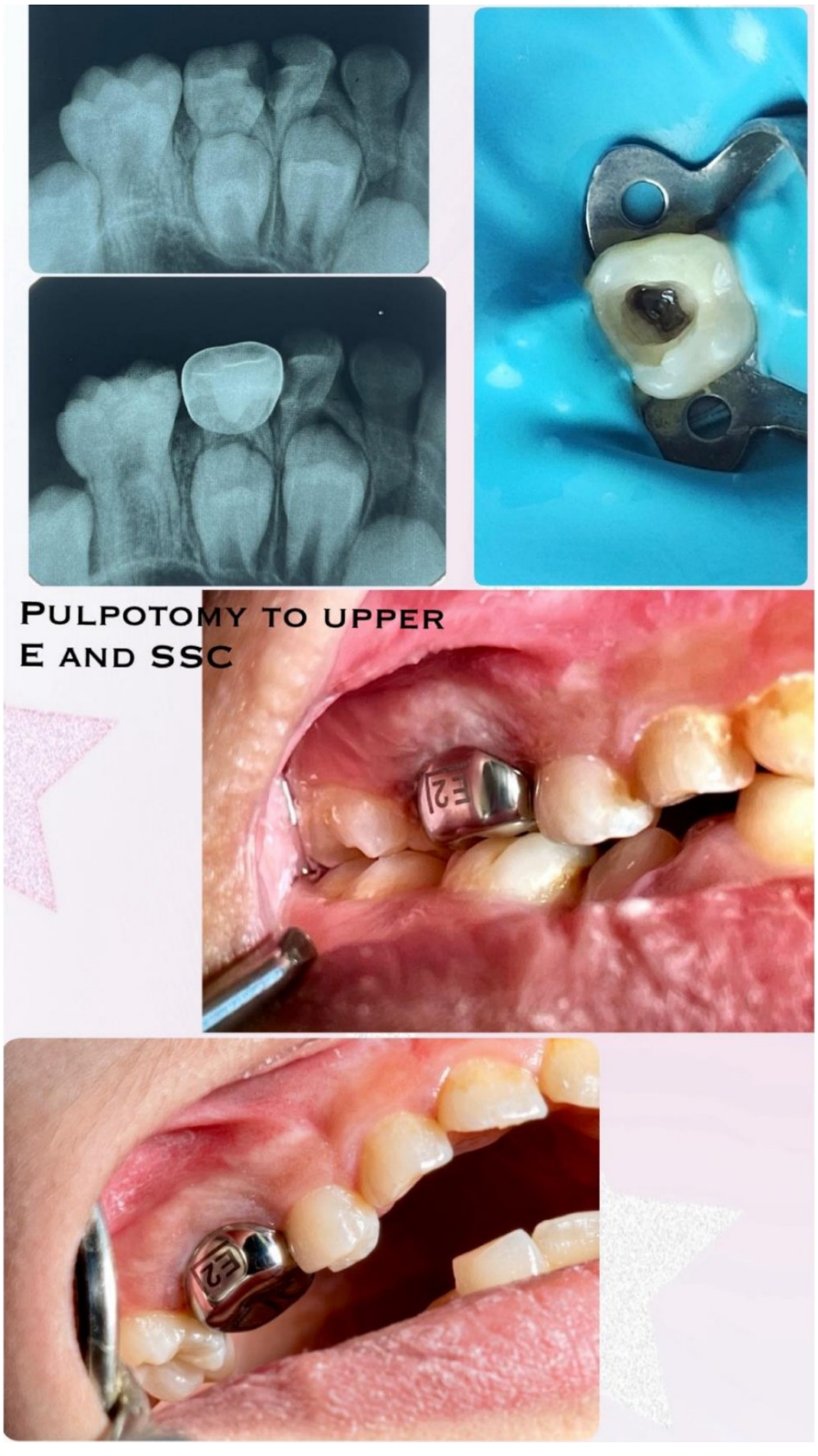
Pediatric Dentistry

4 CLINICAL CASES


Before


Pulpotomy to
Lower D


Class I composite restoration
to lower permenant 6


PULPOTOMY TO UPPER
E AND SSC

Thank You

LET'S GET IN TOUCH

PHONE / WHATSAPP

01274015831

EMAIL

joybasem22@gmail.com

INSTAGRAM

@dr.joybasem

Dr Joy Basem · BDS, Assiut University