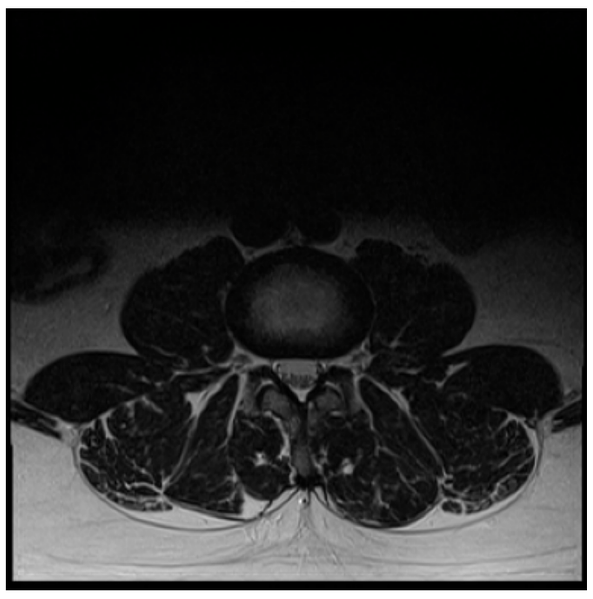
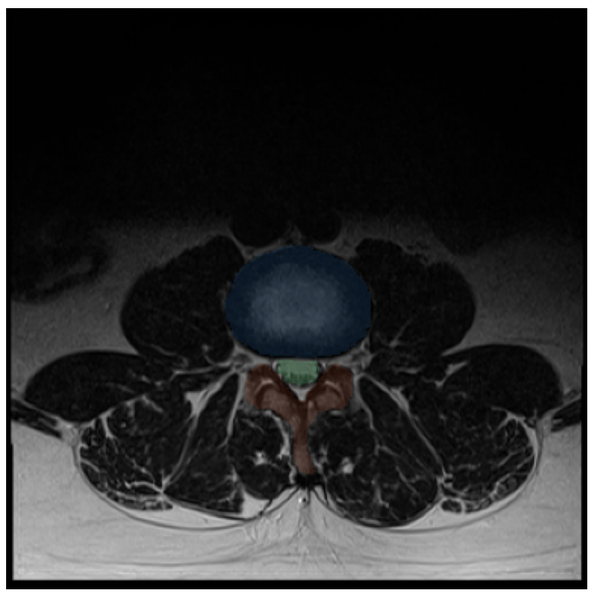
PromptRadSeg Qualitative Results

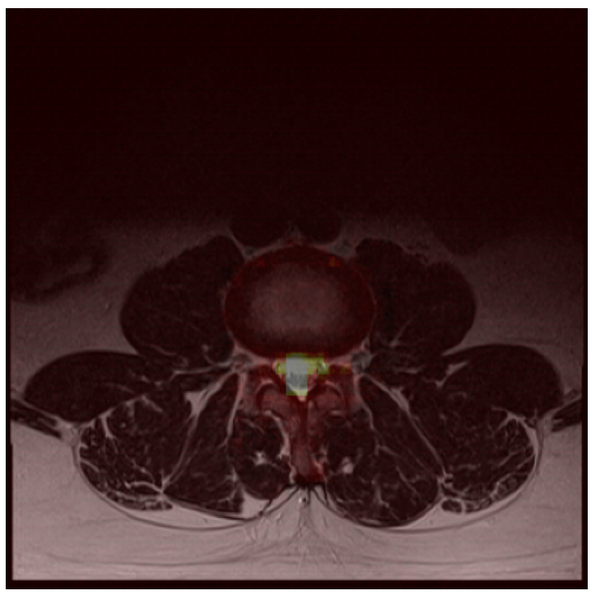
axial_T2_0062_D3.png
Prompt: 'spinal canal'



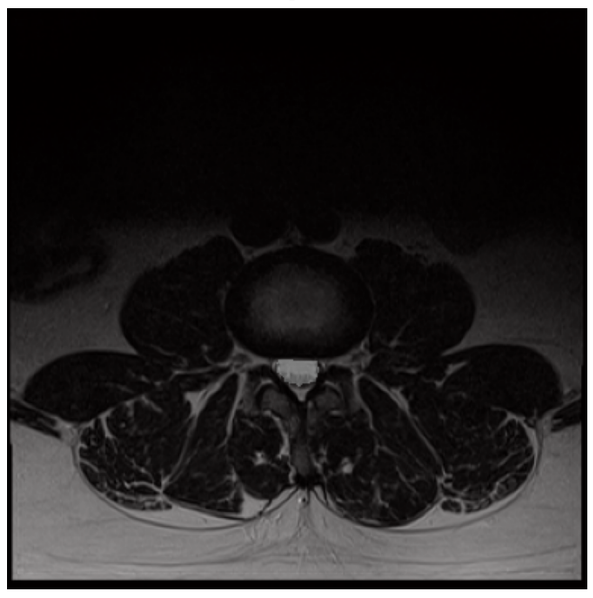
Ground Truth



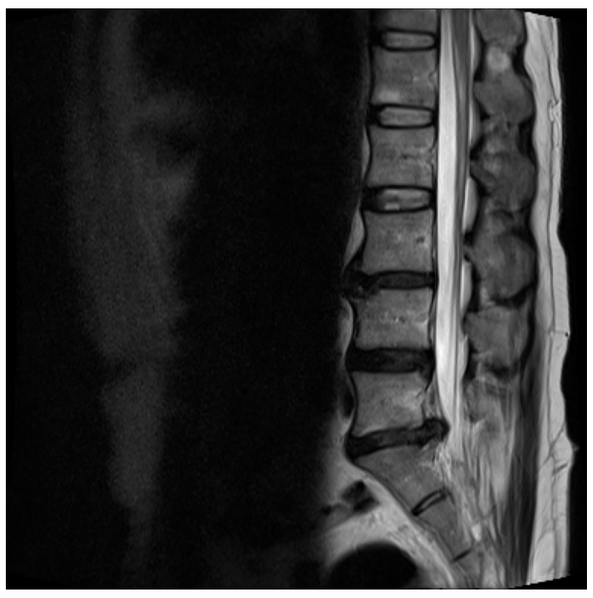
Predicted (Dice=0.654)



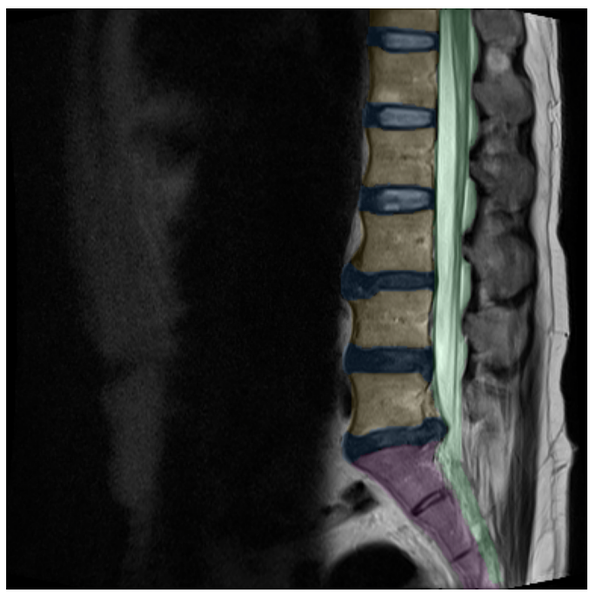
GT Prompted Mask



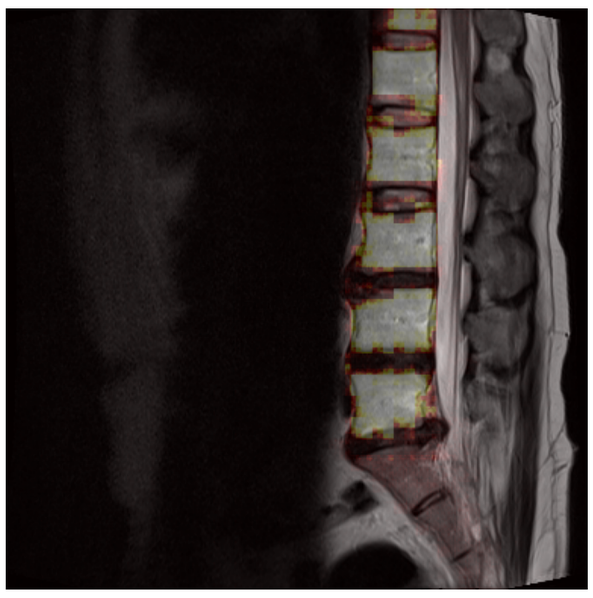
sag_T2_0021_S8.png
Prompt: 'vertebra'



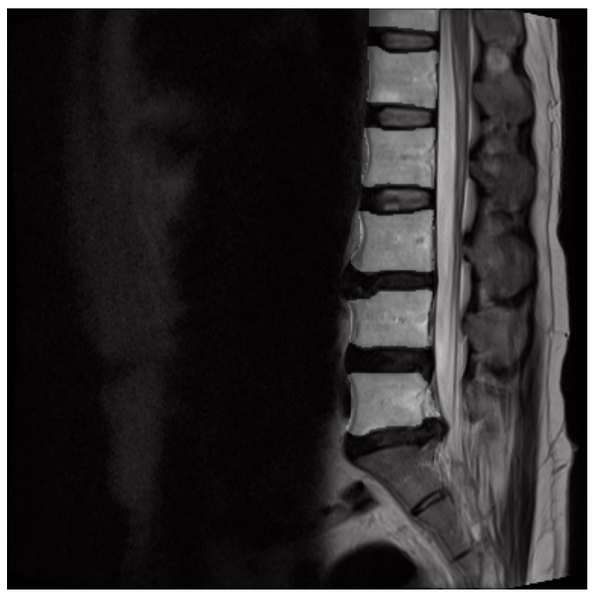
Ground Truth



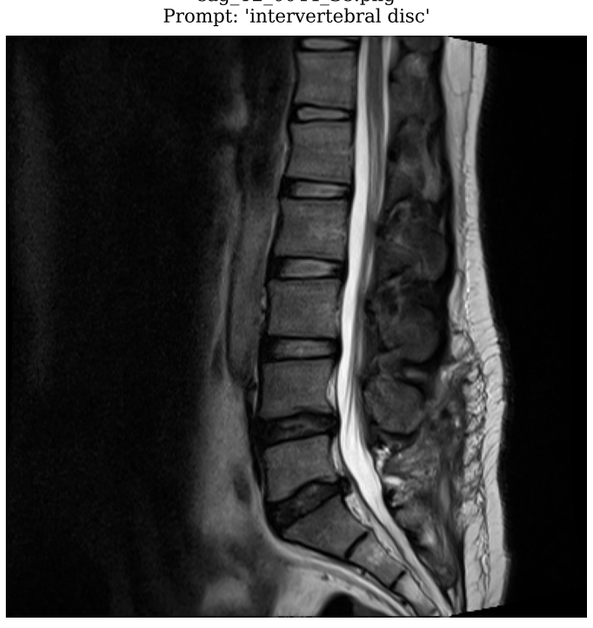
Predicted (Dice=0.869)



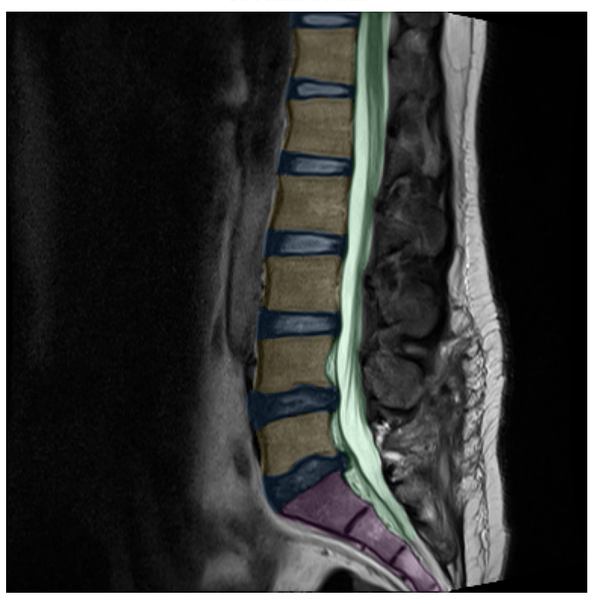
GT Prompted Mask



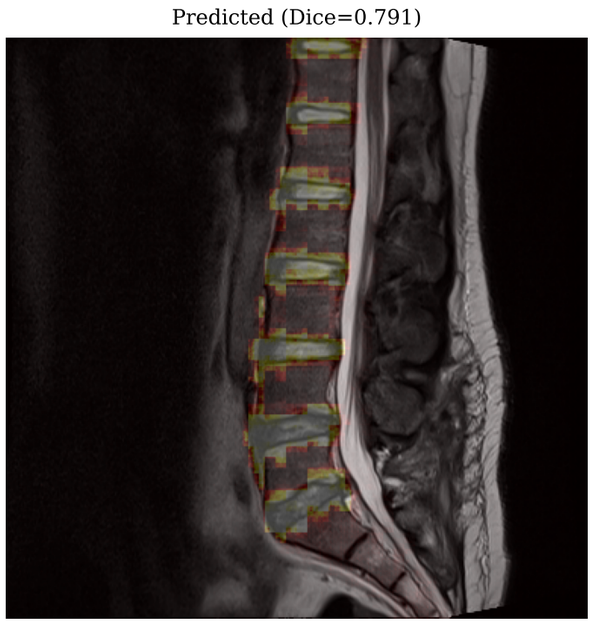
sag_T2_0044_S8.png
Prompt: 'intervertebral disc'



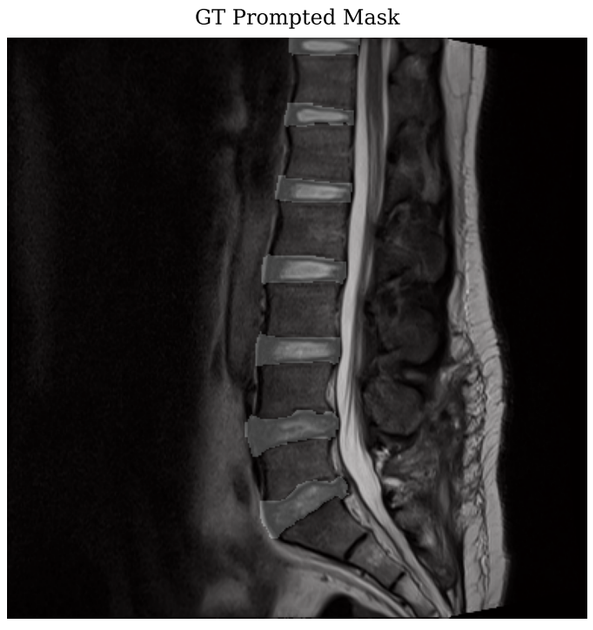
Ground Truth



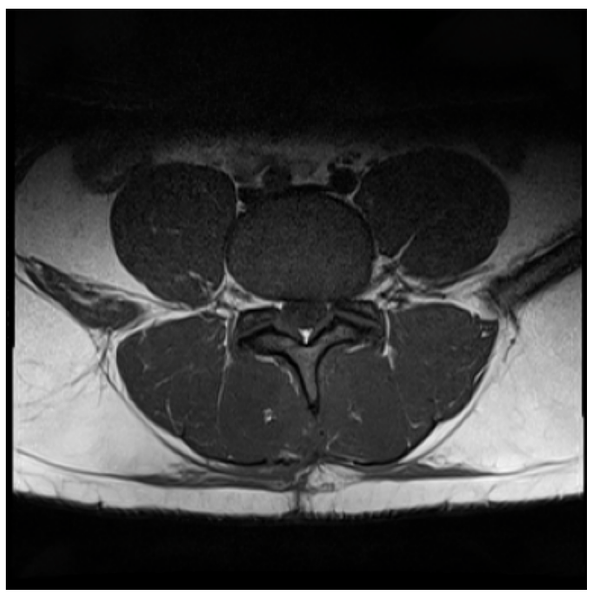
Predicted (Dice=0.791)



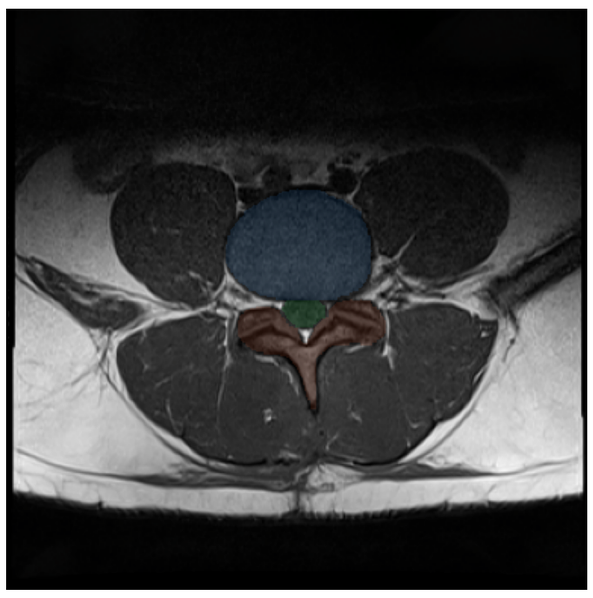
GT Prompted Mask



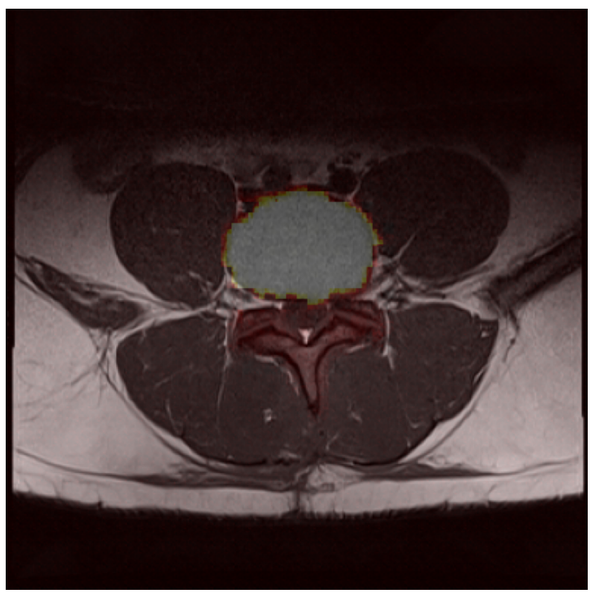
axial_T1_0044_D4.png
Prompt: 'disc'



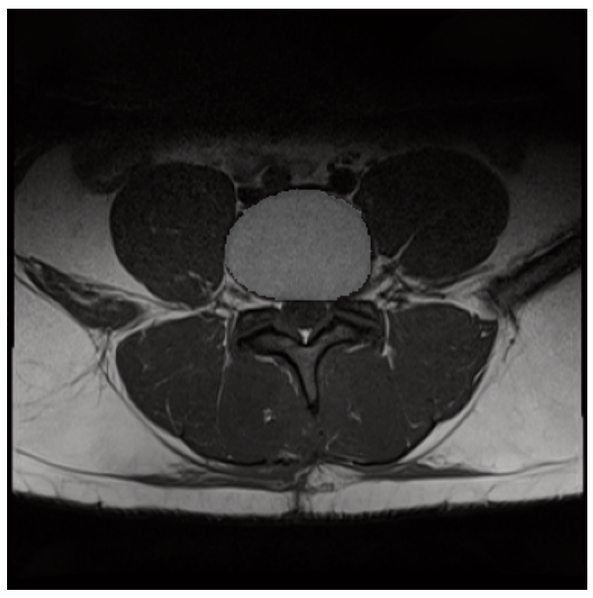
Ground Truth



Predicted (Dice=0.957)



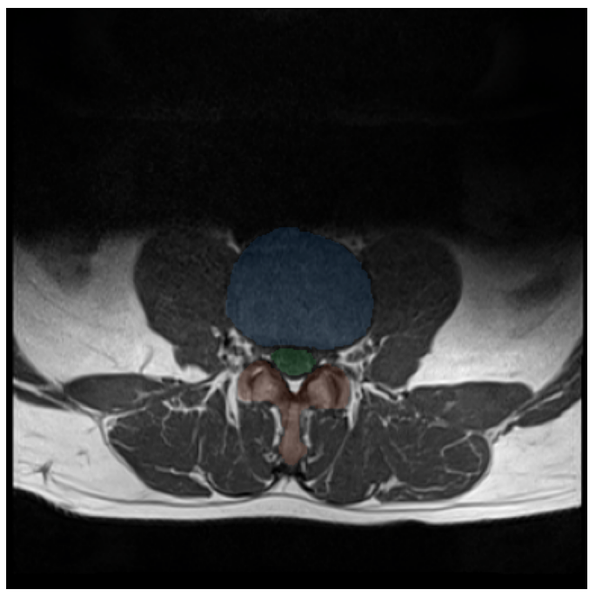
GT Prompted Mask



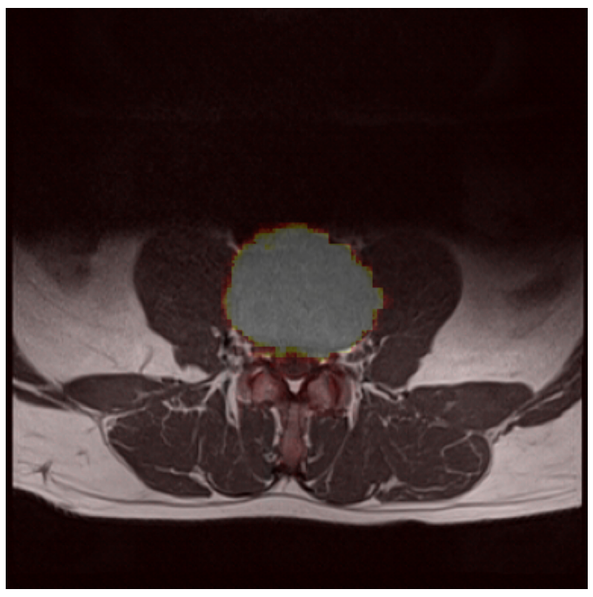
axial_T1_0021_D3.png
Prompt: 'disc'



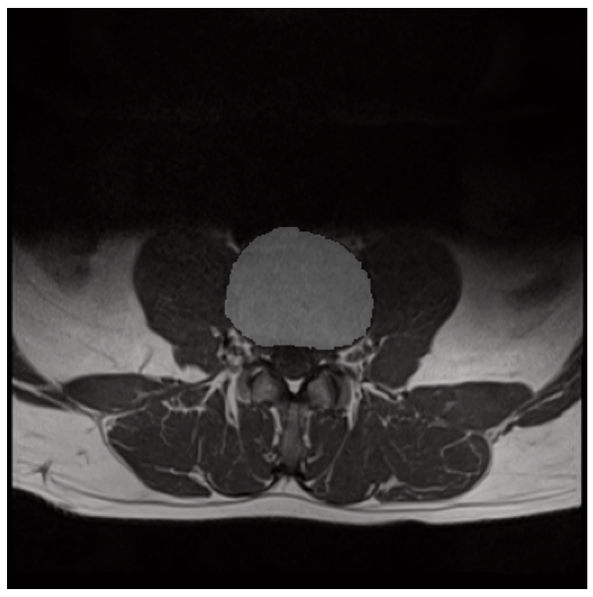
Ground Truth



Predicted (Dice=0.943)



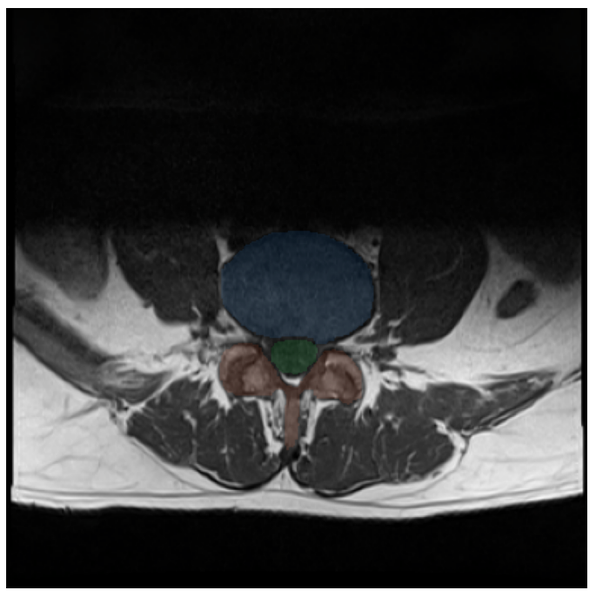
GT Prompted Mask



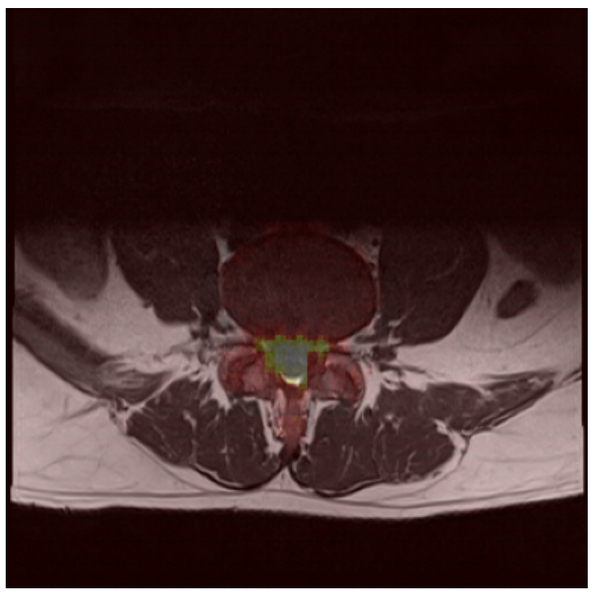
axial_T1_0021_D4.png
Prompt: 'canal'



Ground Truth



Predicted (Dice=0.664)



GT Prompted Mask

