## **Glomerular Tissue**

## **Glomerular Lesion**





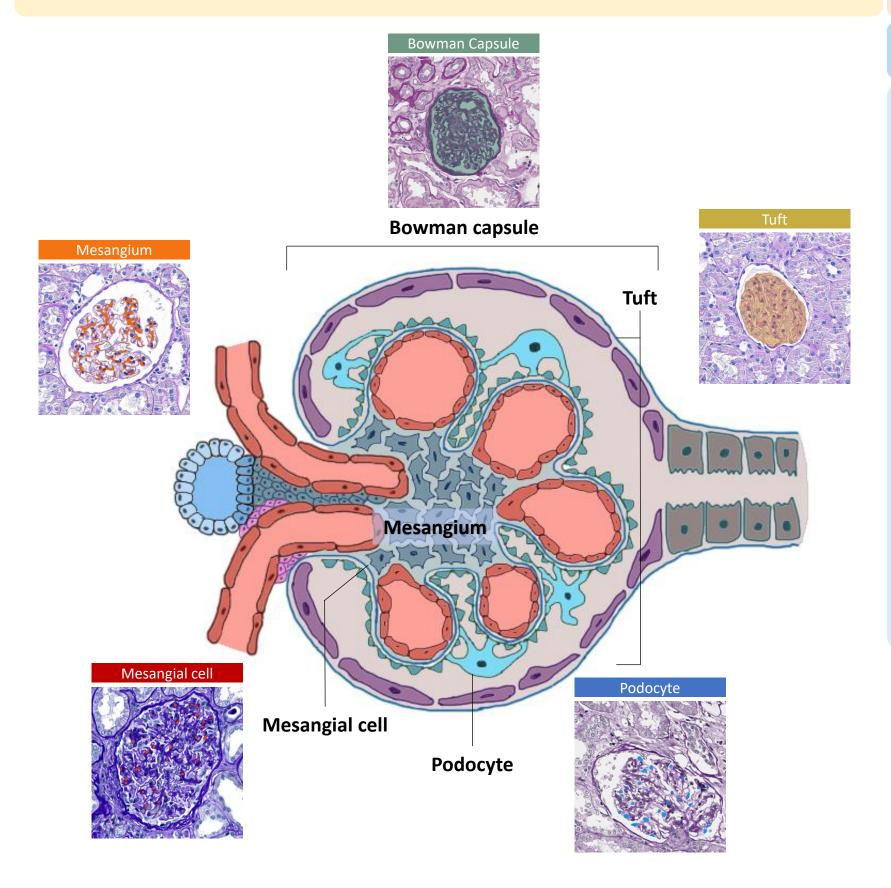

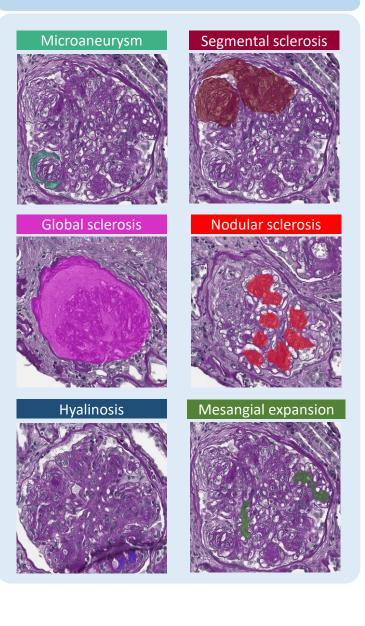

Human

## Rodent Microaneurysm Segmental sclerosis Nodular sclerosis Hyalinosis Adhesion