Conspicuity predicts detection
 $r = +0.360$, $p = 1.7e-10$



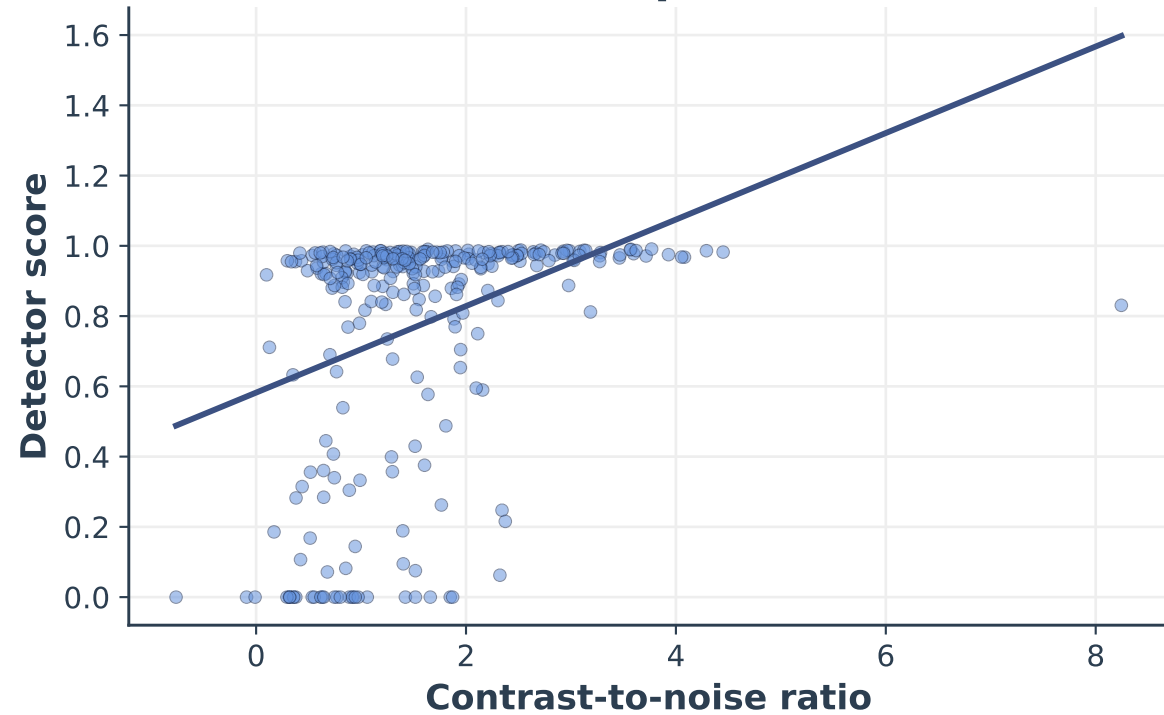

Anatomy does not
 $r = +0.018$, $p = 0.76$

