

 INNOVENTRIC Simplicity at Heart	Innoventric – CT Measurements Report	<i>Document no.</i> CLD-006
		Revision: 03

1. Report Details

Site Number:	204	Scan Date:	06-Nov-2024
Site Name:	TriStar Centennial Medical Center	Report Date:	10-Nov-2024
PI Name:	Samuel Horr, MD	Created By:	Chen Lereya
Comments:			

2. Patient Details

Patient Number:	204-05	Height:	175cm	NYHA:	III
Gender:	Male	Weight:	66Kg	EuroScore II:	NA
Age:	80	BMI:	21.6		
Comments:					



INNOVENTRIC

Simplicity at Heart

Innoventric – CT Measurements Report

Document no.
CLD-006

Revision: 03

3. Anatomical Measurements Results

3.1. IVC Diameter Measurements

3.1.1. At the RA-IVC junction – Measured in Axial Plane

Axial Plane



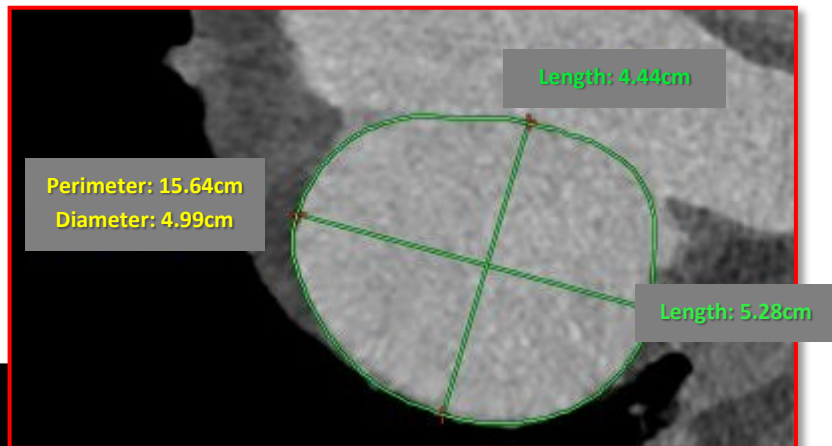

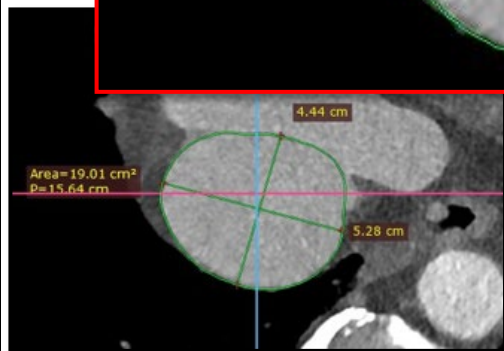

Sagittal Plane

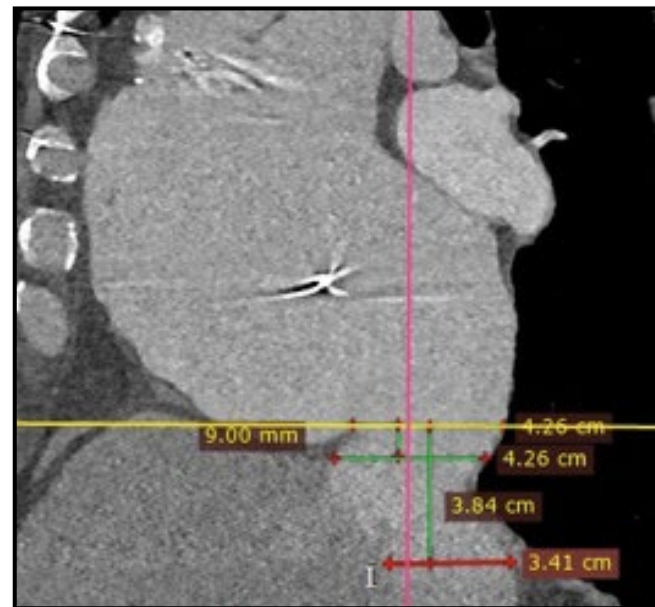

Coronal Plane

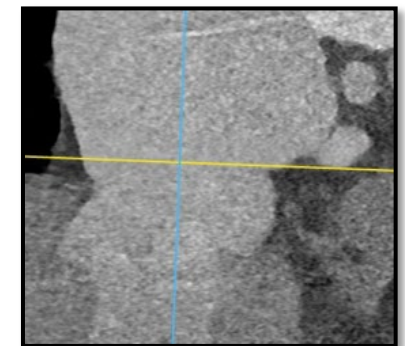

3.1.2. IVC Diameter 3.8cm Below the RA-IVC junction – Measured in Axial Plane

Axial Plane



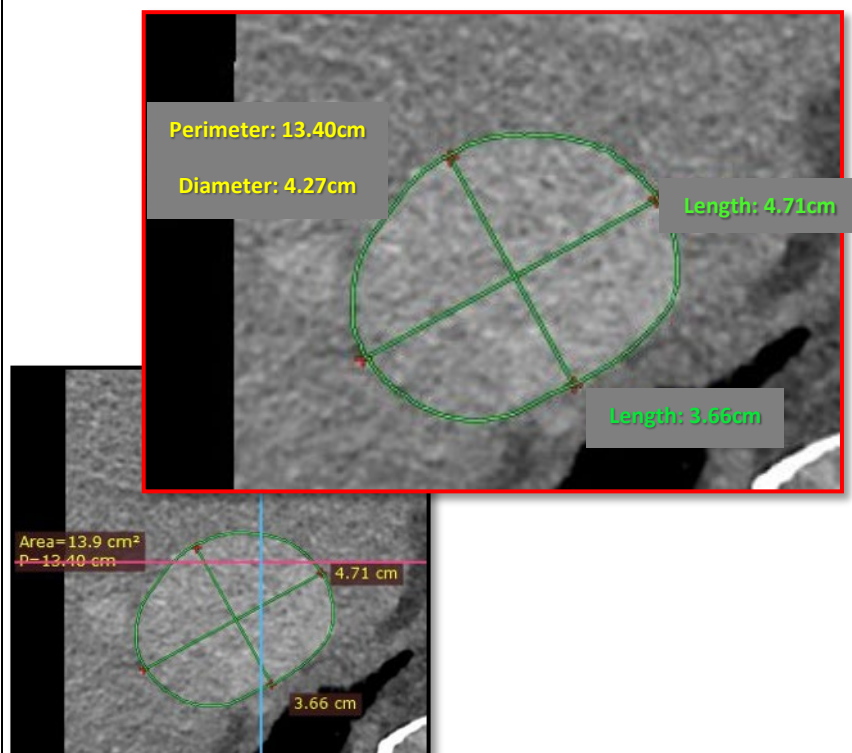

Sagittal Plane



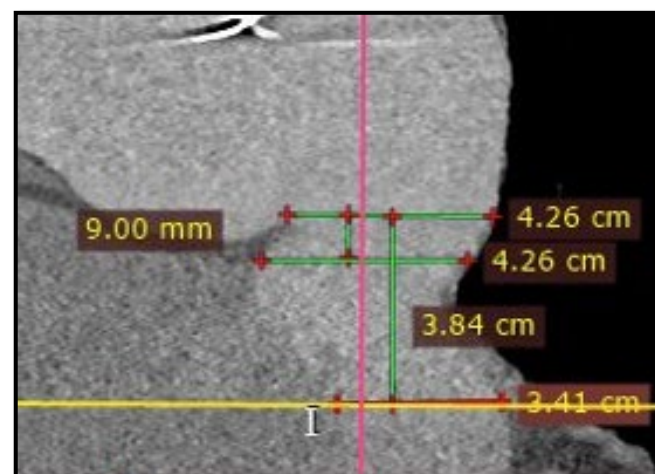

Coronal Plane





INNOVENTRIC

Simplicity at Heart

Innoventric – CT Measurements Report

Document no.
CLD-006

Revision: 03

3.2. SVC Diameter Measurements

3.2.1. At the RA-SVC junction – Measured in Axial Plane

Axial Plane



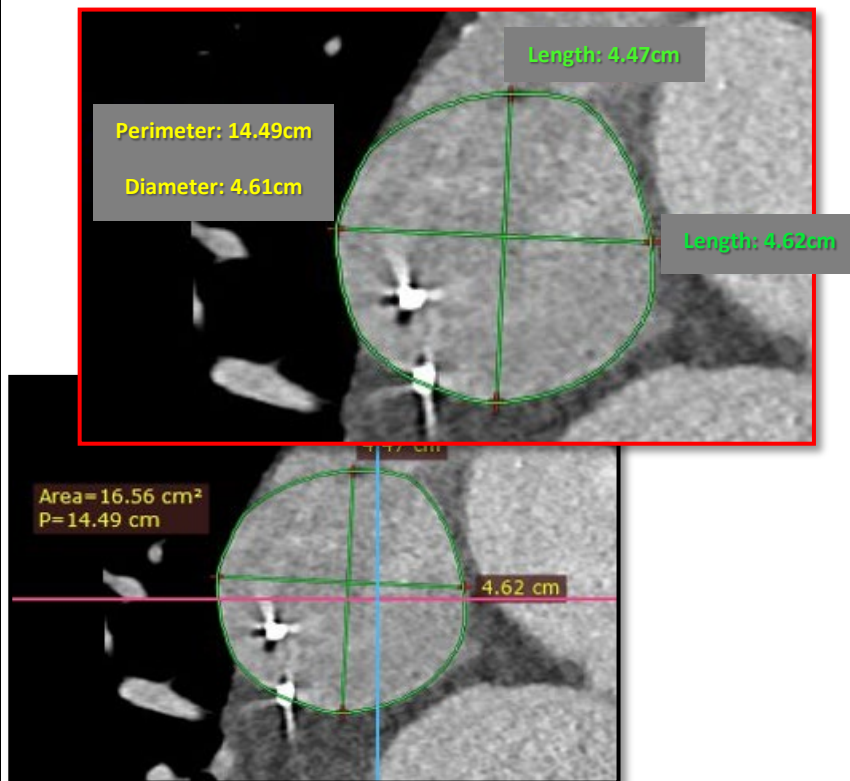

Sagittal Plane



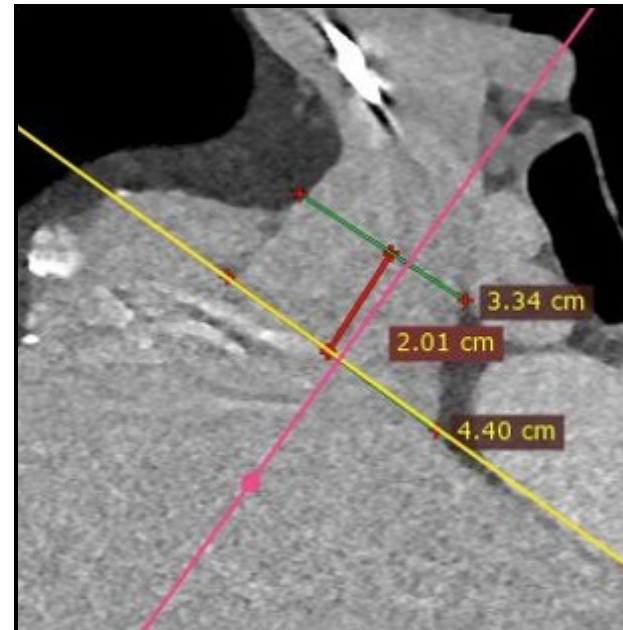

Coronal Plane





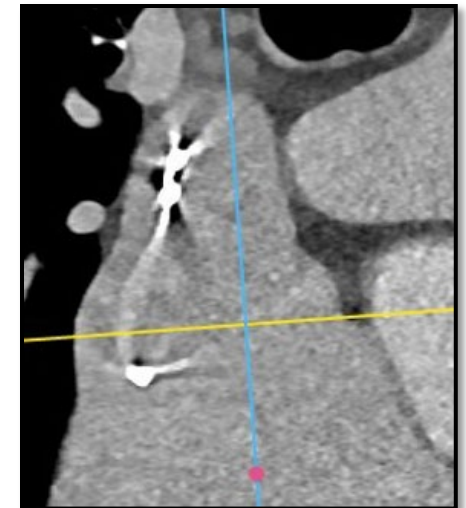

INNOVENTRIC

Simplicity at Heart

Innoventric – CT Measurements Report

Document no.
CLD-006

Revision: 03

3.2.2. SVC Diameter 2cm Above the RA-SVC junction – Measured in Axial Plane

Axial Plane



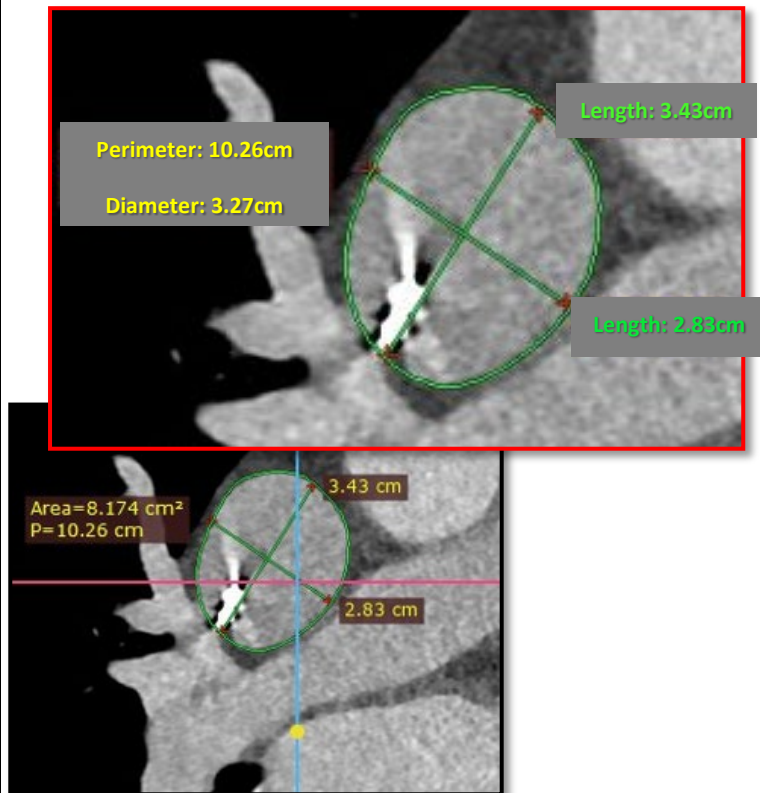

Sagittal Plane



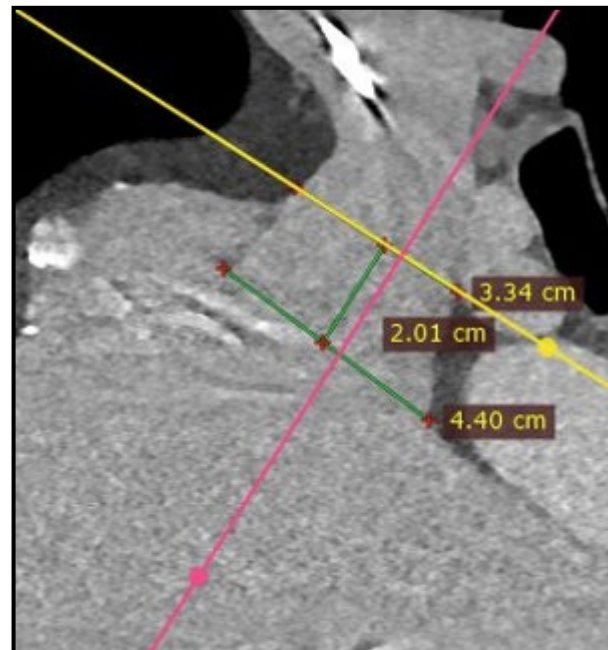

Coronal Plane





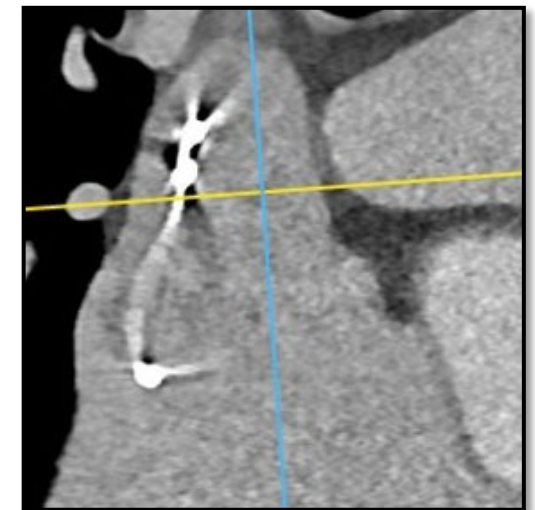

INNOVENTRIC

Simplicity at Heart

Innoventric – CT Measurements Report

Document no.
CLD-006

Revision: 03

3.2.3. SVC Diameter at the Azygos level – Measured in Axial Plane

Axial Plane



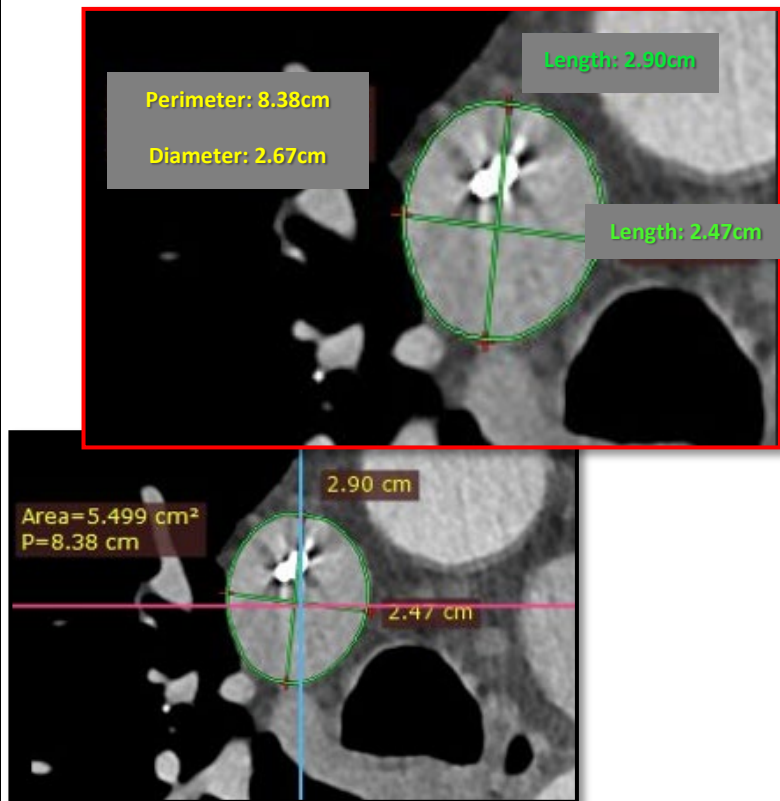

Sagittal Plane



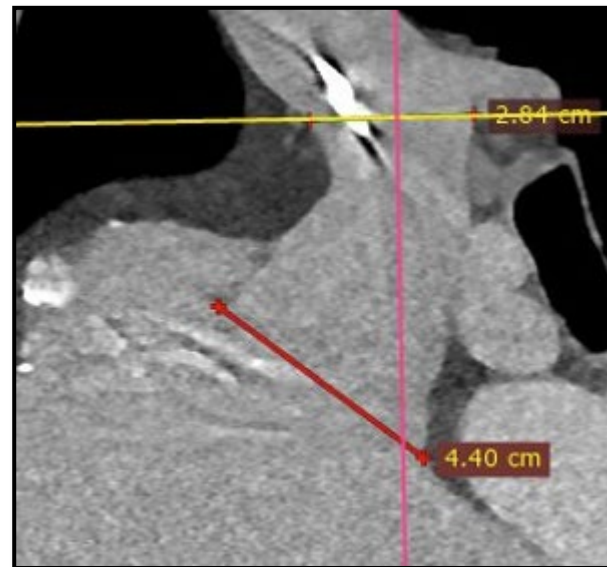

Coronal Plane



 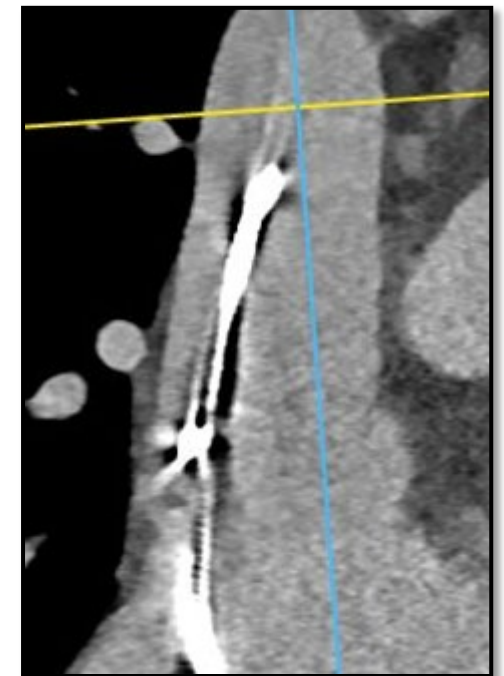  INNOVENTRIC Simplicity at Heart	Innoventric – CT Measurements Report	Document no. CLD-006
		Revision: 03

3.2.4. SVC Diameter at the Innominate level – Measured in Axial Plane

Axial Plane



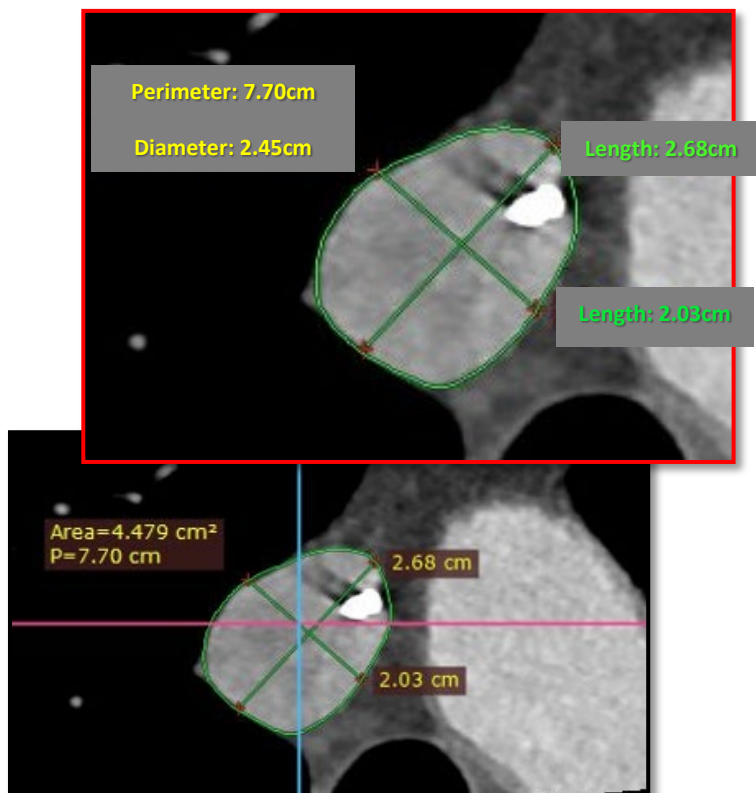

Sagittal Plane



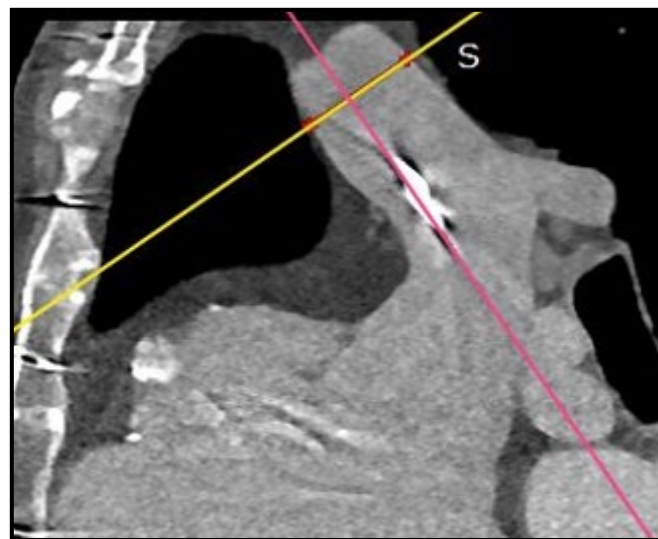

Coronal Plane



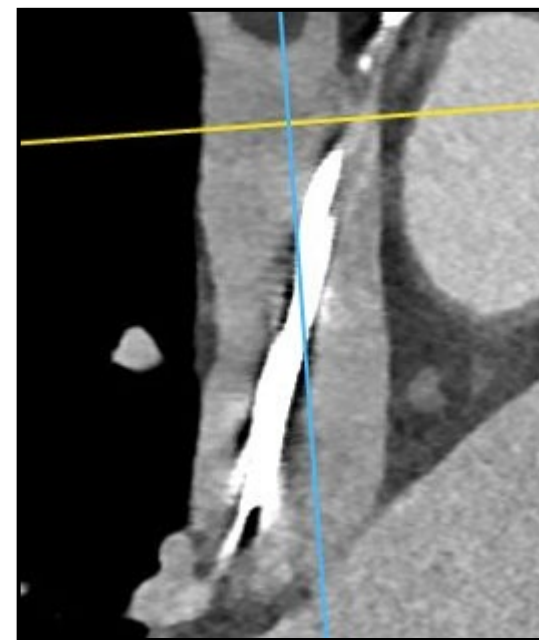

3.3. Hepatic Vein Distance From IVC-RA Junction Measurement

3.3.1. Hepatic Vein Distance - Measured in Sagittal Plane

Axial Plane



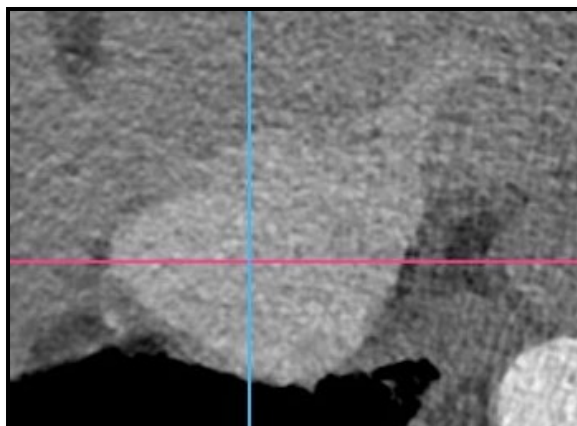

Sagittal Plane

Coronal Plane

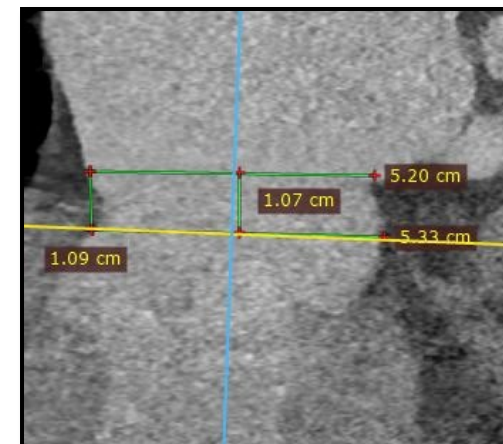

3.3.2. Hepatic Vein Distance - Measured in Coronal Plane

Axial Plane



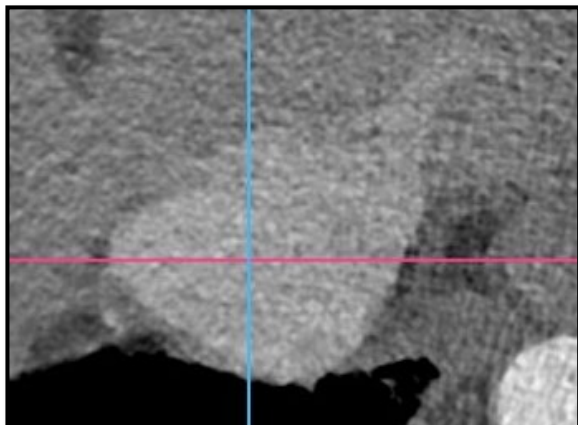

Sagittal Plane



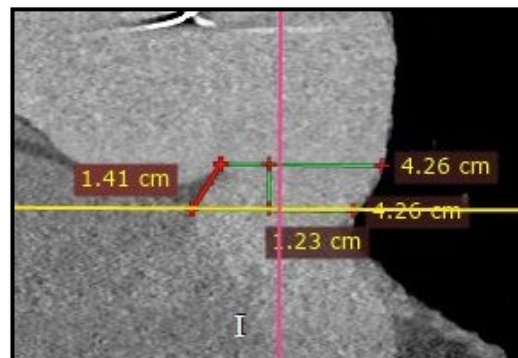

Coronal Plane



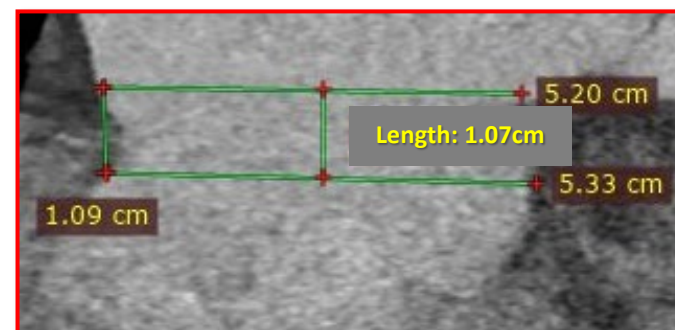

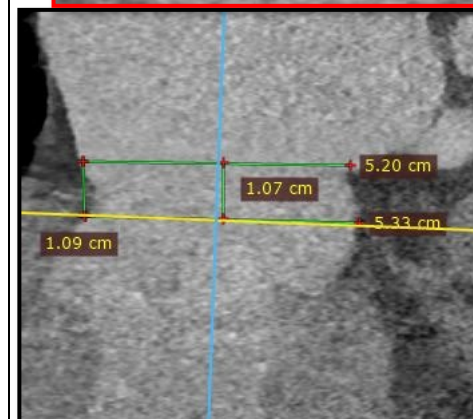

3.4. RA Span and Width Measurements

3.4.1. Measured in Sagittal Plane:

Axial Plane



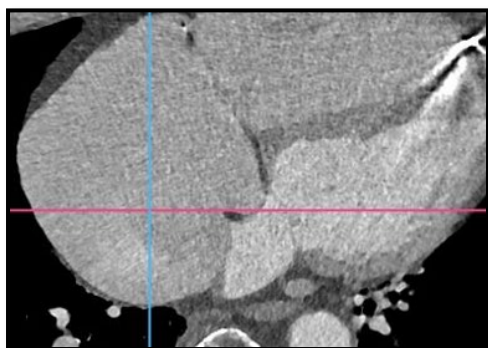

Sagittal Plane

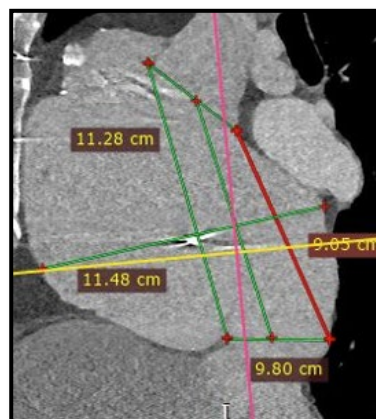

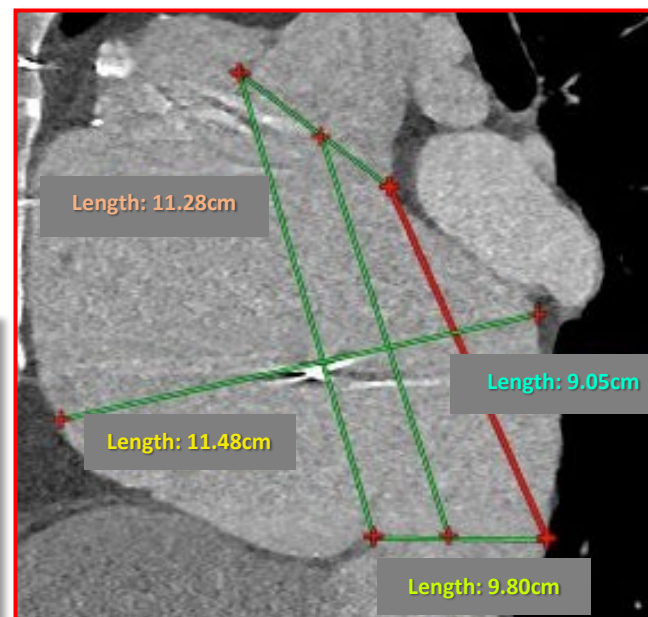

Coronal Plane

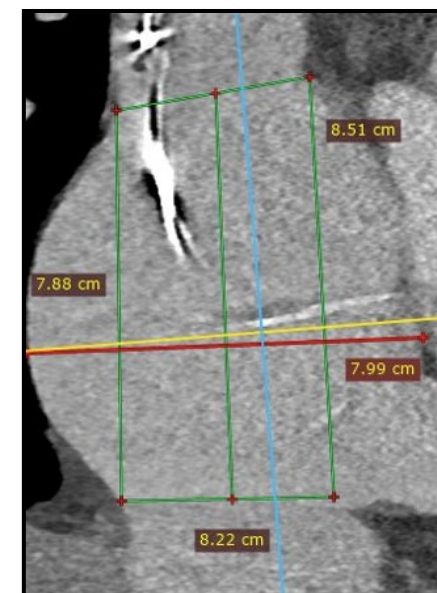

3.4.2. Measured in Coronal Plane:

Axial Plane



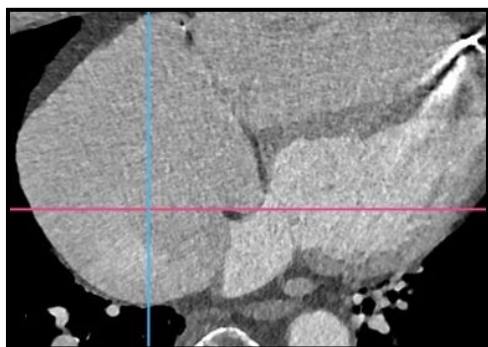

Sagittal Plane

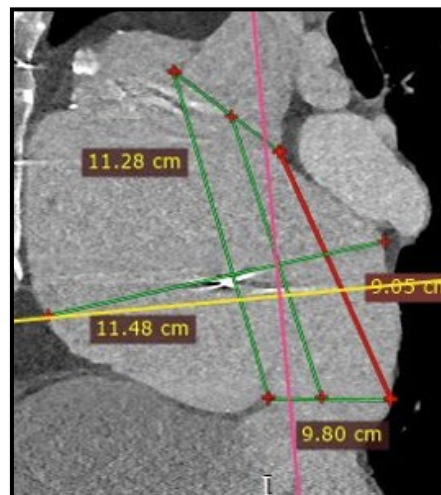

Coronal Plane

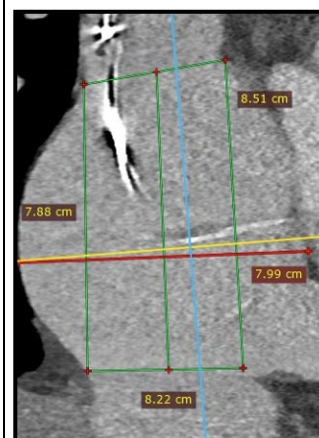

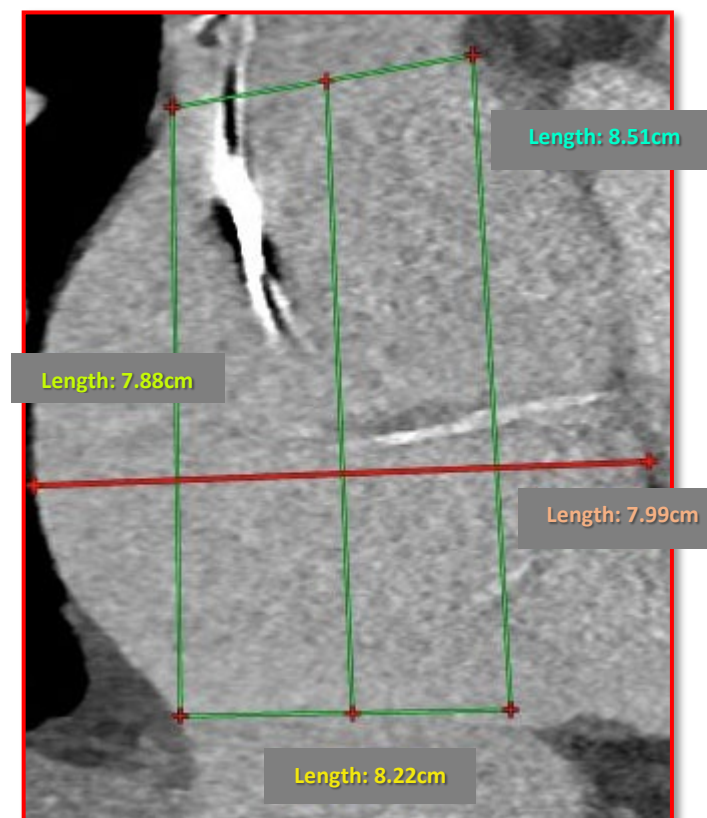

3.5. Distance of First Bifurcation from SVC-RA Inlet – Measured in Sagittal Plane

Axial Plane



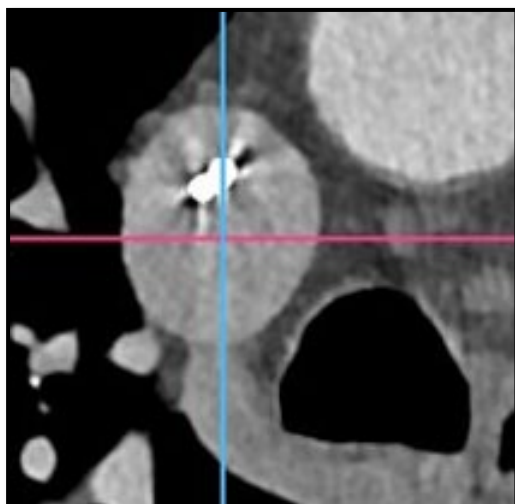

Sagittal Plane



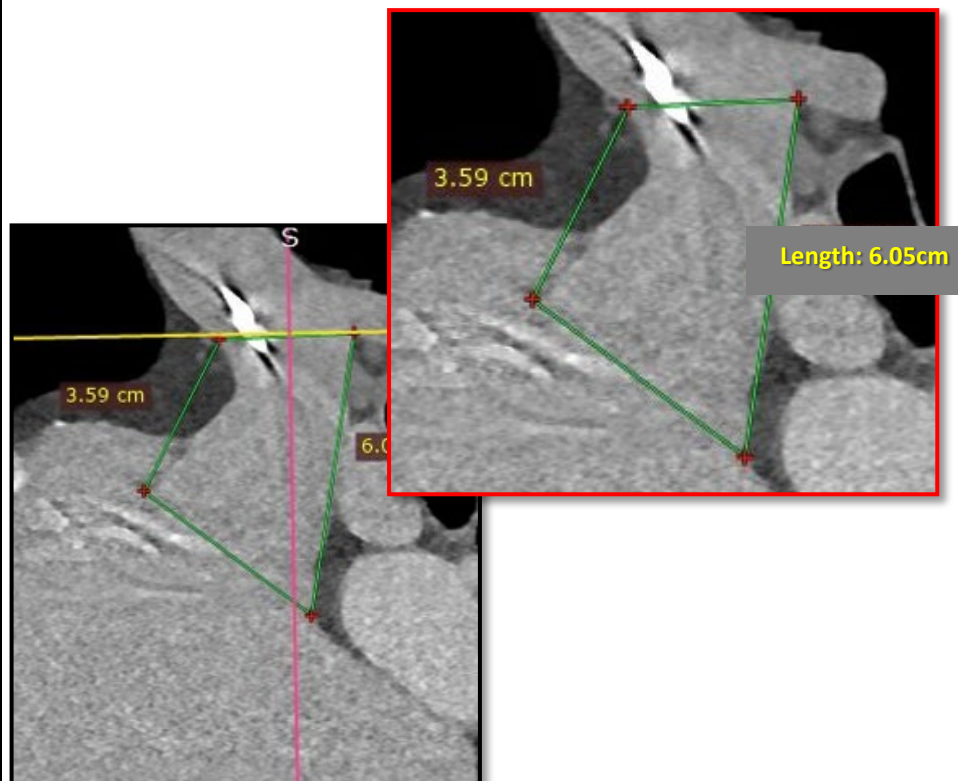

Coronal Plane



 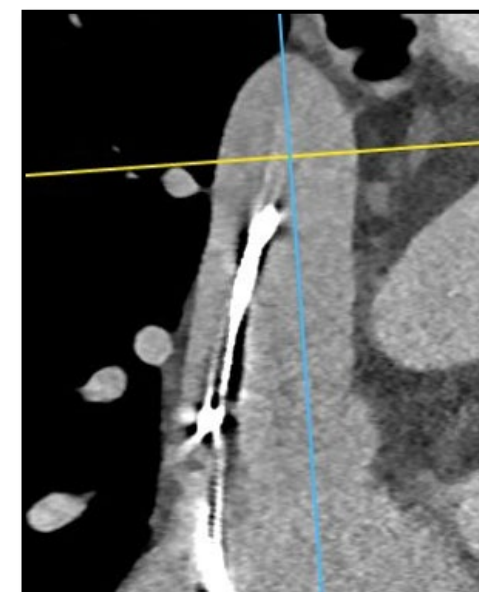  INNOVENTRIC Simplicity at Heart	Innoventric – CT Measurements Report	Document no. CLD-006
		Revision: 03

4. Measurements Results – Summary

Parameter	Result [mm]
Innominate distance to skirt position	163.0
Azygos distance to skirt position	141.0
Hepatic vein to RA distance	10.7
IVC diameter at IVC-RA junction	49.9
IVC diameter 3.8 cm below IVC-RA junction	42.7
SVC diameter at SVC-RA junction	46.1
SVC diameter 2cm above the SVC-RA junction	32.7
SVC diameter at the Azygos-SVC level	26.7
SVC diameter at the Innominate-SVC level	24.5
SVC diameter at a distance of 117mm from the skirt position	29.0
SVC diameter at a distance of 134mm from the skirt position	24.8
RA length (Sagittal)	112.8
RA width (Sagittal)	114.8
RA length (Coronal)	85.1
RA width (Coronal)	79.9
Azygos to RA distance	60.5



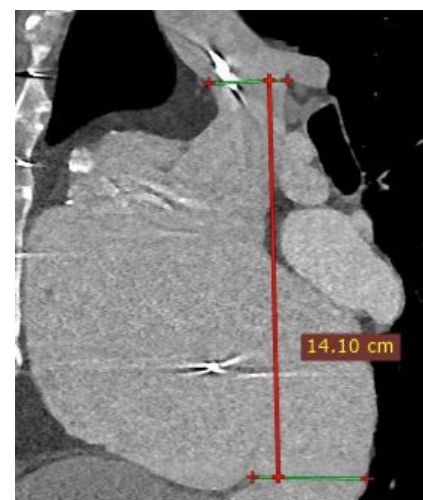

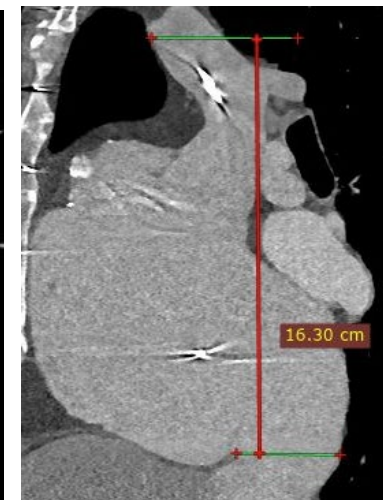

Prepared By:	Position	Company	Date	Signature
Chen Lereya	Head of Clinical Operations	Innoventric Ltd	10-Nov-2024	<i>Chen Lereya</i>