

PATIENT NAME	PATIENT ID	DATE OF SCAN	MODALITY
HASEEB	PID-000021	2026-01-19	MRI (T2-FLAIR)
AGE / GENDER	CONTACT	REFERRING PHYSICIAN	INSTITUTION
12 Years / Male	N/A	Self-Referral / Direct	NeuroScan Clinic

PRIMARY DIAGNOSIS

**NORMAL FINDING: NO TUMOR
DETECTED**

CONFIDENCE SCORE

38.9%

URGENCY LEVEL

LOW

Based on AI Multi-Model Analysis (EfficientNet + SVM)

DIAGNOSTIC IMAGING PROTOCOL

Visual analysis performed by autonomous segmentation engine.

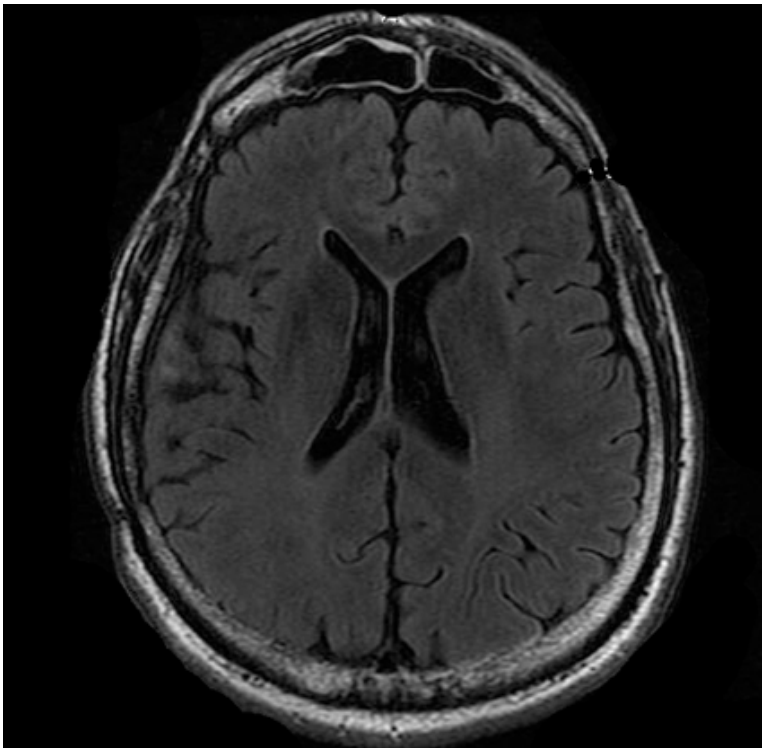

Fig 1. Original Scan (Native)

CLINICAL INSIGHTS & FINDINGS

AI Generated Observations

- Low confidence in diagnosis with only 38.9% certainty
- No tumor detected with 0.0% relative area affected
- Low urgency assessment, routine follow-up recommended

DISCLAIMER: This automated report is for investigational use only and has not been verified by a certified radiologist. The probability scores and localization boxes are algorithmic estimates. Clinical correlation is mandatory.