

|                 |            |                        |                  |
|-----------------|------------|------------------------|------------------|
| PATIENT NAME    | PATIENT ID | DATE OF SCAN           | MODALITY         |
| MOHAMMED RIYAN  | PID-000022 | 2026-01-19             | MRI (T2-FLAIR)   |
| AGE / GENDER    | CONTACT    | REFERRING PHYSICIAN    | INSTITUTION      |
| 21 Years / Male | 9398006250 | Self-Referral / Direct | NeuroScan Clinic |

## PRIMARY DIAGNOSIS

**CRITICAL FINDING: TUMOR  
DETECTED**

CONFIDENCE SCORE

**100.0%**

URGENCY LEVEL

**HIGH**

Based on AI Multi-Model Analysis (EfficientNet + SVM)

## DIAGNOSTIC IMAGING PROTOCOL

Visual analysis performed by autonomous segmentation engine.

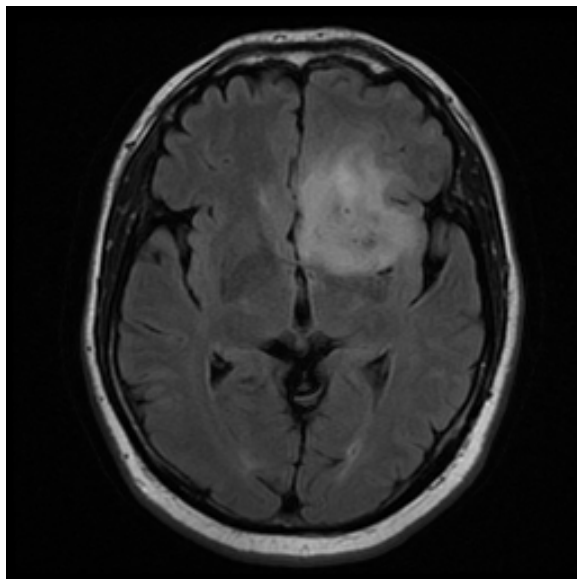

Fig 1. Original Scan (Native)

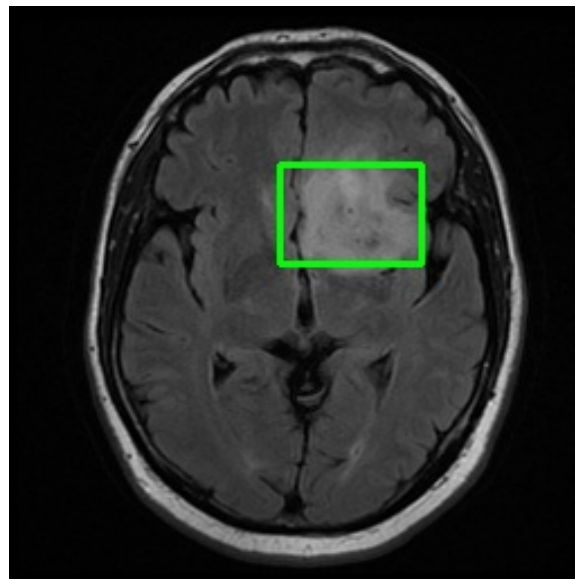

Fig 2. Tumor Localization (AI Detection)

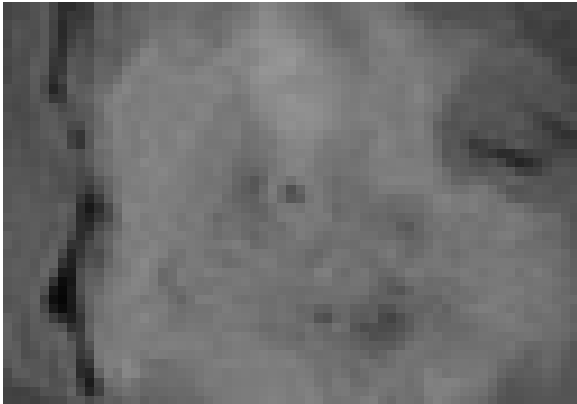

Fig 3. ROI Magnification (x2.0)

### TUMOR METRICS

|                   |                     |
|-------------------|---------------------|
| MORPHOLOGY        | Round/Ovoid         |
| DIMENSIONS        | 5.9 x 4.1 x 3.5 cm  |
| EST. LOCALIZATION | Left Frontal Lobe   |
| NECROSIS          | Absent              |
| VASCULARITY       | Normal/Hypovascular |

## CLINICAL INSIGHTS & FINDINGS

### AI Generated Observations

- Tumor detected with 84.3% confidence
- Relative tumor size is 1.3% of slice
- High urgency assessment warrants immediate neuro-oncology consultation

#### REPORTED SYMPTOMS

slight pain in left eye, headache, nausea, vomits, cough.

#### PHYSICIAN NOTES

proper examination required

DISCLAIMER: This automated report is for investigational use only and has not been verified by a certified radiologist. The probability scores and localization boxes are algorithmic estimates. Clinical correlation is mandatory.