

PATIENT NAME	PATIENT ID	DATE OF SCAN	MODALITY
HASEEB	PID-000026	2026-01-21	MRI (T2-FLAIR)
AGE / GENDER	CONTACT	REFERRING PHYSICIAN	INSTITUTION
55 Years / Male	N/A	Self-Referral / Direct	NeuroScan Clinic

PRIMARY DIAGNOSIS

**CRITICAL FINDING: TUMOR
DETECTED**

CONFIDENCE SCORE

85.7%

URGENCY LEVEL

HIGH

Based on AI Multi-Model Analysis (EfficientNet + SVM)

DIAGNOSTIC IMAGING PROTOCOL

Visual analysis performed by autonomous segmentation engine.

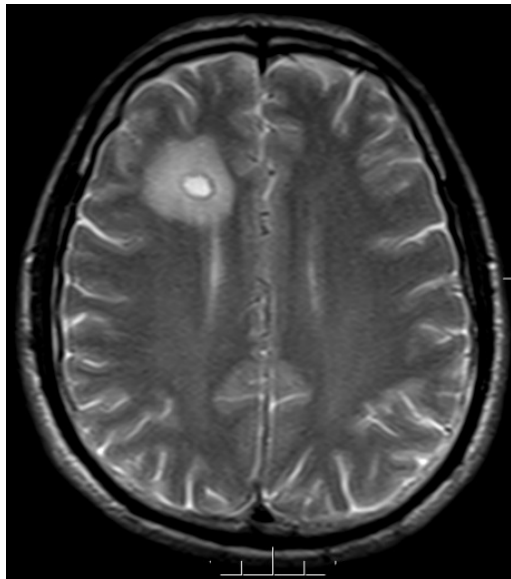

Fig 1. Original Scan (Native)

IMAGE UNAVAILABLE



TUMOR METRICS

MORPHOLOGY	Round/Ovoid
DIMENSIONS	N/A
EST. LOCALIZATION	Unknown Region
NECROSIS	Absent
VASCULARITY	Normal/Hypovascular

CLINICAL INSIGHTS & FINDINGS

AI Generated Observations

- High confidence detection of tumor with 85.7% certainty
- Small but significant tumor size occupying 1.7% of slice area
- Urgent referral to specialist recommended due to high urgency assessment

DISCLAIMER: This automated report is for investigational use only and has not been verified by a certified radiologist. The probability scores and localization boxes are algorithmic estimates. Clinical correlation is mandatory.