

PATIENT NAME	PATIENT ID	DATE OF SCAN	MODALITY
FURQAN	PID-000028	2026-01-23	MRI (T2-FLAIR)
AGE / GENDER	CONTACT	REFERRING PHYSICIAN	INSTITUTION
55 Years / Male	N/A	Self-Referral / Direct	NeuroScan Clinic

PRIMARY DIAGNOSIS

**CRITICAL FINDING: TUMOR
DETECTED**

CONFIDENCE SCORE

98.4%

URGENCY LEVEL

HIGH

Based on AI Multi-Model Analysis (EfficientNet + SVM)

DIAGNOSTIC IMAGING PROTOCOL

Visual analysis performed by autonomous segmentation engine.

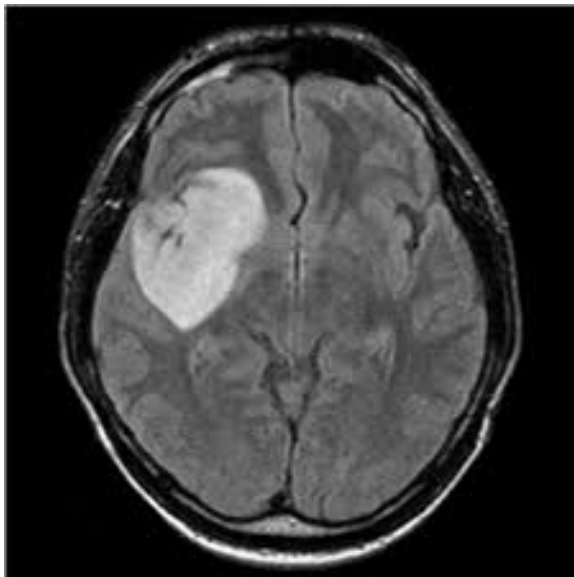

Fig 1. Original Scan (Native)

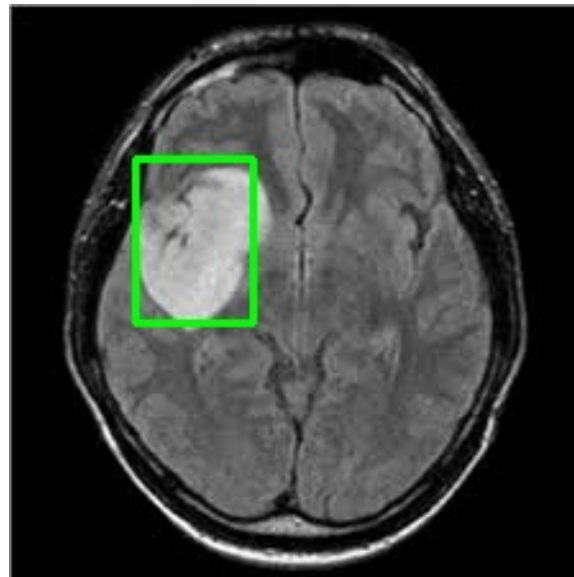

Fig 2. Tumor Localization (AI Detection)

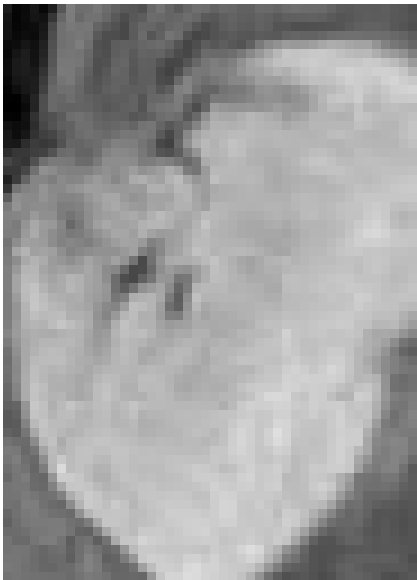

Fig 3. ROI Magnification (x2.0)

TUMOR METRICS

MORPHOLOGY	Irregular/Spiculated
DIMENSIONS	4.9 x 6.8 x 4.1 cm
EST. LOCALIZATION	Right Temporal/Parietal
NECROSIS	Absent
VASCULARITY	Hypervascular

MR SPECTROSCOPY (METABOLIC PROFILE)



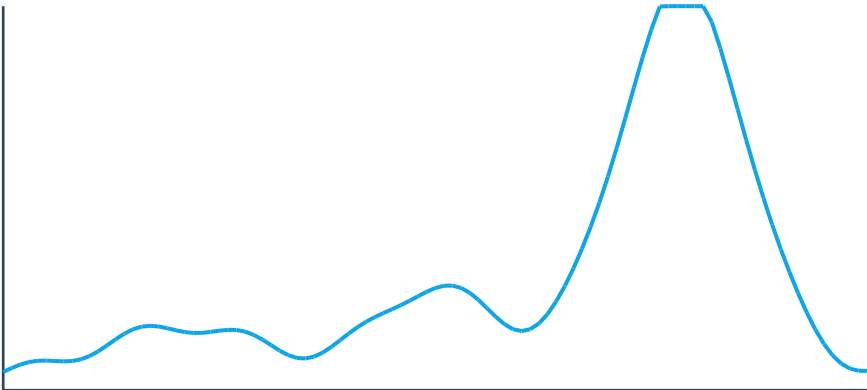

METABOLITE	LEVEL (a.u.)	RATIOS	VALUE
Choline (Cho)	4.78	Cho / NAA	3.37
NAA	1.42	Cho / Cr	2.50
Lactate	0.56	Interpretation	Indicative of High-Grade Glioma

Metabolite Details (Chemical Composition)		
Compound	Formula	Clinical Significance
Choline (Cho)	C5H14NO+	Cell Membrane Turnover (Proliferation Marker)
N-Acetylaspartate (NAA)	C6H9NO5	Neuronal Integrity / Viability Marker
Creatine (Cr)	C4H9N3O2	Energy Metabolism / Reference Standard
Lactate (Lac)	C3H6O3	Anaerobic Glycolysis (Hypoxia/Ischemia)
Lipid (Lip)	C57H110O6	Tissue Breakdown / Necrosis

FUNCTIONAL MRI (fMRI) & NETWORK ANALYSIS



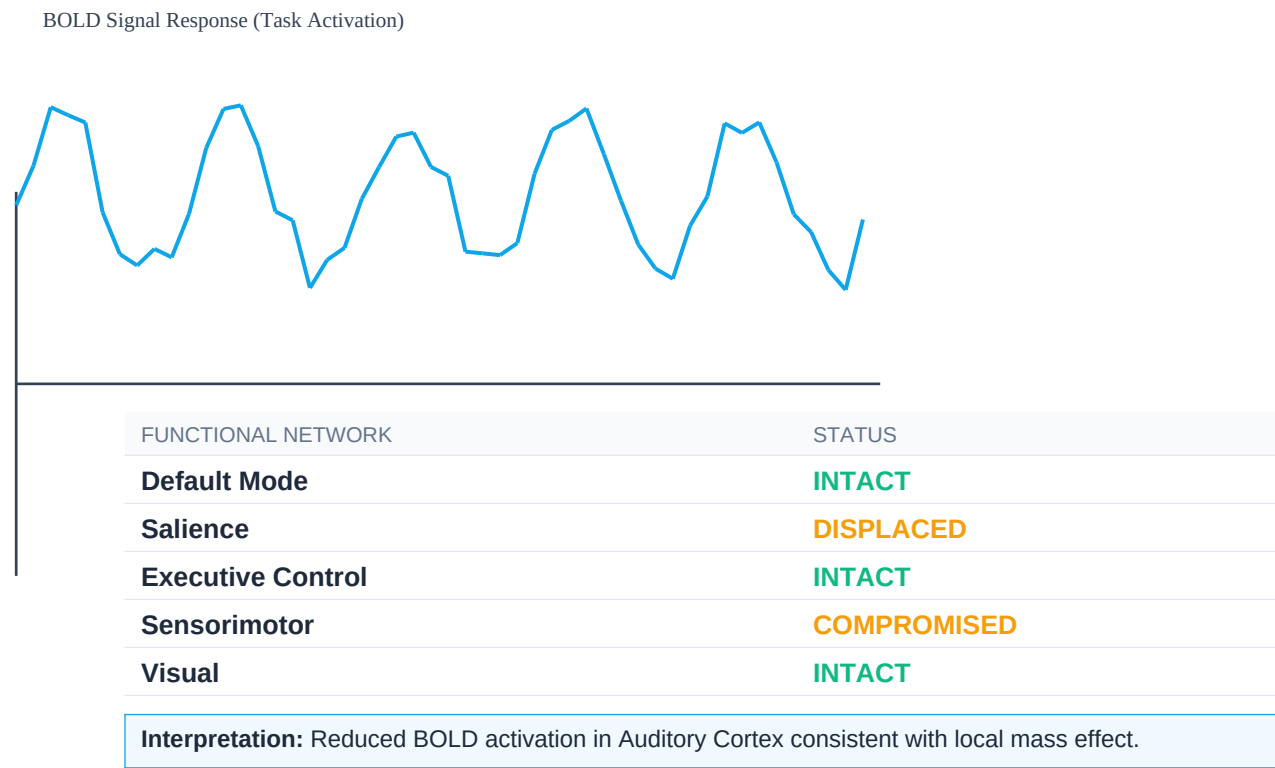

CLINICAL INSIGHTS & FINDINGS

AI Generated Observations

- High confidence tumor detected in Right Cerebellum/Brainstem with 98.4% confidence

- Irregular/Spiculated mass measuring 7.6 x 1.1 x 3.0 cm with central necrosis present
- Elevated Cho/NAA ratio of 3.06 indicates high-grade glioma

DISCLAIMER: This automated report is for investigational use only and has not been verified by a certified radiologist. The probability scores and localization boxes are algorithmic estimates. Clinical correlation is mandatory.