Original Image (Non-IDC)
Patient Id: 10292



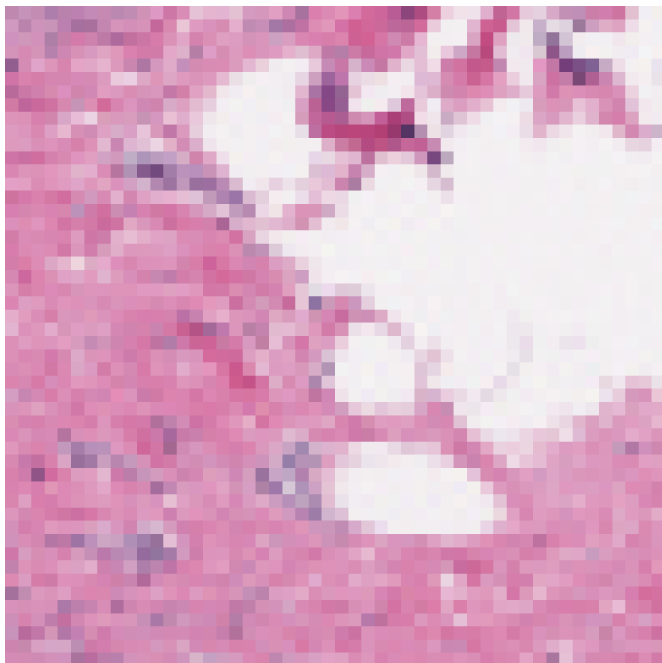

Grad-CAM (Non-IDC)
Model Confidence: 81.8%



Patch Image (IDC)
Patient Id: 14191



Grad-CAM (IDC)
Model Confidence: 71.1%

