Original Image (Non-IDC)  
Patient Id: 10292



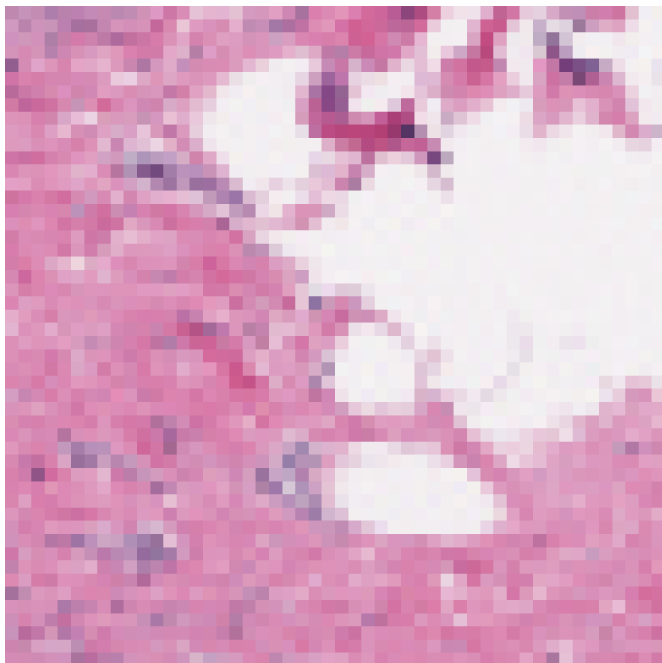

Guided Grad-CAM (Non-IDC)  
Model Confidence: 81.8%



Patch Image (IDC)  
Patient Id: 14191



Guided Grad-CAM (IDC)  
Model Confidence: 71.1%

