Original Image (Non-IDC)  
Patient Id: 10292



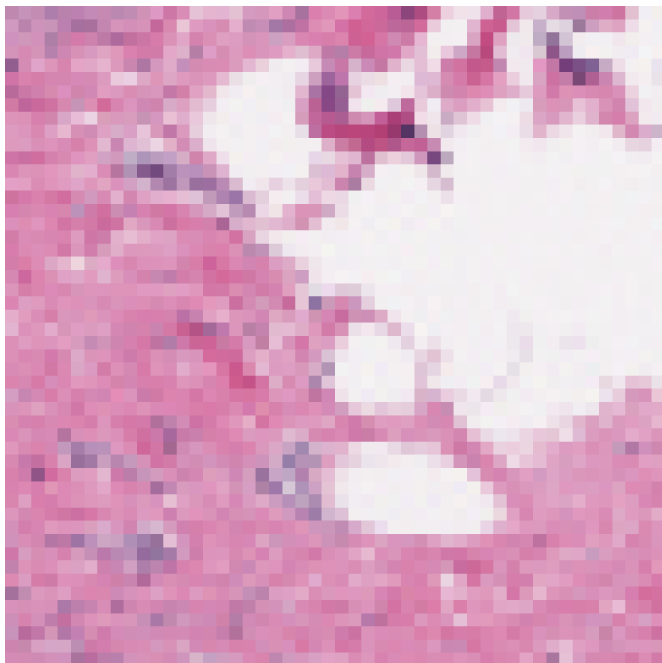

Grad-CAM (Non-IDC)  
Model Confidence: 81.8%



Patch Image (IDC)  
Patient Id: 12868



Grad-CAM (IDC)  
Model Confidence: 80.5%

