Original Image (Non-IDC)
Patient Id: 10292



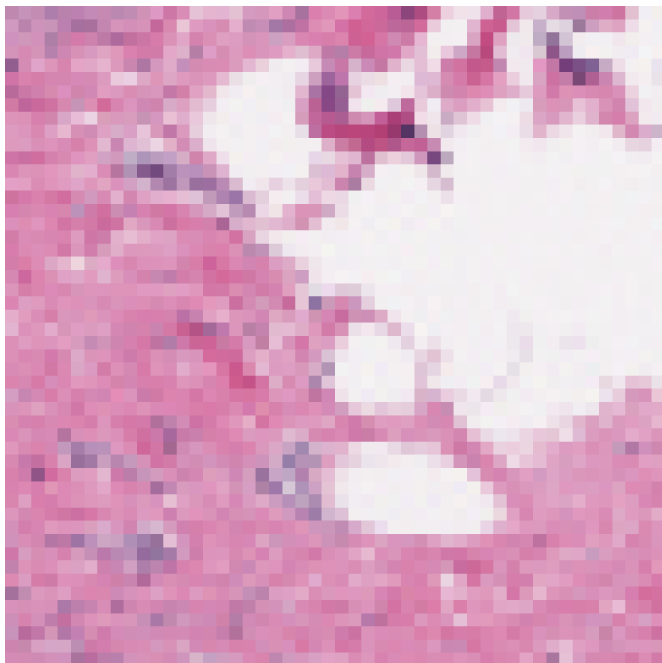

Guided Grad-CAM (Non-IDC)
Model Confidence: 81.8%



Patch Image (IDC)
Patient Id: 12868



Guided Grad-CAM (IDC)
Model Confidence: 80.5%

