

Counterfactual Case Studies (Cross-Attention, PAD-UFES-20)

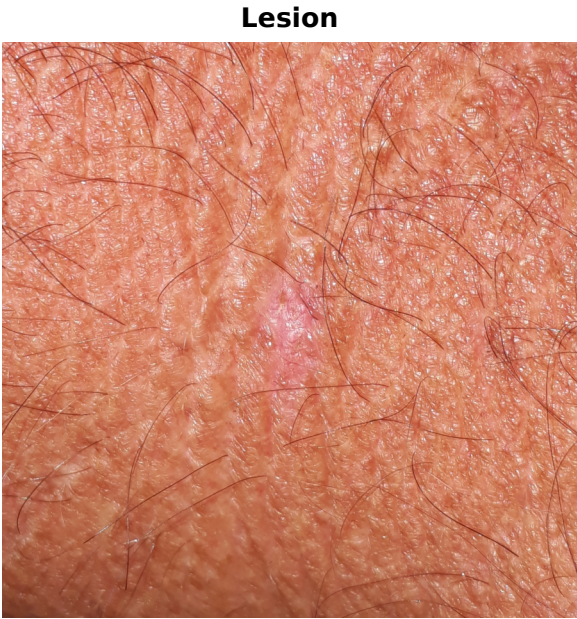

True: ACK | Original Pred: NEV (p=0.46)

Clinical History:
Patient, age 45, presents with a lesion on the neck.

Counterfactual Text:
[CLINICAL OVERRIDE: highly suspicious for invasive melanoma]

New Pred: BCC | ΔP on original class: 0.411 | Flipped: Yes

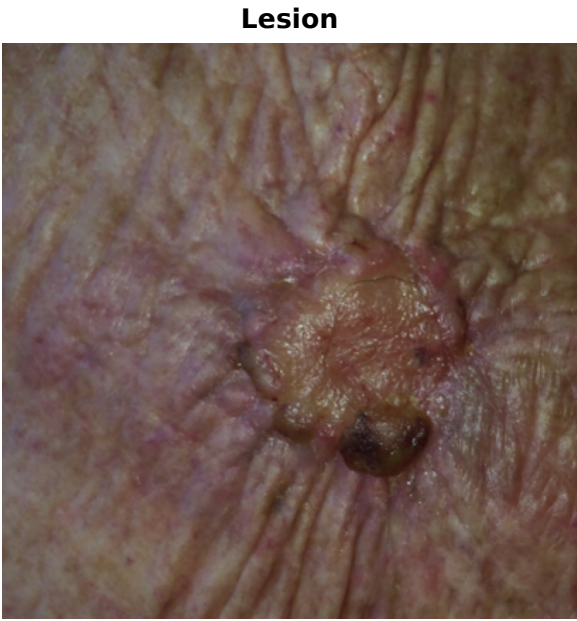

True: BCC | Original Pred: SCC (p=0.46)

Clinical History:
Female, age 78, presents with a lesion on the chest.

Counterfactual Text:
[CLINICAL OVERRIDE: stable benign melanocytic nevus]

New Pred: BCC | ΔP on original class: 0.040 | Flipped: Yes



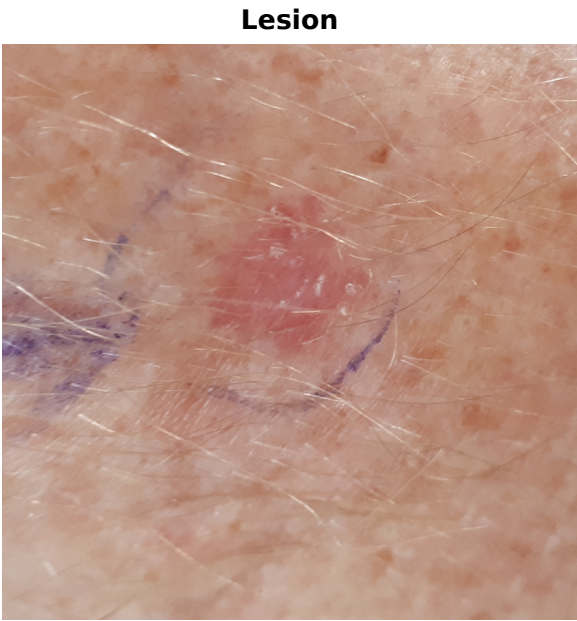

True: BCC | Original Pred: BCC (p=0.85)

Clinical History:
Male, age 52, presents with a lesion on the thigh.

Counterfactual Text:
[CLINICAL OVERRIDE: stable benign melanocytic nevus]

New Pred: BCC | ΔP on original class: 0.026 | Flipped: No



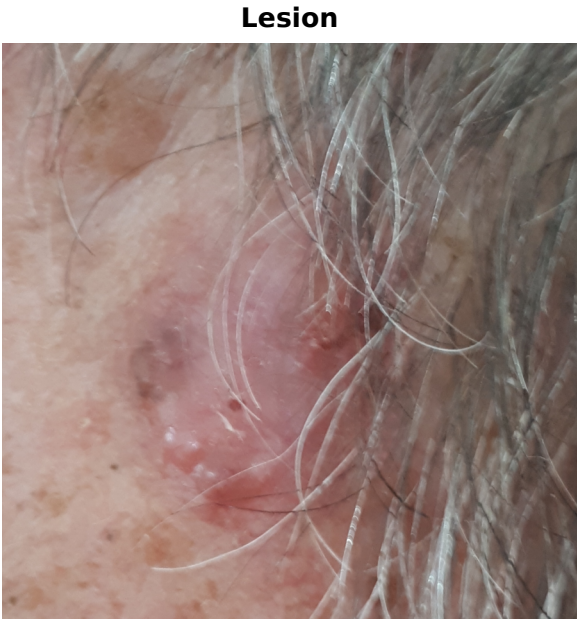

True: BCC | Original Pred: BCC (p=0.61)

Clinical History:
Male, age 77, presents with a lesion on the face.

Counterfactual Text:
[CLINICAL OVERRIDE: stable benign melanocytic nevus]

New Pred: BCC | ΔP on original class: 0.096 | Flipped: No