GASTRIC CANCER AI - DIGITAL PATHOLOGY REPORT

Automated Histopathological Classification & Grad-CAM Explainability

2026-10-28 16:48

Patient Name: cfgj

Case / Patient ID: 053

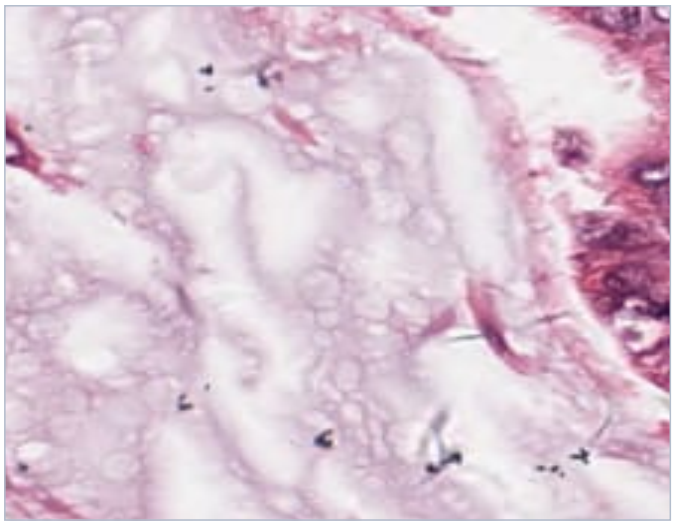
Age / Gender: N/A / Unspecified

Specimen: Gastric Tissue Biopsy (H&E Stain)

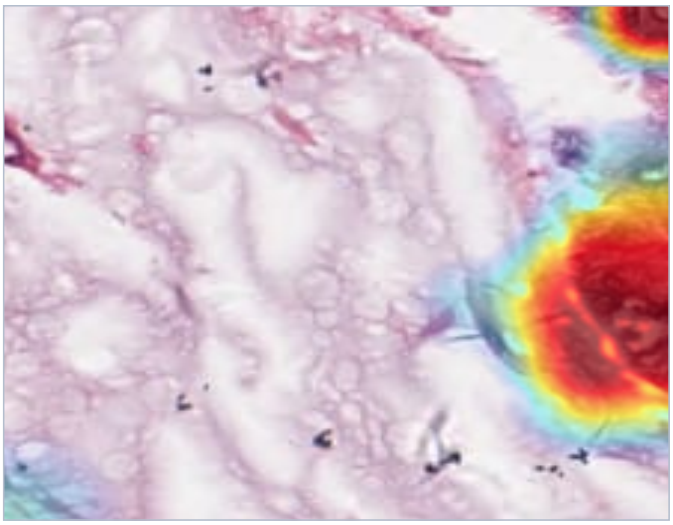
AI PREDICTED CLASS: Mucinous Carcinoma / Colloid Pools (MUC)

Confidence Score: 92.74% | Analysis Status: Passed Quality & OOD Checks

Original Histopathology Specimen



Grad-CAM++ Explainability Map



Microscopic Description & Histopathological Features

Characteristic Features: Extensive extracellular pools of basophilic or pale mucin containing floating atypical glandular cords, clusters, or signet ring cells.

Clinical Significance: Corresponds to mucinous adenocarcinoma (>50% extracellular mucin component); indicates potential risk of peritoneal dissemination.

Comprehensive Class Probability Distribution

ADI	DEB	LYM	MUC	MUS	NOR	STR	TUM
1.0%	0.8%	0.0%	**92.7%**	1.9%	2.3%	0.7%	0.5%

Important Diagnostic Disclaimer & Notice:

This report was automatically synthesized by the Gastric Cancer AI Digital Pathology Engine using transfer learning and Grad-CAM explainability algorithms. It is strictly intended as a computerized decision-support and academic research tool. Final pathological diagnosis, staging, and therapeutic interventions require formal microscopic verification and clinical integration by a licensed pathologist and multidisciplinary oncology team.