A

Advanced vs Normal



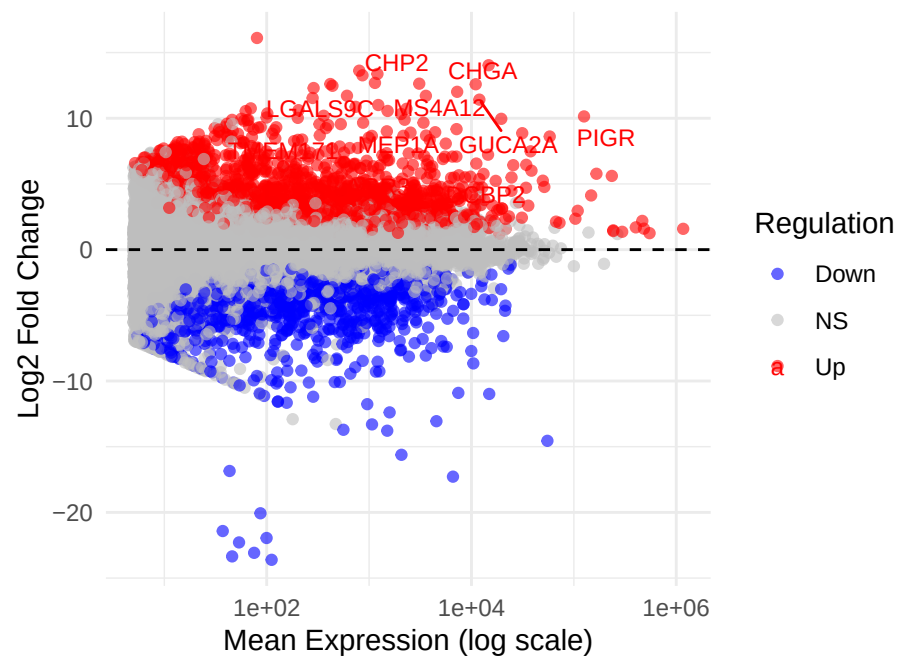

B

Early-Stage vs Normal



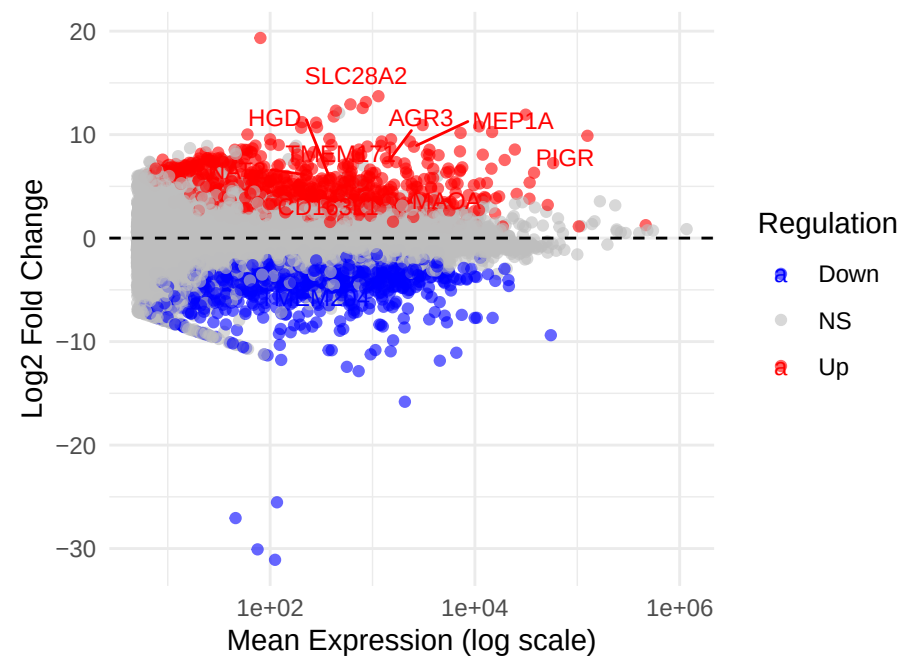

C

Tubular Adenoma vs Normal



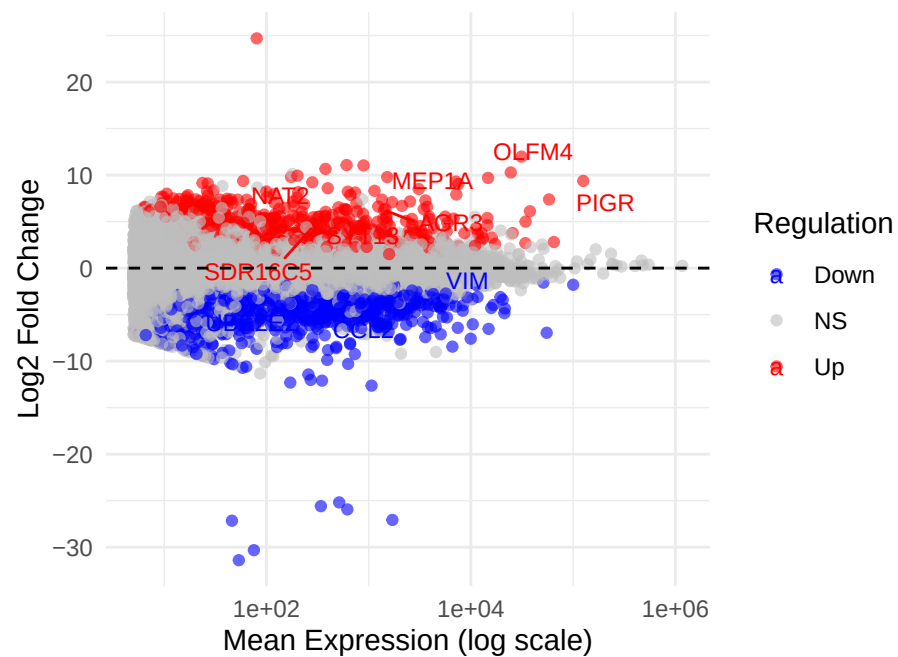

D

Villous Adenoma vs Normal

