

# Dermax Report

*Conclusion: Dysplastic Nevus*

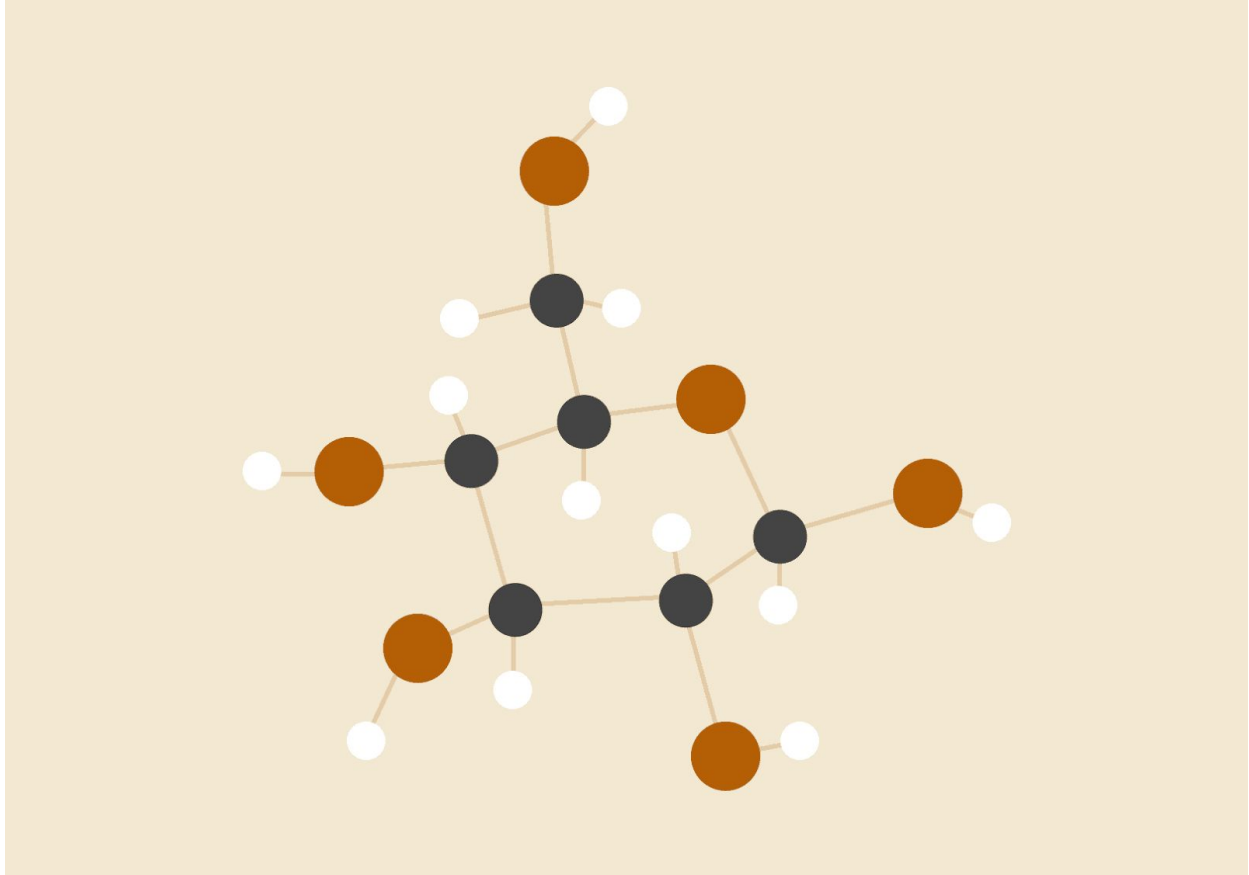

**Pati**

09.04.20XX

8<sup>TH</sup> GRADE SCIENCE

## INTRODUCTION

The patient's initial features of the input suggests a benign nevus in the anterior torso. It seems melanocytic but a test is needed to confirm the same.

## HYPOTHESIS

Dysplastic Nevus in the abdomen region.

## Todo

1. Get a consultation with the local doctor with this report. You can find the nearest doctors specialized in this area from our website.
2. If you don't want to go to a doctor, get the following tests done from any lab and you can diagnose it yourself.
  - a. Once you get the report upload it in the image.

## PROCEDURE

1. Lorem ipsum dolor sit amet
2. Consectetur adipiscing elit
3. Sed diam nonummy nibh euismod

## DATA

Disease	Score	Confidence
Dysplastic Nevus	93	93%
Benign Tumour	53	92%
Malignant Cyst	26	90%

## CONCLUSION

It is not a cancer but a Dysplastic Nevus.