# Congenital anomaly of skull neck; development; female

0-10



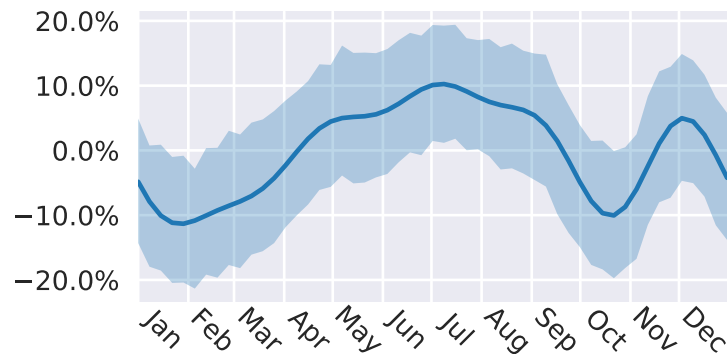

11-20



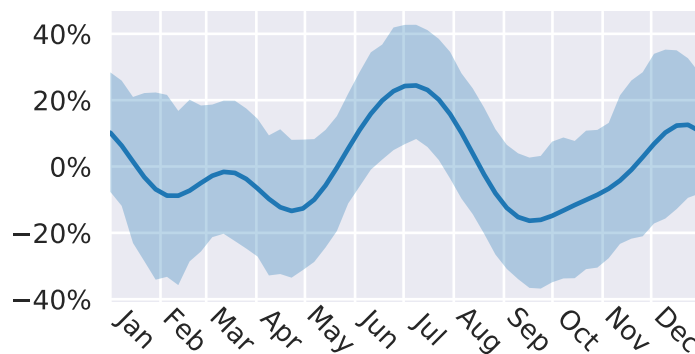

21-30



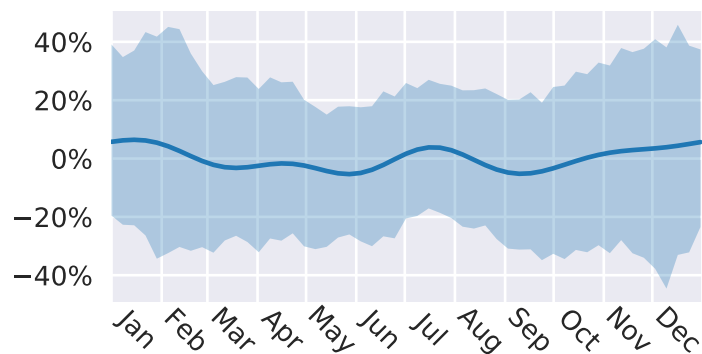

31-40



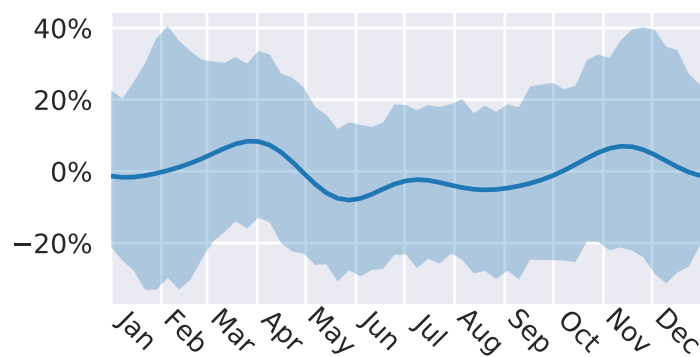

41-50



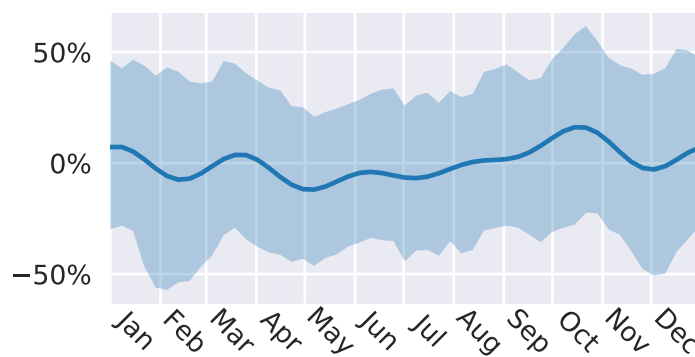

51-65

