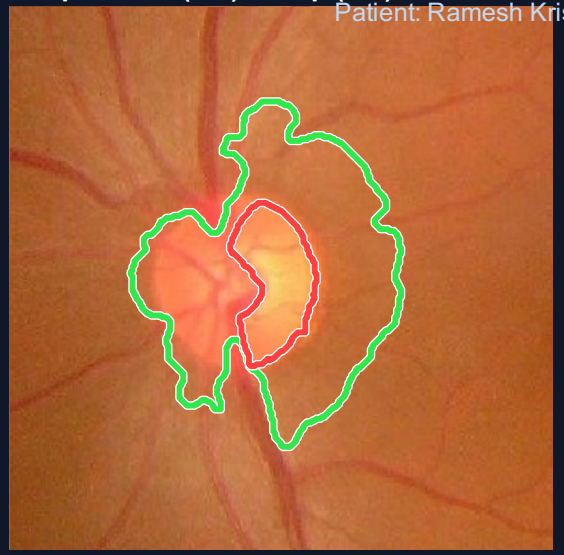
# GLAUCOHOME: AUTONOMOUS TRI-MODAL GLAUCOMA SCREENING REPORT | ABHA ID: 91-4820-5921-7734

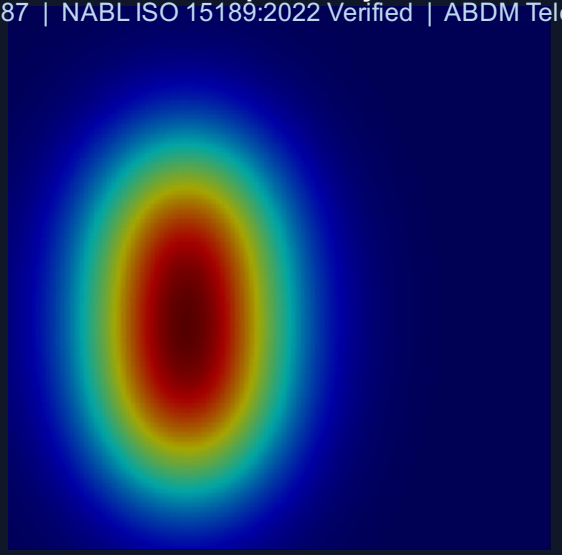
Patient: Ramesh Krishnan | Age: 87 | NABL ISO 15189:2022 Verified | ABDM Tele-Ophthalmology Network

**Optic Disc (OD) & Cup (OC) Contours**



vCDR: 0.64 | hCDR: 0.24

**Grad-CAM Deep Saliency Attention**



Focal attention on cup excavation & rim

## TRI-MODAL ANTERIOR BIOMETRICS

- Anterior Chamber Depth: 2.85 mm
- Anterior Chamber Angle: 32.0 deg
- **Van Herick Grade: Grade 3 (Open)**
- Pupil-to-Iris Ratio: 0.39
- Pupil Eccentricity / Asymmetry: 0.285 / 3.2 px

## NEURORETINAL RIM & ISNT RULE

- Inferior Rim: 23.4% | Superior Rim: 25.9%
- Nasal Rim: 26.6% | Temporal Rim: 24.0%
- **ISNT Status: VIOLATED (Pathological Rim Thinning)**
- **Polar Notch: DETECTED (Inferior Polar Excavation)**
- RNFL Status: Focal Nerve Fiber Loss Suspected

## AI-ESTIMATED IOP & CLASSIFICATION

**INVESTIGATIONAL IOP: 18.2 mmHg**

Category: Normal Range (10-21 mmHg)

**DISEASE SUBTYPE:**

**Suspected Primary Open-Angle Glaucoma (POAG)**

Angle Status: Wide Open (Trabecular Outflow Pathway)

## GLAUCOMA RISK SCORE: 65.0% [MODERATE RISK]

**TELEMEDICINE TRIAGE ACTION PLAN:**

CLINICAL EVALUATION: Optical cup ISNT excavation noted (vCDR: 0.64, with violated polar notch). Schedule Humphrey Visual Field perimetry (24-2) and RNFL OCT.

**Action: Direct to Humphrey Perimetry (24-2) & Gonioscopy**