Original Melanocytic Nevi on Light Skin-Tone 	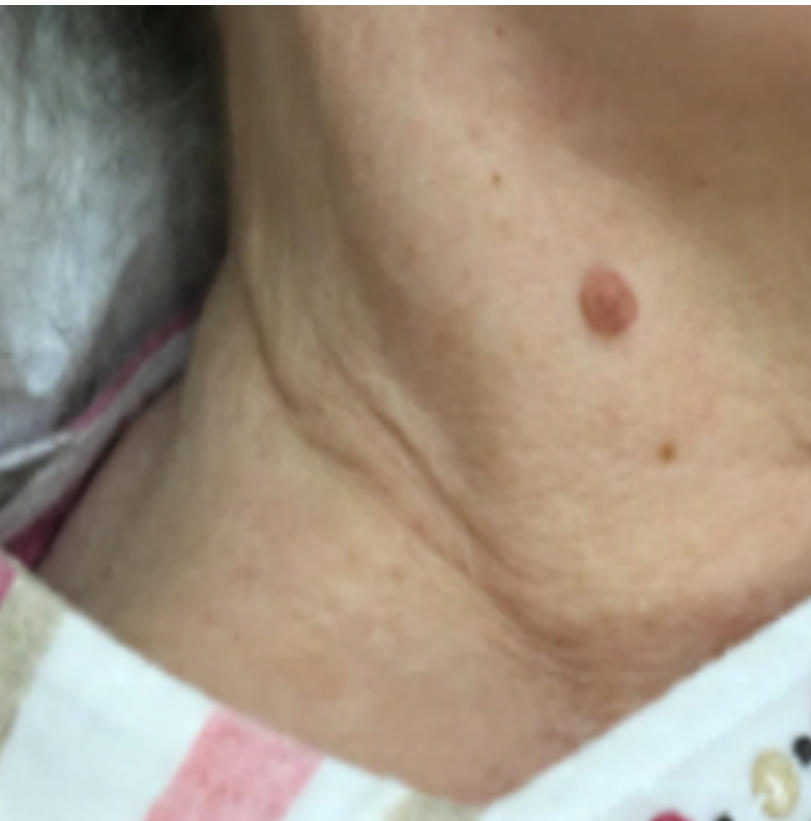 Real Donor Eccrine Poroma on Light Skin-Tone 	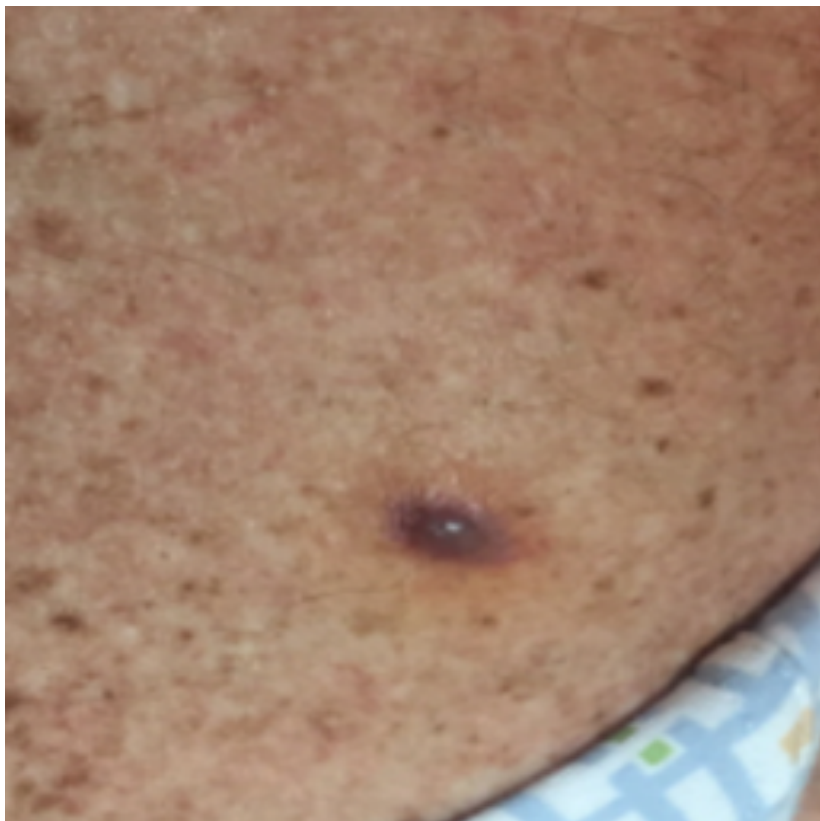 Lesion-Mapped Eccrine Poroma on Light Skin-Tone 	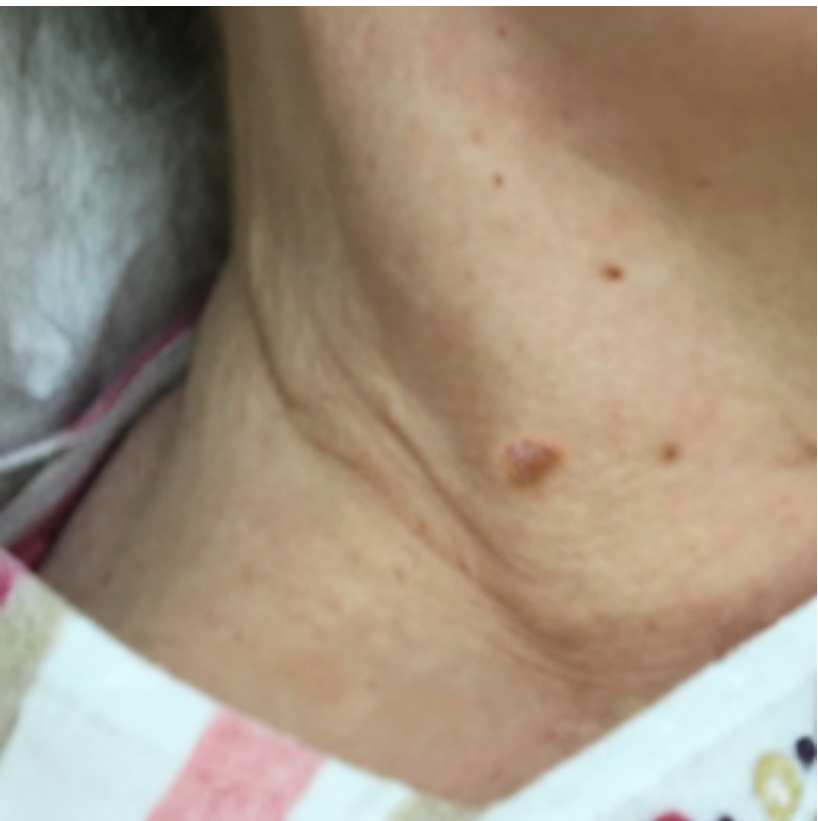 Real Donor Seborrheic Keratosis on Medium Skin-Tone 	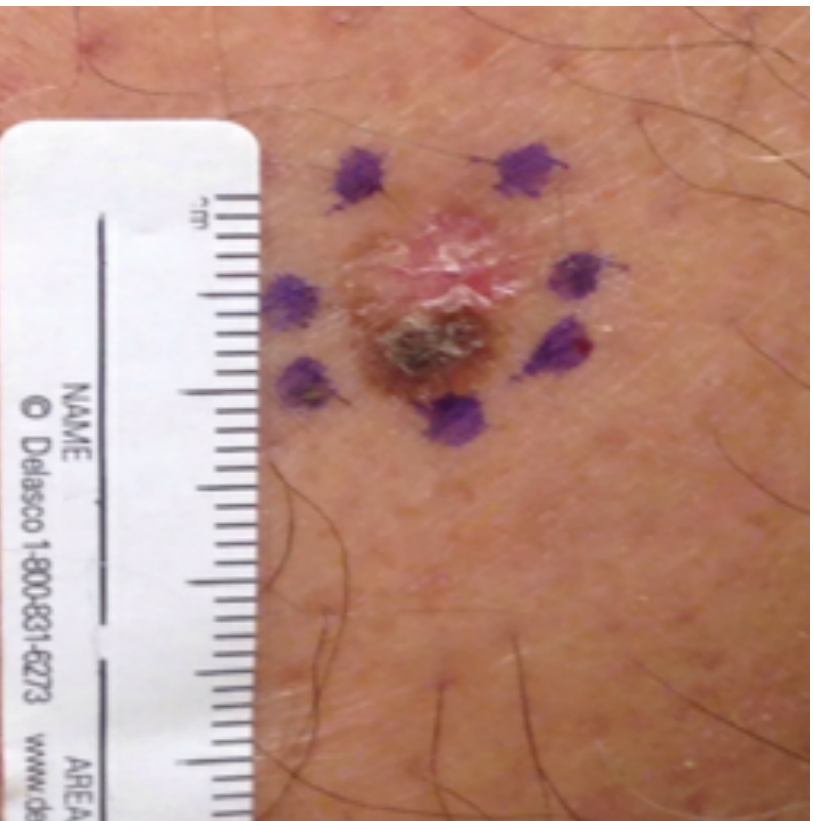 Lesion-Mapped Seborrheic Keratosis on Light Skin-Tone 	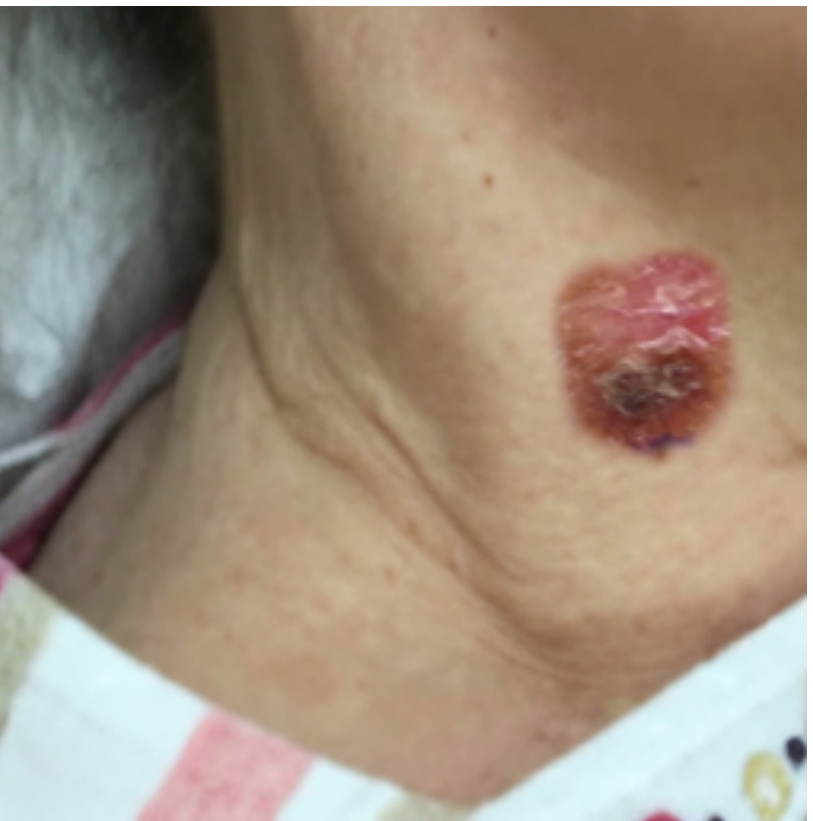 Real Donor Xanthogranuloma on Dark Skin-Tone 	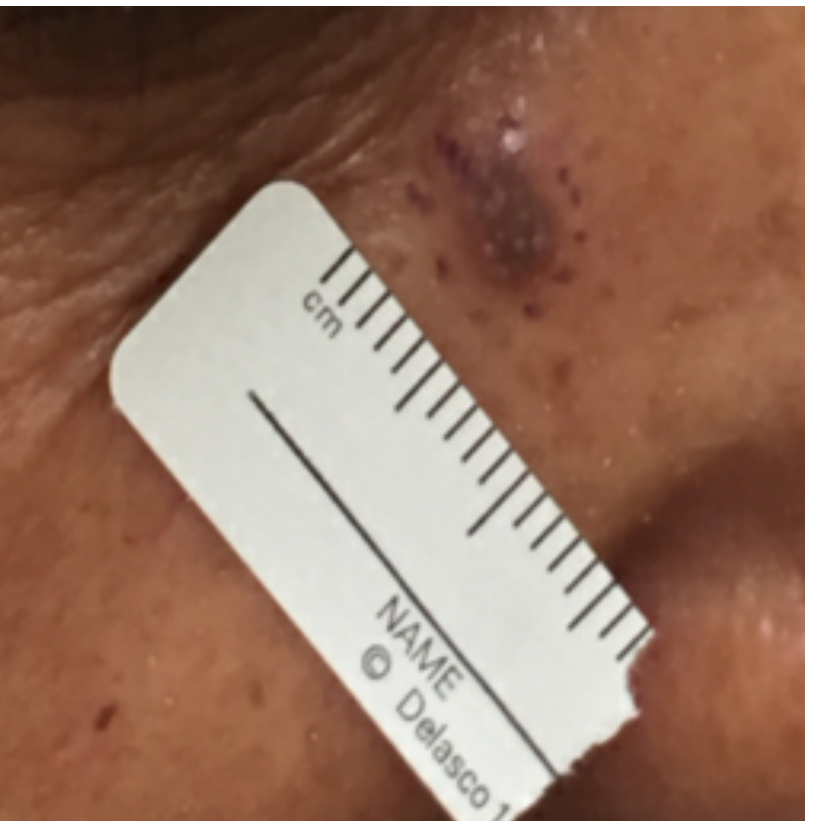 Lesion-Mapped Xanthogranuloma on Light Skin-Tone 
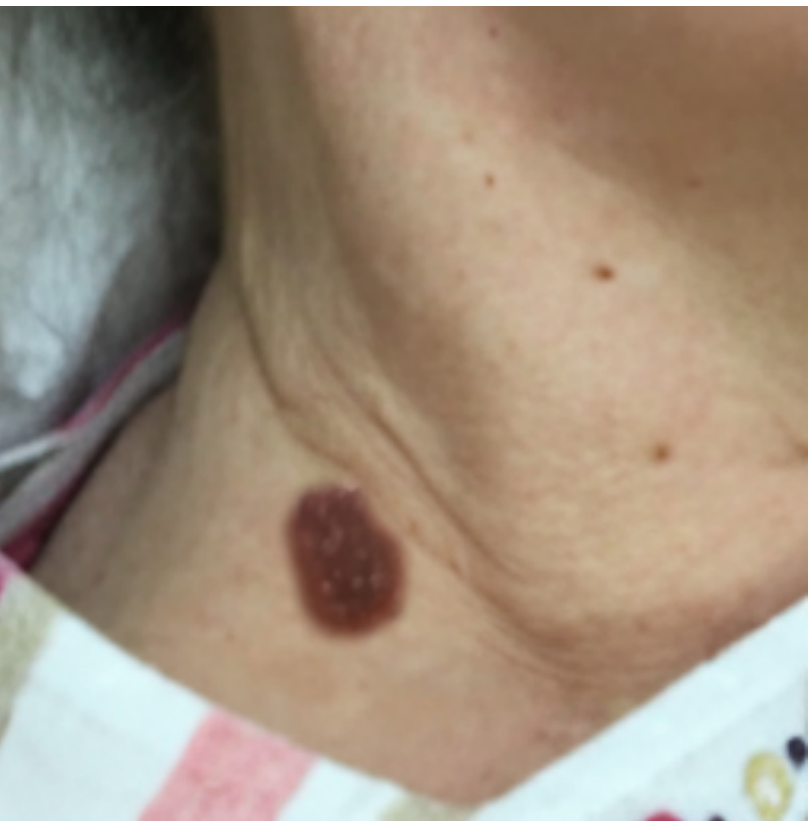

Lipoma on Medium Skin-Tone 	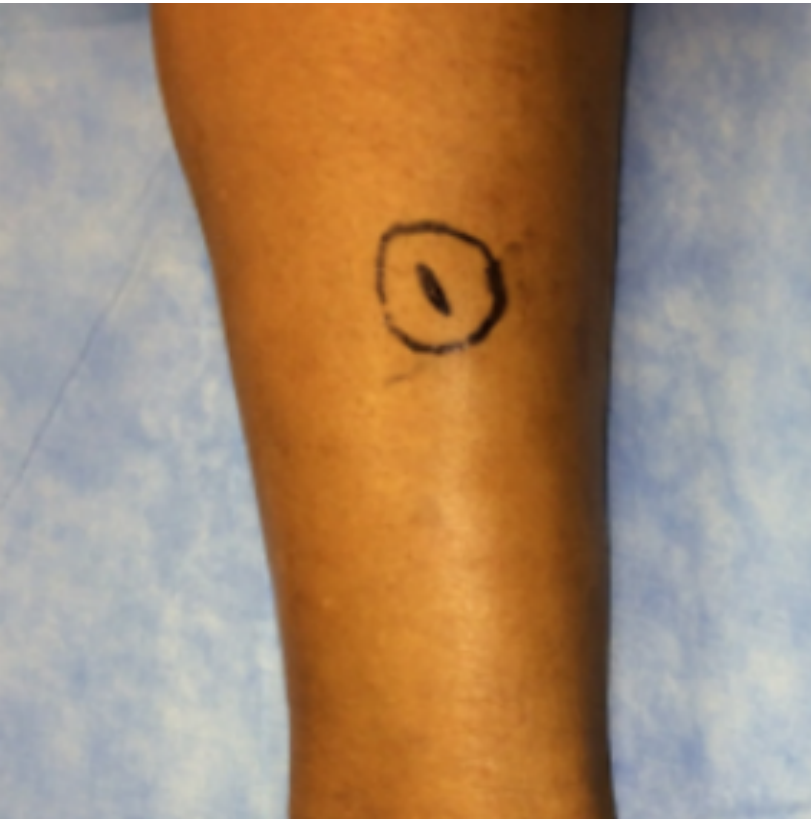 Verruca Vulgaris on Light Skin-Tone 	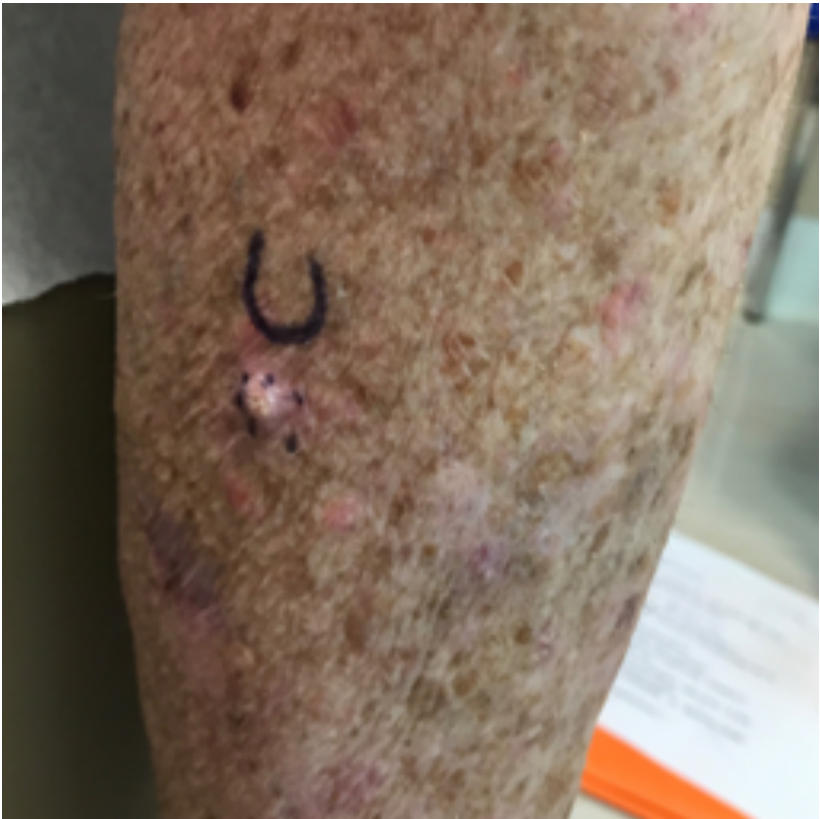 Verruca Vulgaris on Medium Skin-Tone 	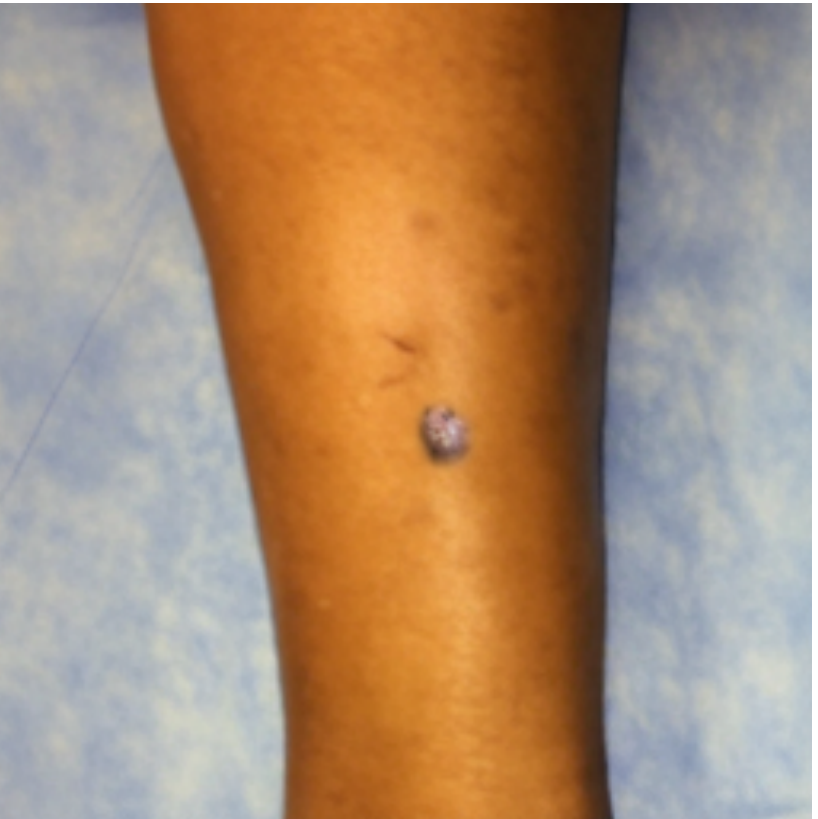 Seborrheic Keratosis on Medium Skin-Tone 	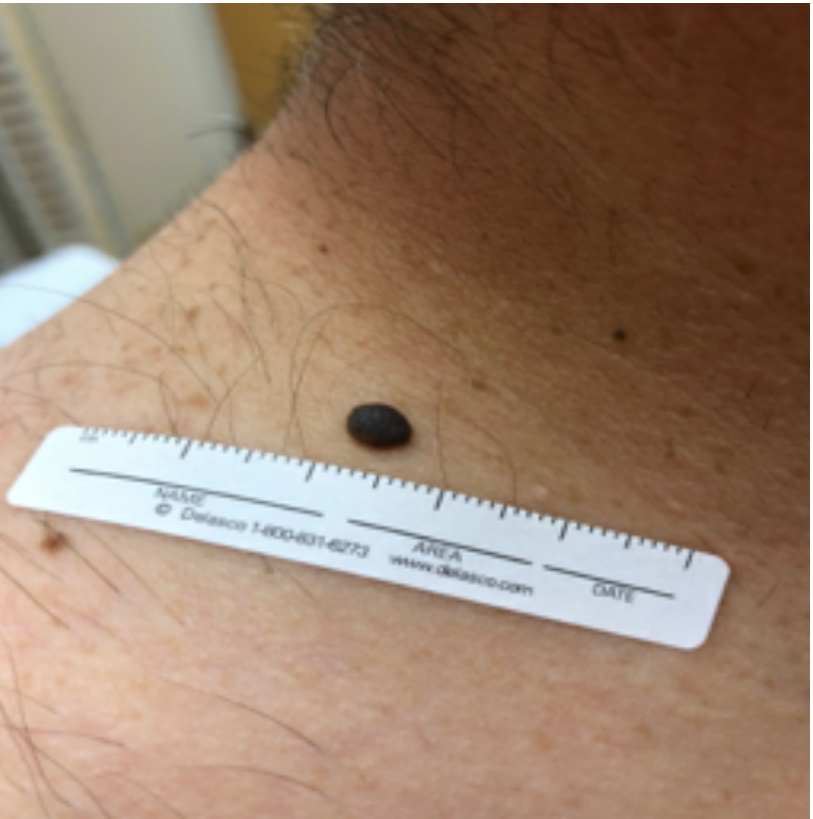 Seborrheic Keratosis on Medium Skin-Tone 	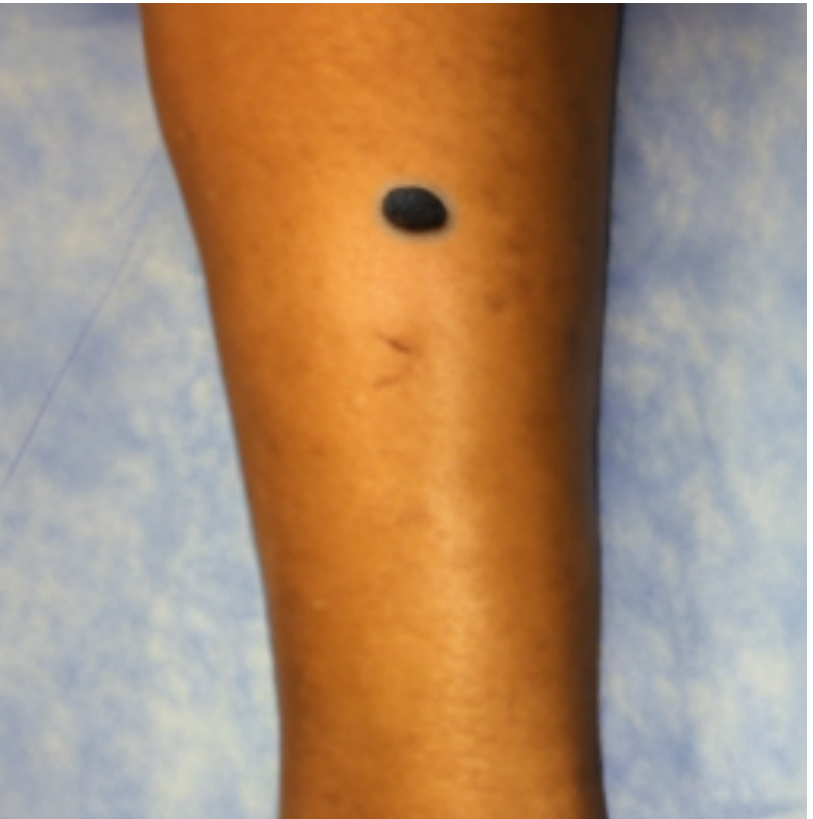 Pyogenic Granuloma on Dark Skin-Tone 	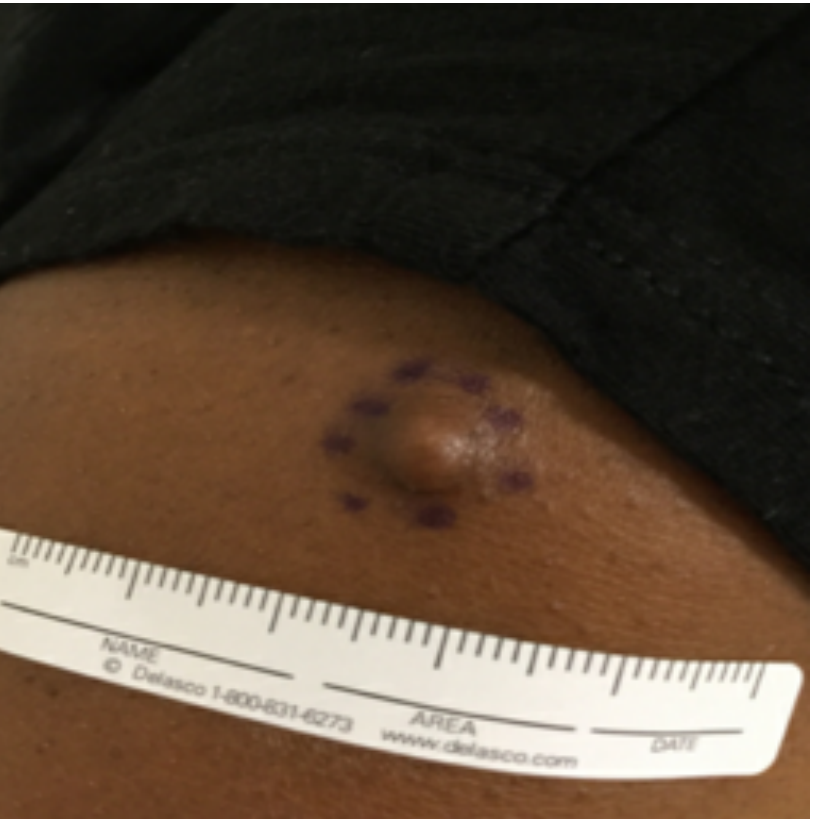 Pyogenic Granuloma on Medium Skin-Tone 
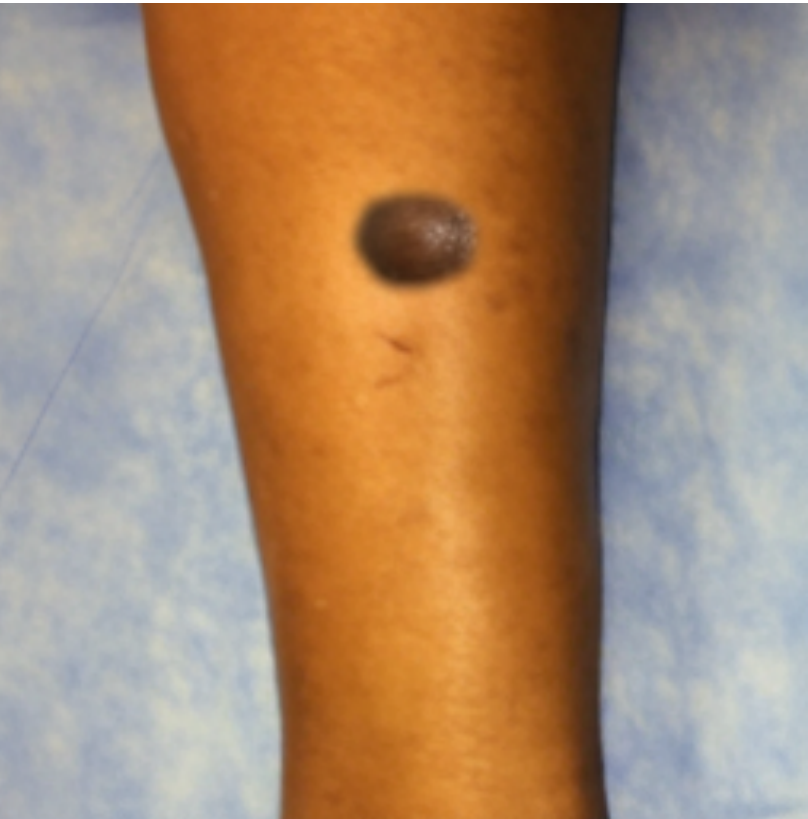

Squamous Cell Carcinoma on Dark Skin-Tone 	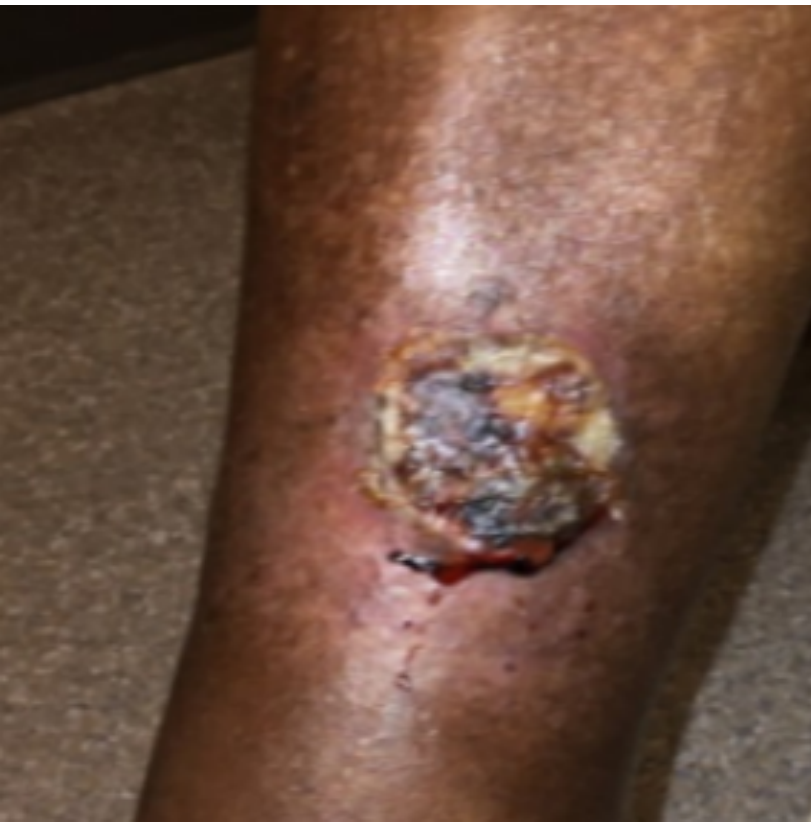 Nevus on Light Skin-Tone 	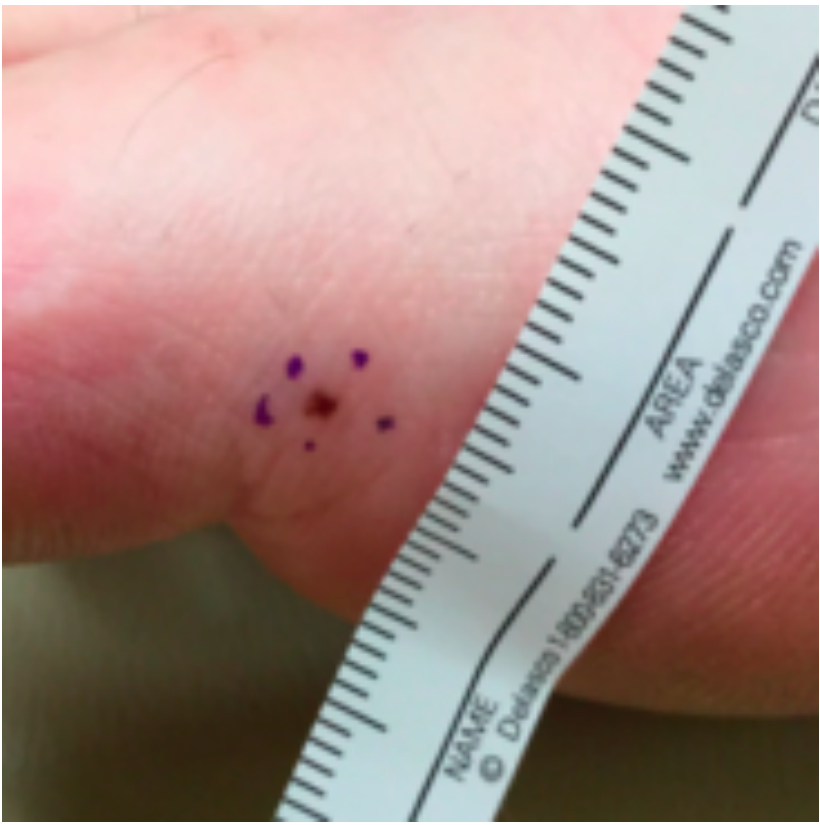 Nevus on Dark Skin-Tone 	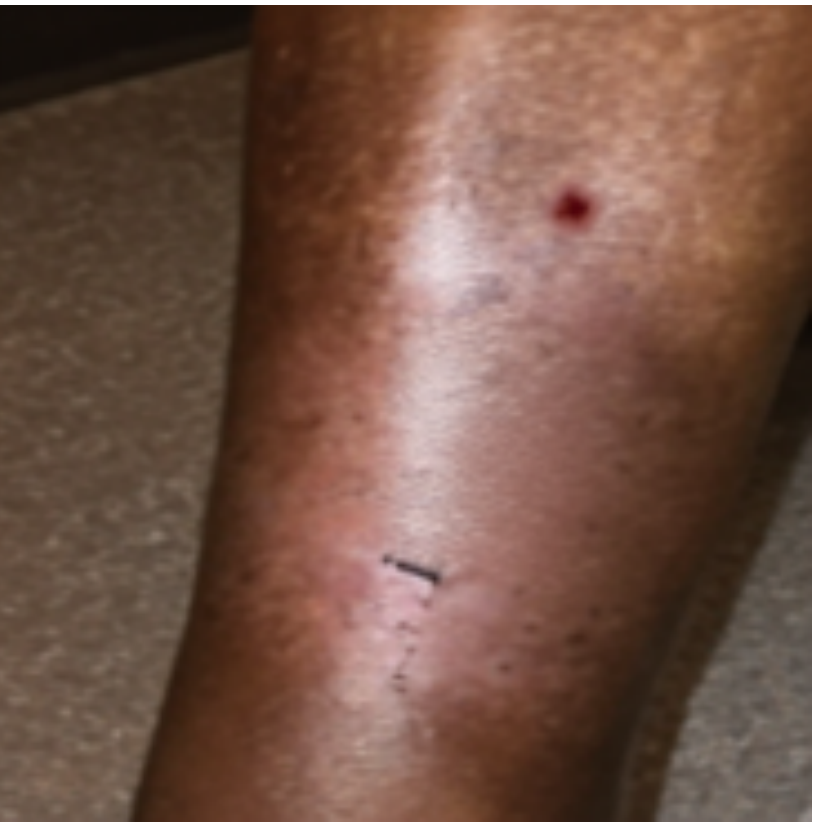 Xanthogranuloma on Medium Skin-Tone 	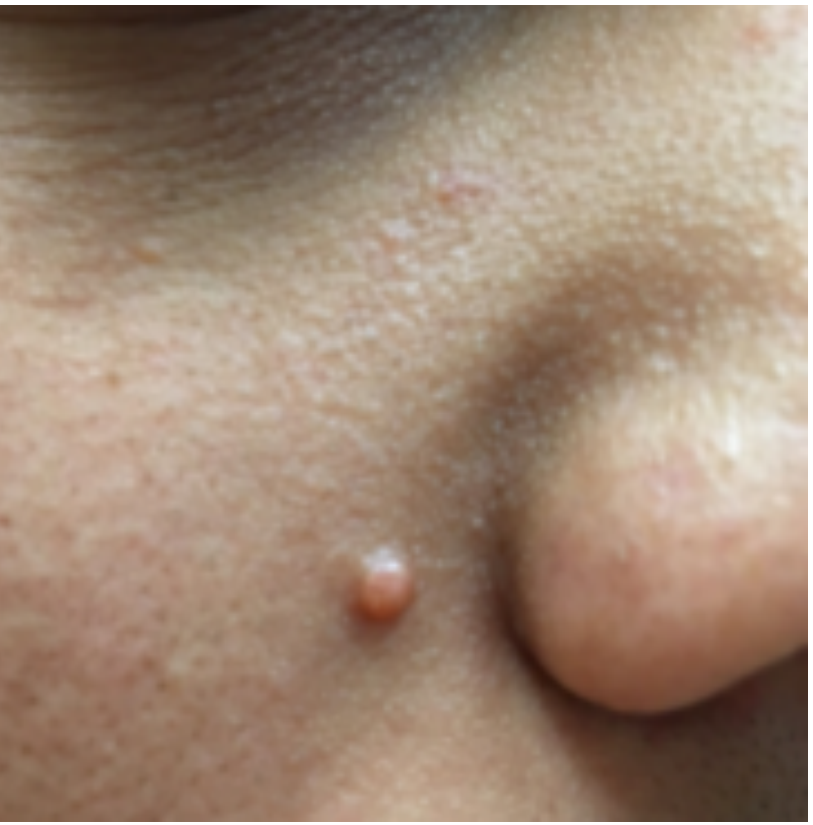 Xanthogranuloma on Dark Skin-Tone 	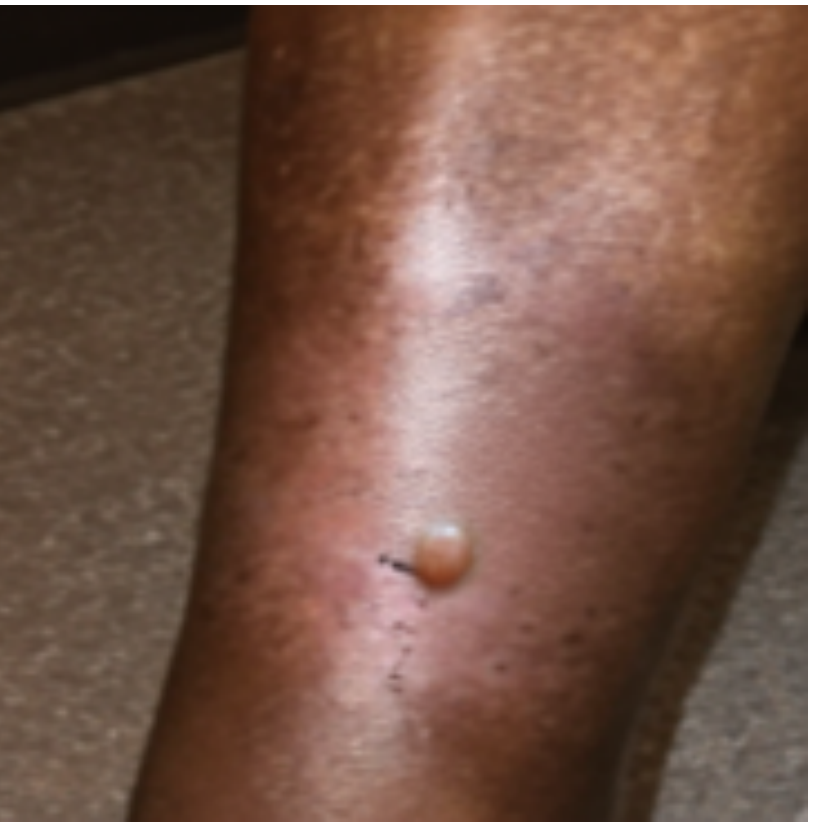 Eccrine Poroma on Dark Skin-Tone 	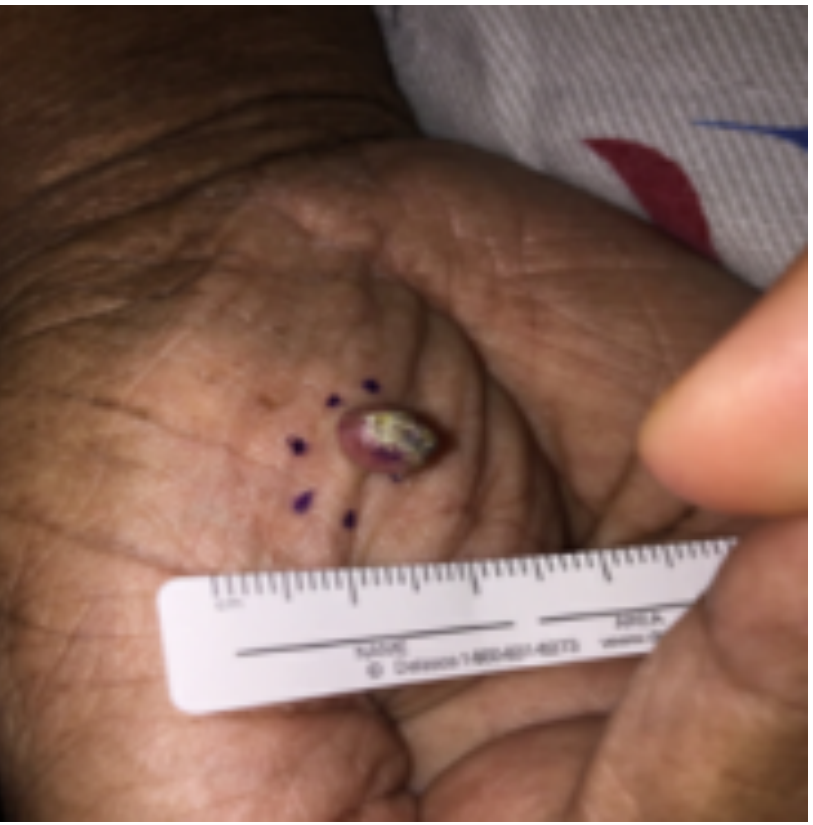 Eccrine Poroma on Dark Skin-Tone 