

Stomach

(additional images for the lecture)

Dr. Ágota Ádám

2026.

STOMACH (Gaster)

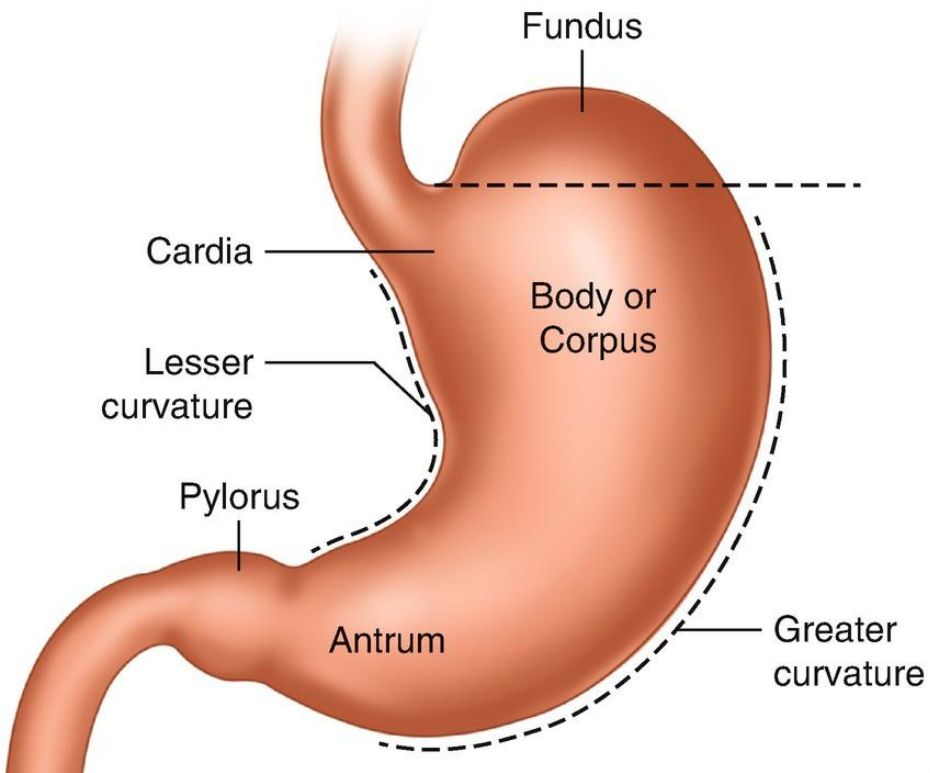

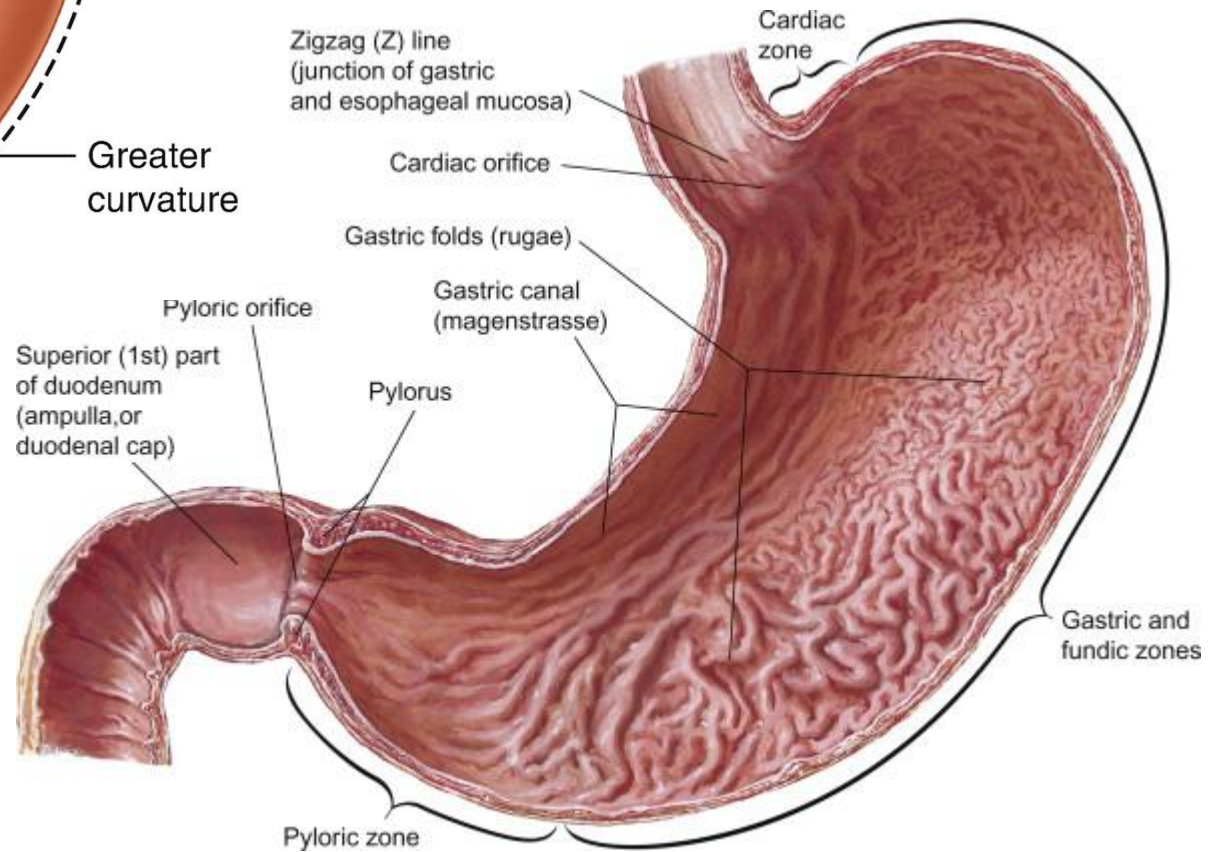

Blood supply of the stomach



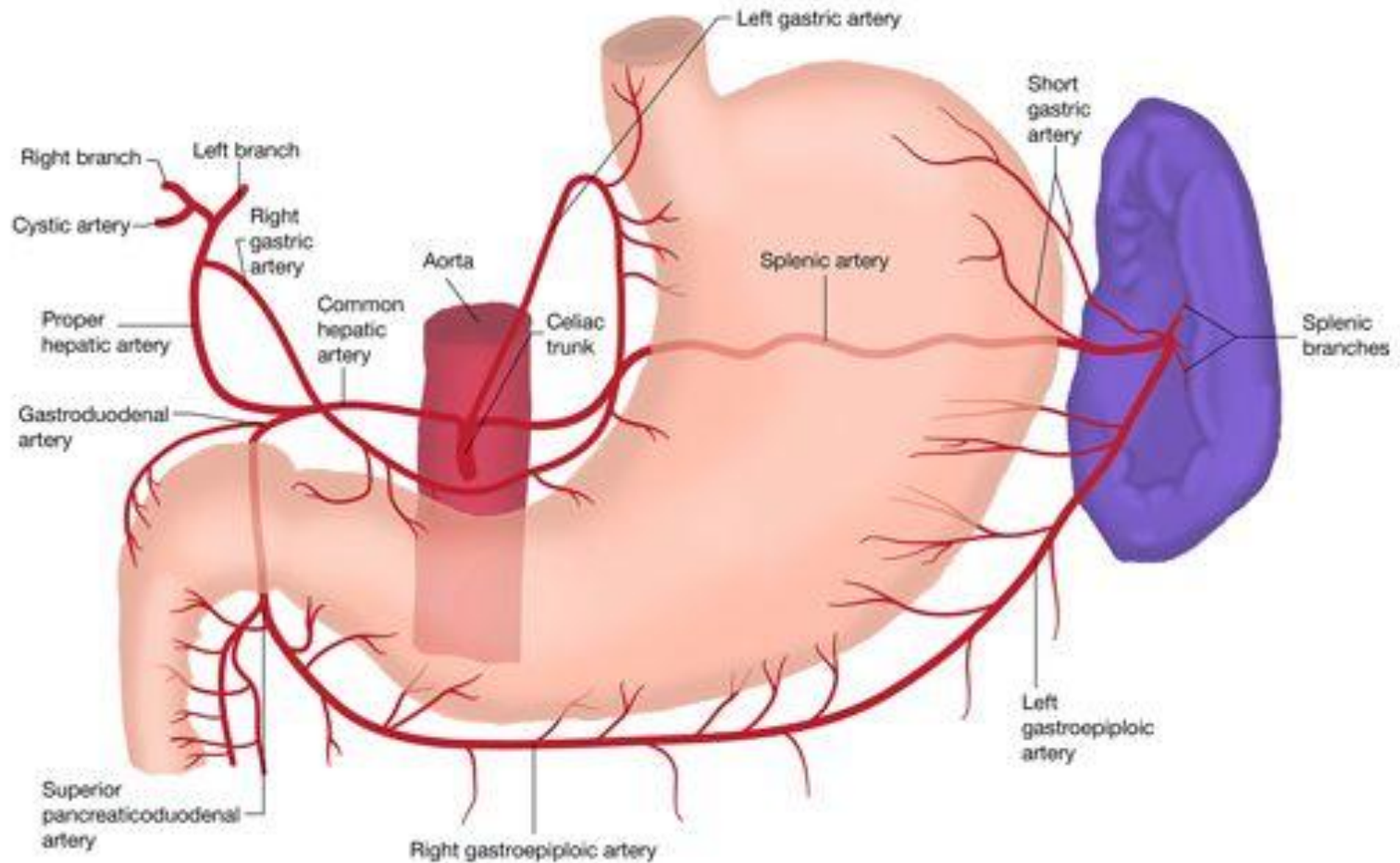

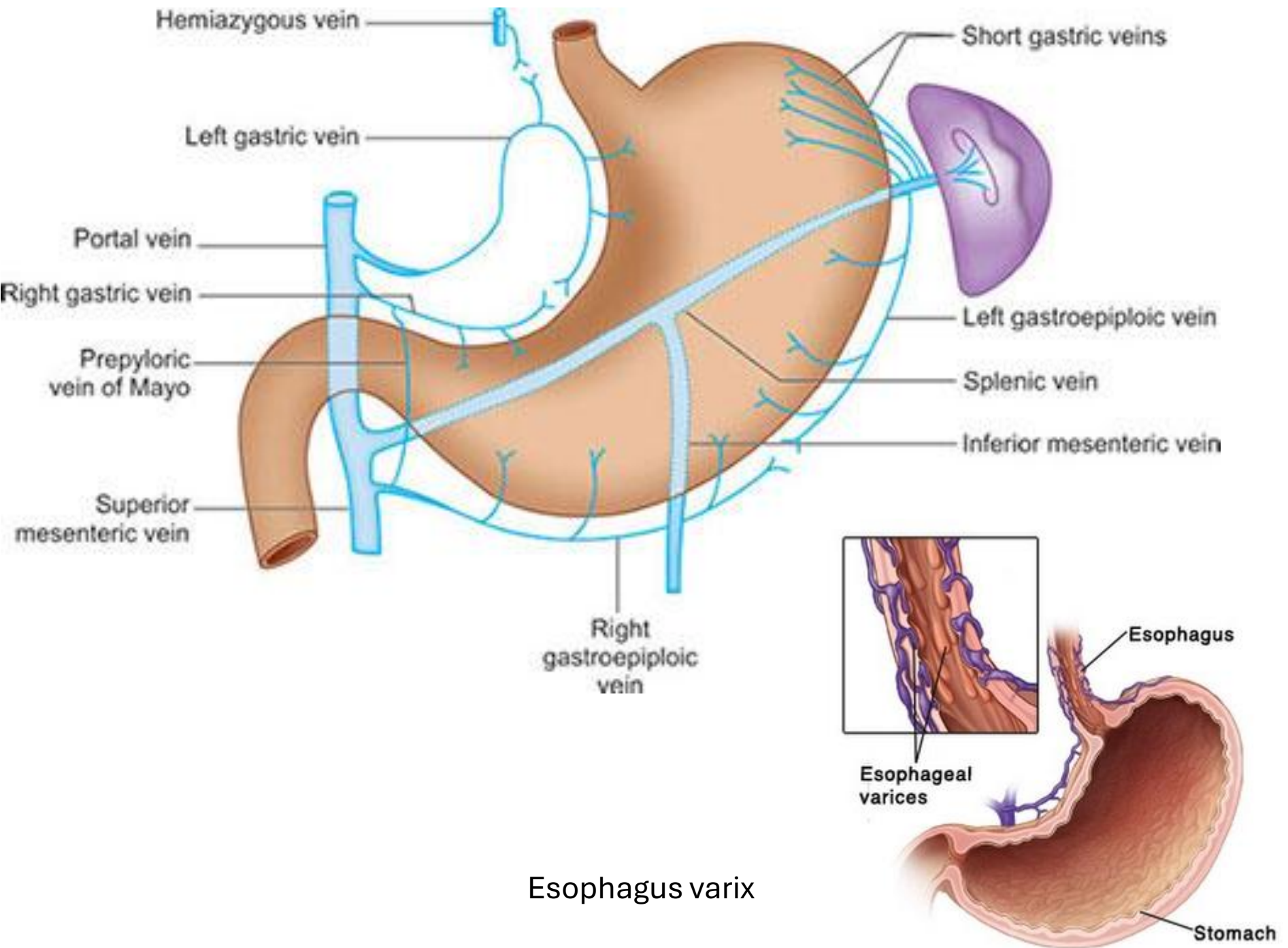

GERD (Gastroesophageal reflux disease)



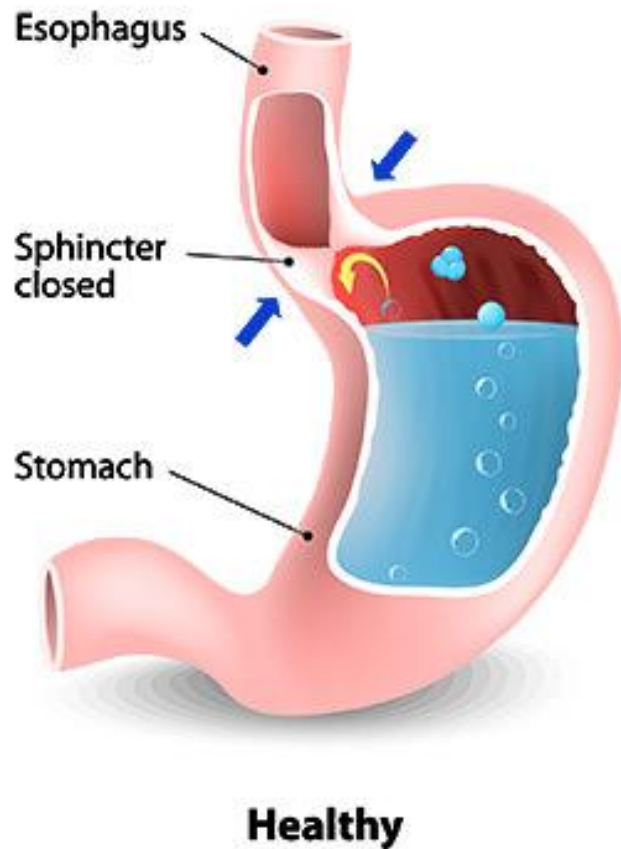

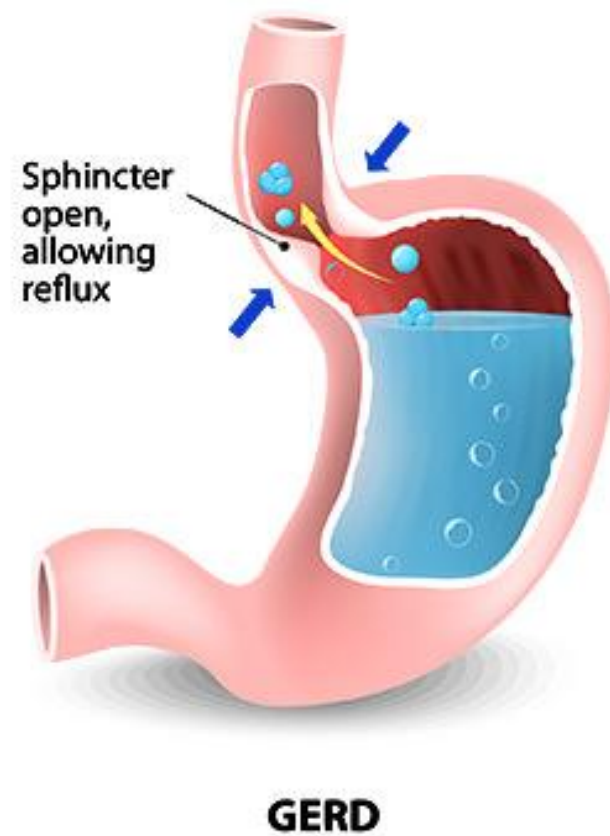

Hiatal hernia

TYPES OF HIATAL HERNIA



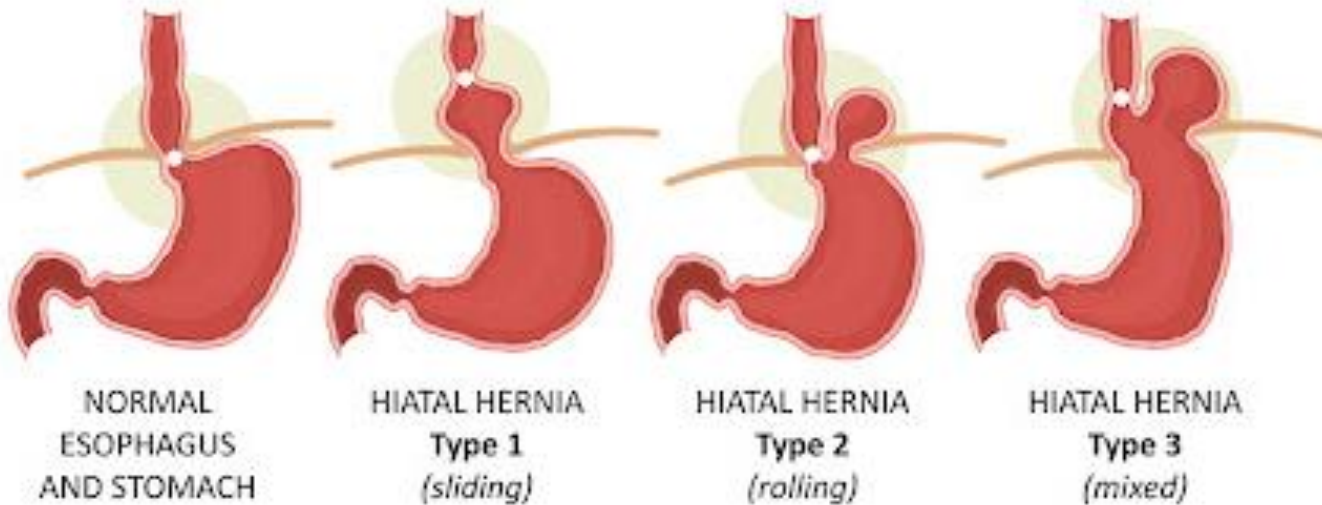

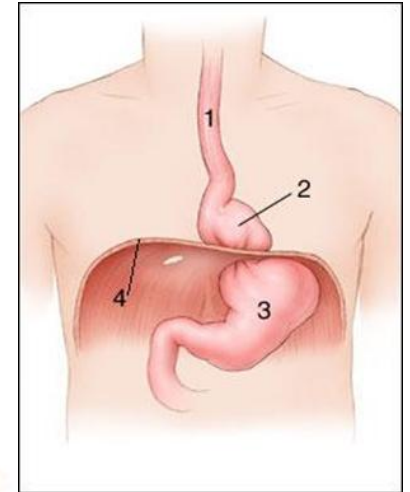

Gastroscopy

Esophagogastroduodenoscopy (EGD or upper endoscopy)



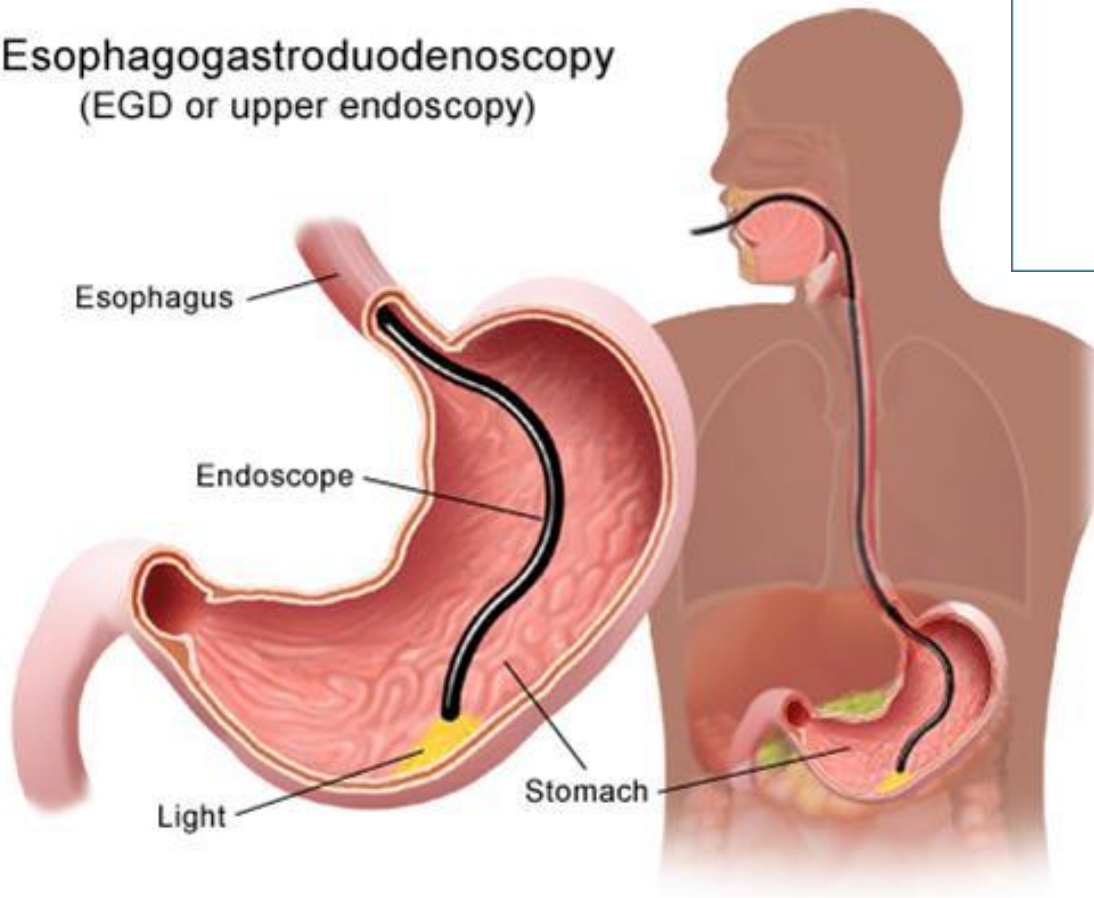

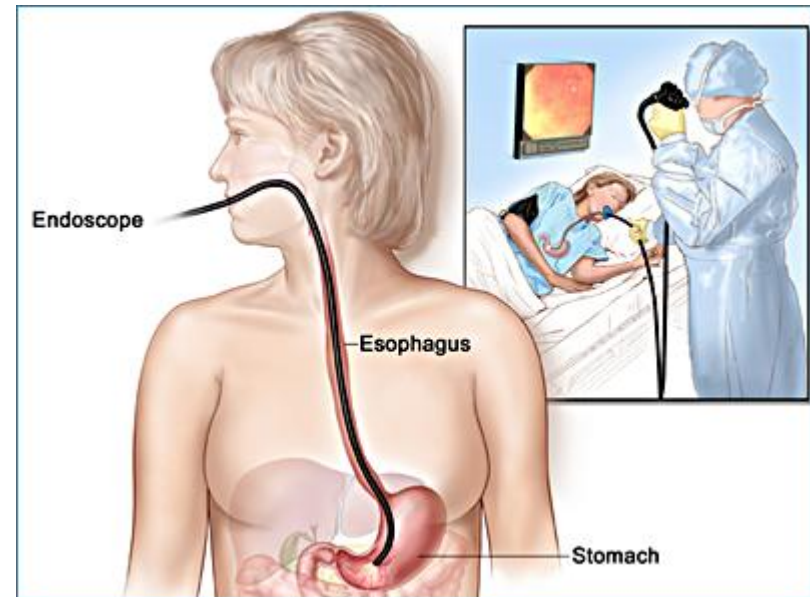

Ulcer

Helicobacter pylori

