

VERHAAK\_GLIOBLASTOMA\_PRONEURAL  
Sample\_27\_1

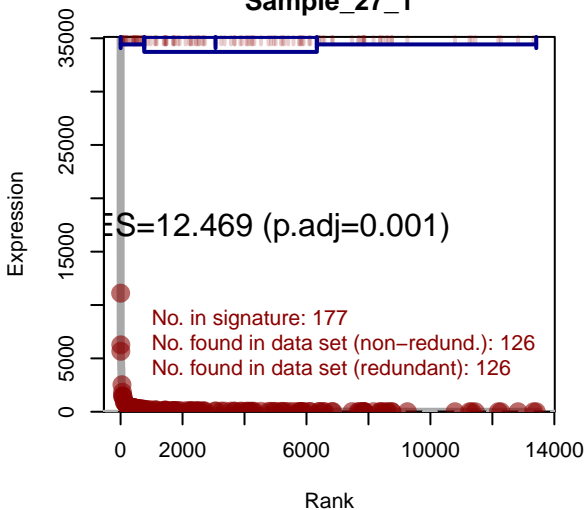

VERHAAK\_GLIOBLASTOMA\_PRONEURAL  
Sample\_27\_2

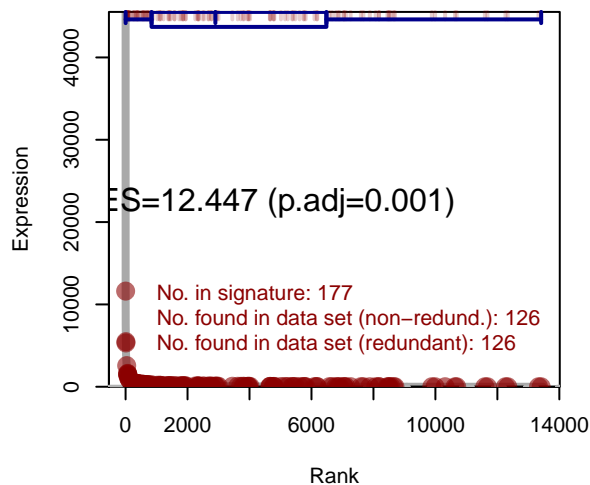

VERHAAK\_GLIOBLASTOMA\_PRONEURAL  
Sample\_27\_5

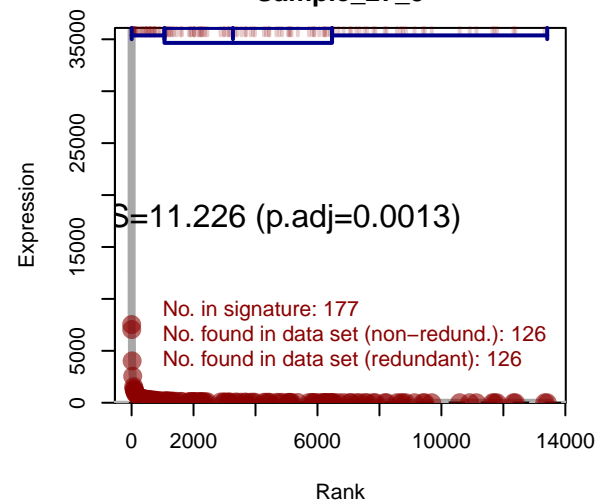

VERHAAK\_GLIOBLASTOMA\_PRONEURAL  
Sample\_27\_neg

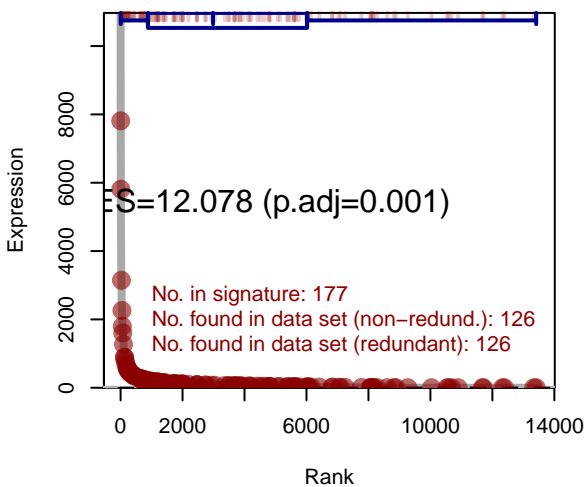

VERHAAK\_GLIOBLASTOMA\_PRONEURAL  
Sample\_27\_pos

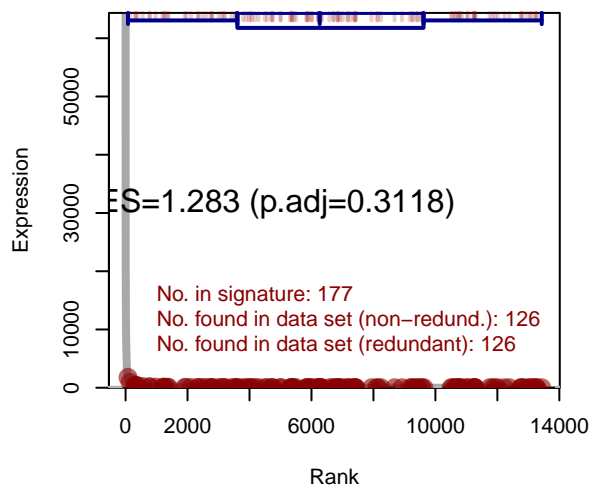

VERHAAK\_GLIOBLASTOMA\_PRONEURAL  
Sample\_28\_1

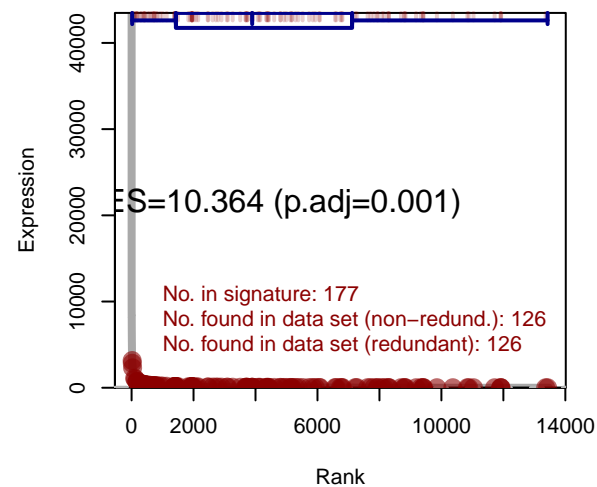

VERHAAK\_GLIOBLASTOMA\_PRONEURAL  
Sample\_28\_2

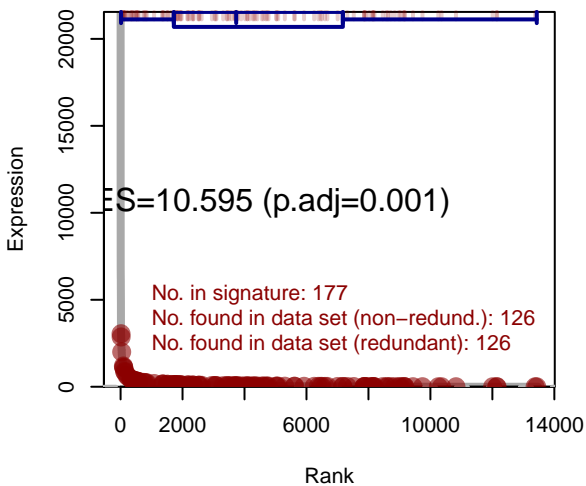

VERHAAK\_GLIOBLASTOMA\_PRONEURAL  
Sample\_28\_5

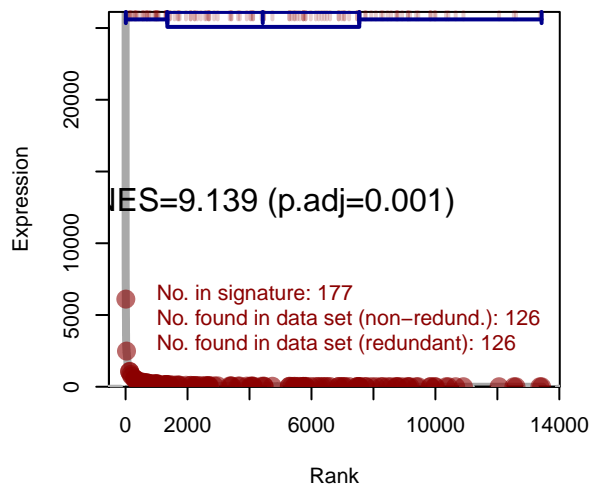

VERHAAK\_GLIOBLASTOMA\_PRONEURAL  
Sample\_28\_neg

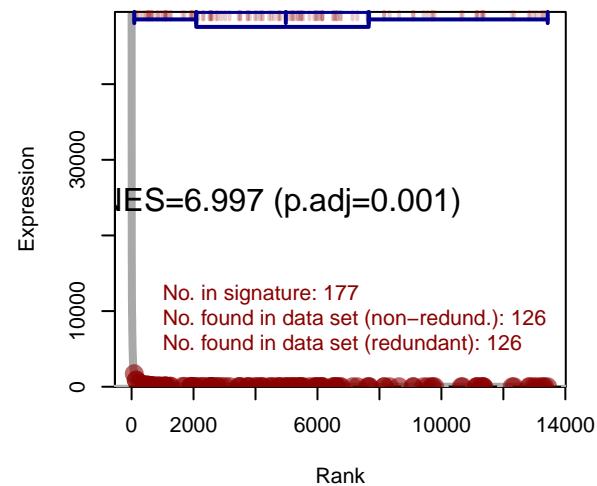

VERHAAK\_GLIOBLASTOMA\_PRONEURAL  
Sample\_28\_pos

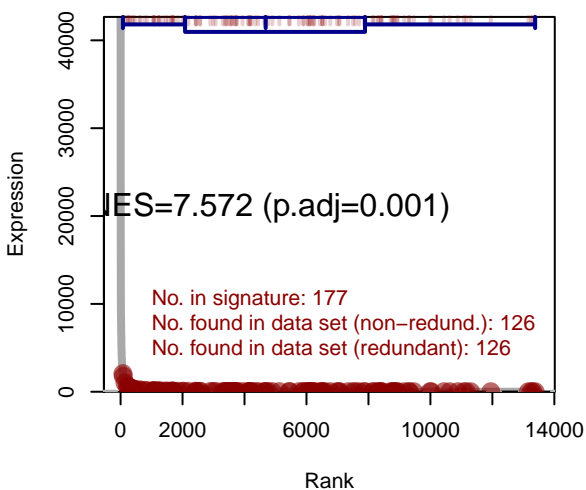

VERHAAK\_GLIOBLASTOMA\_PRONEURAL  
Sample\_29\_1

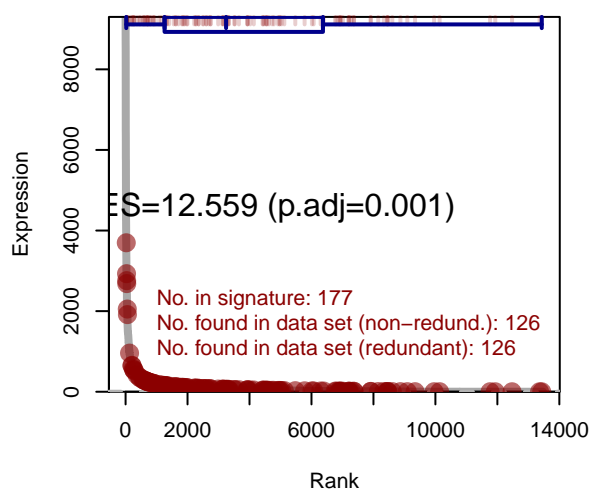

VERHAAK\_GLIOBLASTOMA\_PRONEURAL  
Sample\_29\_3

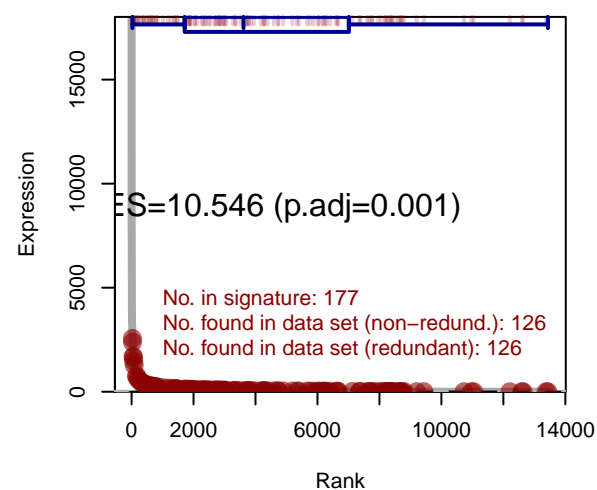

VERHAAK\_GLIOBLASTOMA\_PRONEURAL  
Sample\_29\_5

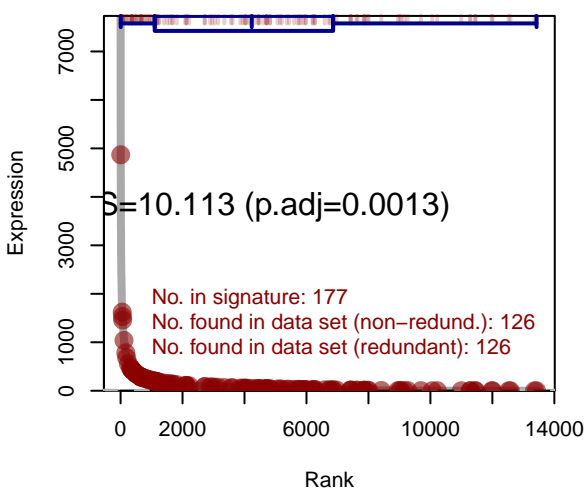

VERHAAK\_GLIOBLASTOMA\_PRONEURAL  
Sample\_29\_neg

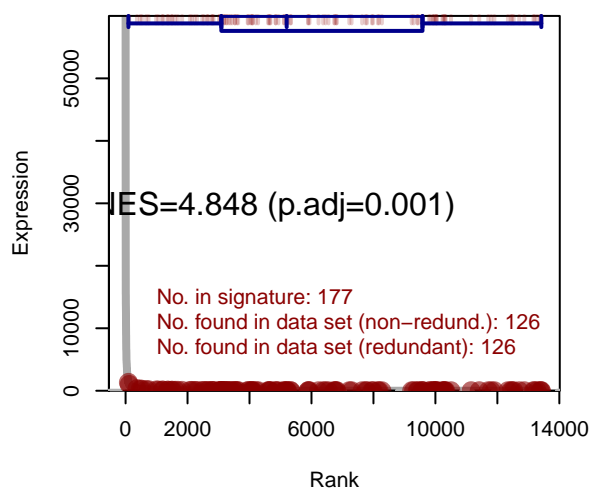

VERHAAK\_GLIOBLASTOMA\_PRONEURAL  
Sample\_29\_pos

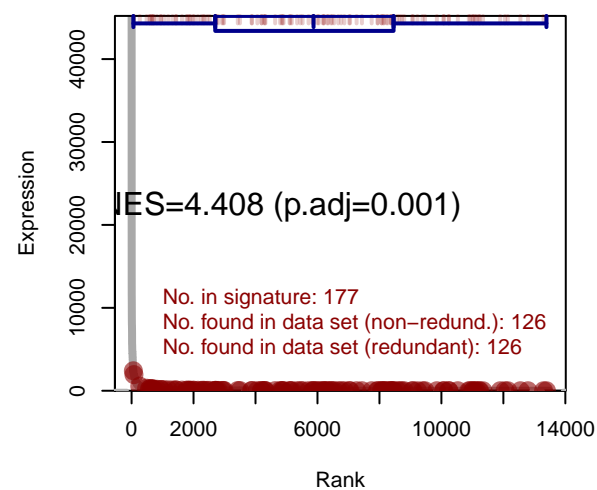

VERHAAK\_GLIOBLASTOMA\_PRONEURAL  
Sample\_30\_1

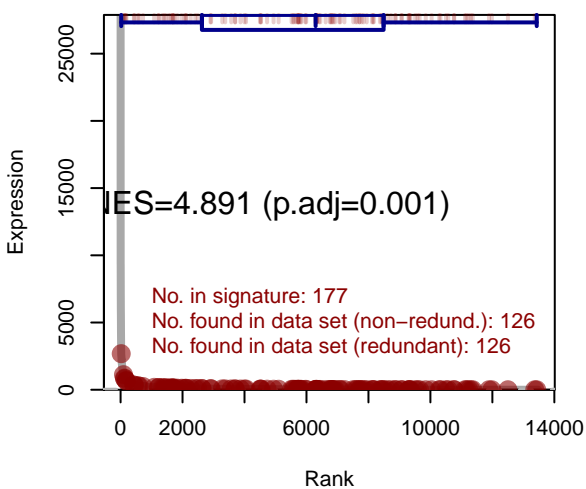

VERHAAK\_GLIOBLASTOMA\_PRONEURAL  
Sample\_30\_2

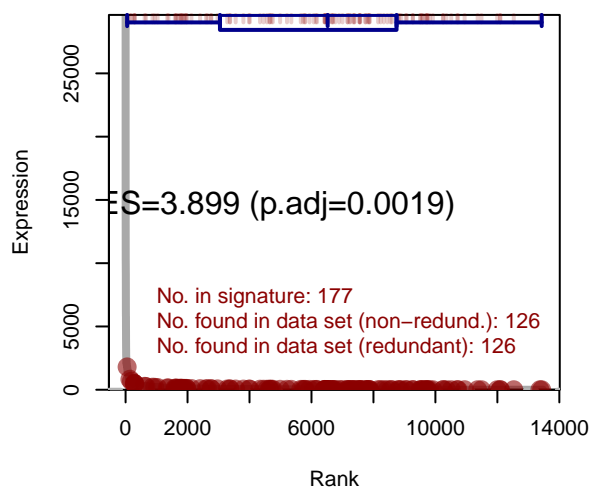

VERHAAK\_GLIOBLASTOMA\_PRONEURAL  
Sample\_30\_5

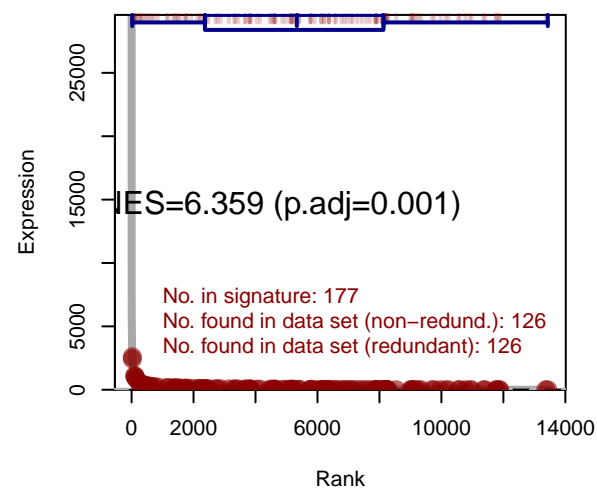

VERHAAK\_GLIOBLASTOMA\_PRONEURAL  
Sample\_30\_neg

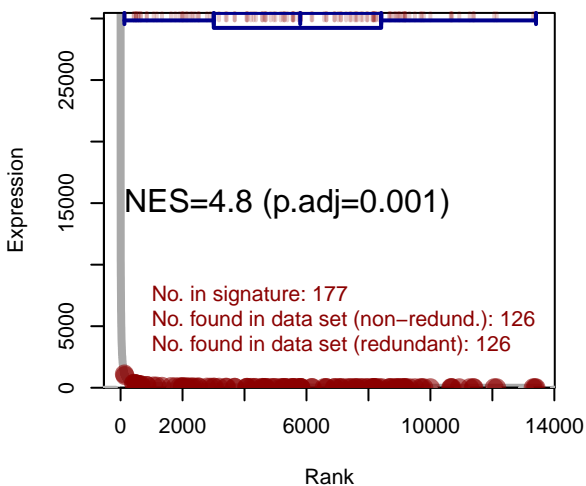

VERHAAK\_GLIOBLASTOMA\_PRONEURAL  
Sample\_30\_pos

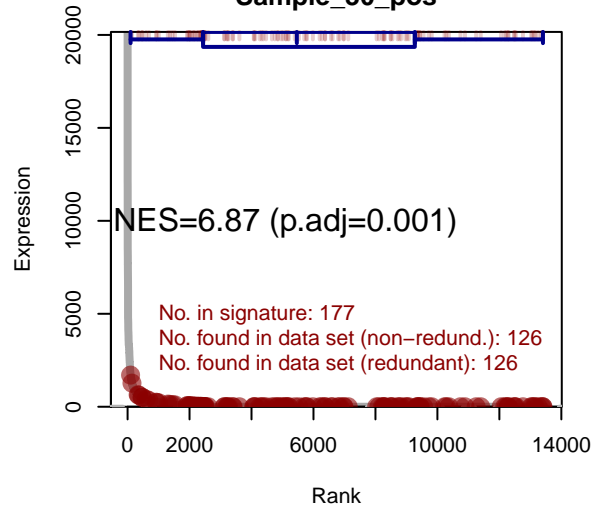

VERHAAK\_GLIOBLASTOMA\_PRONEURAL  
Sample\_31\_1

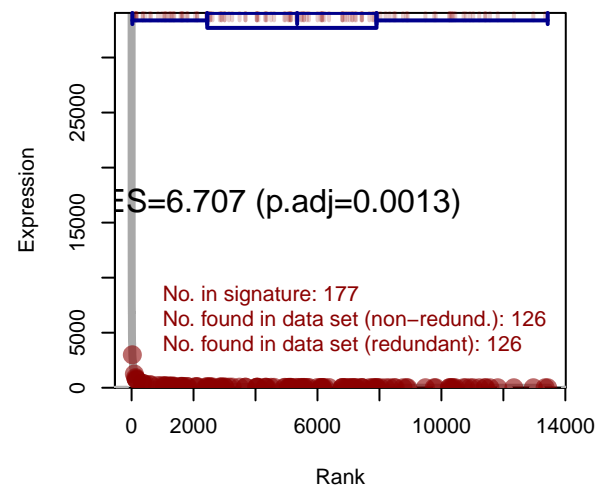

VERHAAK\_GLIOBLASTOMA\_PRONEURAL  
Sample\_31\_2

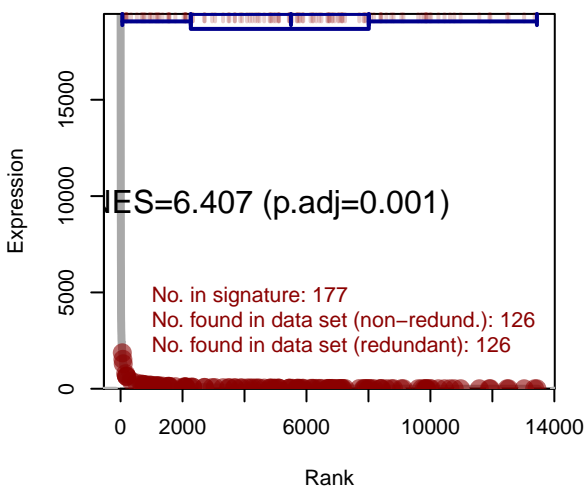

VERHAAK\_GLIOBLASTOMA\_PRONEURAL  
Sample\_31\_5

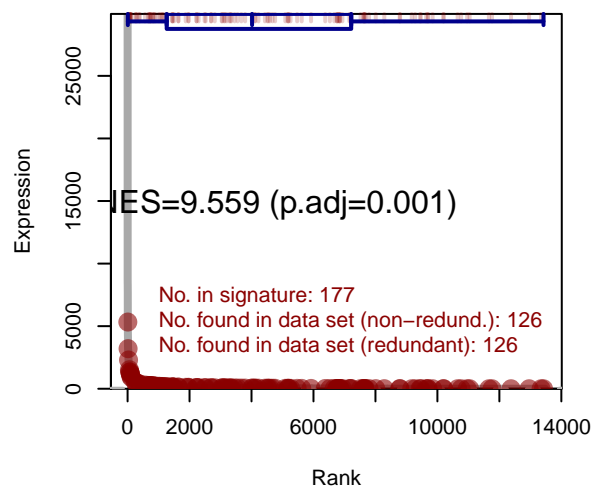

VERHAAK\_GLIOBLASTOMA\_PRONEURAL  
Sample\_31\_neg

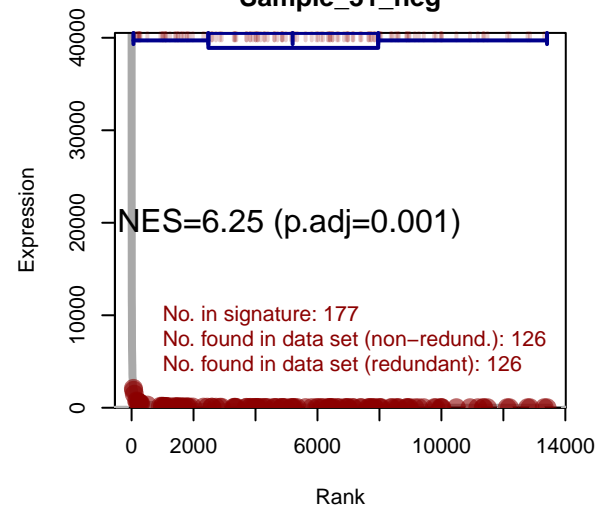

VERHAAK\_GLIOBLASTOMA\_PRONEURAL  
Sample\_31\_pos

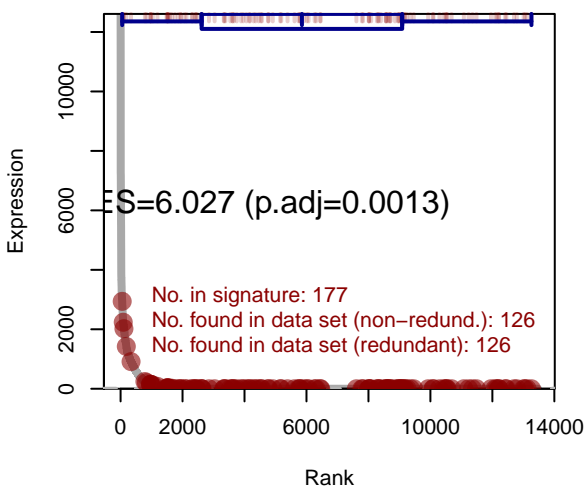

VERHAAK\_GLIOBLASTOMA\_PRONEURAL  
Sample\_33\_2

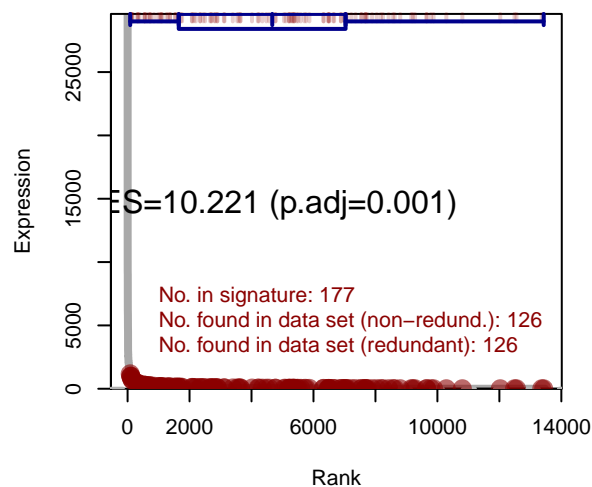

VERHAAK\_GLIOBLASTOMA\_PRONEURAL  
Sample\_33\_3

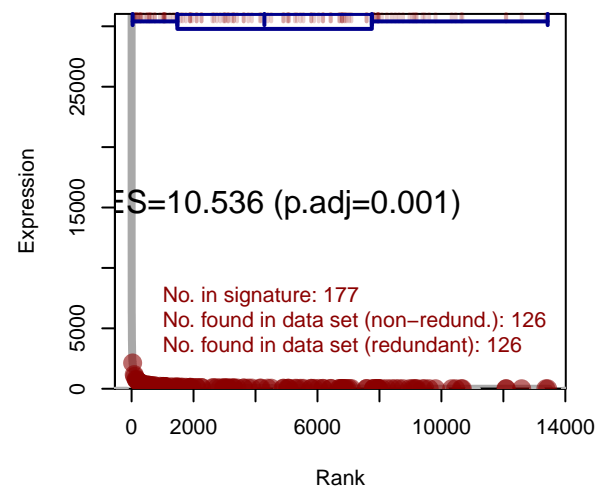

VERHAAK\_GLIOBLASTOMA\_PRONEURAL  
Sample\_33\_5

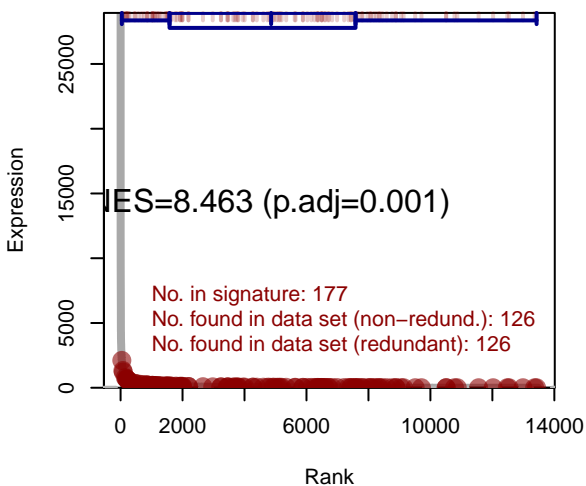

VERHAAK\_GLIOBLASTOMA\_PRONEURAL  
Sample\_33\_neg

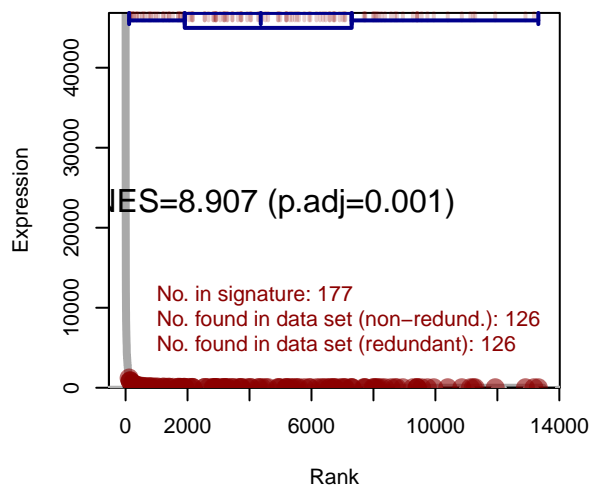

VERHAAK\_GLIOBLASTOMA\_PRONEURAL  
Sample\_33\_pos

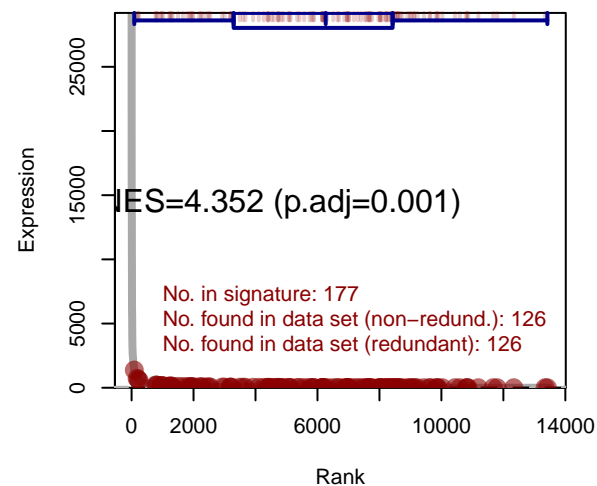

VERHAAK\_GLIOBLASTOMA\_PRONEURAL  
Sample\_34\_3

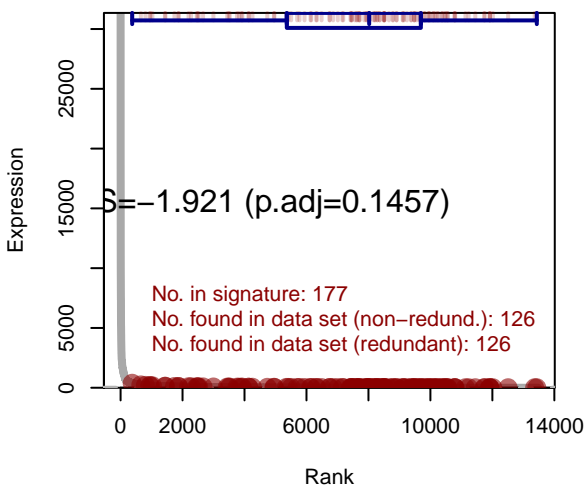

VERHAAK\_GLIOBLASTOMA\_PRONEURAL  
Sample\_34\_5

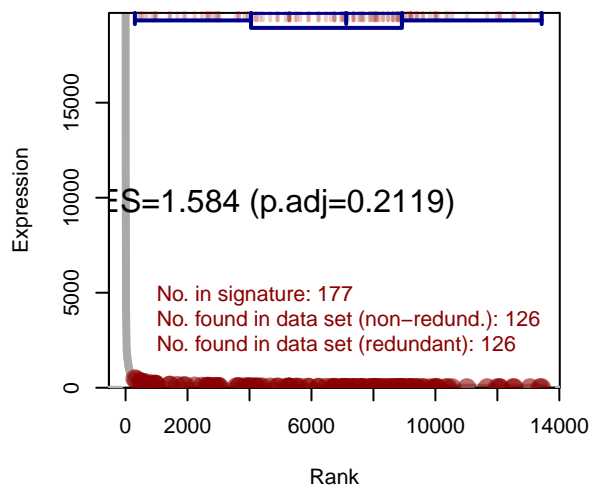

VERHAAK\_GLIOBLASTOMA\_PRONEURAL  
Sample\_34\_6

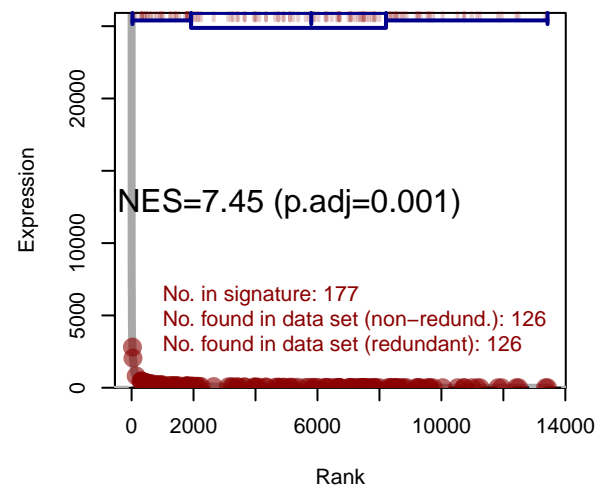

VERHAAK\_GLIOBLASTOMA\_PRONEURAL  
Sample\_34\_neg

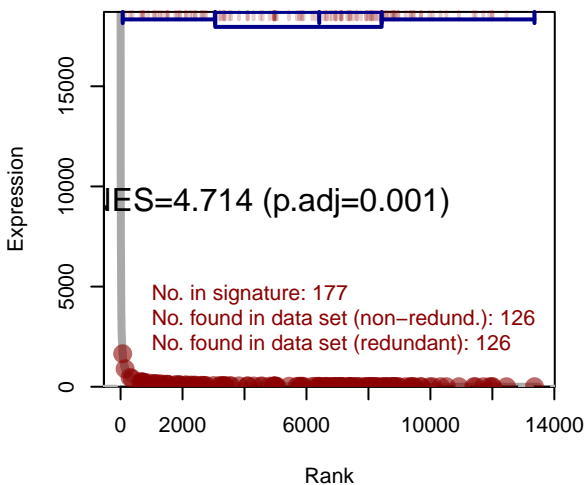

VERHAAK\_GLIOBLASTOMA\_PRONEURAL  
Sample\_34\_pos

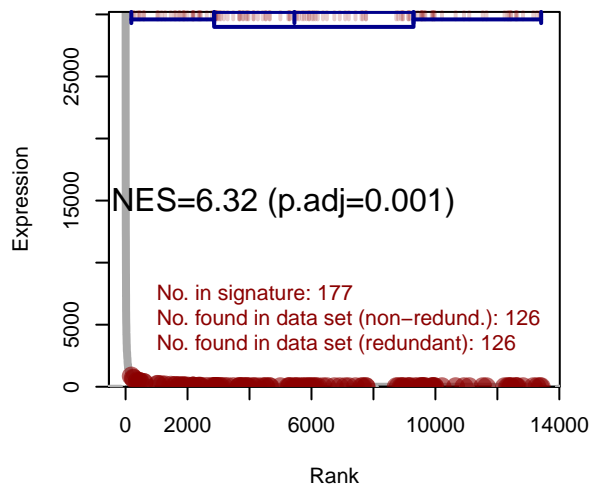

VERHAAK\_GLIOBLASTOMA\_PRONEURAL  
Sample\_37\_2

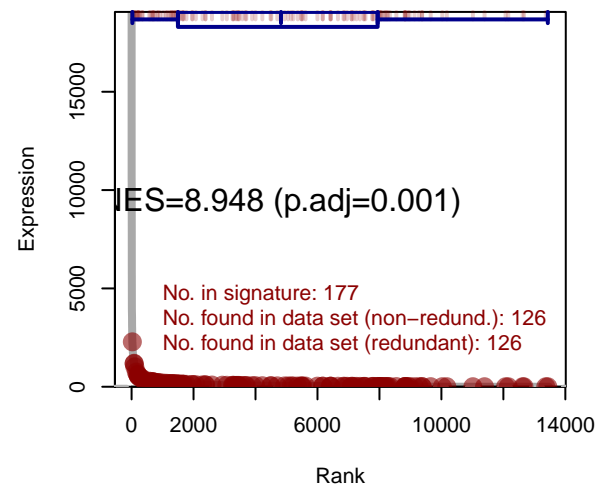

VERHAAK\_GLIOBLASTOMA\_PRONEURAL  
Sample\_37\_3

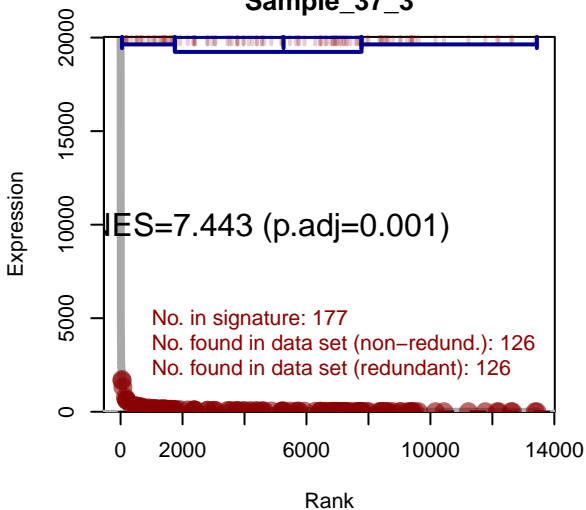

VERHAAK\_GLIOBLASTOMA\_PRONEURAL  
Sample\_37\_5

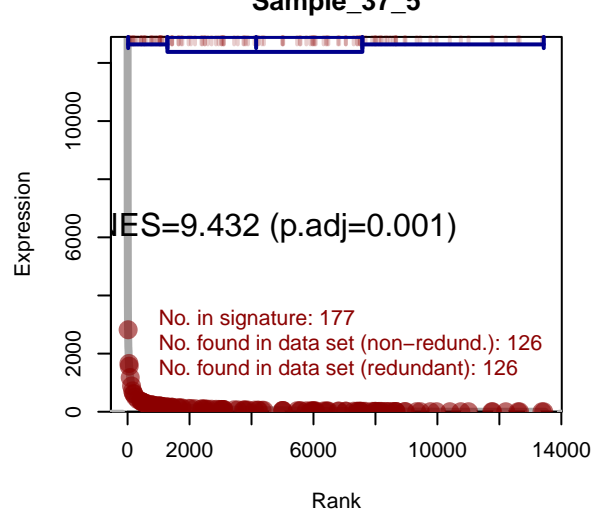

VERHAAK\_GLIOBLASTOMA\_PRONEURAL  
Sample\_37\_neg

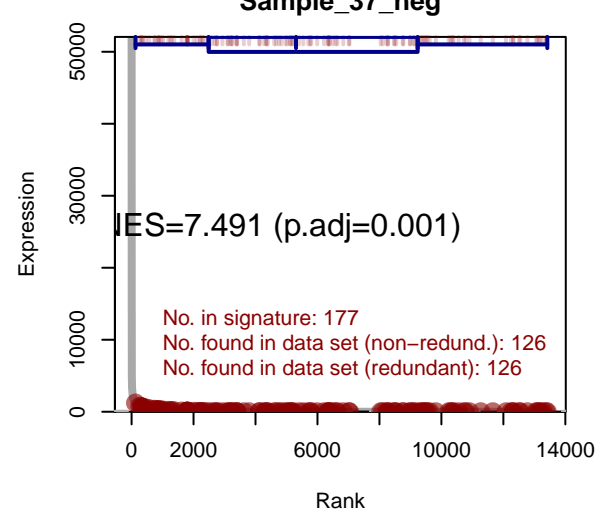

VERHAAK\_GLIOBLASTOMA\_PRONEURAL  
Sample\_37\_pos

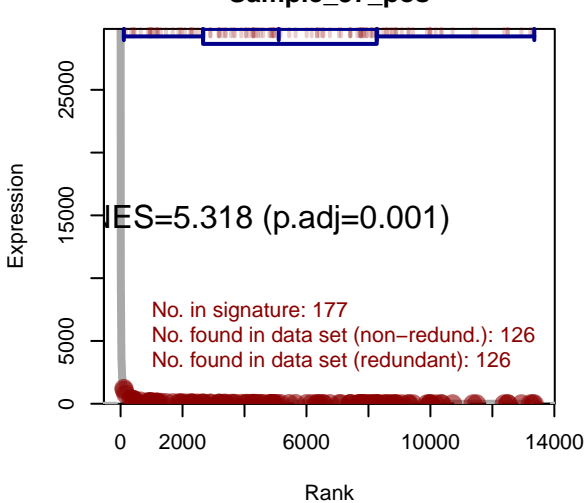

VERHAAK\_GLIOBLASTOMA\_PRONEURAL  
Sample\_38\_1

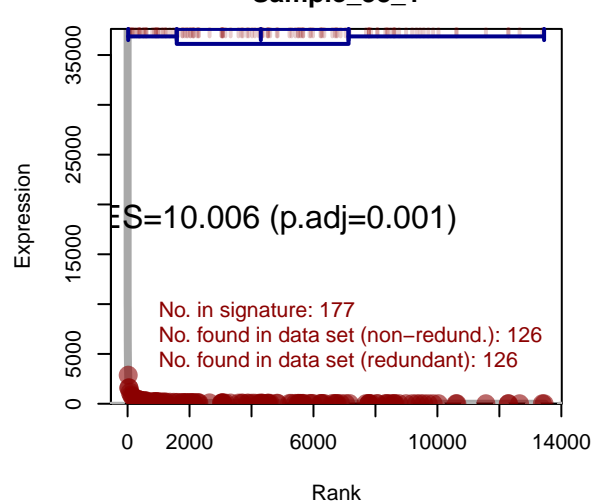

VERHAAK\_GLIOBLASTOMA\_PRONEURAL  
Sample\_38\_2

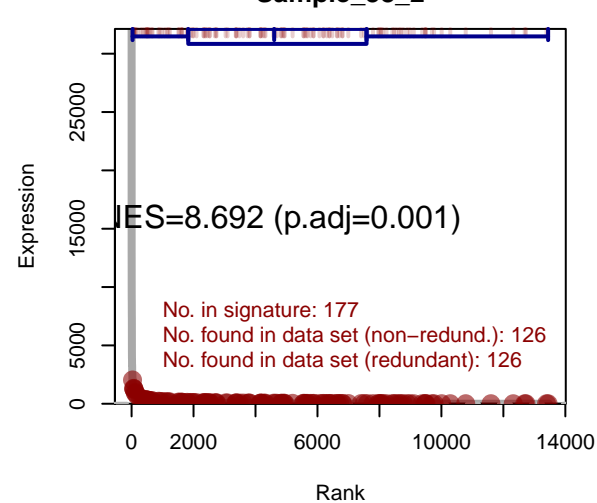

VERHAAK\_GLIOBLASTOMA\_PRONEURAL  
Sample\_38\_5

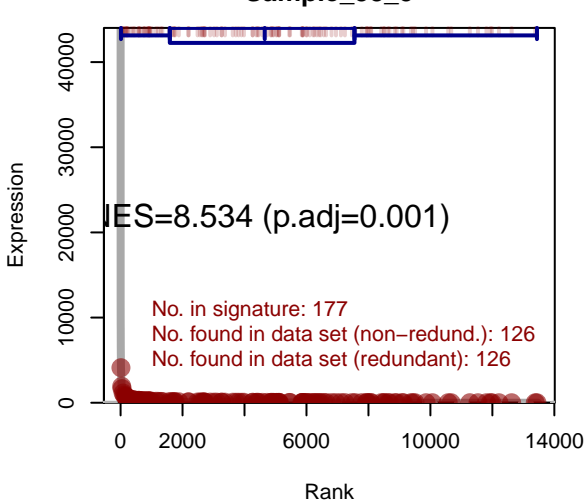

VERHAAK\_GLIOBLASTOMA\_PRONEURAL  
Sample\_38\_neg

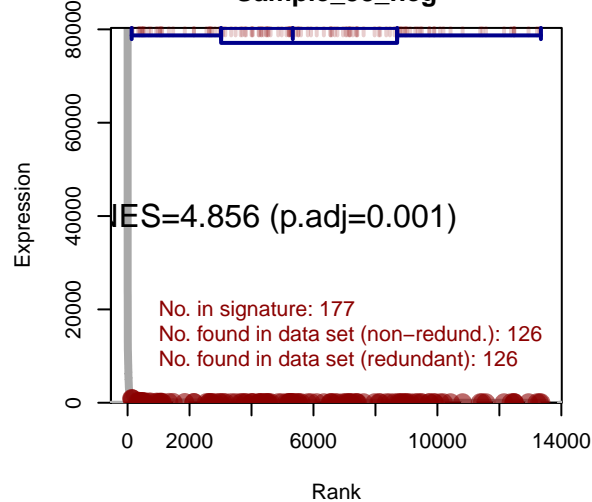

VERHAAK\_GLIOBLASTOMA\_PRONEURAL  
Sample\_38\_pos

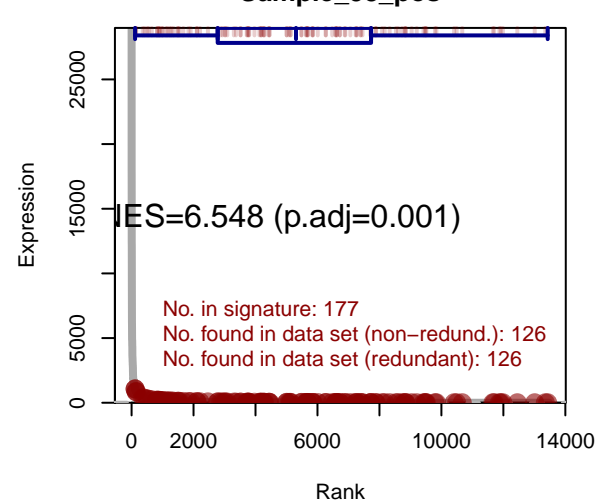

VERHAAK\_GLIOBLASTOMA\_PRONEURAL  
Sample\_40\_2

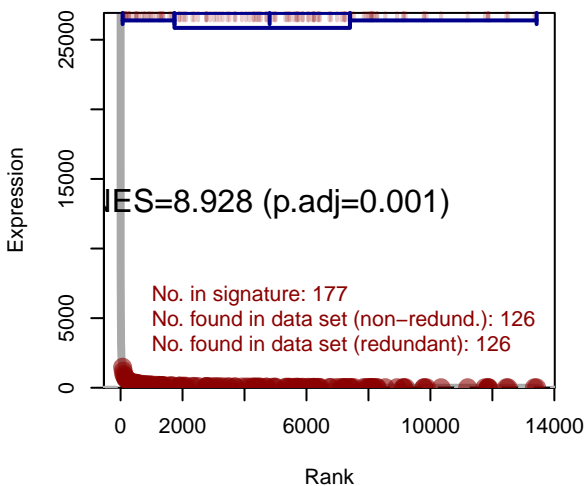

VERHAAK\_GLIOBLASTOMA\_PRONEURAL  
Sample\_40\_3

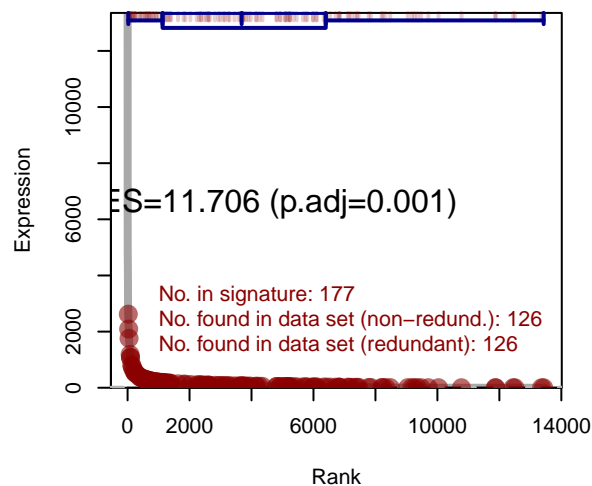

VERHAAK\_GLIOBLASTOMA\_PRONEURAL  
Sample\_40\_5

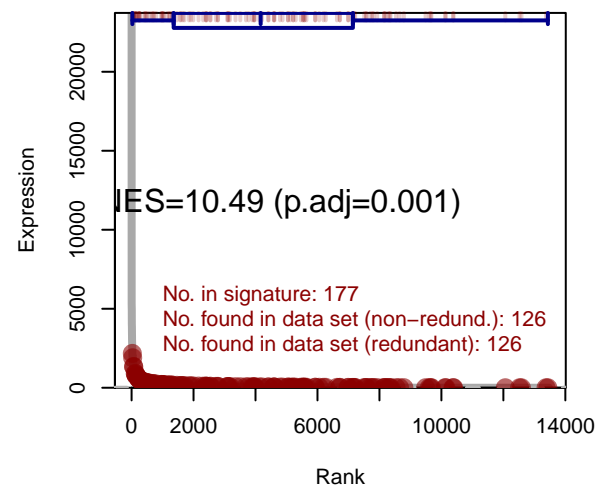

VERHAAK\_GLIOBLASTOMA\_PRONEURAL  
Sample\_40\_neg

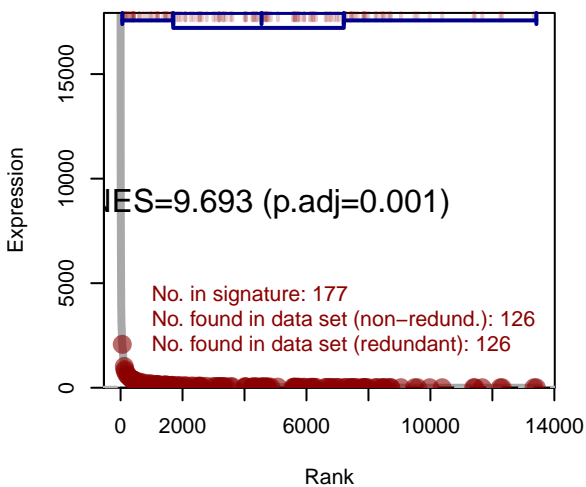

VERHAAK\_GLIOBLASTOMA\_PRONEURAL  
Sample\_40\_pos

