overlap 0%

overlap 50%

overlap 100%

Dermoscopy (ISIC 2018)



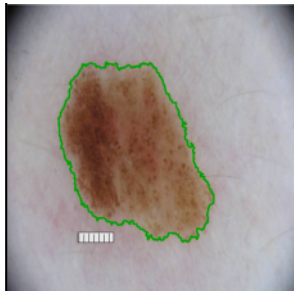

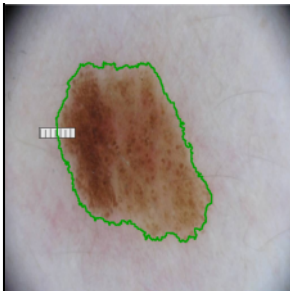

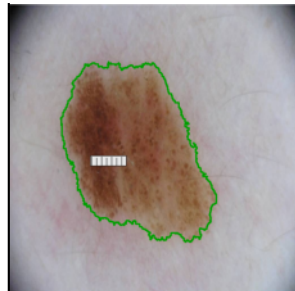

Ovarian tumour (MMOTU)



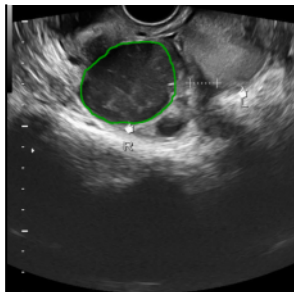

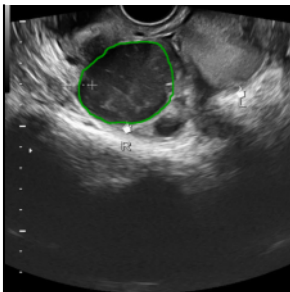

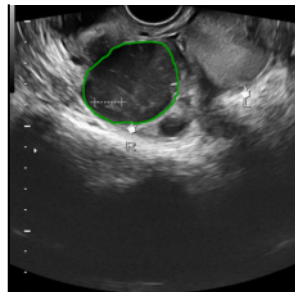

Capsule lesion (SEE-AI)

