

(a) plain: the published input (centre slices, no annotation)



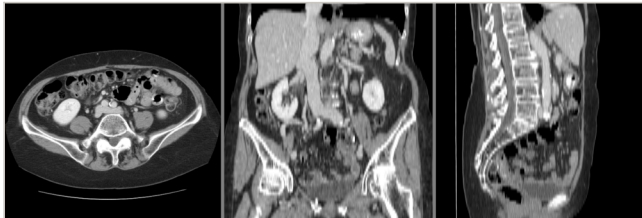

(b) bestslice: slices chosen so both structures are visible



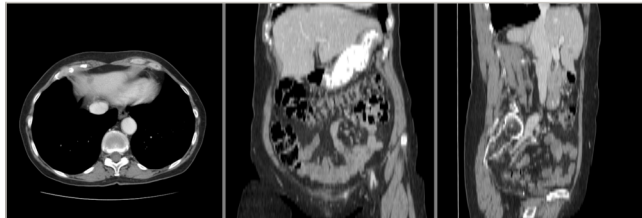

(c) overlay: centre slices, lesion in red, target in cyan



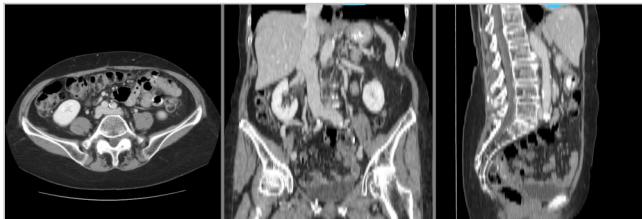

(d) identified: joint-visibility slices, outlines and a 10 mm bar

