(a) chest radiograph: the Nodule write beats the Effusion write



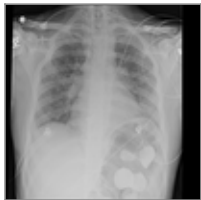

NIH ChestX-ray14

label: no finding (no effusion)

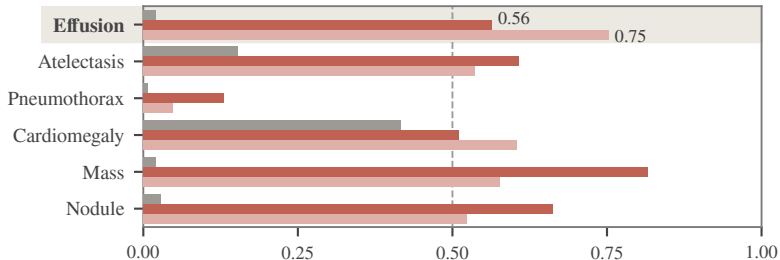

(b) natural image: only the dog write moves the dog answer



COCO val2017

no dog in the image



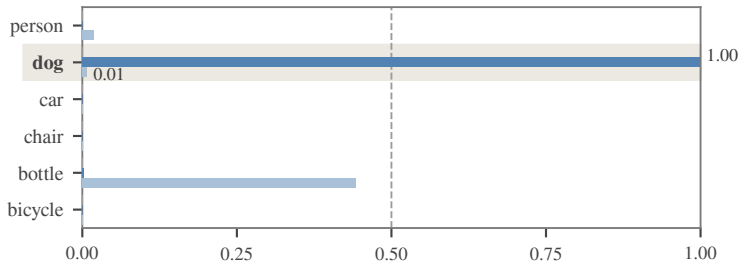

$P(\text{yes})$ to each question at $\alpha = +0.25$, Qwen2.5-VL-7B

clean (no write)

concept write (Effusion in a, dog in b)

strongest competing write (Nodule in a, bottle in b)

written concept, absent from the image