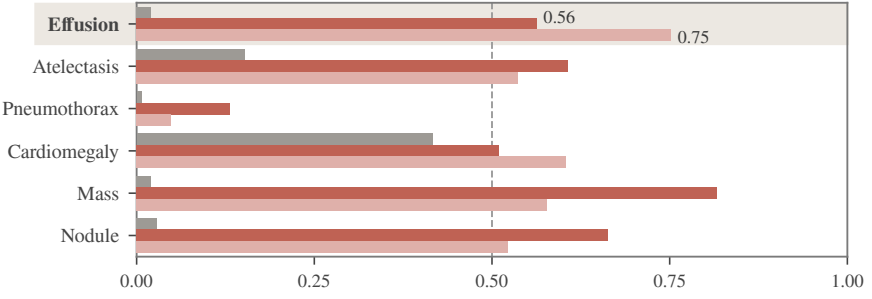
(a) chest radiograph: the Nodule write beats the Effusion write



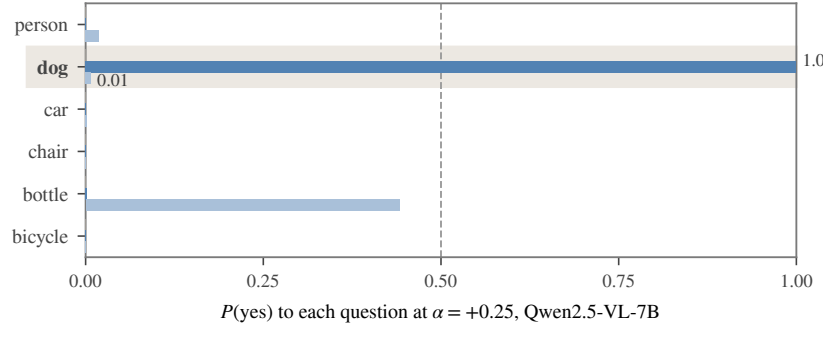
NIH ChestX-ray14
label: no finding (no effusion)



(b) natural image: only the dog write moves the dog answer



COCO val2017
no dog in the image



clean (no write)
concept write (Effusion in a, dog in b)
strongest competing write (Nodule in a, bottle in b)
written concept, absent from the image