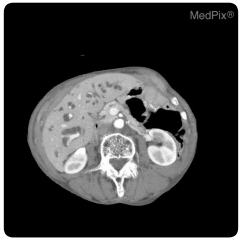
Query-agnostic report written by each perception module

Q Is there biliary duct dilation?

Reference **Yes**

VQA-RAD · CT

Image



Gemini 3.7 Flash

… Findings: … diffuse, multifocal, saccular and cystic **dilatation of the intrahepatic bile ducts** throughout the hepatic parenchyma. …

GPT-5 mini

… Findings: Large gas- and fluid-filled gastric and adjacent colonic loops in the left upper quadrant. Both kidneys demonstrate symmetric cortical enhancement …

Claude Haiku 4.5

… Large low-attenuation collection in the right upper quadrant, predominantly anterior to the right kidney … consistent with ascites or loculated fluid …

Reasoning module	Gemini 3.7 Flash	GPT-5 mini	Claude Haiku 4.5
Gemini 3.7 Flash	●●●●●●●●●	●●●●●●●●●	○○○○○○○○○	○○○○○○○○○
GPT-5 mini	○○○○○○○○○	●●●●●●●●●	○○○○○○○○○	○○○○○○○○○
Claude Haiku 4.5	○○○○○○○○○	●●●●●●●●●	○○○○○○○○○	○○○○○○○○○

● correct ○ wrong one dot per agent