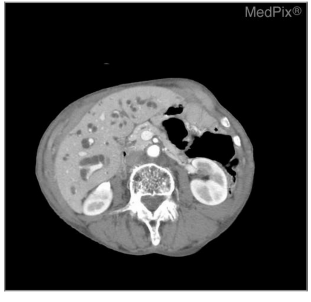
“Is there biliary duct dilation?”

Reference: Yes (VQA-RAD, CT)



Agents reading the image, correct:

▪ 9/9 ● 0/9 ◆ 0/9

▪ Report by Gemini 3.7 Flash Reasoning modules correct: ▪ 9/9 ● 9/9 ◆ 9/9

Axial contrast-enhanced computed tomography (CT) of the abdomen. Findings: Evaluation of the upper abdomen reveals diffuse, multifocal, saccular and cystic dilatation of the intrahepatic bile ducts throughout the hepatic parenchyma. …

● Report by GPT-5 mini Reasoning modules correct: ▪ 0/9 ● 0/9 ◆ 0/9

Contrast-enhanced CT abdomen, axial image. … Findings: Large gas- and fluid-filled gastric and adjacent colonic loops in the left upper quadrant. Both kidneys demonstrate symmetric cortical enhancement without hydronephrosis. …

◆ Report by Claude Haiku 4.5 Reasoning modules correct: ▪ 0/9 ● 0/9 ◆ 0/9

Contrast-enhanced CT abdomen, axial plane. … Large low-attenuation collection in the right upper quadrant, predominantly anterior to the right kidney … consistent with ascites or loculated fluid …

Markers: Gemini 3.7 Flash (square), GPT-5 mini (circle), Claude Haiku 4.5 (diamond); 9 agents each.