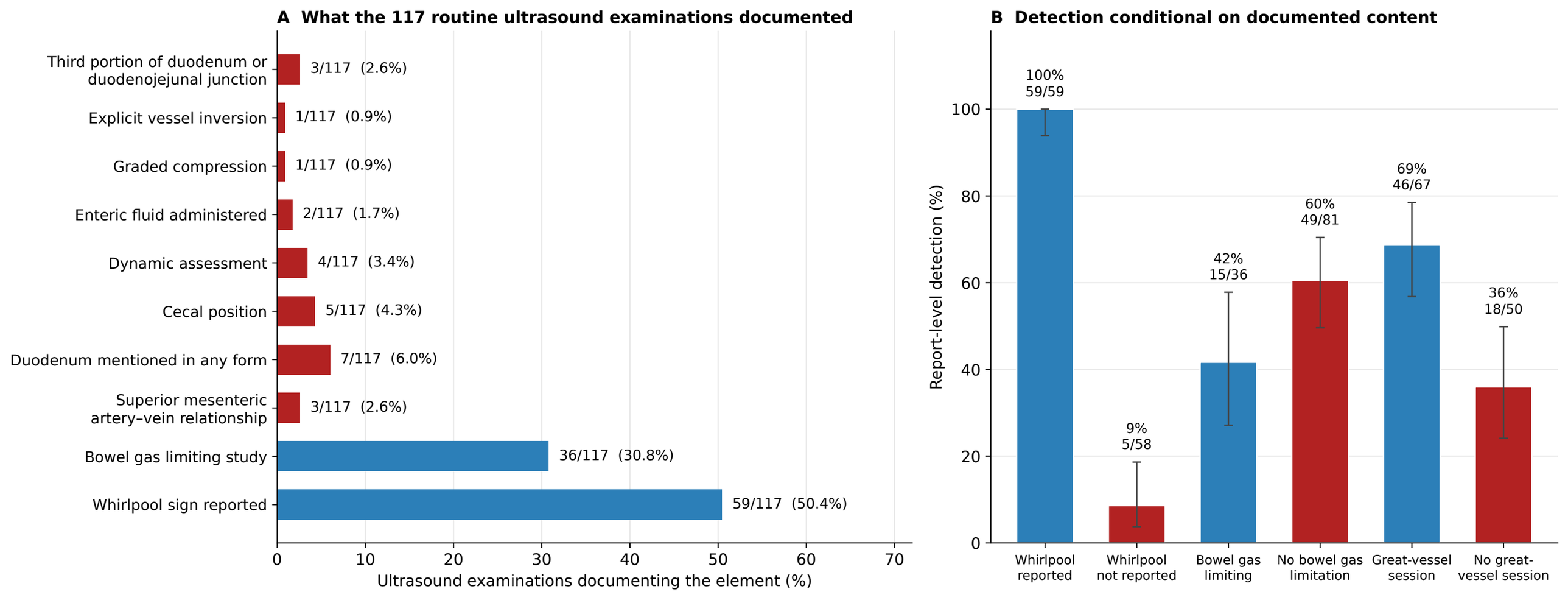
A What the 117 routine ultrasound examinations documented
Third portion of duodenum or duodenojejunal junction
3/117 (2.6%)
Explicit vessel inversion
1/117 (0.9%)
Graded compression
1/117 (0.9%)
Enteric fluid administered
2/117 (1.7%)
Dynamic assessment
4/117 (3.4%)
Cecal position
5/117 (4.3%)
Duodenum mentioned in any form
7/117 (6.0%)
Superior mesenteric artery–vein relationship
3/117 (2.6%)
Bowel gas limiting study
36/117 (30.8%)
Whirlpool sign reported
59/117 (50.4%)
0
10
20
30
40
50
60
70
Ultrasound examinations documenting the element (%)
B Detection conditional on documented content
Report-level detection (%)
0
20
40
60
80
100
100%
59/59
9%
5/58
42%
15/36
60%
49/81
69%
46/67
36%
18/50
Whirlpool reported
Whirlpool not reported
Bowel gas limiting
No bowel gas limitation
Great-vessel session
No great-vessel session