

Patient:	陈, 宝花	DOB:	1852/十一月/25	Sex:	F
Patient ID:	315222	Exam.:	2020/一月/14		
Diagnosis:	---	Comment:	---		

OD, IR 30° ART + OCT 30°(8.6 mm) ART (74) Q: 32 [HS]

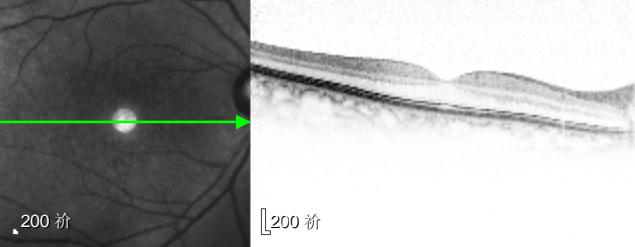

OD, IR 30° ART + OCT 30°(8.6 mm) ART (81) Q: 23 [HS]

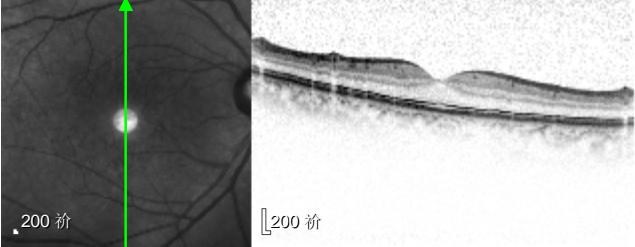

OS, IR 30° ART + OCT 30°(8.6 mm) ART (95) Q: 20 [HS]



OS, IR 30° ART + OCT 30°(8.6 mm) ART (100) Q: 21 [HS]



双眼黄斑未见明显异常  
检查者：喻琳