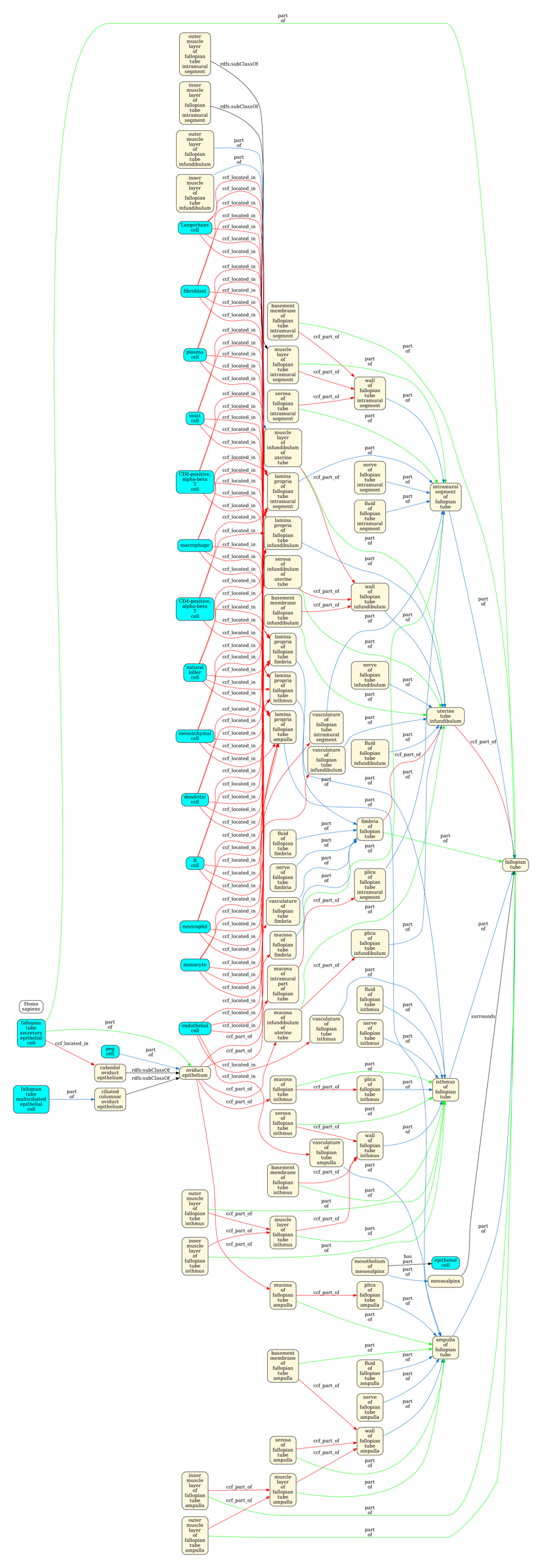
part of
outer muscle layer of fallopian tube intramural segment
rdfs:subClassOf
inner muscle layer of fallopian tube intramural segment
rdfs:subClassOf
outer muscle layer of fallopian tube infundibulum
part of
part of
inner muscle layer of fallopian tube infundibulum
ccf_located_in
Langerhans cell
fibroblast
plasma cell
mast cell
CD8-positive, alpha-beta T cell
macrophage
CD4-positive, alpha-beta T cell
natural killer cell
mesenchymal cell
dendritic cell
B cell
neutrophil
monocyte
endothelial cell
basement membrane of fallopian tube intramural segment
ccf_part_of
muscle layer of fallopian tube intramural segment
serosa of fallopian tube intramural segment
muscle layer of infundibulum of uterine tube
lamina propria of fallopian tube intramural segment
lamina propria of fallopian tube infundibulum
serosa of infundibulum of uterine tube
basement membrane of fallopian tube infundibulum
lamina propria of fallopian tube fimbria
lamina propria of fallopian tube isthmus
lamina propria of fallopian tube ampulla
vasculature of fallopian tube intramural segment
vasculature of fallopian tube infundibulum
fluid of fallopian tube fimbria
nerve of fallopian tube fimbria
vasculature of fallopian tube fimbria
mucosa of fallopian tube fimbria
mucosa of intramural part of fallopian tube
mucosa of infundibulum of uterine tube
vasculature of fallopian tube isthmus
wall of fallopian tube intramural segment
wall of fallopian tube infundibulum
nerve of fallopian tube infundibulum
fluid of fallopian tube infundibulum
fimbria of fallopian tube
plica of fallopian tube intramural segment
plica of fallopian tube infundibulum
fluid of fallopian tube isthmus
nerve of fallopian tube isthmus
intramural segment of fallopian tube
uterine tube infundibulum
fallopian tube
surrounds
Homo sapiens
fallopian tube secretory epithelial cell
ccf_located_in
peg cell
cuboidal oviduct epithelium
rdfs:subClassOf
fallopian tube multiciliated epithelial cell
ciliated columnar oviduct epithelium
rdfs:subClassOf
oviduct epithelium
mucosa of fallopian tube isthmus
plica of fallopian tube isthmus
isthmus of fallopian tube
serosa of fallopian tube isthmus
wall of fallopian tube isthmus
vasculature of fallopian tube ampulla
basement membrane of fallopian tube isthmus
outer muscle layer of fallopian tube isthmus
muscle layer of fallopian tube isthmus
inner muscle layer of fallopian tube isthmus
mesothelium of mesosalpinx
has part
epithelial cell
mesosalpinx
mucosa of fallopian tube ampulla
plica of fallopian tube ampulla
ampulla of fallopian tube
basement membrane of fallopian tube ampulla
fluid of fallopian tube ampulla
nerve of fallopian tube ampulla
wall of fallopian tube ampulla
serosa of fallopian tube ampulla
muscle layer of fallopian tube ampulla
inner muscle layer of fallopian tube ampulla
outer muscle layer of fallopian tube ampulla