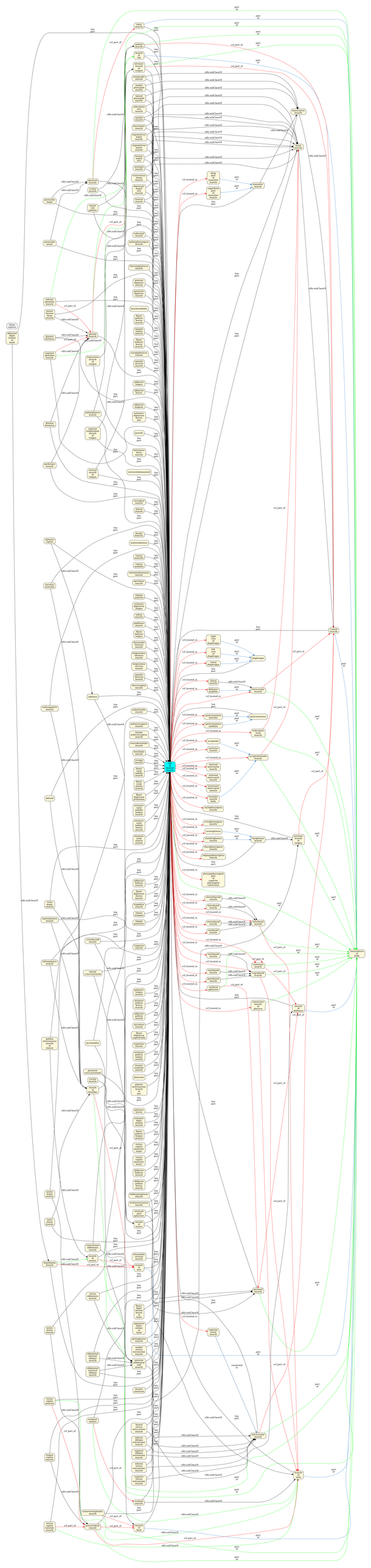

Homo sapiens
abductor digiti minimi of hand
pectoralis major
pectoralis minor
inferior gemellus muscle
tensor fasciae latae muscle
gluteus minimus
superior gemellus muscle
gluteus maximus
piriformis muscle
splenius capitis
serratus ventralis
subscapularis muscle
deltoid
teres major muscle
supraspinatus muscle
infraspinatus muscle
palmar interosseous muscle of manus
psoas major muscle
teres minor muscle
hypothenar muscle
psoas minor muscle
rectus capitis anterior
longus capitis muscle
rectus capitis lateralis muscle
pectoral muscle
uvular muscle
tensor veli palatini
gluteal muscle
transverse muscle of tongue
palatoglossus muscle
superior longitudinal muscle of tongue
vertical muscle of tongue
splenius
cricothyroid muscle
lateral crico-arytenoid
pyramidalis
posterior crico-arytenoid
vocalis muscle
muscle of shoulder
transversus abdominis muscle
muscle of manus
rectus abdominis muscle
abdominal internal oblique muscle
abdominal external oblique muscle
scalenus medius
transversospinales muscle
prevertebral muscle
chest muscle
palatal muscle
muscle of leg
intrinsic muscle of tongue
temporalis muscle
medial pterygoid muscle
lateral pterygoid muscle
orbicularis oris muscle
nasalis muscle
buccinator muscle
zygomaticus major muscle
zygomaticus minor muscle
levator anguli oris
mentalis muscle
transversus menti muscle
depressor anguli oris muscle
risorius muscle
subcostal muscle
palatopharyngeus muscle
thyroepiglotticus muscle
anterior digastric muscle
posterior digastric muscle
brachioradialis
flexor pollicis brevis muscle
spinalis capitis muscle
flexor hallucis brevis muscle
aryepiglotticus muscle
spinalis cervicis muscle
adductor longus
adductor brevis
adductor magnus
extensor digitorum brevis pes
gracilis
latissimus dorsi muscle
sternocleidomastoid
coccygeus muscle
iliacus muscle
biceps femoris
semitendinosus
vastus lateralis
vastus medialis
semimembranosus muscle
pectineus muscle
tibialis anterior
extensor digitorum longus
soleus muscle
popliteus muscle
flexor hallucis longus
iliocostalis thoracis muscle
longissimus thoracis muscle
longissimus cervicis muscle
spinalis thoracis muscle
iliococcygeus muscle
puborectalis muscle
pubococcygeus muscle
female pubococcygeus muscle
coracobrachialis muscle
brachialis muscle
triceps brachii
flexor carpi radialis muscle
flexor carpi ulnaris muscle
flexor digitorum profundus
extensor carpi radialis longus muscle
extensor carpi radialis brevis muscle
extensor carpi ulnaris muscle
adductor hallucis muscle
flexor digitorum brevis muscle
stapedius muscle
tensor tympani
tibialis posterior
trapezius muscle
palmaris longus muscle
extensor pollicis brevis muscle
adductor pollicis muscle
anconeus muscle
flexor digitorum superficialis
supinator muscle
extensor pollicis longus muscle
levator scapulae muscle
platysma
plantar interosseous muscle of pes
palmaris brevis
extensor digiti minimi muscle
flexor pollicis longus muscle
rectus capitis posterior major
rectus capitis posterior minor
abductor hallucis muscle
abductor pollicis brevis muscle
bulbospongiosus muscle
ischiocavernosus muscle
external anal sphincter
muscle of larynx
iliocostalis cervicis muscle
muscle of arm
flexor digiti minimi brevis of hand
opponens digiti minimi of hand
genioglossus muscle
medial rectus extraocular muscle
anterior abdominal wall muscle
levator costarum
lateral rectus extra-ocular muscle
inferior oblique extraocular muscle
superior oblique extraocular muscle
inferior rectus extraocular muscle
superior rectus extraocular muscle
scalene muscle
muscle of back
cell of skeletal muscle
deep part of masseter muscle
superficial part of masseter muscle
masseter muscle
masticatory muscle
facial muscle
cranial muscle
right crus of diaphragm
left crus of diaphragm
costal diaphragm
diaphragm
ciliary muscle
dilatator pupillae
intra-ocular muscle
gastrocnemius lateralis
gastrocnemius medialis
gastrocnemius
orbicularis oculi muscle
occipitalis
sartorius muscle
occipitofrontalis muscle
internal intercostal muscle
external intercostal muscle
innermost intercostal muscle
frontalis muscle belly
stylopharyngeus muscle
cricopharyngeus muscle
ceratoglossus
chondroglossus muscle
hyoglossus muscle
extrinsic muscle of tongue
thyropharyngeus muscle
salpingopharyngeus muscle
pterygopharyngeal part of superior pharyngeal constrictor
sternothyroid muscle
thyrohyoid muscle
infrahyoid muscle
sternohyoid muscle
omohyoid muscle
stylohyoid muscle
cremaster muscle
suprahyoid muscle
mylohyoid muscle
geniohyoid muscle
urethral sphincter
constrictor muscle of pharynx
muscle of abdomen
musculature of body
perineal muscle
superior tarsal muscle
extra-ocular muscle
muscle of neck
has part
part of
rdfs:subClassOf
ccf_part_of
ccf_located_in
connected to