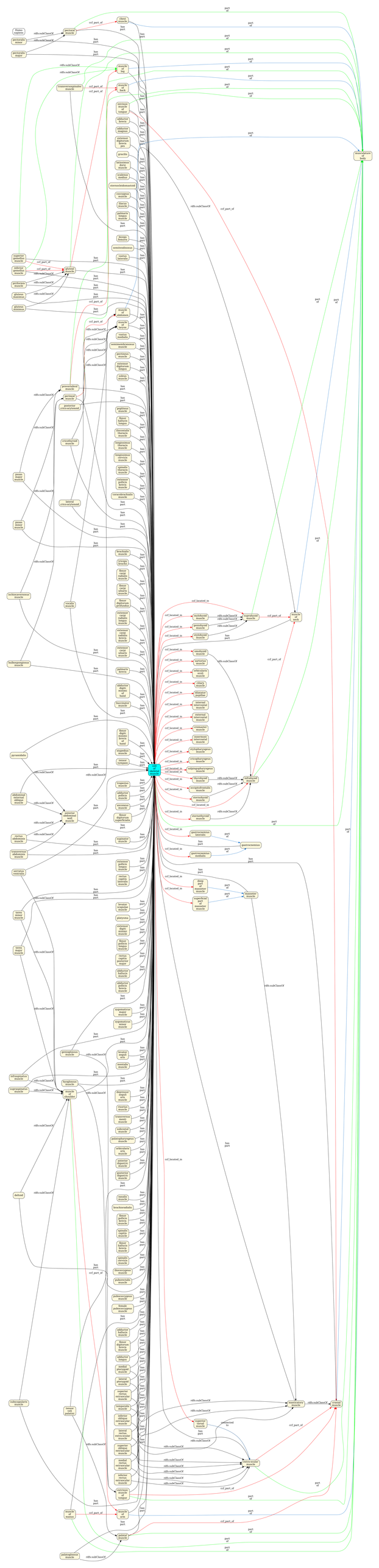

Homo sapiens
pectoralis minor
pectoralis major
pectoral muscle
chest muscle
muscle of leg
transversospinales muscle
muscle of back
intrinsic muscle of tongue
adductor brevis
adductor magnus
extensor digitorum brevis pes
gracilis
latissimus dorsi muscle
scalenus medius
sternocleidomastoid
coccygeus muscle
iliacus muscle
palmaris longus muscle
biceps femoris
semitendinosus
vastus lateralis
superior gemellus muscle
inferior gemellus muscle
gluteal muscle
piriformis muscle
gluteus maximus
gluteus minimus
muscle of abdomen
muscle of larynx
vastus medialis
semimembranosus muscle
pectineus muscle
extensor digitorum longus
soleus muscle
prevertebral muscle
perineal muscle
posterior crico-arytenoid
popliteus muscle
flexor hallucis longus
iliocostalis thoracis muscle
longissimus thoracis muscle
longissimus cervicis muscle
spinalis thoracis muscle
extensor pollicis brevis muscle
coracobrachialis muscle
cricothyroid muscle
psoas major muscle
lateral crico-arytenoid
psoas minor muscle
brachialis muscle
triceps brachii
flexor carpi radialis muscle
flexor carpi ulnaris muscle
flexor digitorum profundus
ischiocavernosus muscle
vocalis muscle
extensor carpi radialis longus muscle
extensor carpi radialis brevis muscle
extensor carpi ulnaris muscle
bulbospongiosus muscle
palmaris brevis
abductor digiti minimi of hand
buccinator muscle
pyramidalis
flexor digiti minimi brevis of hand
stapedius muscle
tensor tympani
cell of skeletal muscle
abdominal external oblique muscle
trapezius muscle
adductor pollicis muscle
anconeus muscle
anterior abdominal wall muscle
flexor digitorum superficialis
rectus abdominis muscle
supinator muscle
transversus abdominis muscle
extensor pollicis longus muscle
serratus ventralis
rectus capitis lateralis muscle
teres minor muscle
levator scapulae muscle
platysma
extensor digiti minimi muscle
teres major muscle
flexor pollicis longus muscle
rectus capitis posterior major
abductor hallucis muscle
abductor pollicis brevis muscle
zygomaticus major muscle
zygomaticus minor muscle
genioglossus muscle
levator anguli oris
mentalis muscle
infraspinatus muscle
hyoglossus muscle
supraspinatus muscle
muscle of shoulder
depressor anguli oris muscle
risorius muscle
transversus menti muscle
subcostal muscle
palatopharyngeus muscle
orbicularis oris muscle
anterior digastric muscle
posterior digastric muscle
deltoid
nasalis muscle
brachioradialis
flexor pollicis brevis muscle
spinalis capitis muscle
flexor hallucis brevis muscle
spinalis cervicis muscle
iliococcygeus muscle
puborectalis muscle
pubococcygeus muscle
female pubococcygeus muscle
adductor hallucis muscle
flexor digitorum brevis muscle
adductor longus
medial pterygoid muscle
lateral pterygoid muscle
superior rectus extraocular muscle
subscapularis muscle
tensor veli palatini
temporalis muscle
inferior oblique extraocular muscle
lateral rectus extra-ocular muscle
superior oblique extraocular muscle
medial rectus extraocular muscle
inferior rectus extraocular muscle
extrinsic muscle of tongue
muscle of manus
muscle of arm
palatal muscle
palatoglossus muscle
musculature of body
mylohyoid muscle
suprahyoid muscle
muscle of neck
geniohyoid muscle
stylohyoid muscle
omohyoid muscle
sartorius muscle
orbicularis oculi muscle
ciliary muscle
dilatator pupillae
internal intercostal muscle
external intercostal muscle
cremaster muscle
innermost intercostal muscle
stylopharyngeus muscle
cricopharyngeus muscle
salpingopharyngeus muscle
thyrohyoid muscle
infrahyoid muscle
occipitofrontalis muscle
sternohyoid muscle
sternothyroid muscle
gastrocnemius lateralis
gastrocnemius
gastrocnemius medialis
deep part of masseter muscle
masseter muscle
superficial part of masseter muscle
masticatory muscle
cranial muscle
superior tarsal muscle
extra-ocular muscle
has part
part of
rdfs:subClassOf
ccf_part_of
ccf_located_in
connected to